

Axial (+3) Image



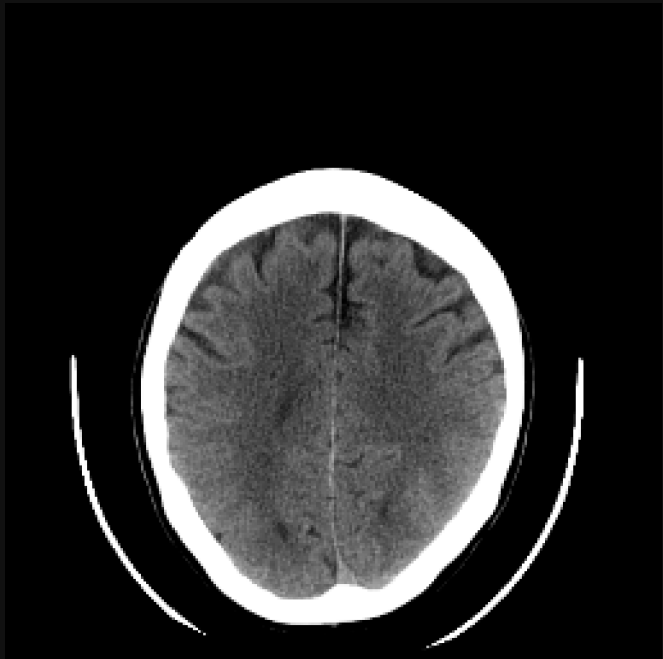

Axial (+3) Ground Truth



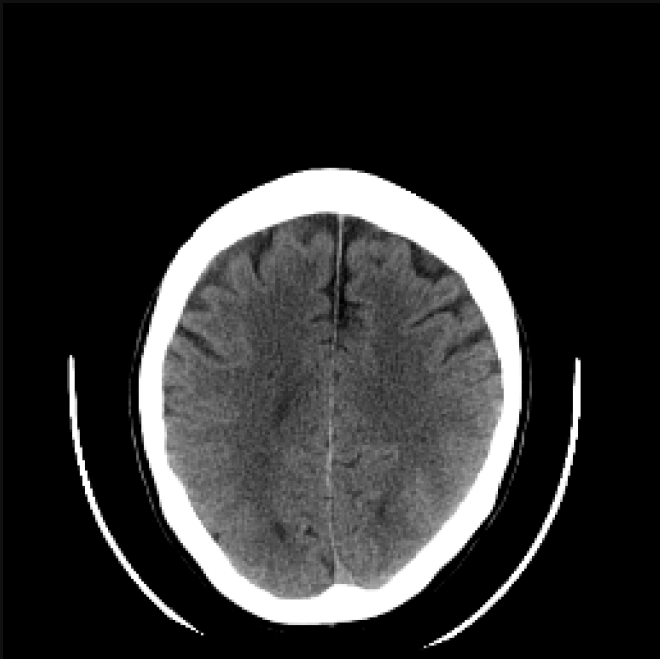

Axial (+3) Eval Composite



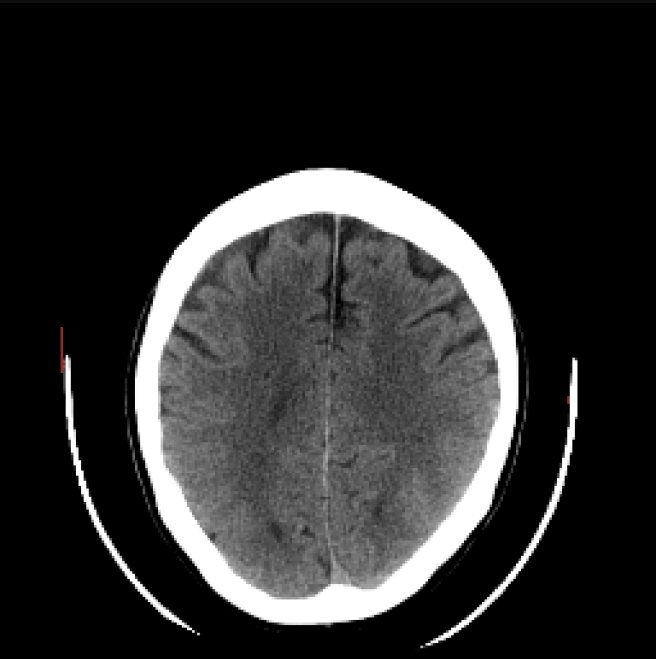

Patient: BHSD_0171
Dice: 0.0000 | IoU: 0.0000
Prec: 0.0000 | Rec: 0.0000 | Spec: 0.9999
TP:0 FP:373 FN:706 TN:4193225

GT Vol: 3.37 mL | Pred Vol: 1.78 mL
RVD: -47.2%
HD95: 145.75 mm | ASSD: 59.24 mm

Lesions GT/Pred: 2/16
Lesion Sens/Prec: 0.00/0.00

Optimal Thresh: 0.30 (Dice 0.0000)

Diagnosis:
Severe under-segmentation; missed significant hemorrhage volume.
Multi-focal case: missed 2 of 2 distinct hemorrhage foci entirely, despite
distant pixel-level overlap on the detected ones. Boundary distance is
large (HD95=145.7mm), indicating localized regions of substantial
disagreement even where bulk overlap looks fine.

True Positive

False Positive

False Negative

Ground Truth

Axial (Center) Image



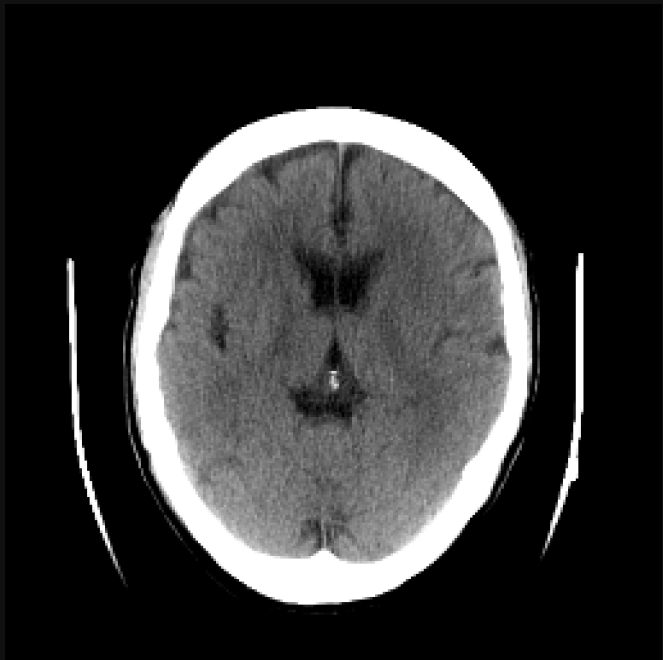

Axial (Center) Ground Truth



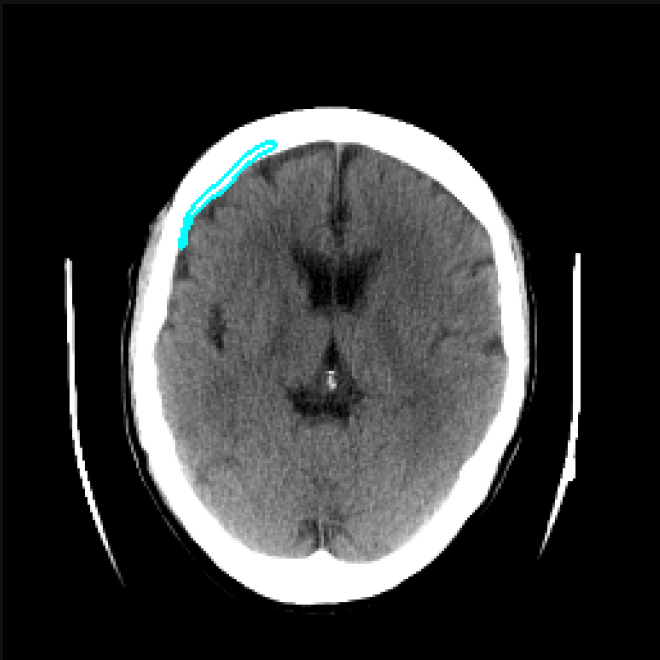

Axial (Center) Eval Composite



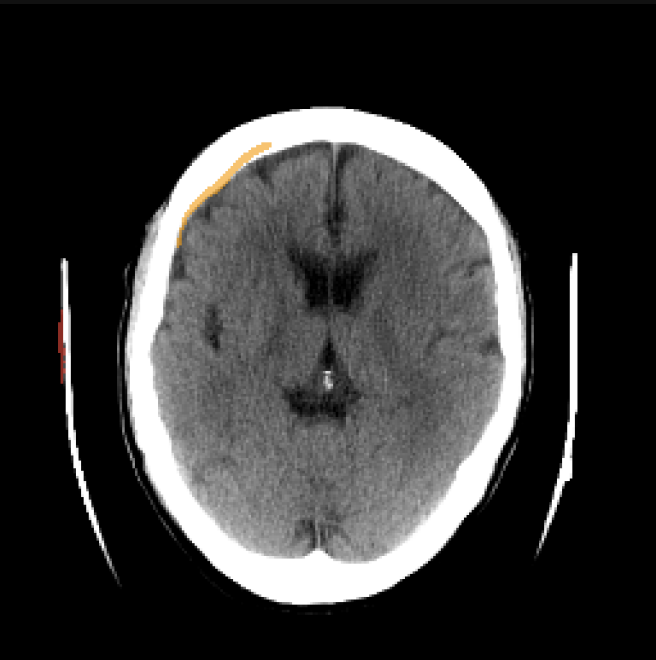

Axial (-3) Image



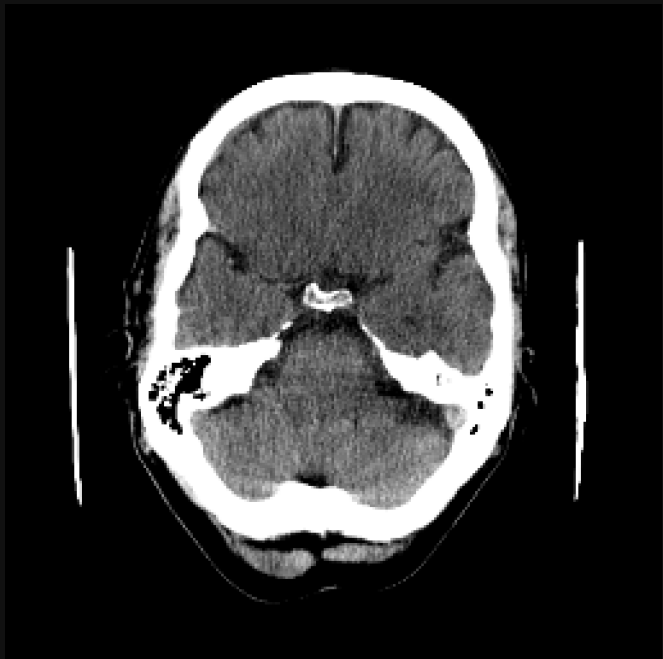

Axial (-3) Ground Truth



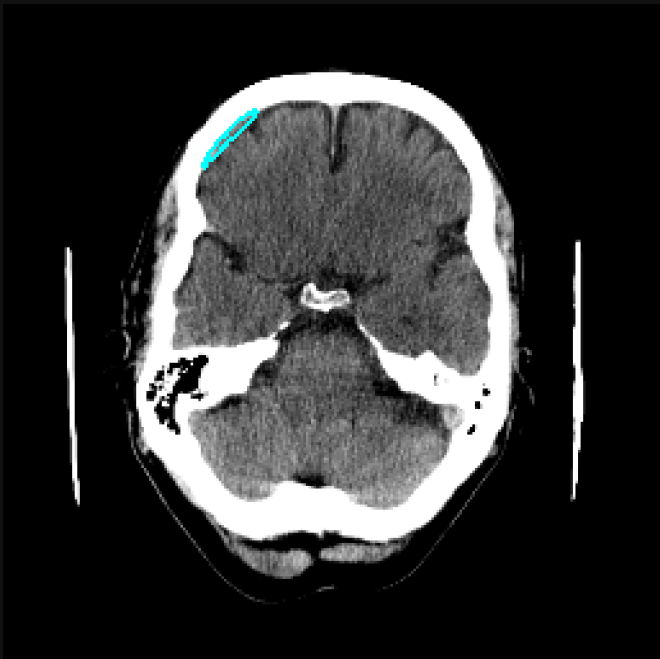

Axial (-3) Eval Composite

