

Axial (+3) Image



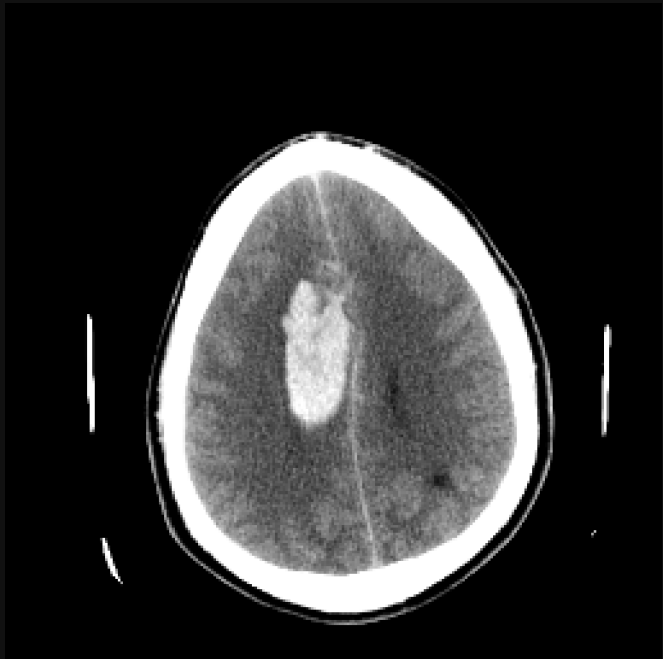

Axial (+3) Ground Truth



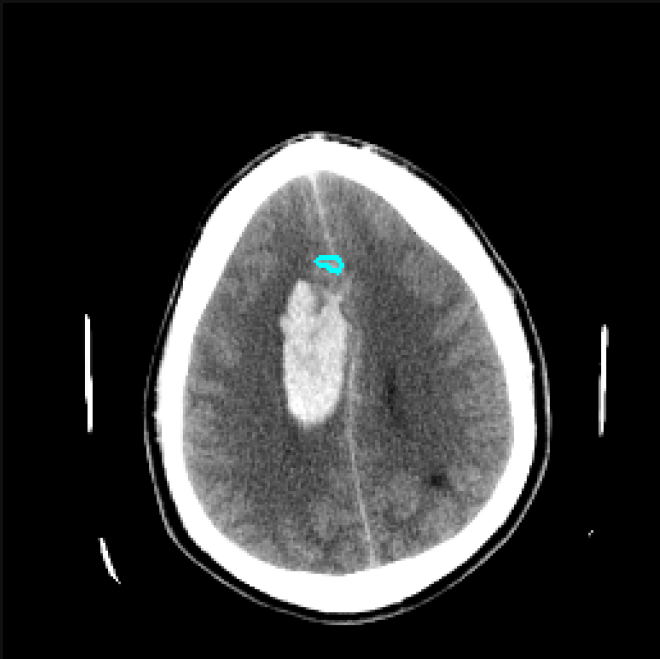

Axial (+3) Eval Composite



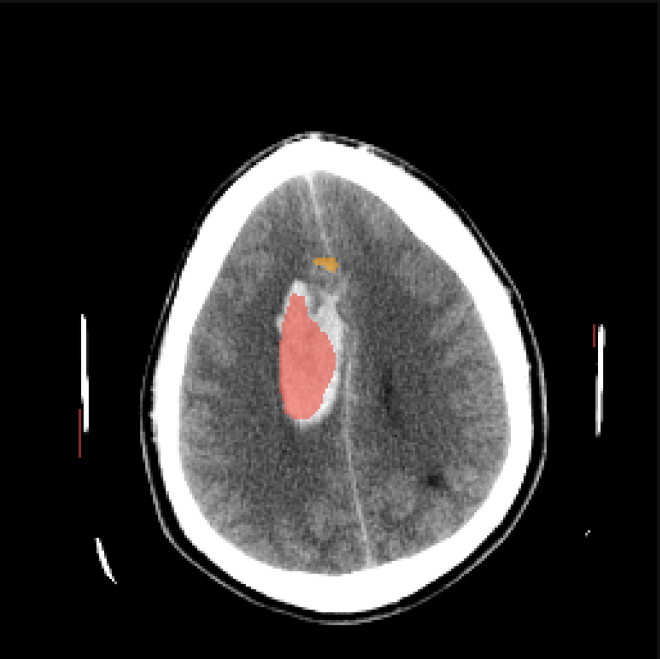

Patient: BHSD_0172
Dice: 0.0608 | IoU: 0.0314
Prec: 0.0382 | Rec: 0.1501 | Spec: 0.9973
TP:457 FP:11521 FN:2587 TN:4179739

GT Vol: 14.51 mL | Pred Vol: 57.12 mL
RVD: +293.5%
HD95: 122.04 mm | ASSD: 73.47 mm

Lesions GT/Pred: 3/8
Lesion Sens/Prec: 0.33/0.11

Optimal Thresh: 0.70 (Dice 0.0680)

Diagnosis:
Severe over-segmentation; spurious false-positive clusters present.
Multi-focal case: missed 2 of 3 distinct hemorrhage foci entirely, despite
distant false-positive overlap on the detected ones. Boundary distance is
large (HD95=122.0mm), indicating localized regions of substantial
disagreement even where bulk overlap looks fine.

Legend:
True Positive
False Positive
False Negative
Ground Truth

Axial (Center) Image



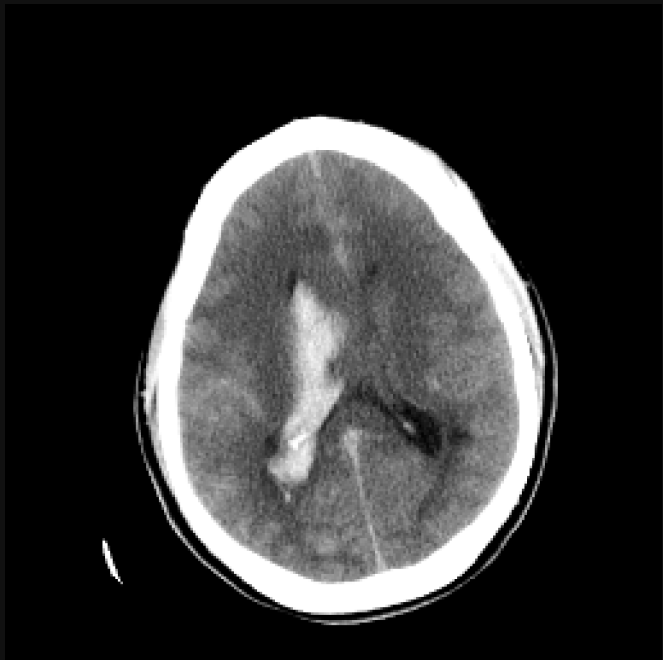

Axial (Center) Ground Truth



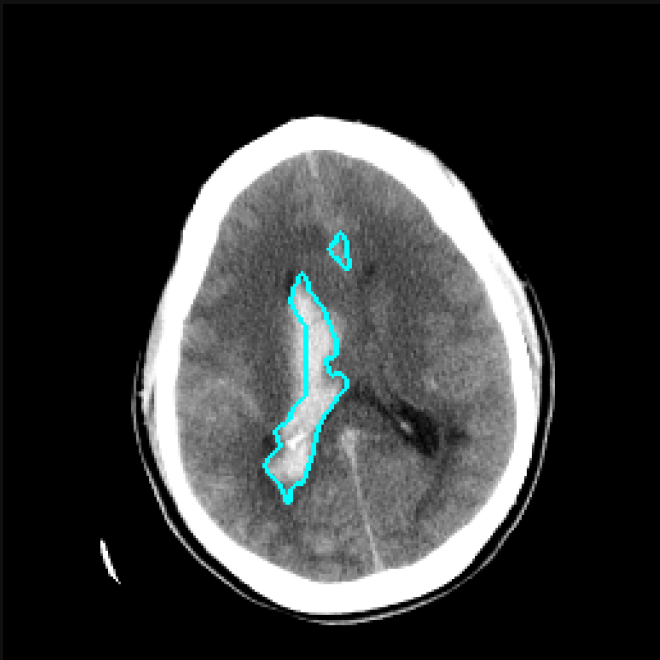

Axial (Center) Eval Composite



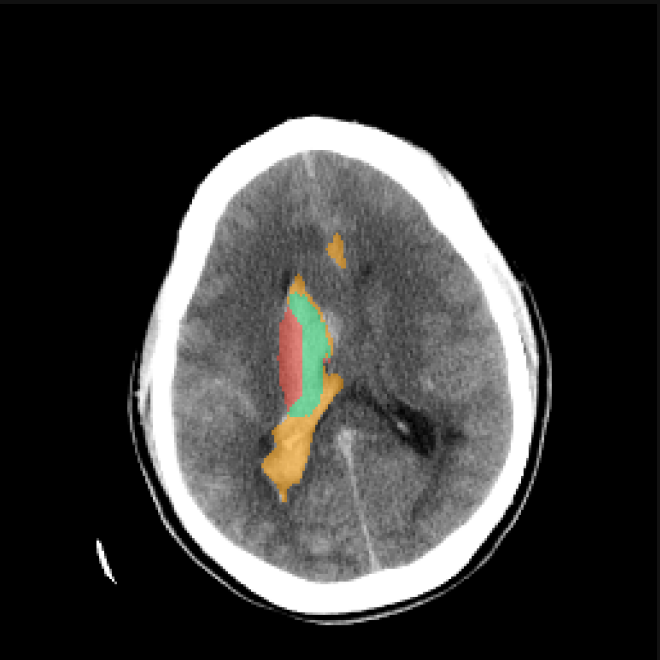

Axial (-3) Image



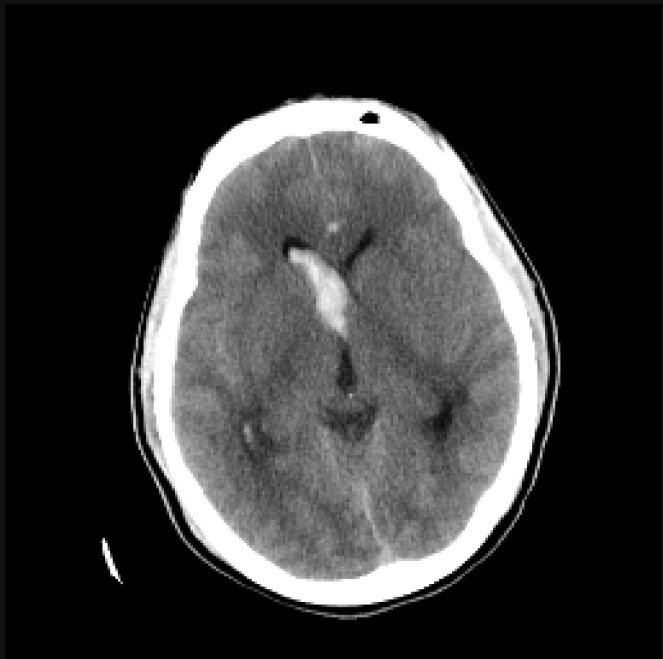

Axial (-3) Ground Truth



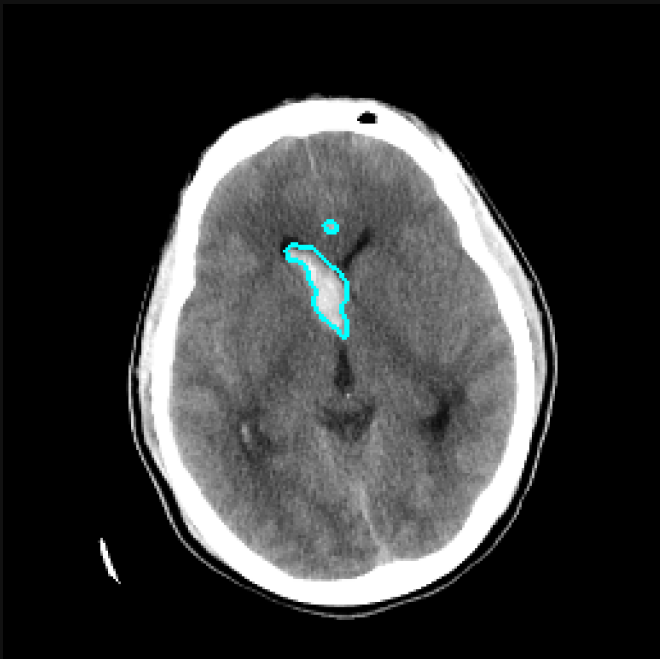

Axial (-3) Eval Composite

