Axial (+3) Image



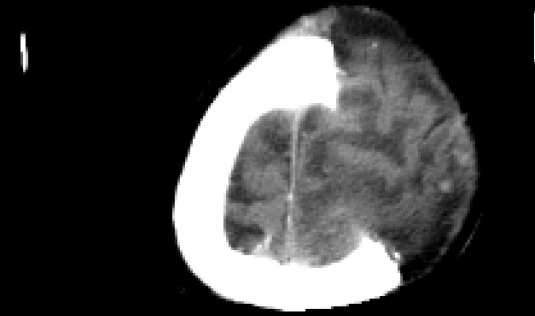

Axial (+3) Ground Truth



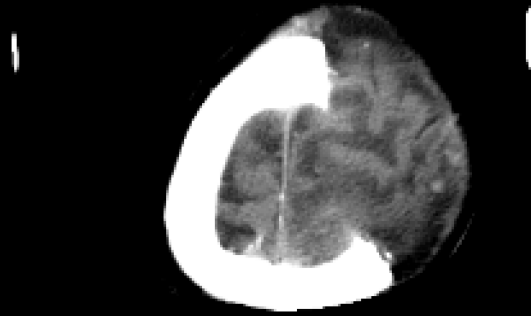

Axial (+3) Eval Composite



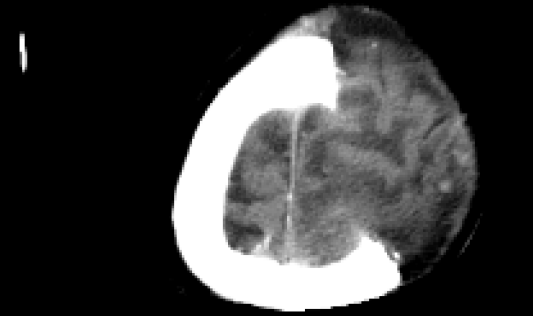

Patient: BHSD_0173
Dice: 0.0009 | IoU: 0.0004
Prec: 0.0033 | Rec: 0.0005 | Spec: 0.9997
TP:4 FP:1221 FN:7873 TN:4185206

GT Vol: 37.56 mL | Pred Vol: 5.84 mL
RVD: -84.4%
HD95: 95.42 mm | ASSD: 75.86 mm

Lesions GT/Pred: 5/6
Lesion Sens/Prec: 0.00/0.00

Optimal Thresh: 0.30 (Dice 0.0017)

Diagnosis:
Severe under-segmentation; missed significant hemorrhage volume.
Model for HD95 missed 5 of 5 distinct hemorrhage foci entirely, despite
moderate level overlap on the detected ones. Boundary distance is
large (HD95 = 95.4mm), indicating localized regions of substantial
disagreement even where bulk overlap looks fine.
Ground Truth

Axial (Center) Image



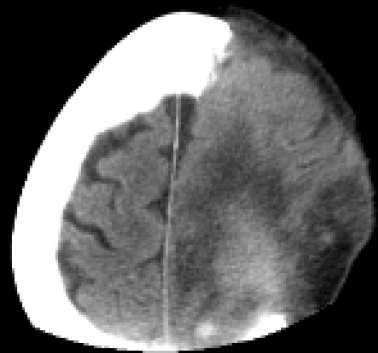

Axial (Center) Ground Truth



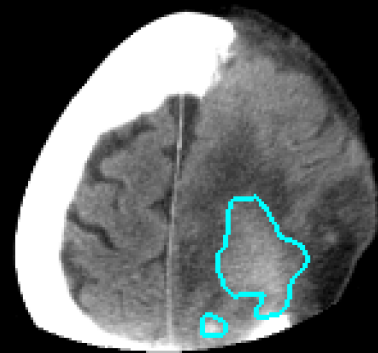

Axial (Center) Eval Composite



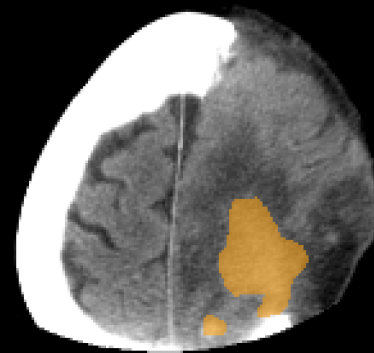

Axial (-3) Image



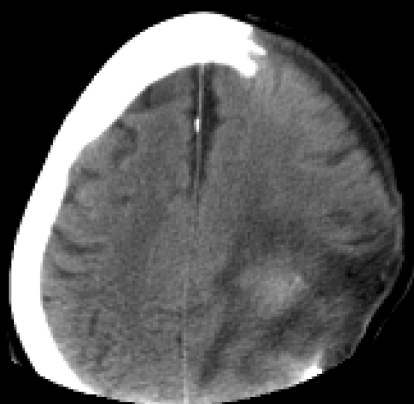

Axial (-3) Ground Truth



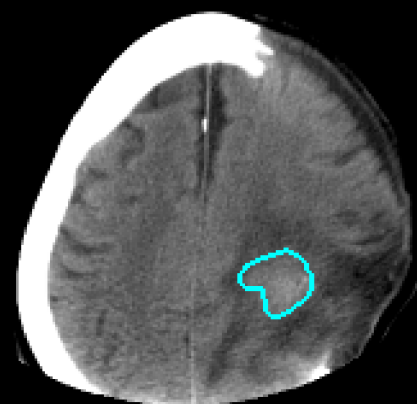

Axial (-3) Eval Composite

