Axial (+3) Image



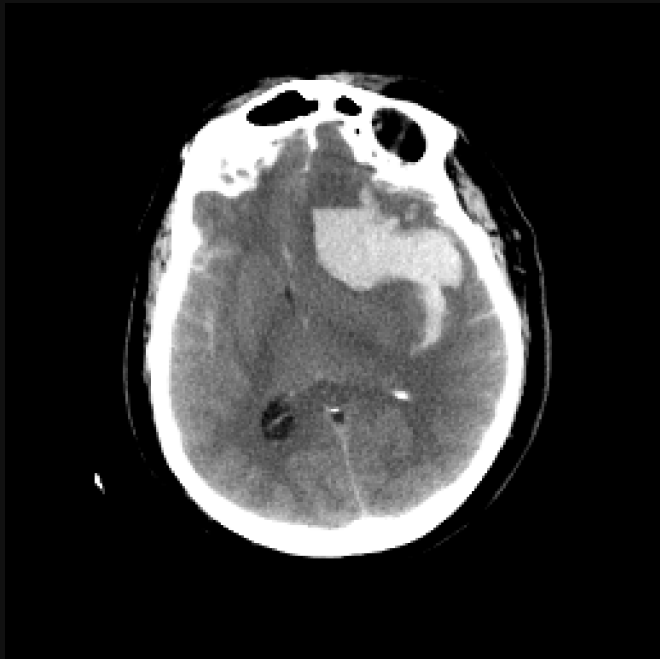

Axial (+3) Ground Truth



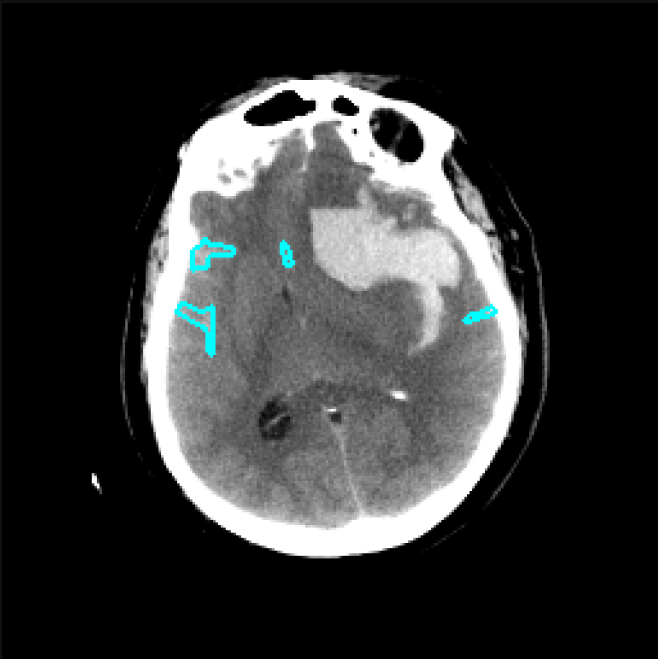

Axial (+3) Eval Composite



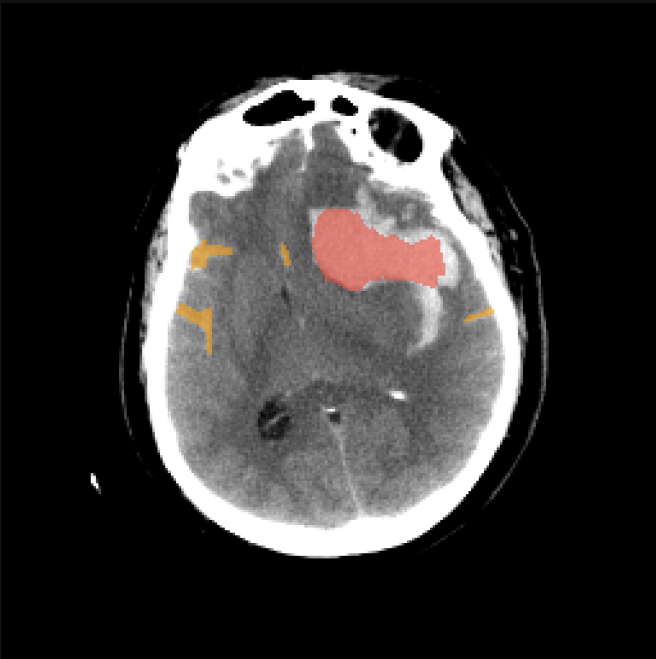

Patient: BHSD_0174
Dice: 0.0538 | IoU: 0.0276
Prec: 0.0494 | Rec: 0.0591 | Spec: 0.9978
TP:484 FP:9315 FN:7708 TN:4176797

GT Vol: 39.06 mL | Pred Vol: 46.73 mL
RVD: +19.6%
HD95: 79.71 mm | ASSD: 29.73 mm

Lesions GT/Pred: 13/11
Lesion Sens/Prec: 0.00/0.00

Optimal Thresh: 0.30 (Dice 0.0555)

Diagnosis:
Severe over-segmentation; spurious false-positive clusters present.
True Positive: Missed 13 of 13 distinct hemorrhage foci entirely, despite
False Positive: Bulk overlap on the detected ones. Boundary distance is large
(HD95 = 79.7mm), indicating localized regions of substantial disagreement
False Negative: even where bulk overlap looks fine.
Ground Truth

Axial (Center) Image



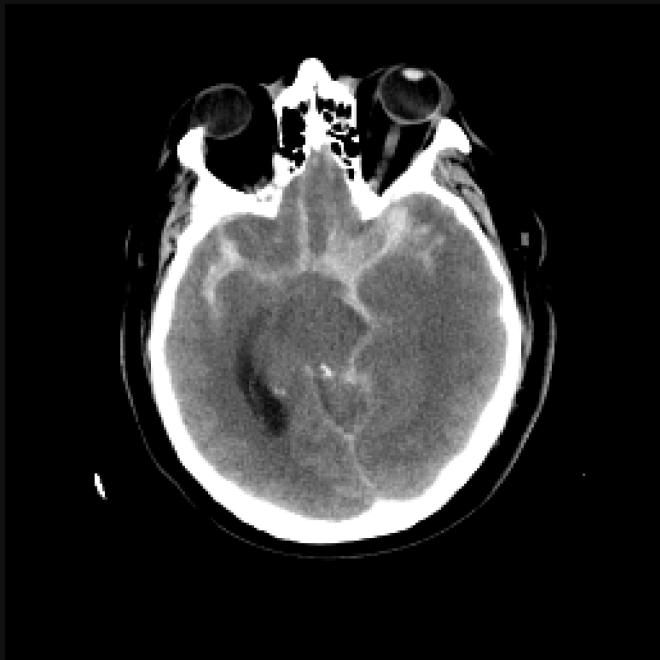

Axial (Center) Ground Truth



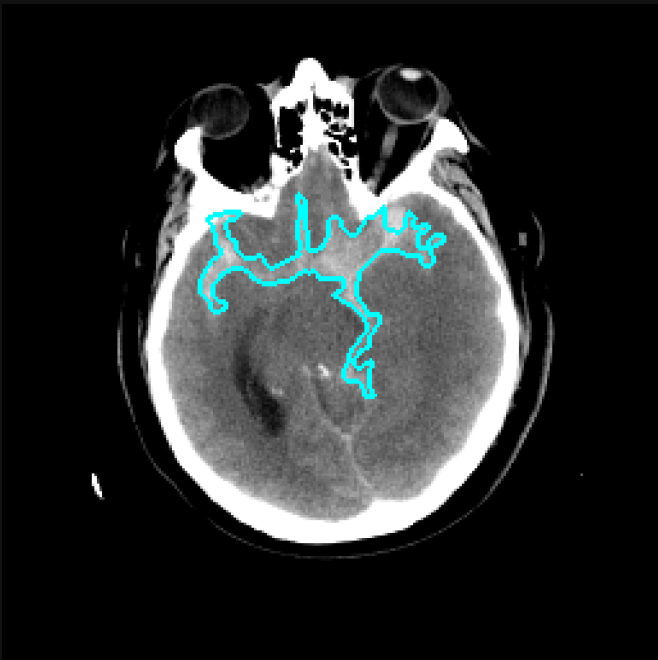

Axial (Center) Eval Composite



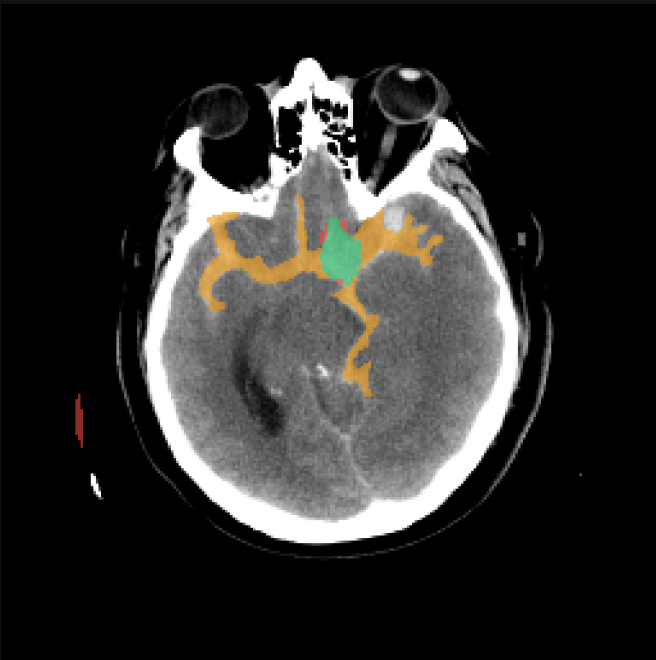

Axial (-3) Image



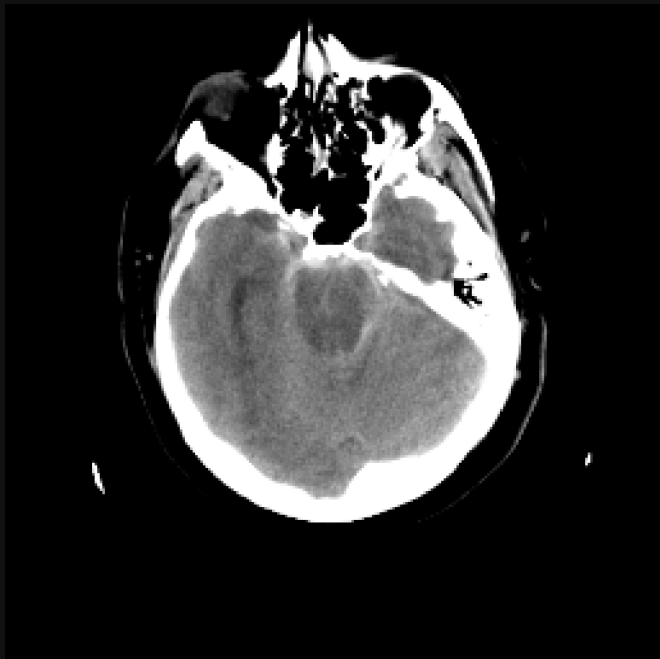

Axial (-3) Ground Truth



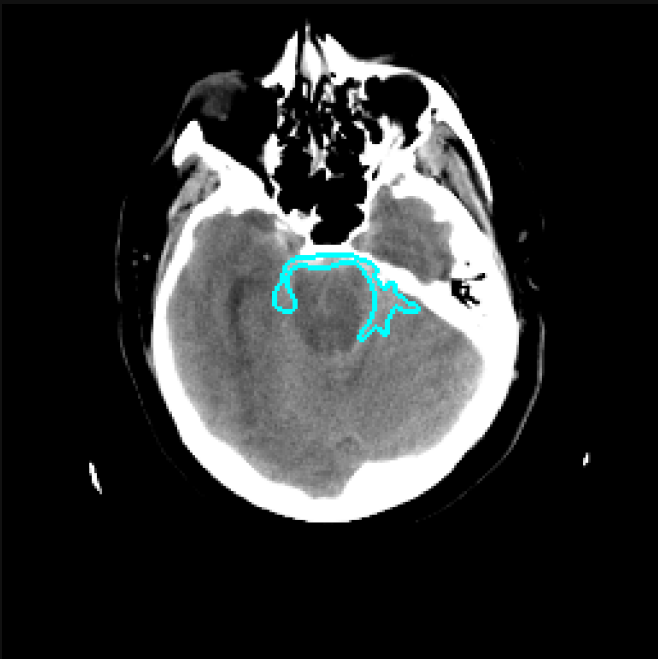

Axial (-3) Eval Composite

