Axial (+3) Image



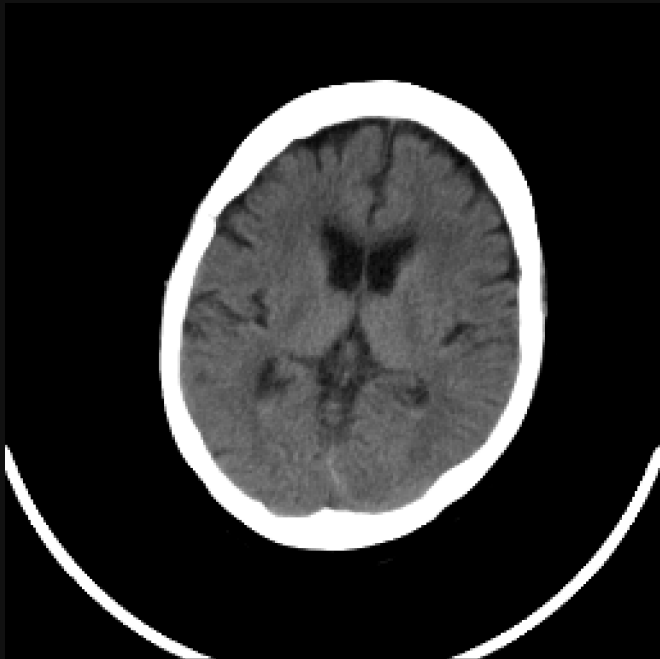

Axial (+3) Ground Truth



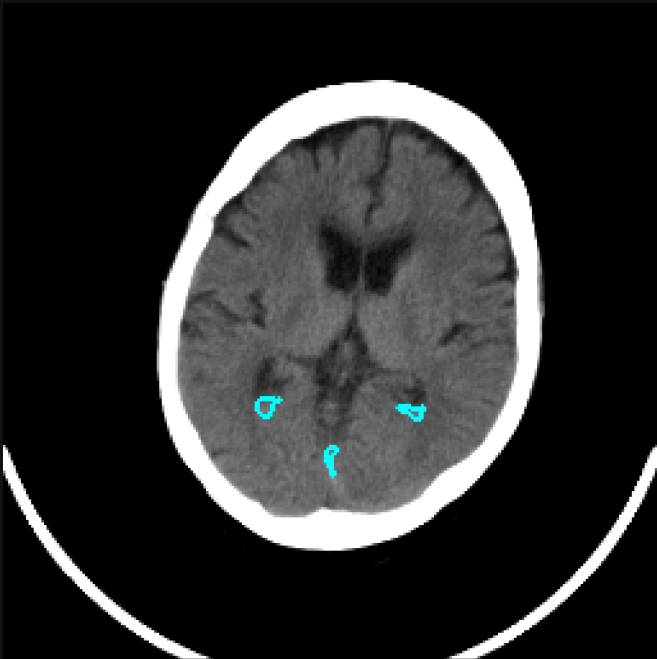

Axial (+3) Eval Composite



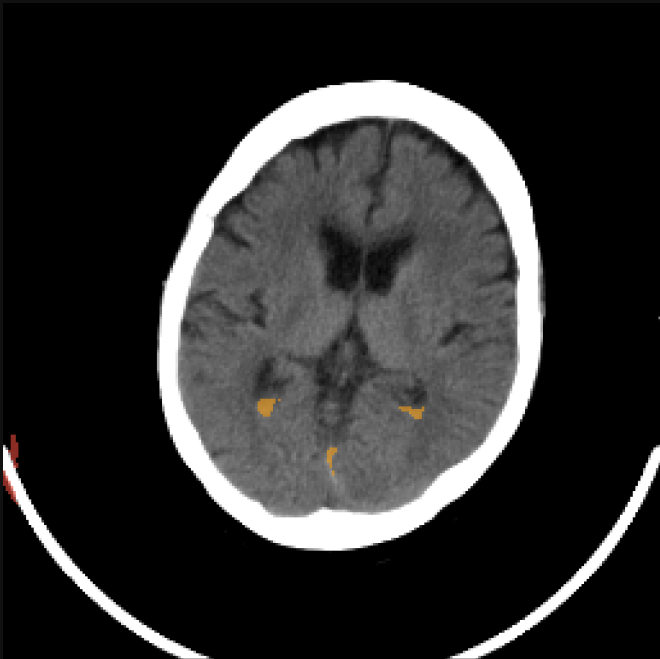

Patient: BHSD_0175
Dice: 0.0000 | IoU: 0.0000
Prec: 0.0000 | Rec: 0.0000 | Spec: 0.9995
TP:0 FP:2120 FN:957 TN:4191227

GT Vol: 4.56 mL | Pred Vol: 10.11 mL
RVD: +121.5%
HD95: 163.09 mm | ASSD: 105.75 mm

Lesions GT/Pred: 5/1
Lesion Sens/Prec: 0.00/0.00

Optimal Thresh: 0.30 (Dice 0.0000)

Diagnosis:
Severe over-segmentation; spurious false-positive clusters present.
Multi-focal case: missed 5 of 5 distinct hemorrhage foci entirely, despite
distant false-positive overlap on the detected ones. Boundary distance is
large (HD95=163.1mm), indicating localized regions of substantial
disagreement even where bulk overlap looks fine.

Legend:
True Positive
False Positive
False Negative
Ground Truth

Axial (Center) Image



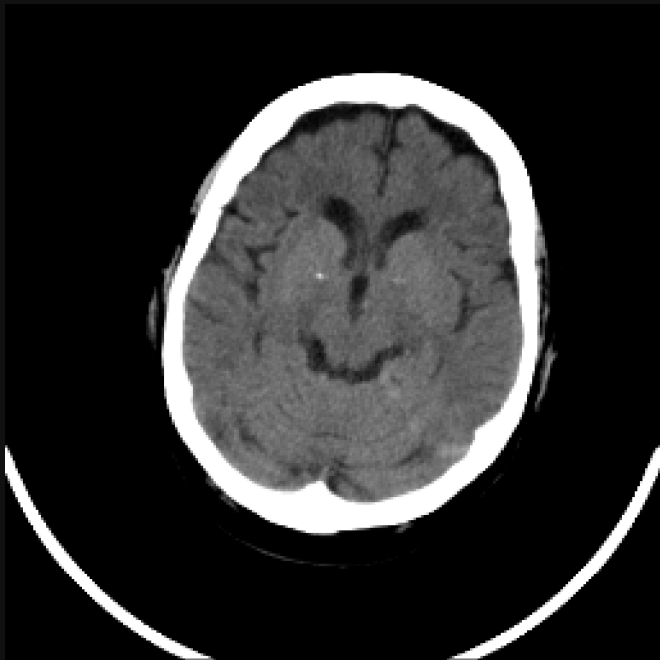

Axial (Center) Ground Truth



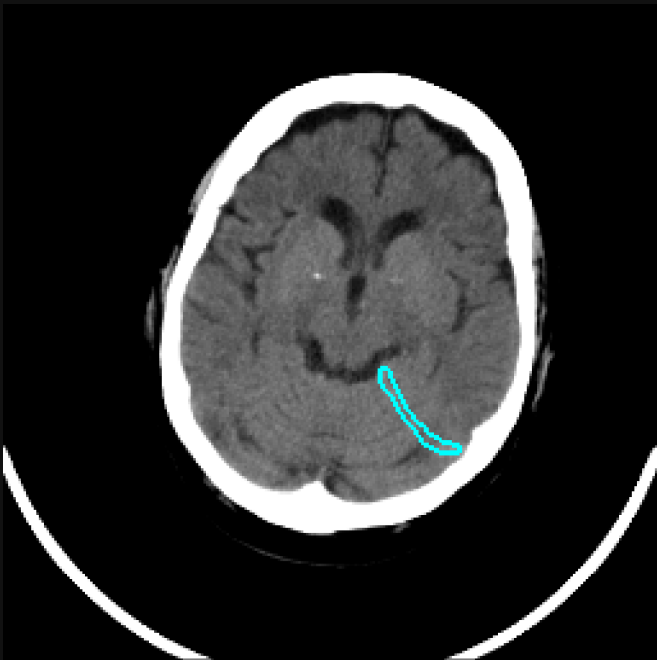

Axial (Center) Eval Composite



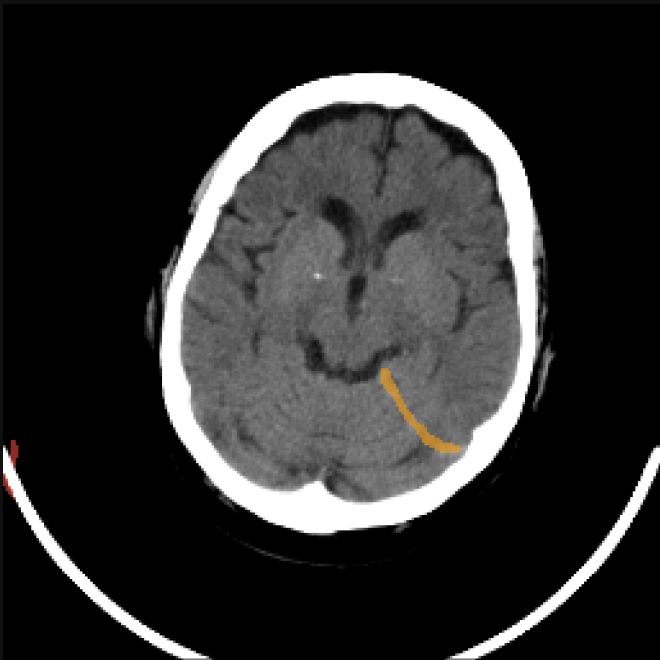

Axial (-3) Image



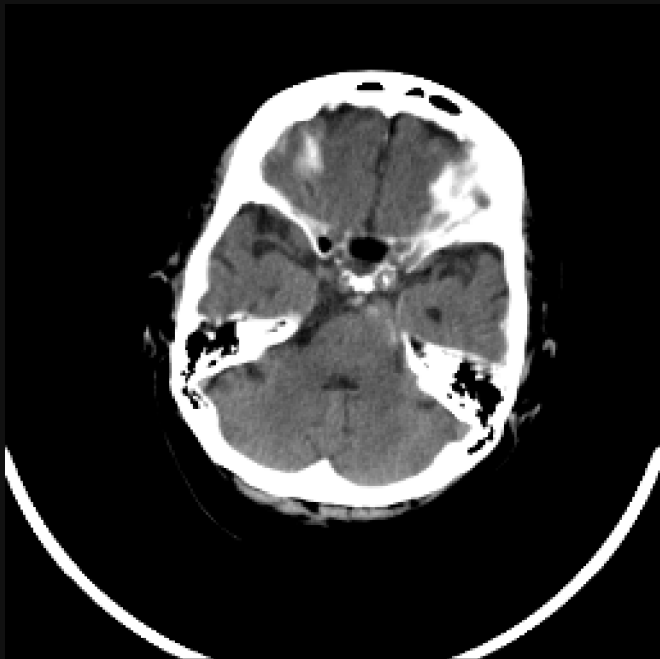

Axial (-3) Ground Truth



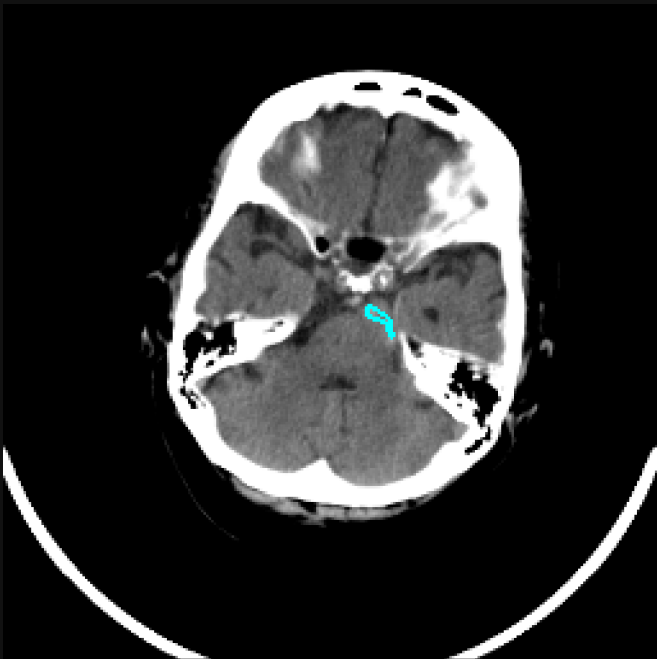

Axial (-3) Eval Composite

