

Axial (+3) Image



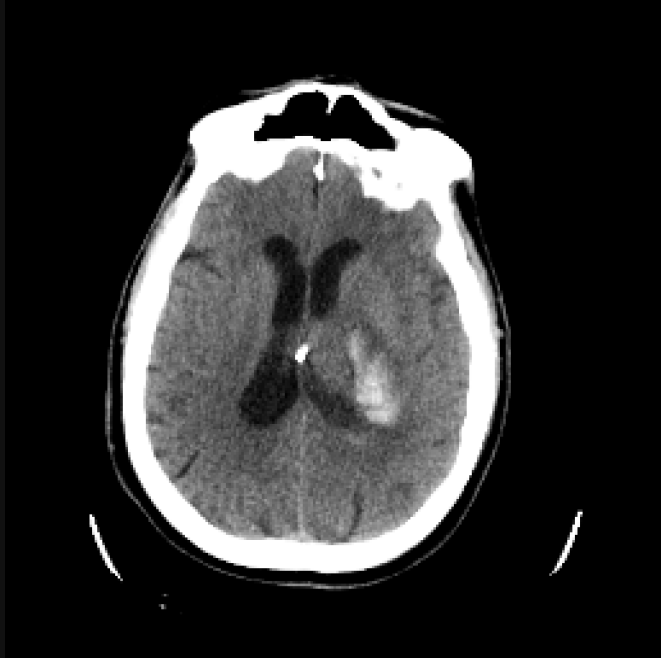

Axial (+3) Ground Truth



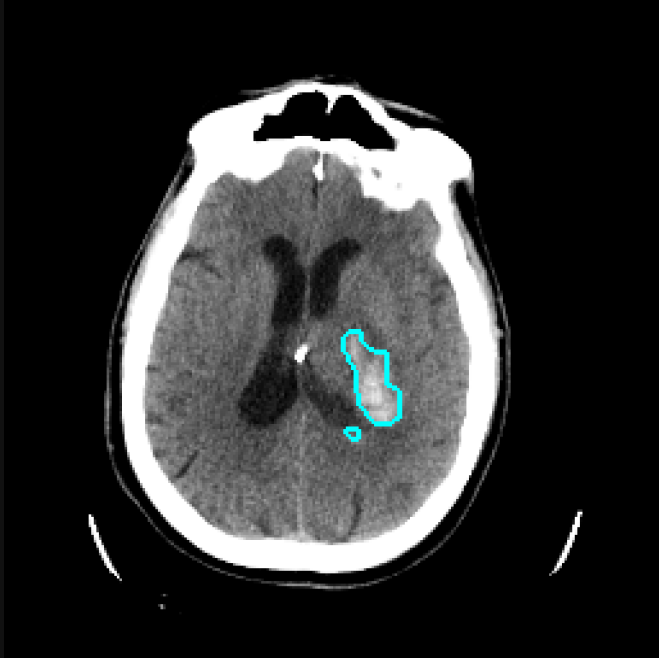

Axial (+3) Eval Composite



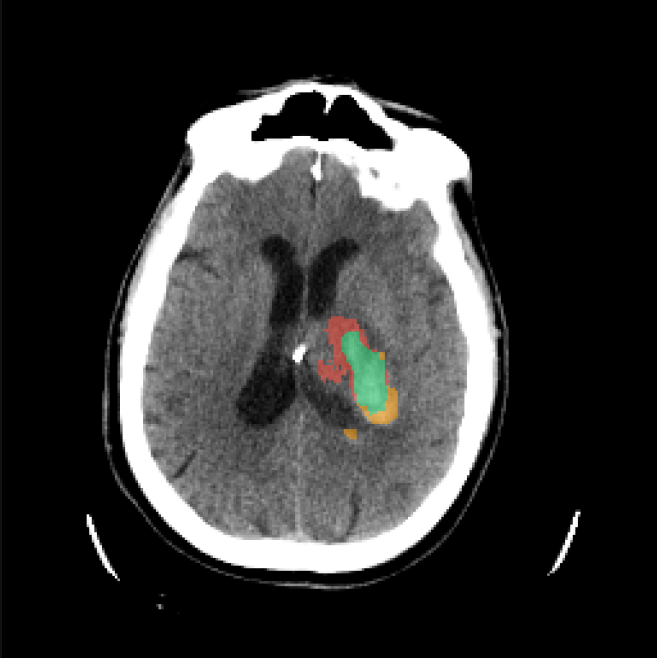

Patient: BHSD_0176
Dice: 0.5545 | IoU: 0.3836
Prec: 0.5887 | Rec: 0.5241 | Spec: 0.9992
TP:4587 FP:3205 FN:4165 TN:4182347

GT Vol: 41.73 mL | Pred Vol: 37.16 mL
RVD: -11.0%
HD95: 106.79 mm | ASSD: 11.55 mm

Lesions GT/Pred: 4/5
Lesion Sens/Prec: 0.25/0.20

Optimal Thresh: 0.70 (Dice 0.5605)

Diagnosis:
Moderate agreement with mixed boundary discrepancies. Multi-focal case:
missed 3 of 4 distinct hemorrhage foci entirely, despite decent voxel-level
c - a false positive detected ones. Boundary distance is large
(HD95=106.8mm), indicating localized regions of substantial disagreement
even where bulk overlap looks fine.

Legend:
True Positive
False Positive
False Negative
Ground Truth

Axial (Center) Image



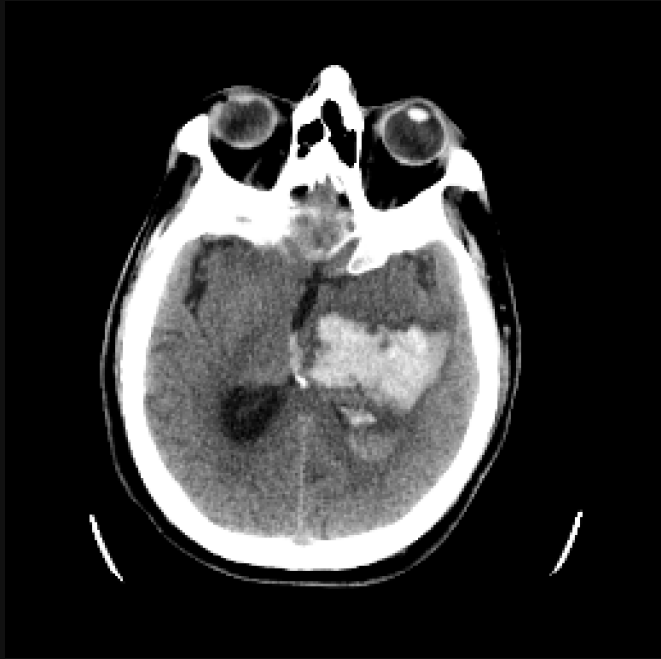

Axial (Center) Ground Truth



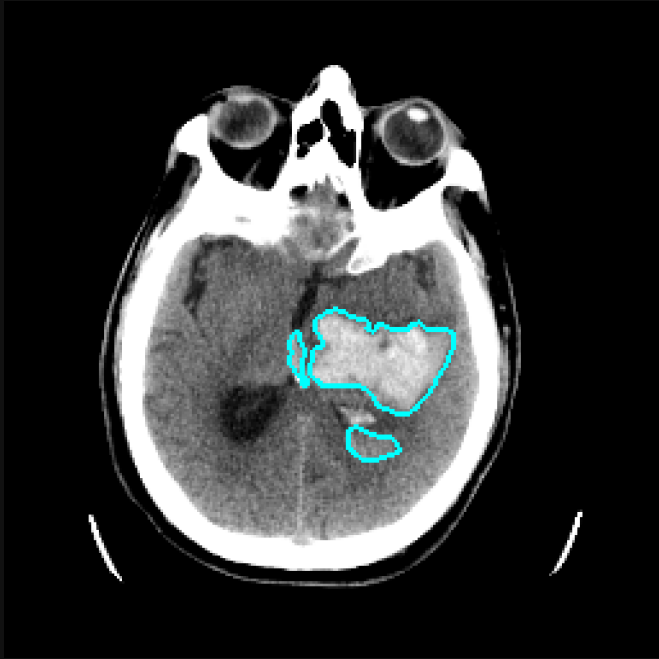

Axial (Center) Eval Composite



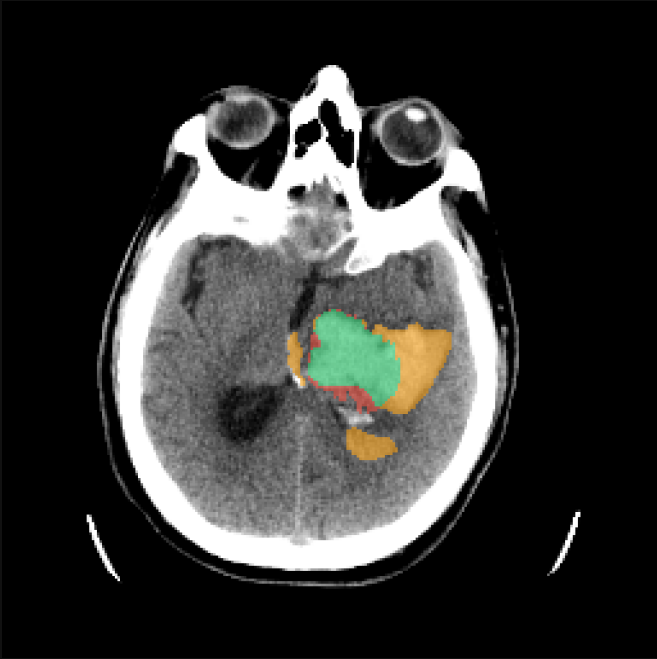

Axial (-3) Image



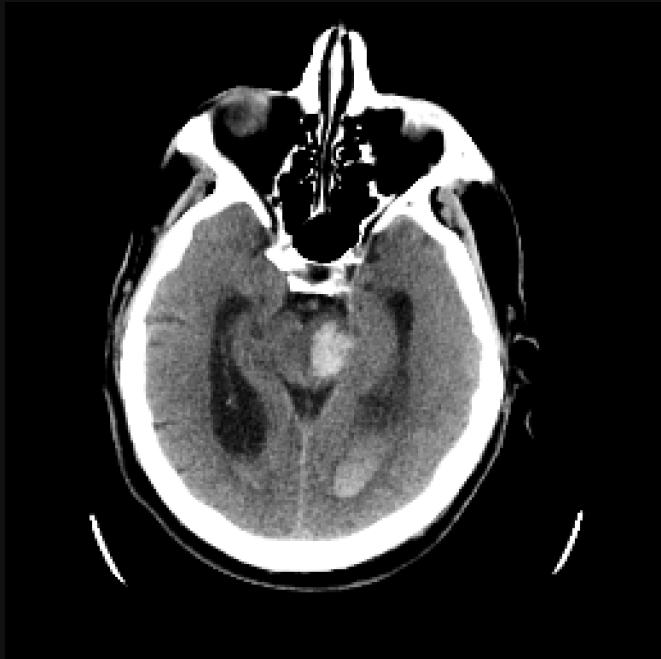

Axial (-3) Ground Truth



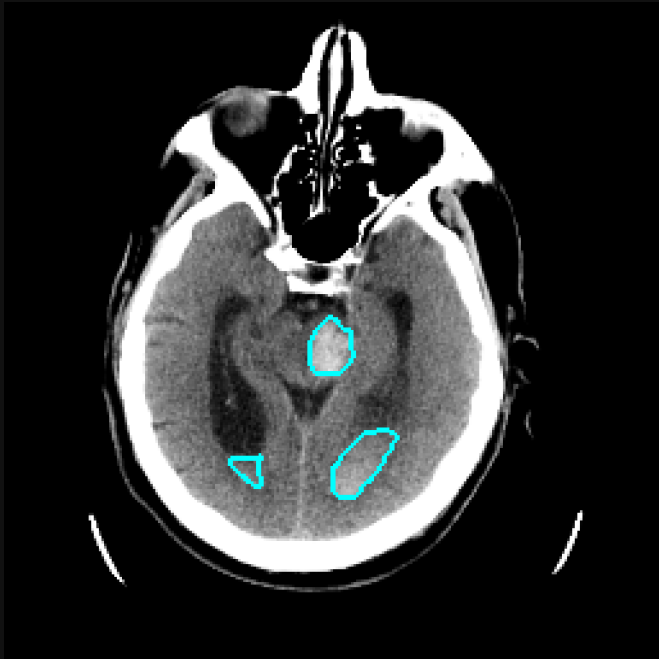

Axial (-3) Eval Composite

