

Axial (+3) Image



Axial (+3) Ground Truth



Axial (+3) Eval Composite



Patient: BHSD_0177
Dice: 0.2737 | IoU: 0.1585
Prec: 0.2111 | Rec: 0.3888 | Spec: 0.9988
TP:1293 FP:4831 FN:2033 TN:4186147

GT Vol: 15.73 mL | Pred Vol: 28.97 mL
RVD: +84.1%
HD95: 55.69 mm | ASSD: 6.34 mm

Lesions GT/Pred: 2/2
Lesion Sens/Prec: 0.50/0.50

Optimal Thresh: 0.70 (Dice 0.2823)

Diagnosis:
Severe over-segmentation; spurious false-positive clusters present.
Multi-focus case! Missed 1 of 2 distinct hemorrhage foci entirely, despite
boundary overlap on the detected ones. Boundary distance is
large (HD95 = 55.7mm), indicating localized regions of substantial
disagreement even where bulk overlap looks fine.

Axial (Center) Image



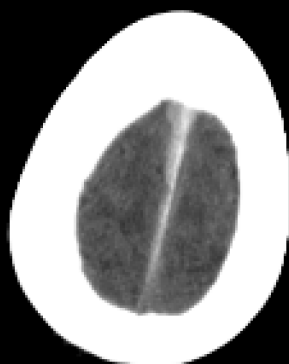

Axial (Center) Ground Truth



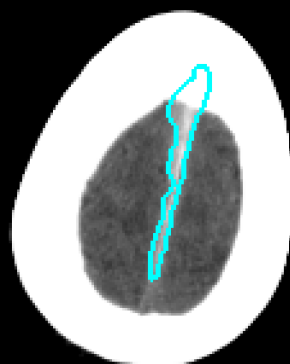

Axial (Center) Eval Composite



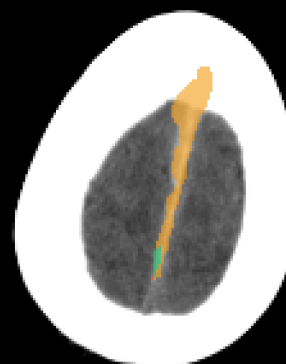

Axial (-3) Image



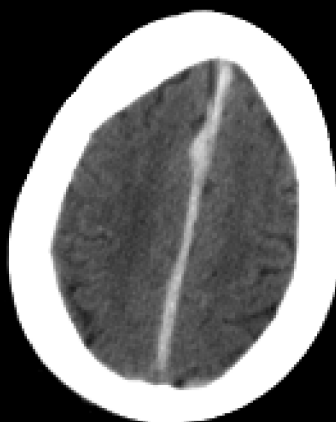

Axial (-3) Ground Truth



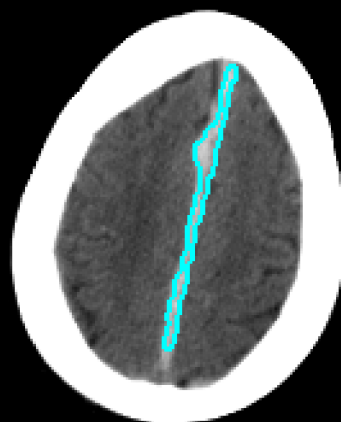

Axial (-3) Eval Composite

