Axial (+3) Image



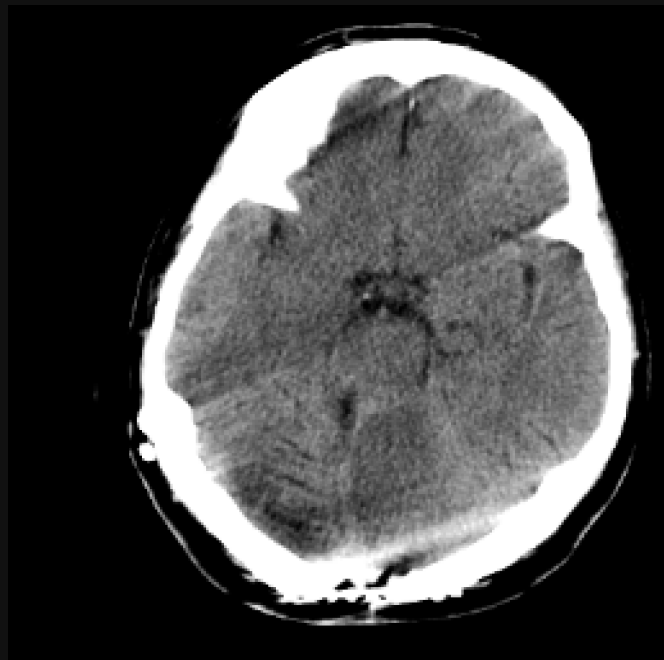

Axial (+3) Ground Truth



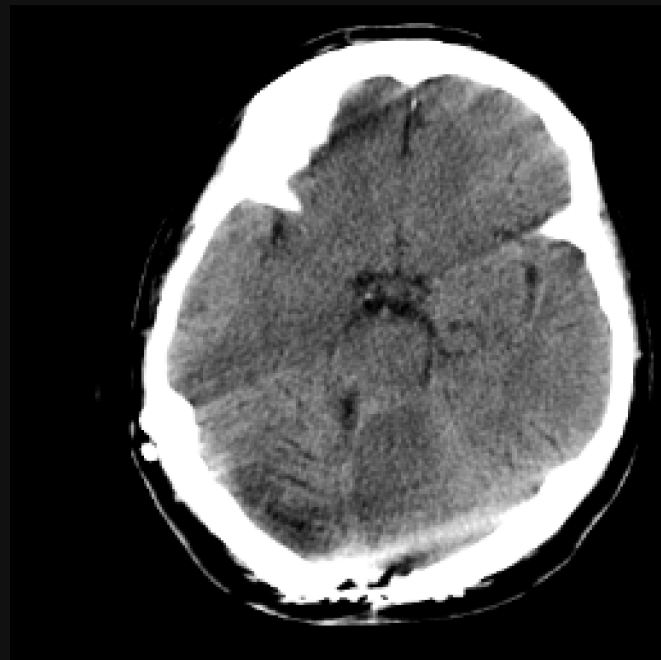

Axial (+3) Eval Composite



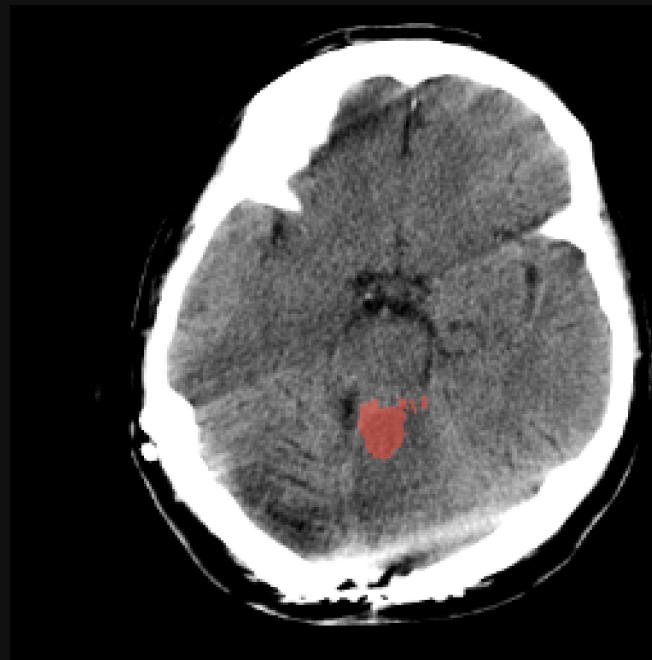

Patient: BHSD_0179
 Dice: 0.6240 | IoU: 0.4534
 Prec: 0.6044 | Rec: 0.6448 | Spec: 0.9995
 TP:3190 FP:2088 FN:1757 TN:4187269

GT Vol: 13.63 mL | Pred Vol: 14.54 mL
 RVD: +6.7%
 HD95: 14.98 mm | ASSD: 4.60 mm

Lesions GT/Pred: 1/4
 Lesion Sens/Prec: 1.00/0.25

Optimal Thresh: 0.70 (Dice 0.6271)

Diagnosis:
 Moderate agreement with mixed boundary discrepancies. Boundary distance is large (HD95=15.0mm), indicating localized regions of substantial disagreement even where bulk overlap looks fine.

True Positive
 False Positive
 False Negative
 Ground Truth

Axial (Center) Image



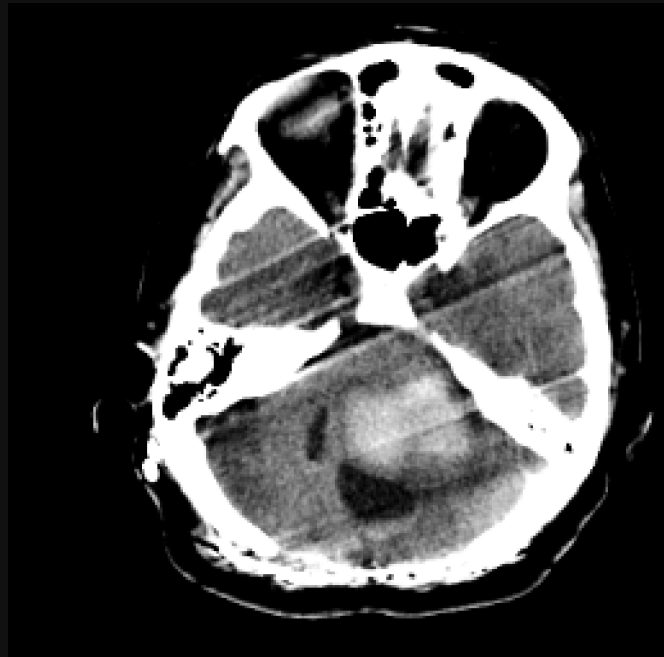

Axial (Center) Ground Truth



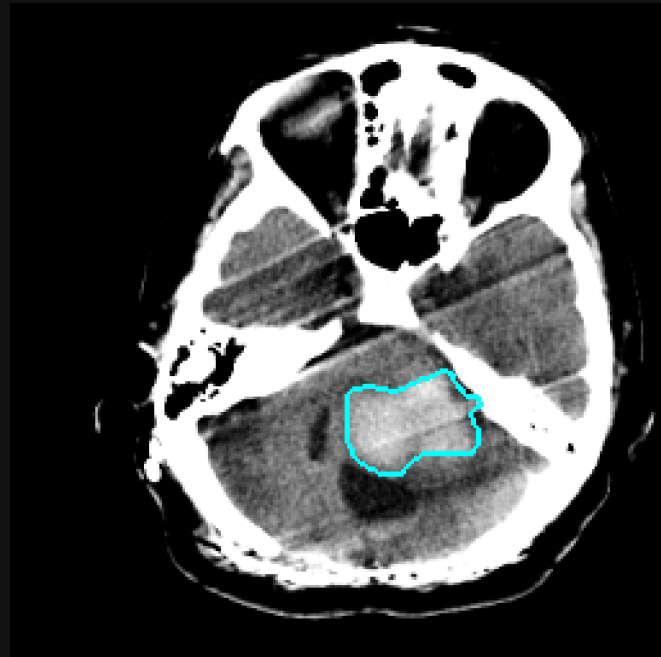

Axial (Center) Eval Composite



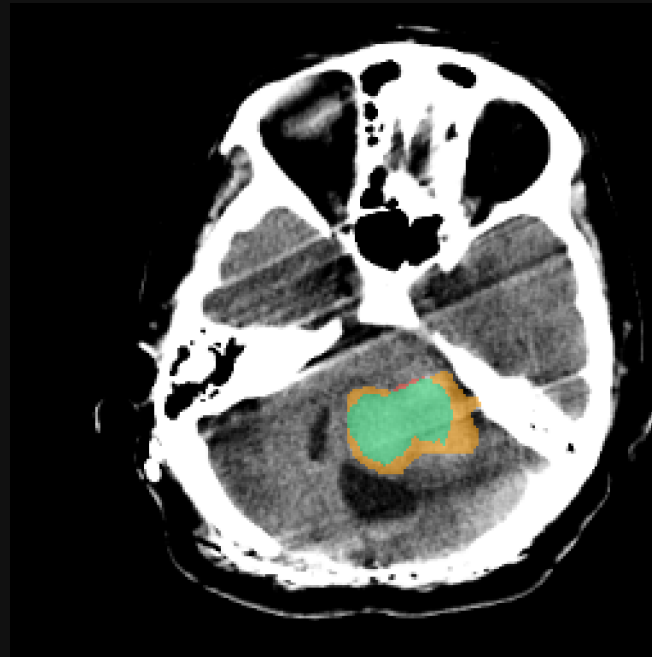

Axial (-3) Image



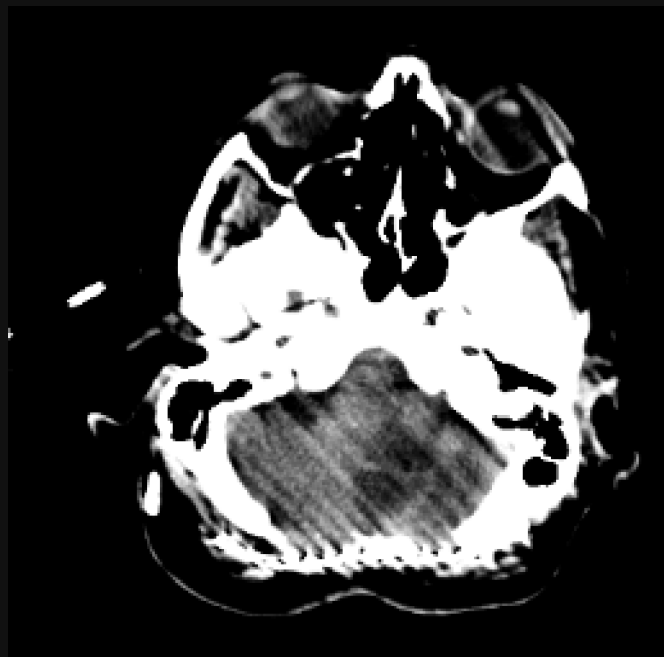

Axial (-3) Ground Truth



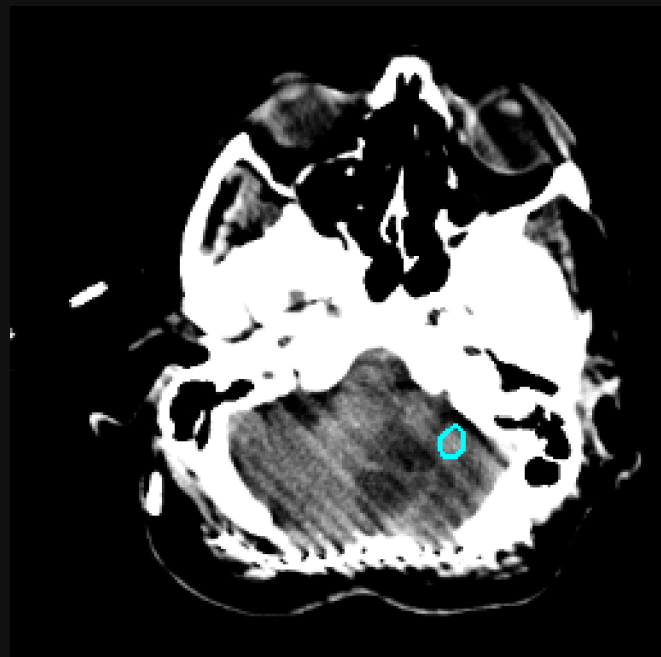

Axial (-3) Eval Composite

