Axial (+3) Image



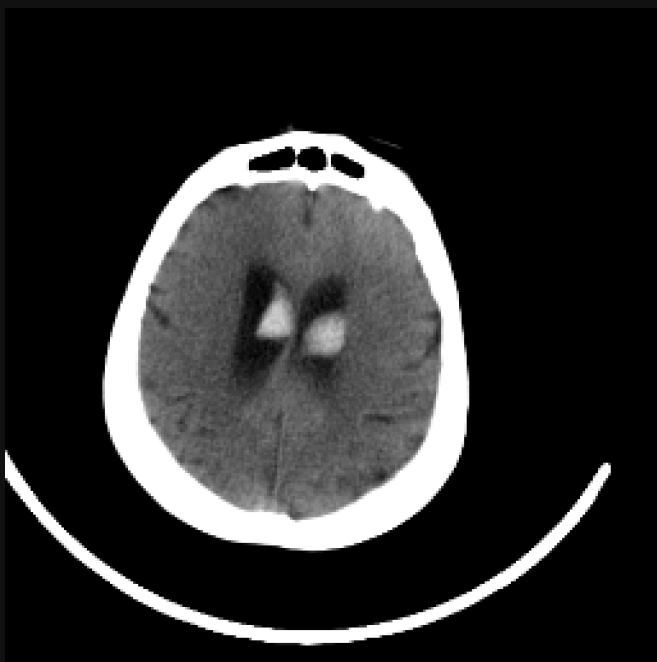

Axial (+3) Ground Truth



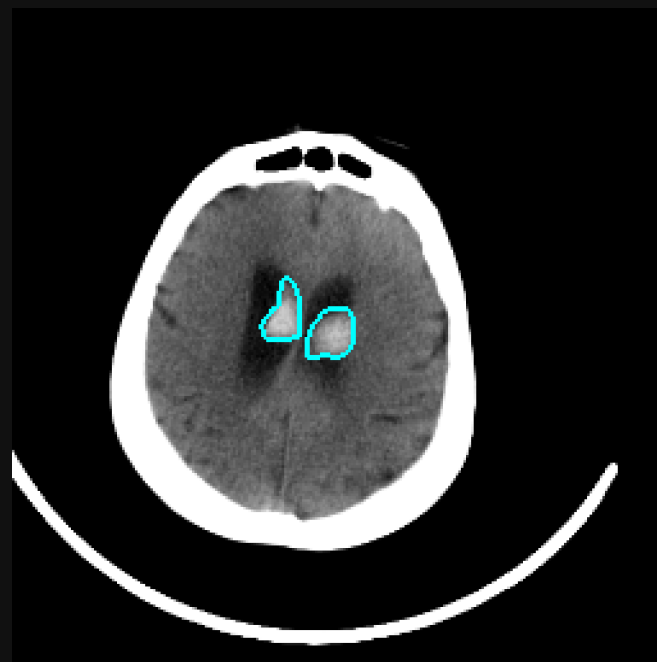

Axial (+3) Eval Composite



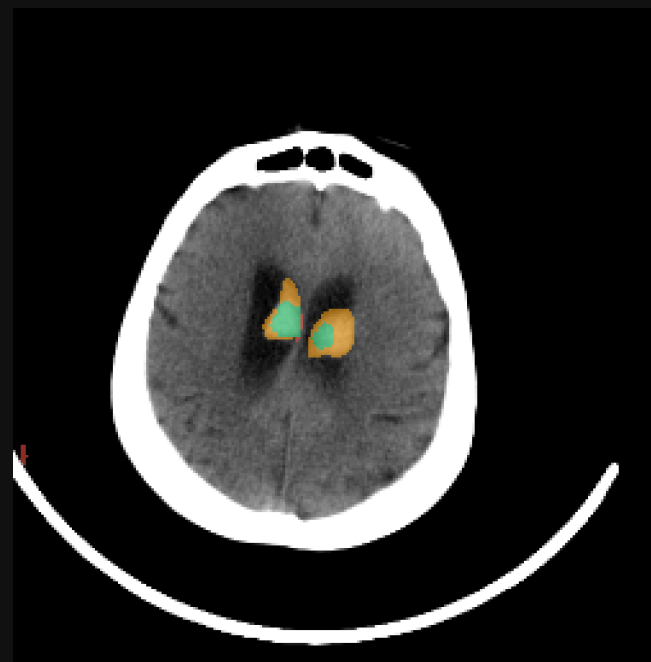

Patient: BHSD_0181
Dice: 0.4148 | IoU: 0.2617
Prec: 0.4659 | Rec: 0.3738 | Spec: 0.9993
TP:2597 FP:2977 FN:4351 TN:4184379

GT Vol: 33.13 mL | Pred Vol: 26.58 mL
RVD: -19.8%
HD95: 109.59 mm | ASSD: 18.78 mm

Lesions GT/Pred: 9/3
Lesion Sens/Prec: 0.22/0.50

Optimal Thresh: 0.50 (Dice 0.4148)

Diagnosis:
Severe under-segmentation; missed significant hemorrhage volume.
Main-foam-Base missed 7 of 9 distinct hemorrhage foci entirely, despite
c-foam-foam-level overlap on the detected ones. Boundary distance is
large (HD95 = 109.6mm), indicating localized regions of substantial
disagreement even where bulk overlap looks fine.
Ground Truth

Axial (Center) Image



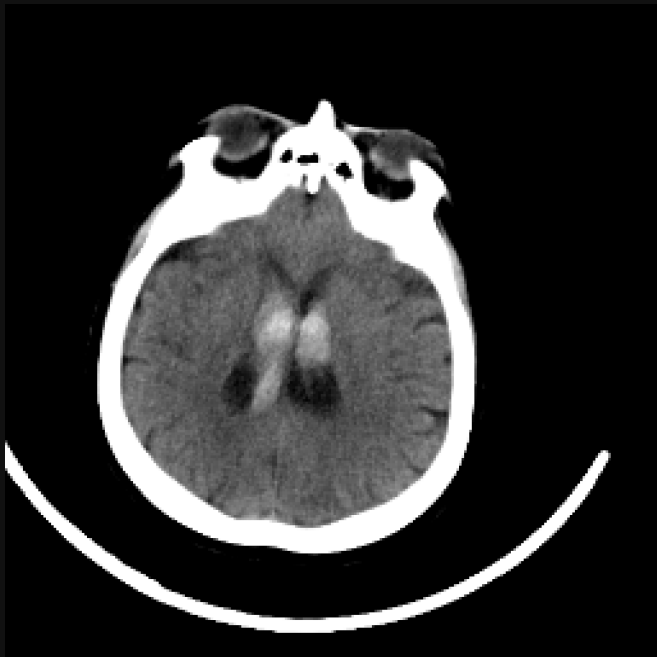

Axial (Center) Ground Truth



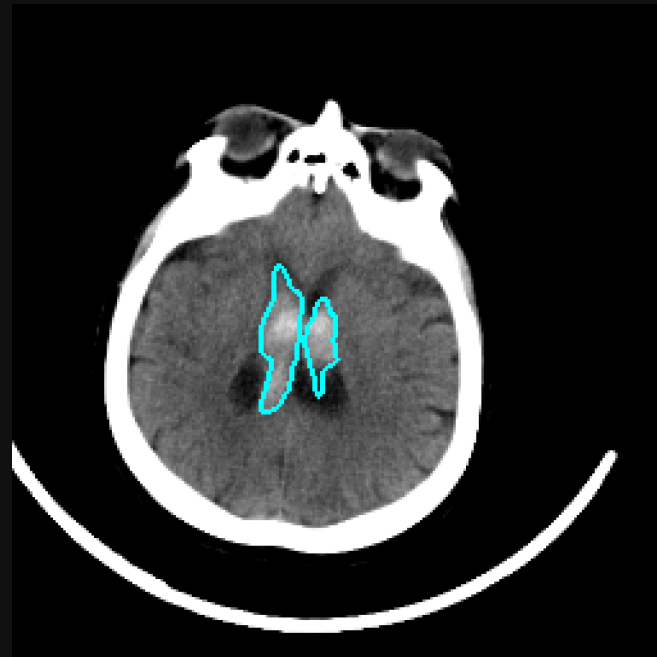

Axial (Center) Eval Composite



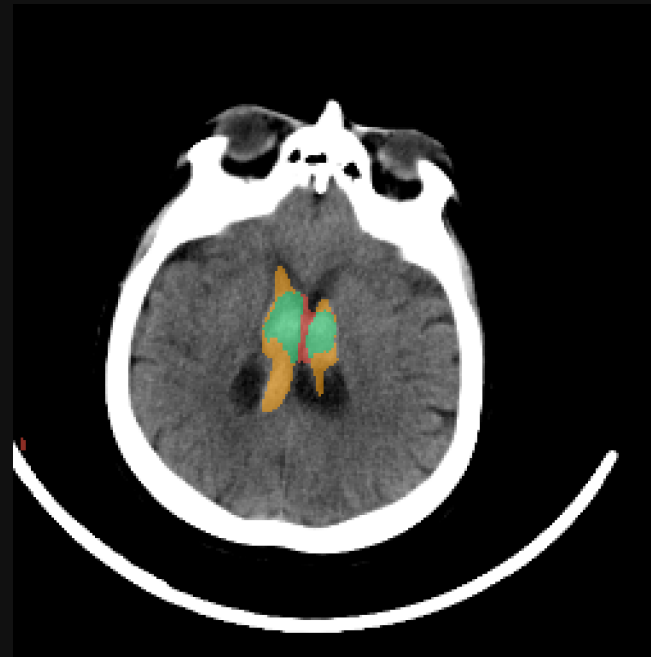

Axial (-3) Image



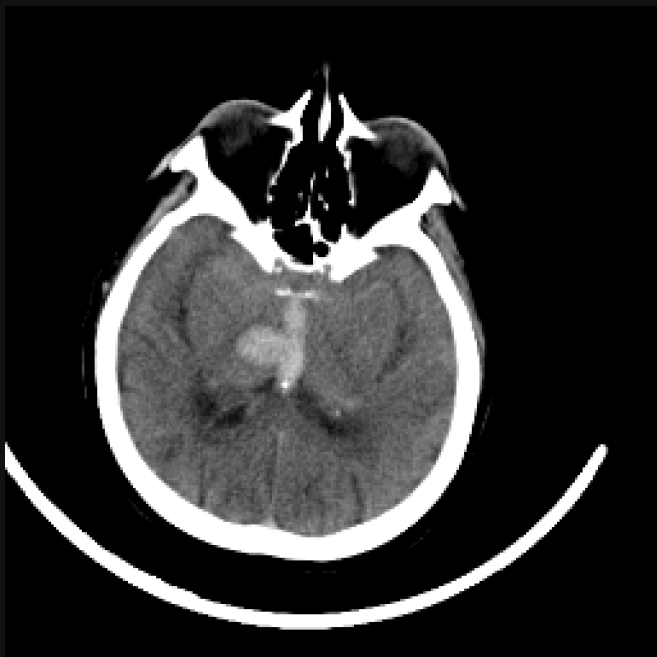

Axial (-3) Ground Truth



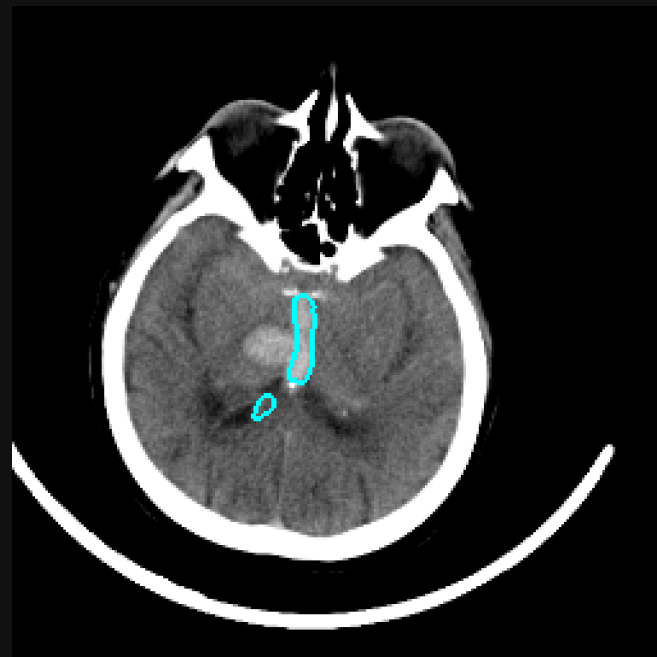

Axial (-3) Eval Composite

