Axial (+3) Image



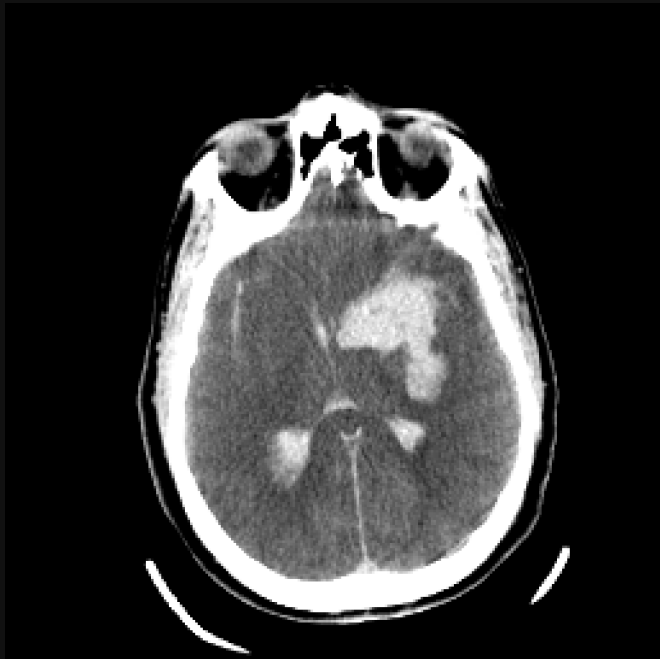

Axial (+3) Ground Truth



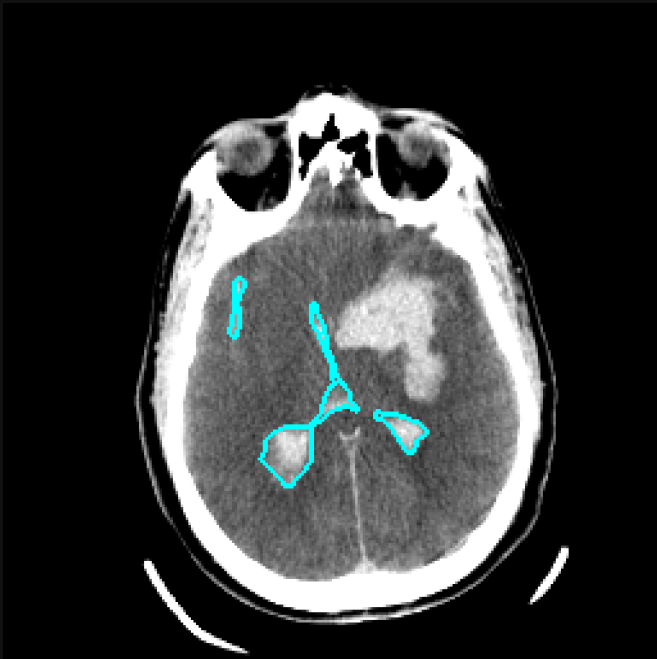

Axial (+3) Eval Composite



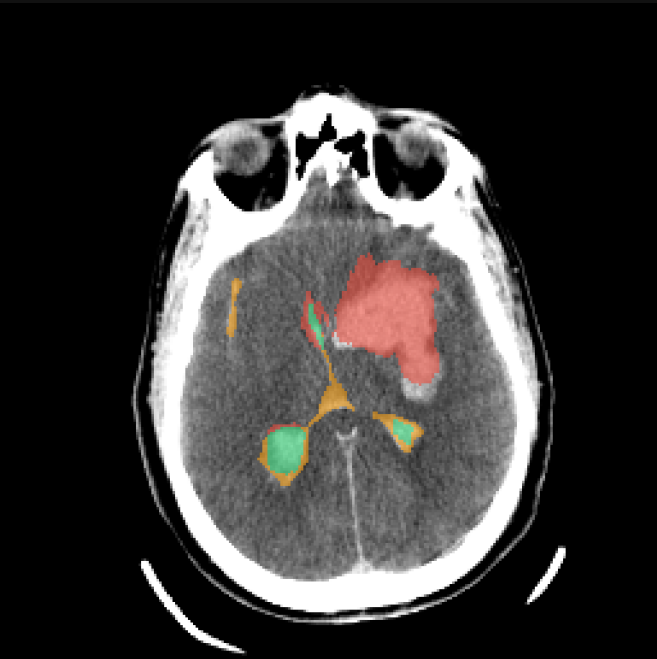

Patient: BHSD_0182
Dice: 0.2398 | IoU: 0.1363
Prec: 0.2153 | Rec: 0.2706 | Spec: 0.9972
TP:3235 FP:11789 FN:8718 TN:4170562

GT Vol: 58.60 mL | Pred Vol: 73.66 mL
RVD: +25.7%
HD95: 24.39 mm | ASSD: 10.22 mm

Lesions GT/Pred: 4/7
Lesion Sens/Prec: 0.25/0.33

Optimal Thresh: 0.30 (Dice 0.2506)

Diagnosis:
Severe over-segmentation; spurious false-positive clusters present.
Multi-focal case: missed 3 of 4 distinct hemorrhage foci entirely, despite
detrimental false overlap on the detected ones. Boundary distance is
large (HD95=24.4mm), indicating localized regions of substantial
disagreement even where bulk overlap looks fine.

Legend:
True Positive
False Positive
False Negative
Ground Truth

Axial (Center) Image



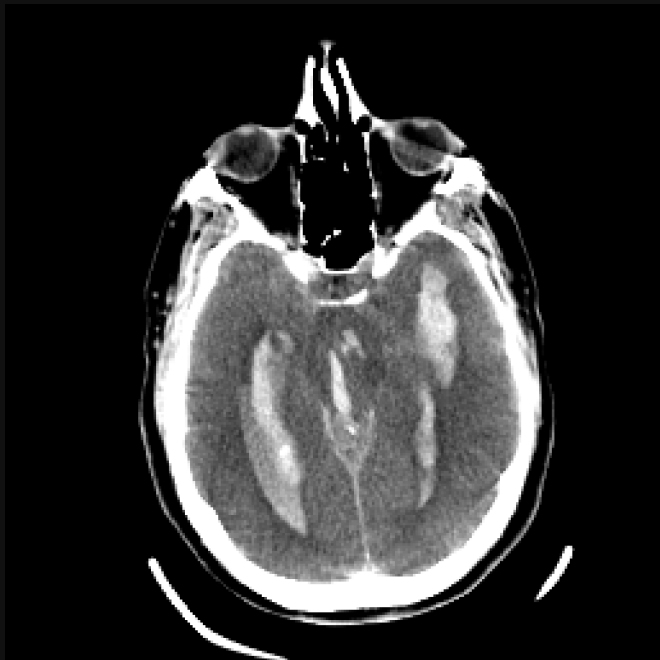

Axial (Center) Ground Truth



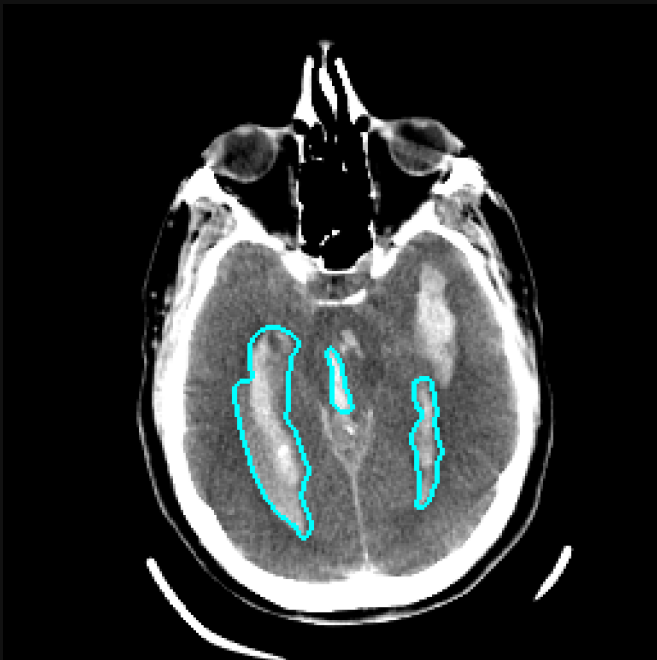

Axial (Center) Eval Composite



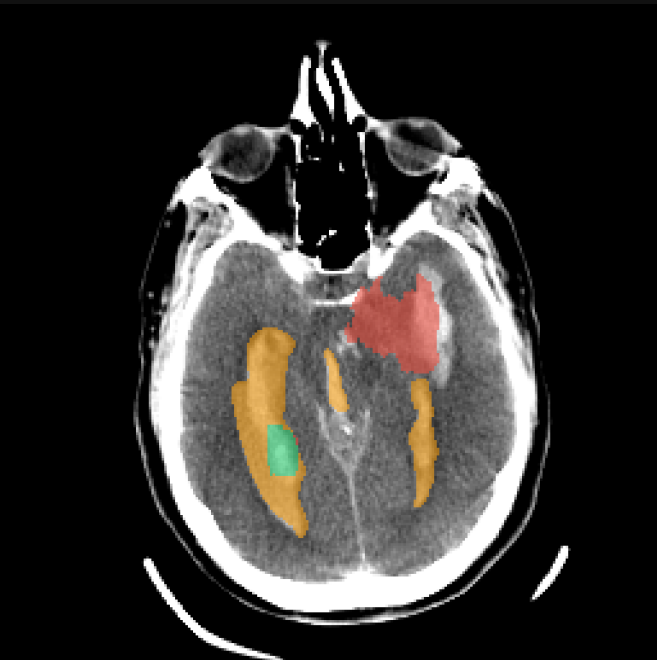

Axial (-3) Image



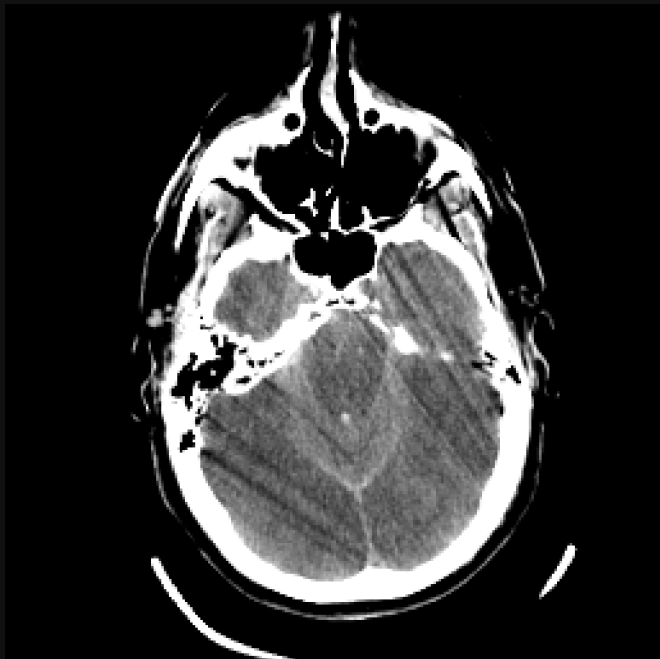

Axial (-3) Ground Truth



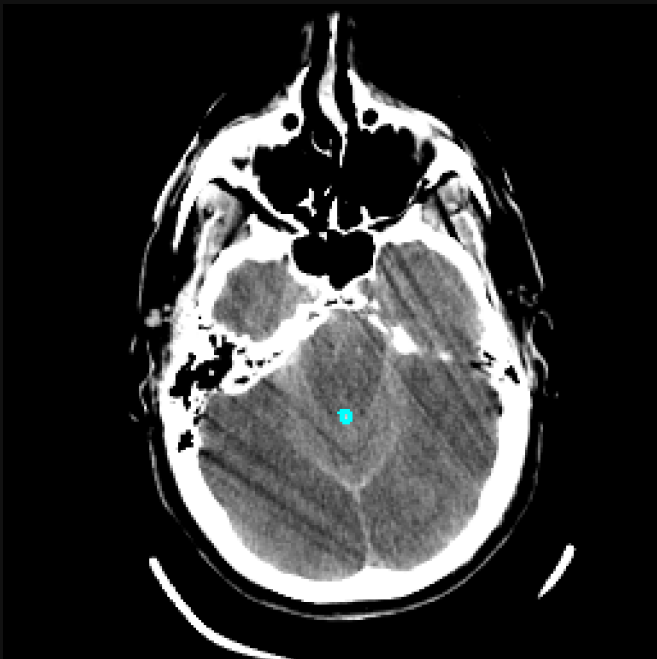

Axial (-3) Eval Composite

