Axial (+3) Image



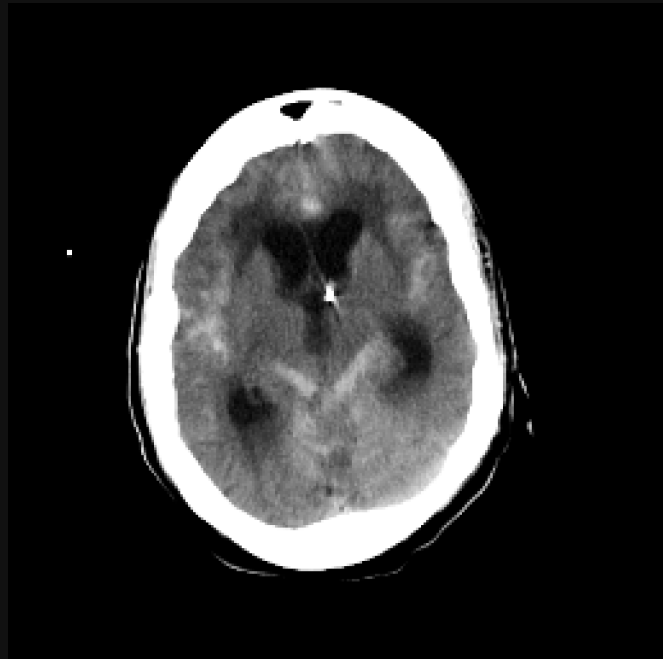

Axial (+3) Ground Truth



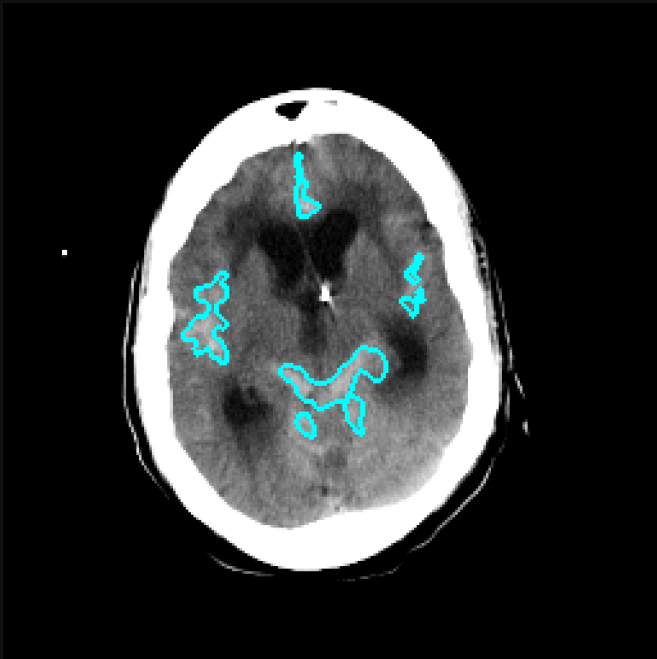

Axial (+3) Eval Composite



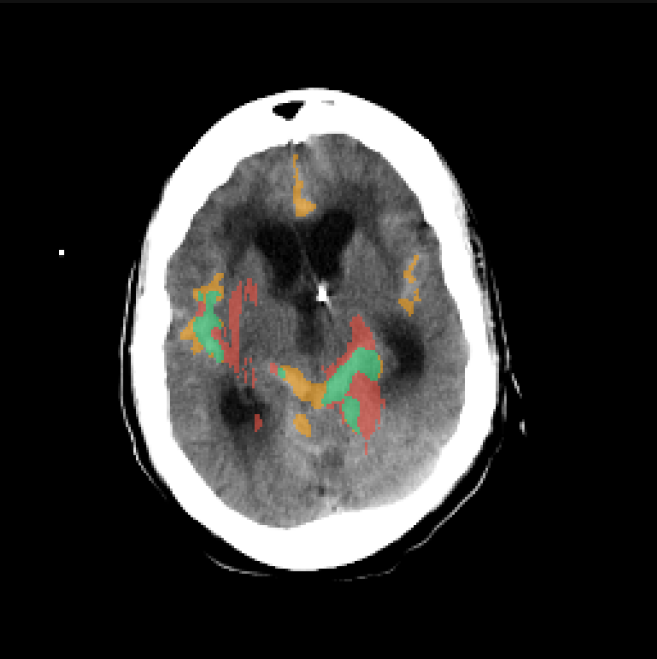

Patient: BHSD_0183
Dice: 0.2650 | IoU: 0.1527
Prec: 0.3166 | Rec: 0.2278 | Spec: 0.9987
TP:2587 FP:5583 FN:8769 TN:4177365

GT Vol: 54.15 mL | Pred Vol: 38.96 mL
RVD: -28.1%
HD95: 33.04 mm | ASSD: 6.28 mm

Lesions GT/Pred: 4/16
Lesion Sens/Prec: 0.25/0.14

Optimal Thresh: 0.30 (Dice 0.2683)

Diagnosis:
Severe under-segmentation; missed significant hemorrhage volume.
Multi-focal case: missed 3 of 4 distinct hemorrhage foci entirely, despite
detrimental false overlap on the detected ones. Boundary distance is
large (HD95=33.0mm), indicating localized regions of substantial
disagreement even where bulk overlap looks fine.

Legend:
True Positive
False Positive
False Negative
Ground Truth

Axial (Center) Image



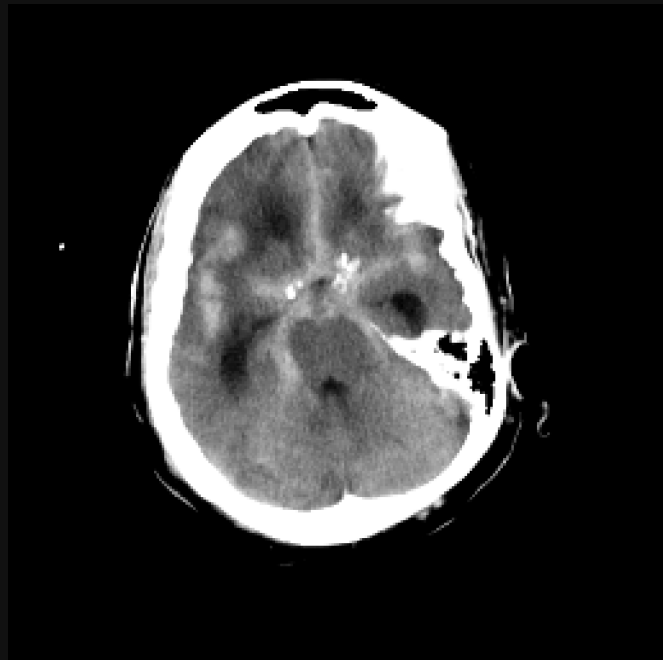

Axial (Center) Ground Truth



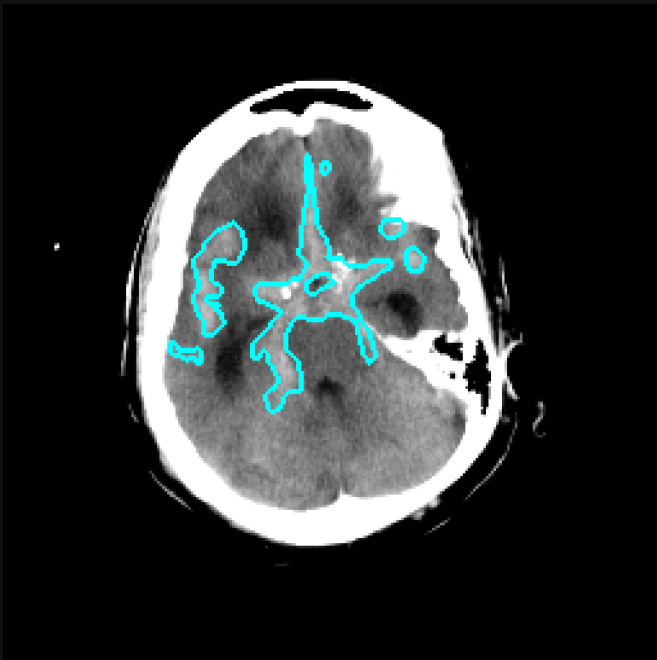

Axial (Center) Eval Composite



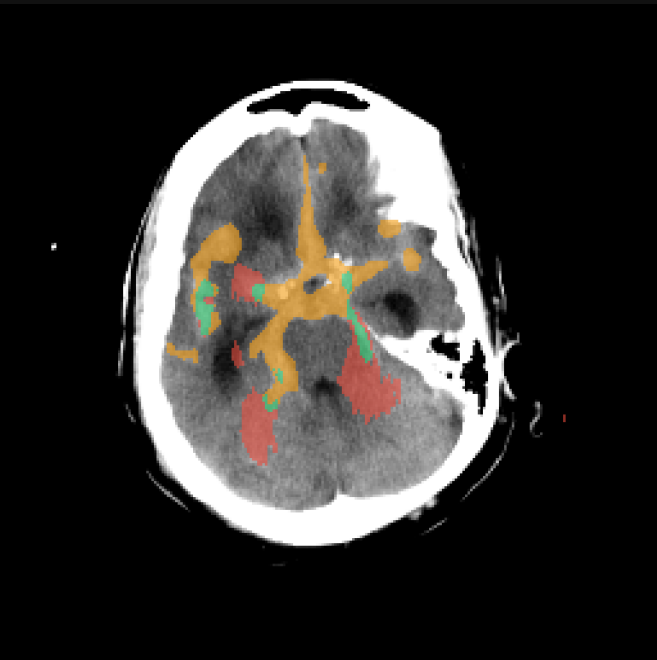

Axial (-3) Image



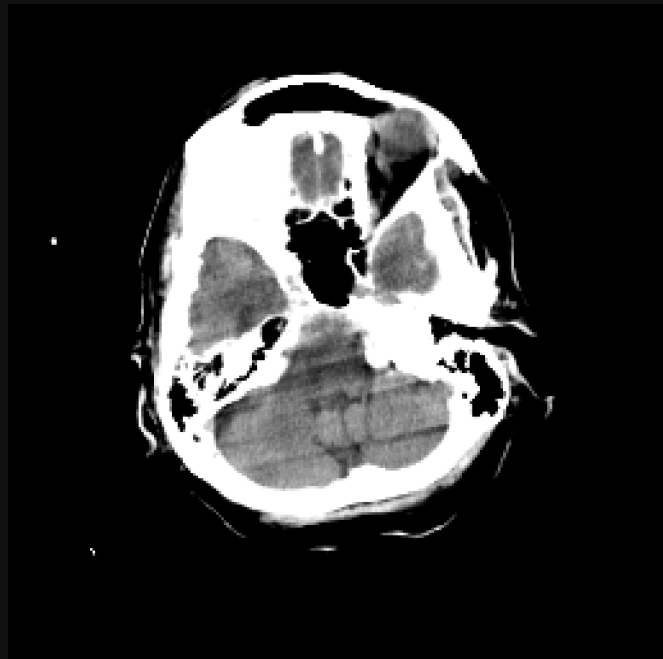

Axial (-3) Ground Truth



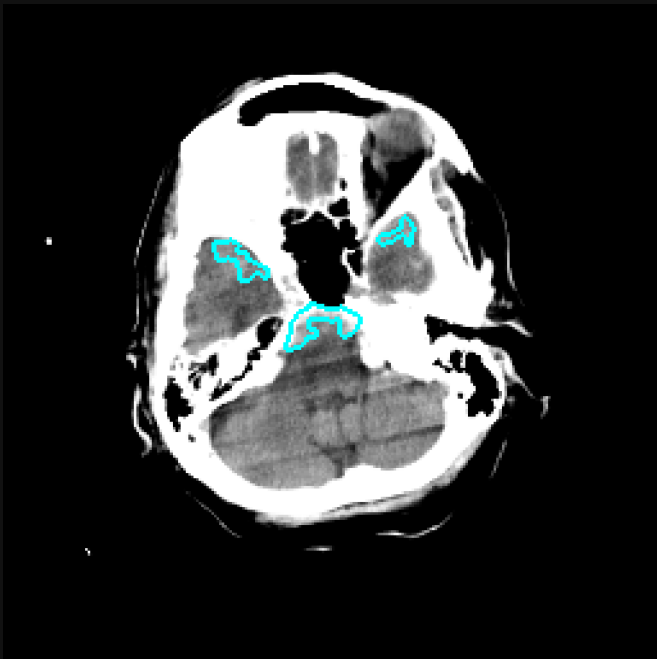

Axial (-3) Eval Composite

