Axial (+3) Image



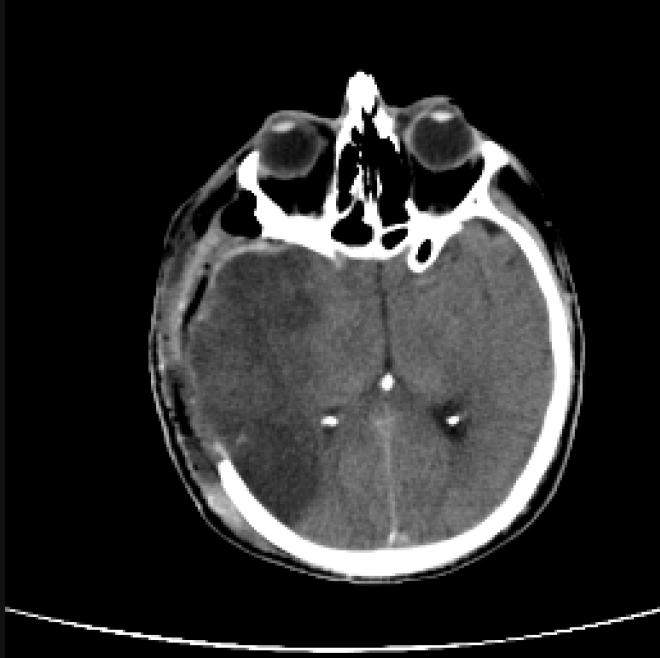

Axial (+3) Ground Truth



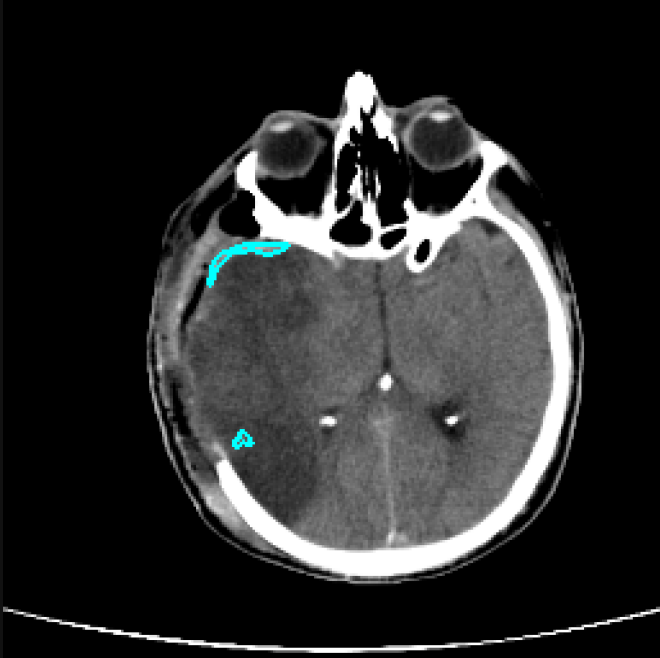

Axial (+3) Eval Composite



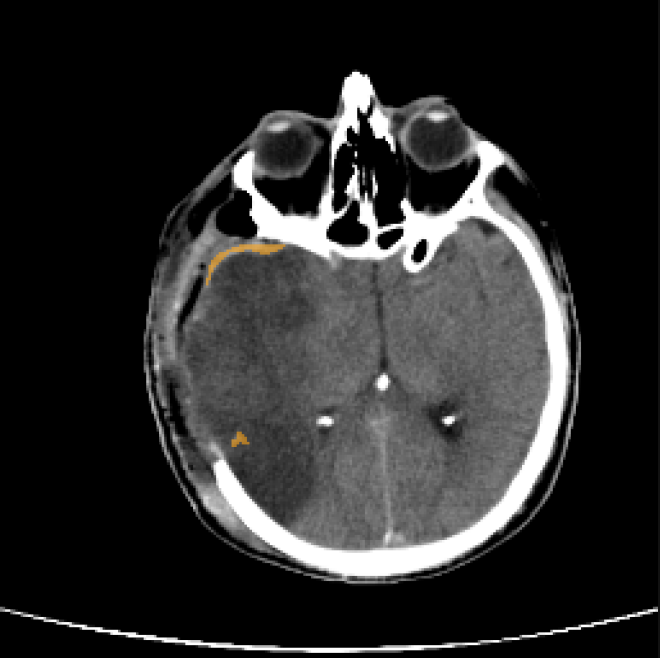

Patient: BHSD_0184
Dice: 0.0000 | IoU: 0.0000
Prec: 0.0000 | Rec: 0.0000 | Spec: 0.9995
TP:0 FP:2247 FN:941 TN:4191116

GT Vol: 4.49 mL | Pred Vol: 10.71 mL
RVD: +138.8%
HD95: 87.97 mm | ASSD: 42.21 mm

Lesions GT/Pred: 5/7
Lesion Sens/Prec: 0.00/0.00

Optimal Thresh: 0.30 (Dice 0.0000)

Diagnosis:
Severe over-segmentation; spurious false-positive clusters present.
Multi-focal case: missed 5 of 5 distinct hemorrhage foci entirely, despite
detrimental false overlap on the detected ones. Boundary distance is
large (HD95=88.0mm), indicating localized regions of substantial
disagreement even where bulk overlap looks fine.

Legend:
True Positive
False Positive
False Negative
Ground Truth

Axial (Center) Image



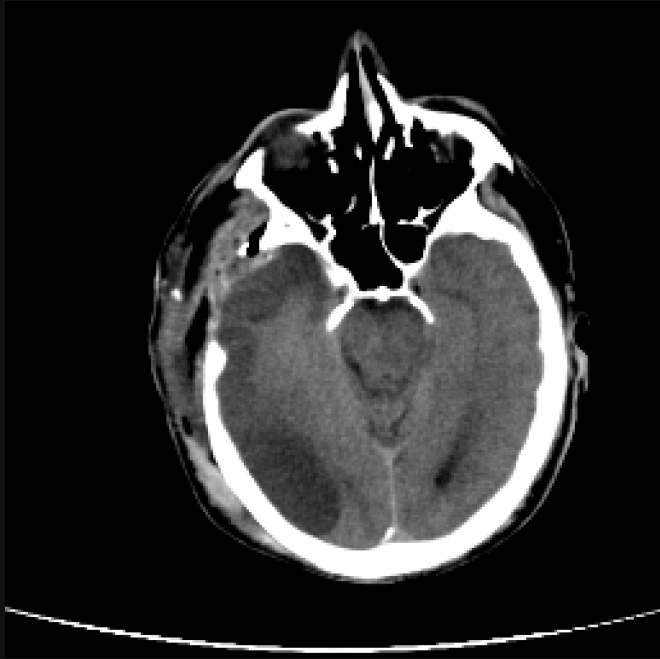

Axial (Center) Ground Truth



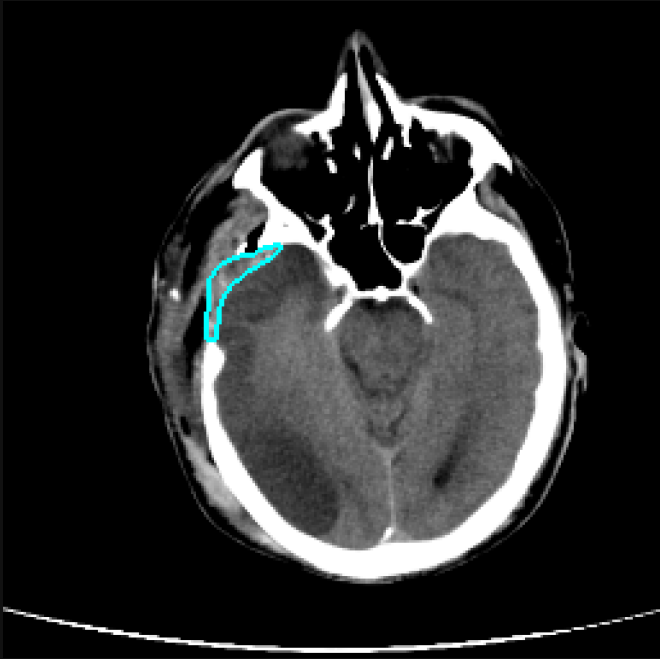

Axial (Center) Eval Composite



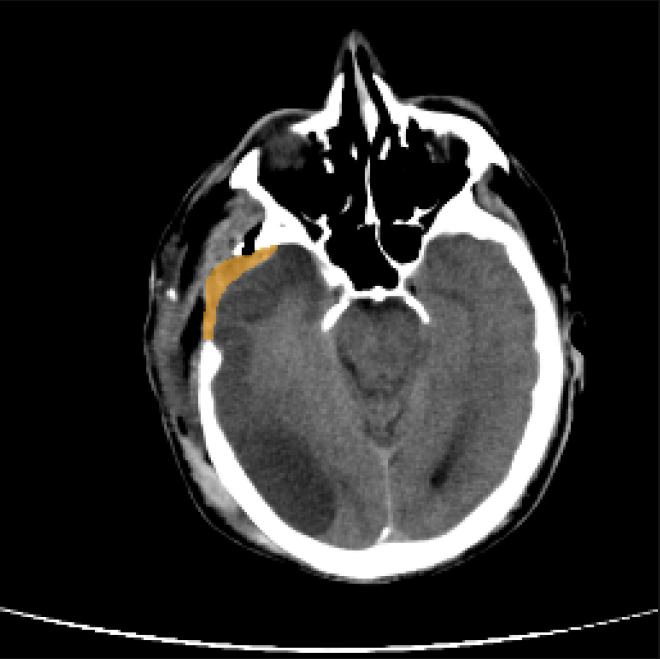

Axial (-3) Image



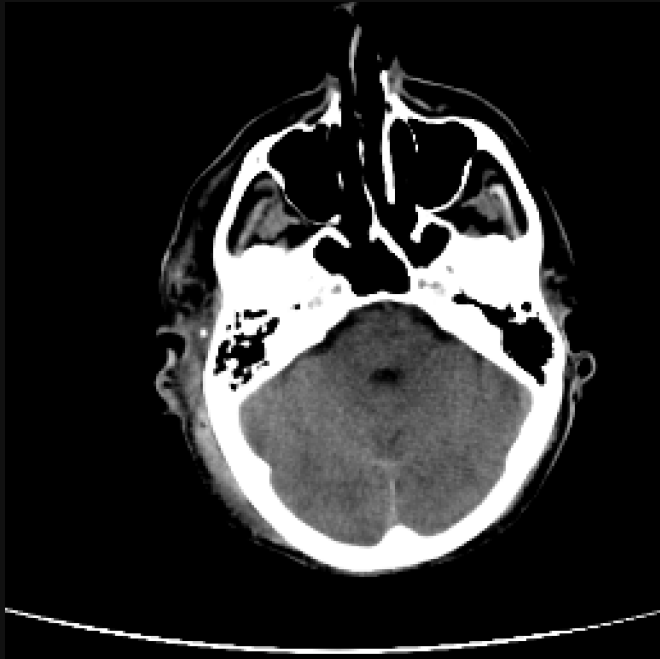

Axial (-3) Ground Truth



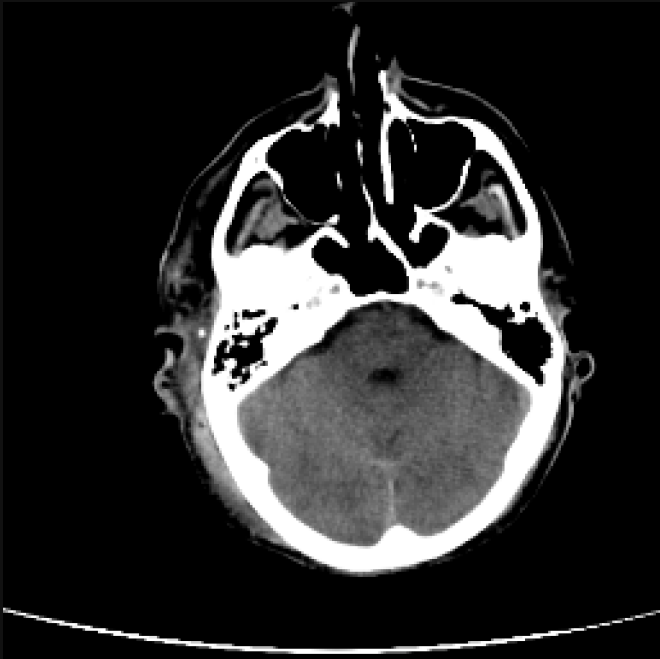

Axial (-3) Eval Composite

