Axial (+3) Image



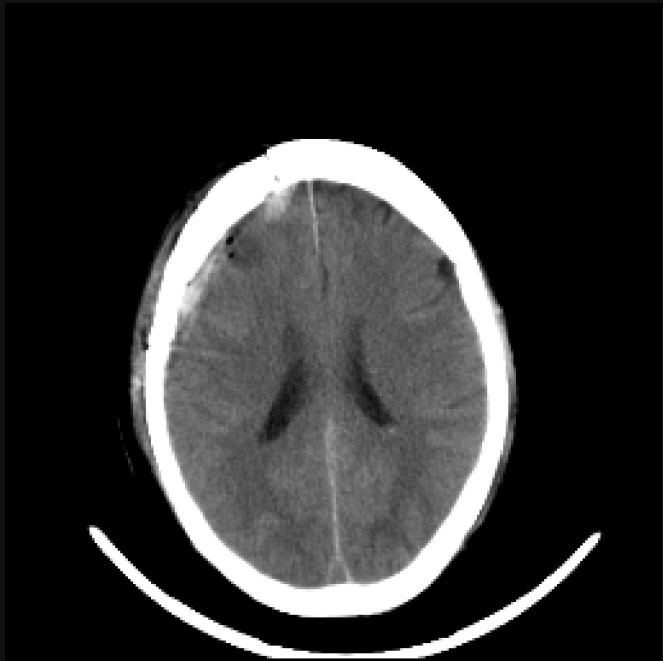

Axial (+3) Ground Truth



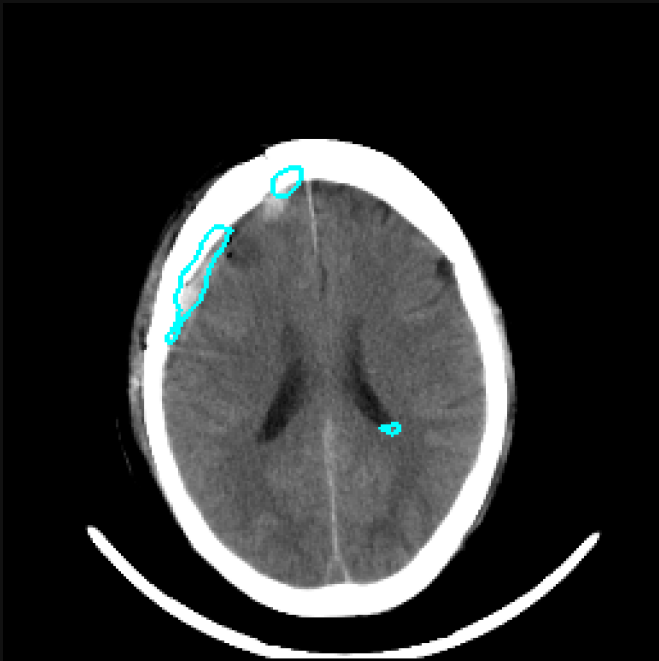

Axial (+3) Eval Composite



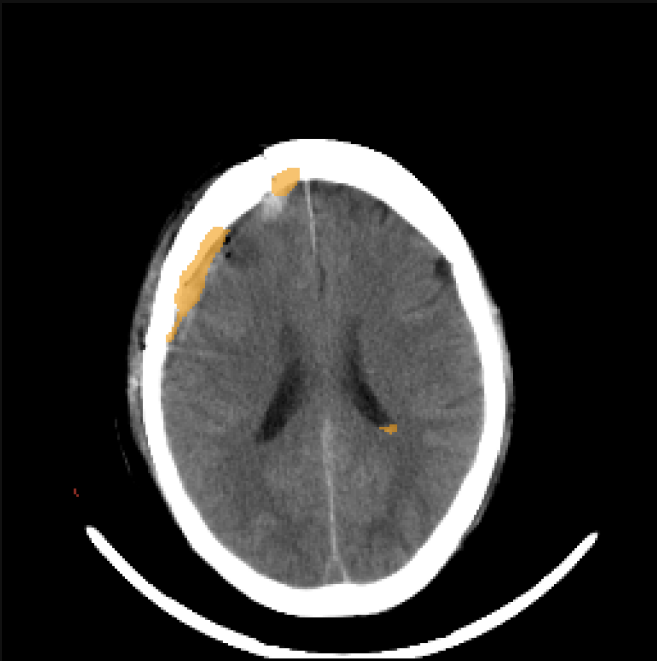

Patient: BHSD_0185
Dice: 0.0000 | IoU: 0.0000
Prec: 0.0000 | Rec: 0.0000 | Spec: 1.0000
TP:0 FP:32 FN:5654 TN:4188618

GT Vol: 30.52 mL | Pred Vol: 0.17 mL
RVD: -99.4%
HD95: 150.01 mm | ASSD: 70.69 mm

Lesions GT/Pred: 11/2
Lesion Sens/Prec: 0.00/0.00

Optimal Thresh: 0.30 (Dice 0.0000)

Diagnosis:
Severe under-segmentation; missed significant hemorrhage volume.
Multi-focal case: Missed 11 of 11 distinct hemorrhage foci entirely, despite decent pixel-level overlap on the detected ones. Boundary distance is large (HD95=150.0mm), indicating localized regions of substantial disagreement even where bulk overlap looks fine.

Legend:
True Positive
False Positive
False Negative
Ground Truth

Axial (Center) Image



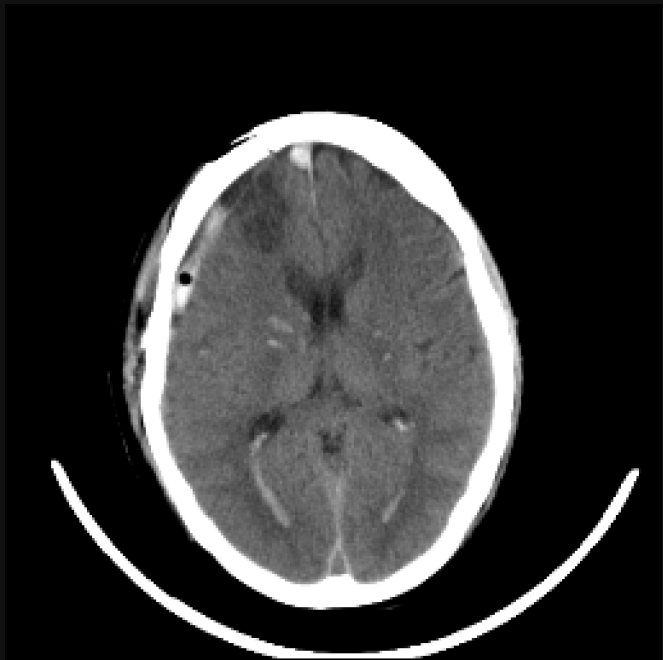

Axial (Center) Ground Truth



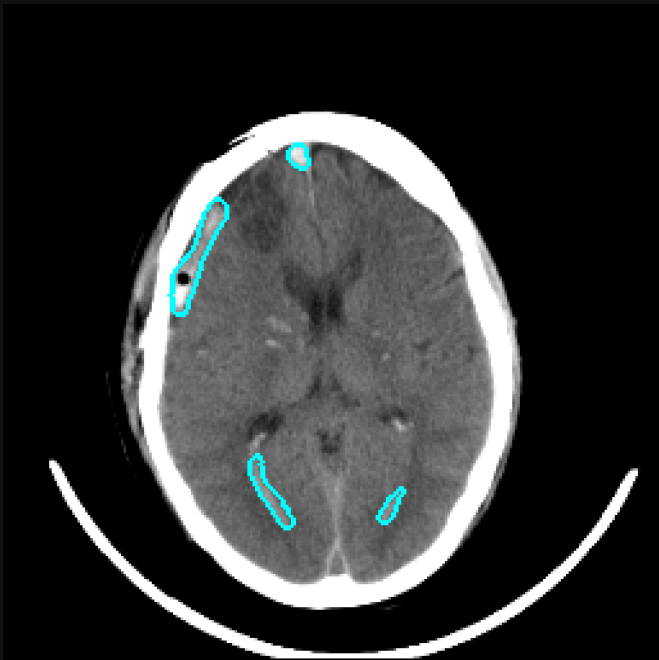

Axial (Center) Eval Composite



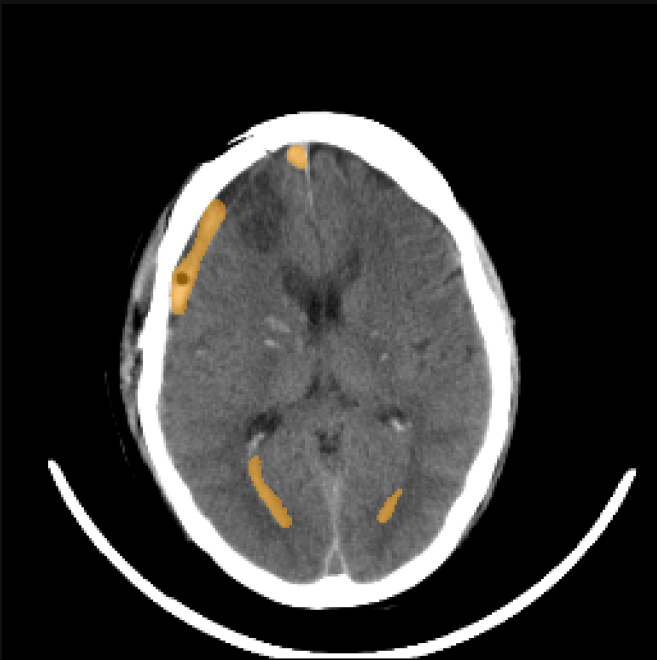

Axial (-3) Image



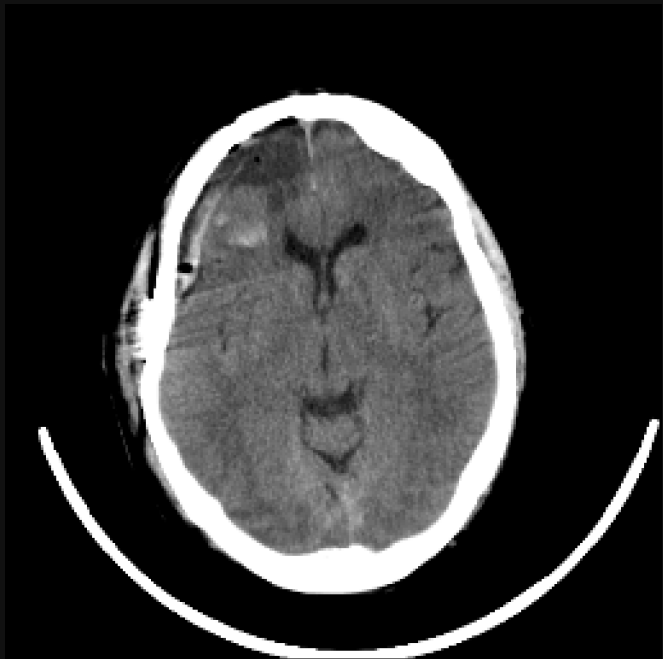

Axial (-3) Ground Truth



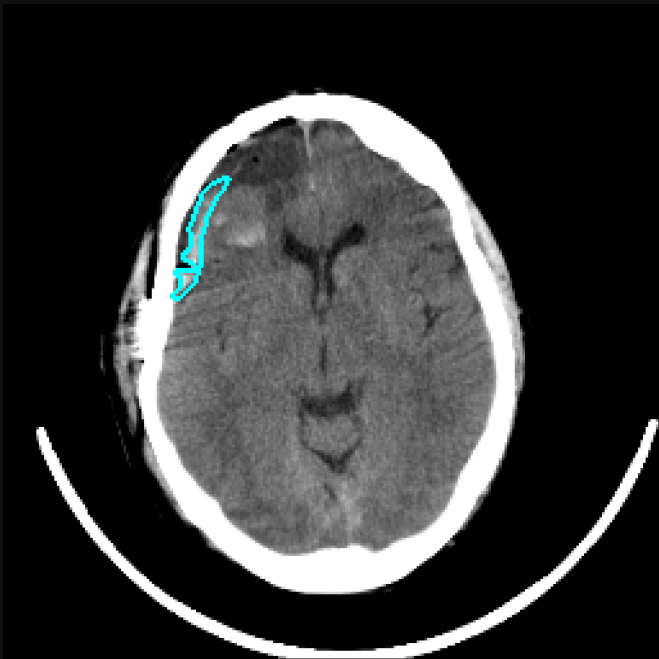

Axial (-3) Eval Composite

