Axial (+3) Image



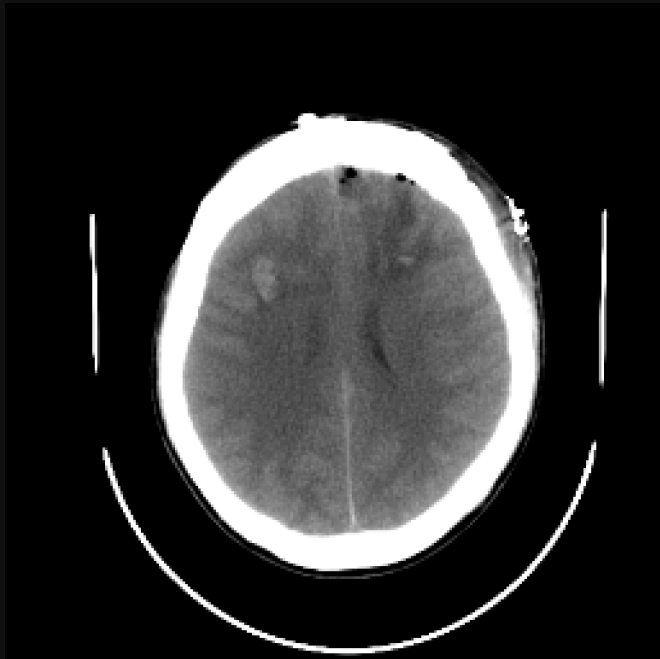

Axial (+3) Ground Truth



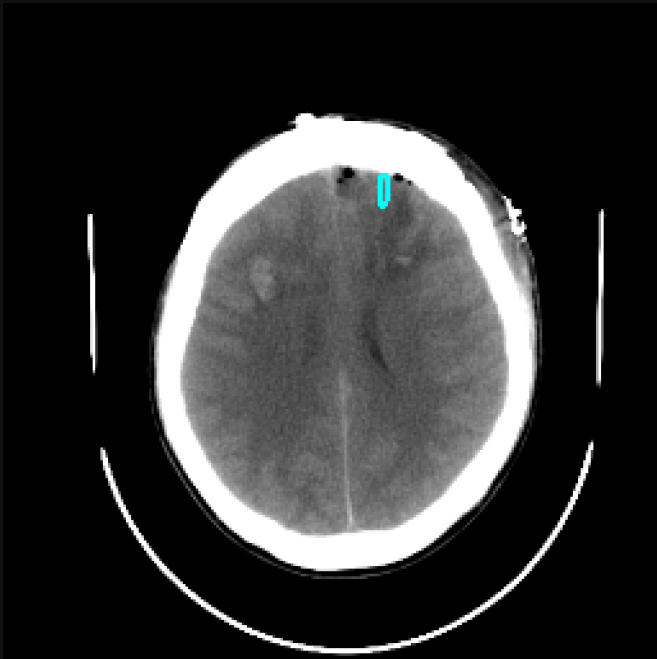

Axial (+3) Eval Composite



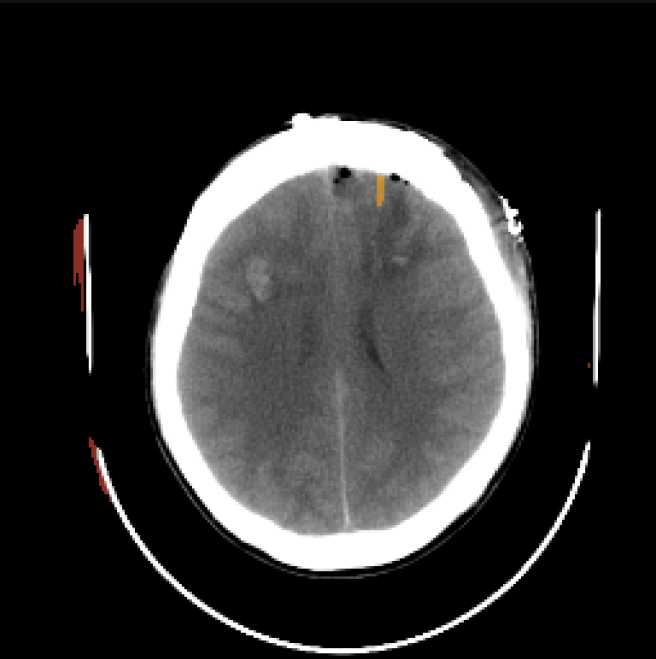

Patient: BHSD_0186
Dice: 0.0000 | IoU: 0.0000
Prec: 0.0000 | Rec: 0.0000 | Spec: 0.9989
TP:0 FP:4772 FN:407 TN:4189125

GT Vol: 1.94 mL | Pred Vol: 22.75 mL
RVD: +1072.5%
HD95: 127.00 mm | ASSD: 93.48 mm

Lesions GT/Pred: 4/10
Lesion Sens/Prec: 0.00/0.00

Optimal Thresh: 0.30 (Dice 0.0006)

Diagnosis:
Severe over-segmentation; spurious false-positive clusters present.
Multi-focal case: missed 4 of 4 distinct hemorrhage foci entirely, despite
distant false-positive overlap on the detected ones. Boundary distance is
large (HD95=127.0mm), indicating localized regions of substantial
disagreement even where bulk overlap looks fine.

Legend:
True Positive
False Positive
False Negative
Ground Truth

Axial (Center) Image



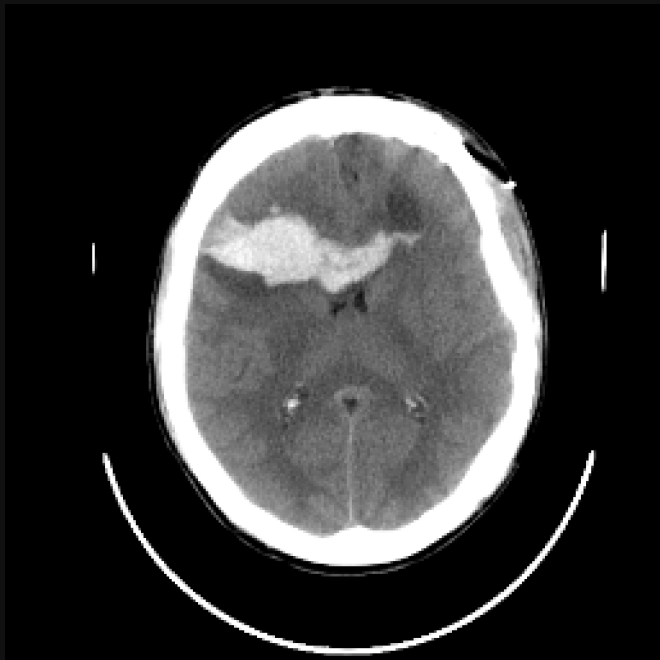

Axial (Center) Ground Truth



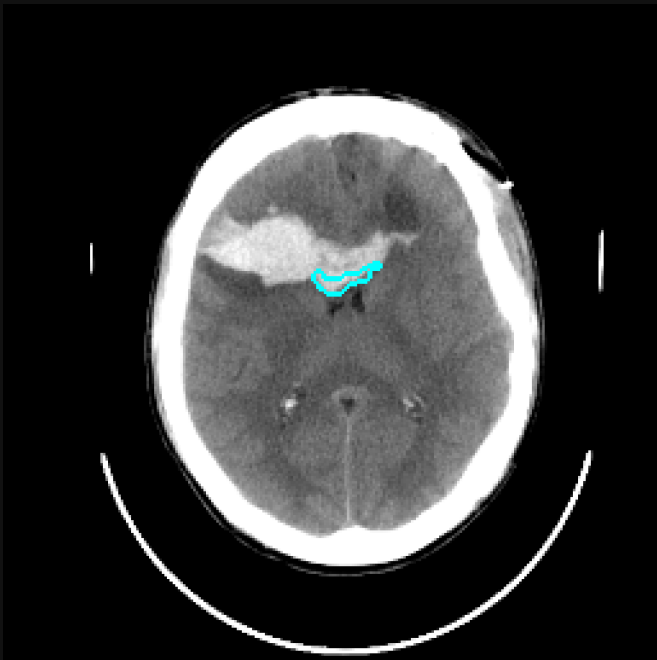

Axial (Center) Eval Composite



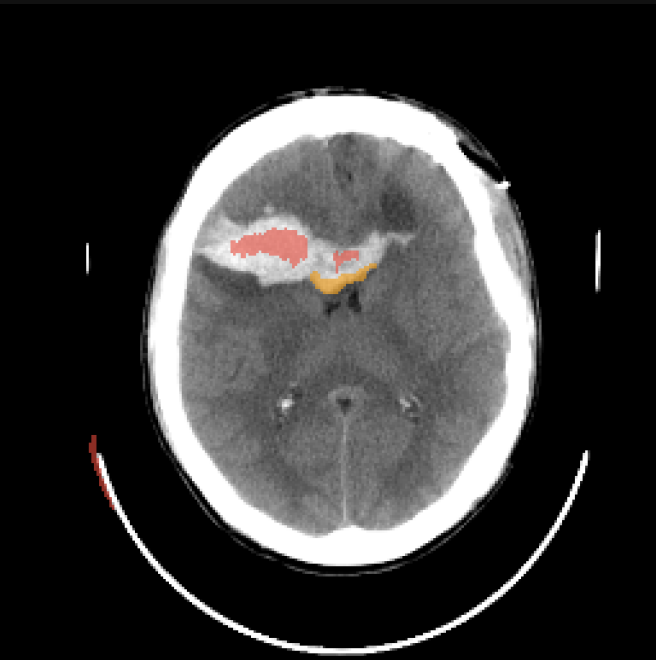

Axial (-3) Image



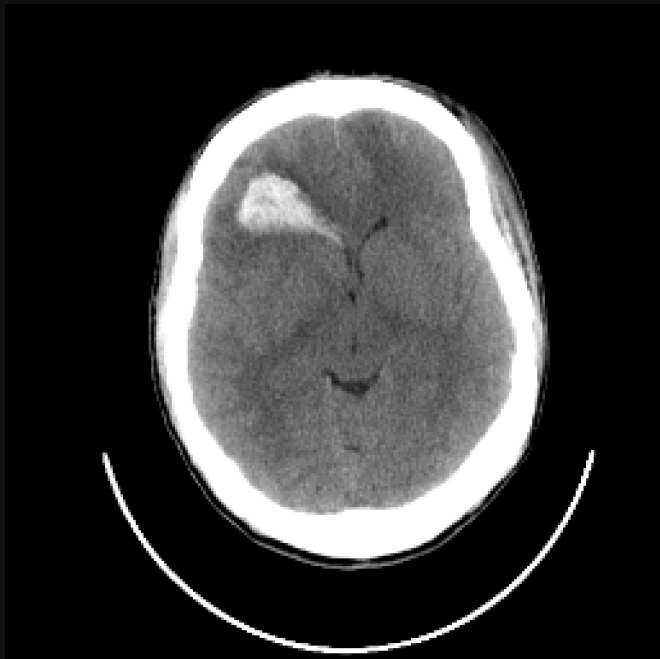

Axial (-3) Ground Truth



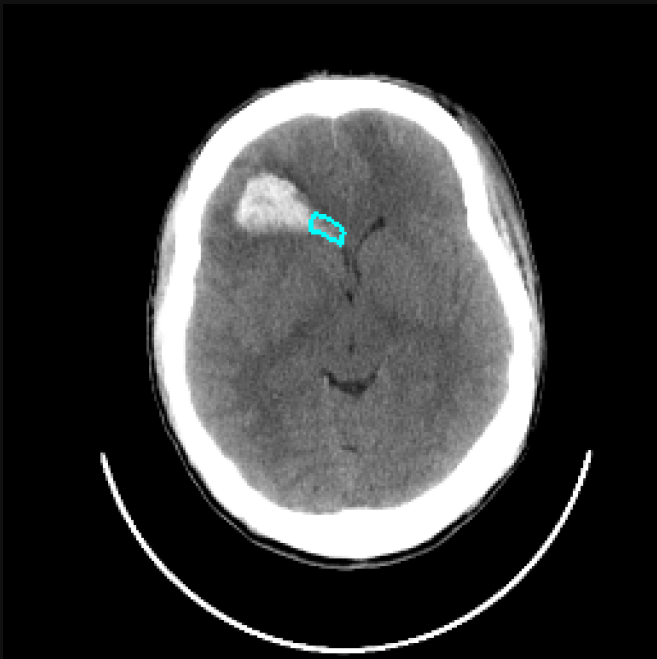

Axial (-3) Eval Composite

