Axial (+3) Image



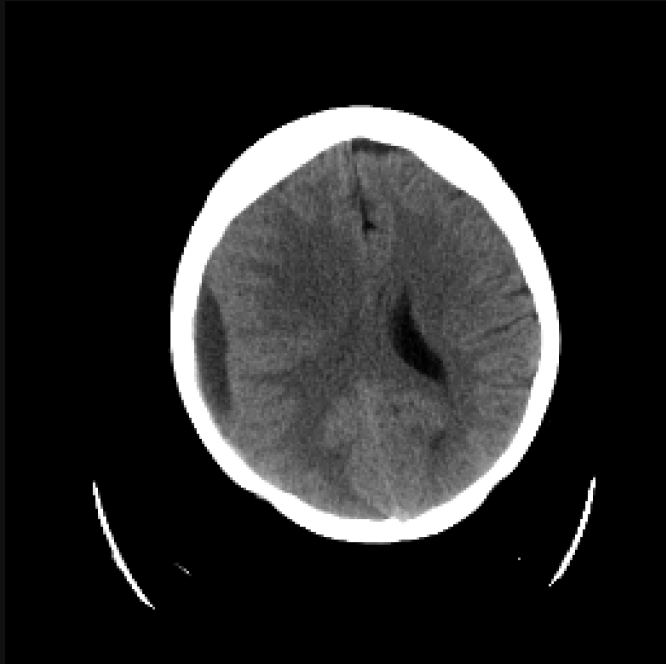

Axial (+3) Ground Truth



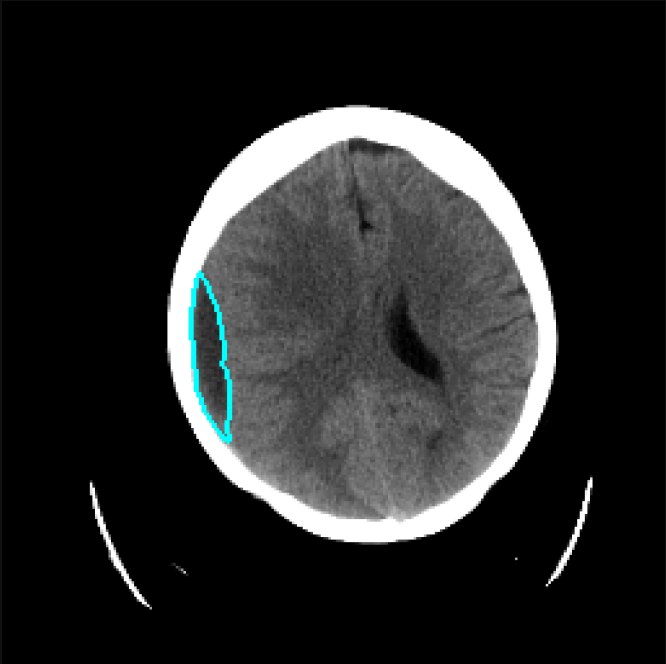

Axial (+3) Eval Composite



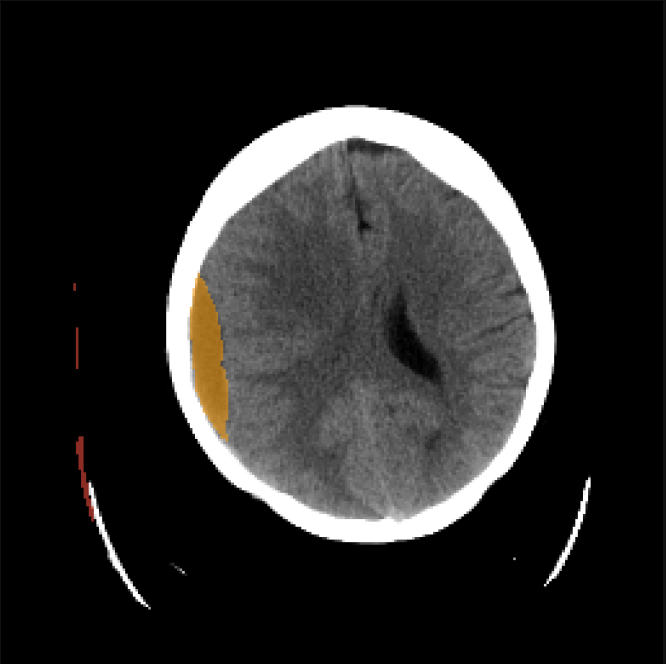

Patient: BHSD_0188
Dice: 0.0000 | IoU: 0.0000
Prec: 0.0000 | Rec: 0.0000 | Spec: 0.9995
TP:0 FP:2095 FN:10658 TN:4181551

GT Vol: 50.82 mL | Pred Vol: 9.99 mL
RVD: -80.3%
HD95: 108.42 mm | ASSD: 59.01 mm

Lesions GT/Pred: 1/6
Lesion Sens/Prec: 0.00/0.00

Optimal Thresh: 0.30 (Dice 0.0000)

Diagnosis:
Severe under-segmentation; missed significant hemorrhage volume.
Boundary distance is large (HD95=108.4mm), indicating localized regions of poor boundary agreement even where bulk overlap looks fine.

Legend:
False Positive
False Negative
Ground Truth

Axial (Center) Image



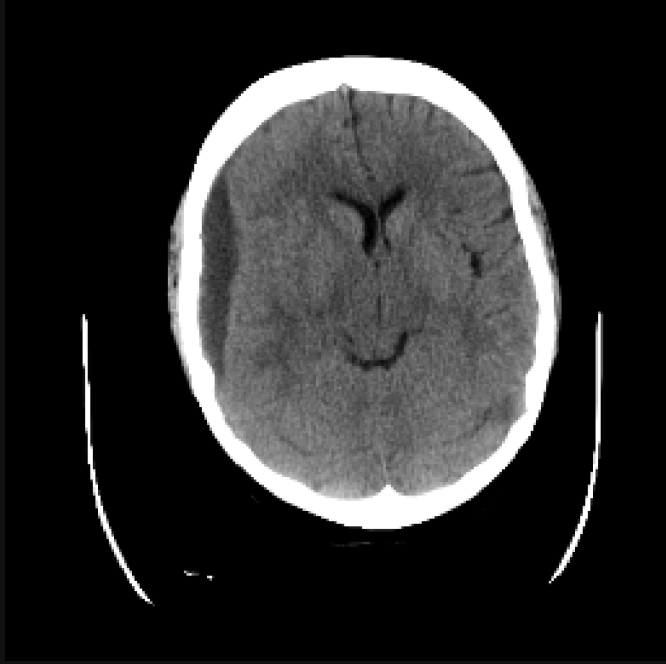

Axial (Center) Ground Truth



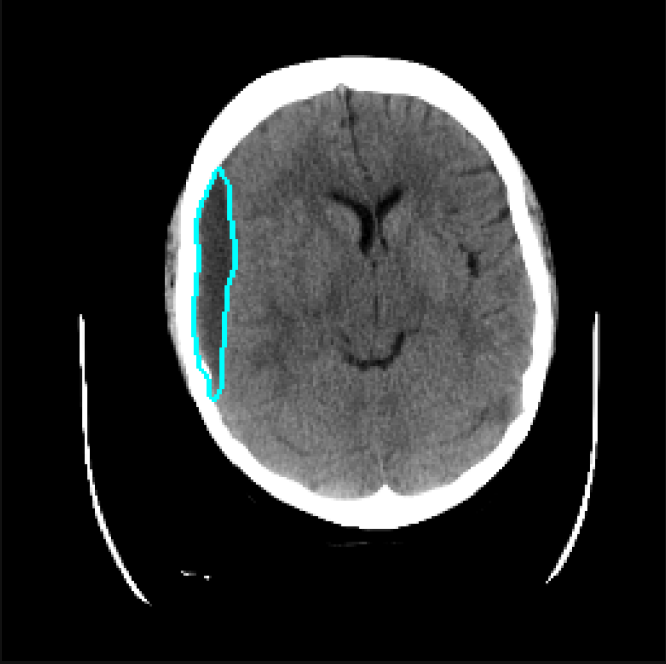

Axial (Center) Eval Composite



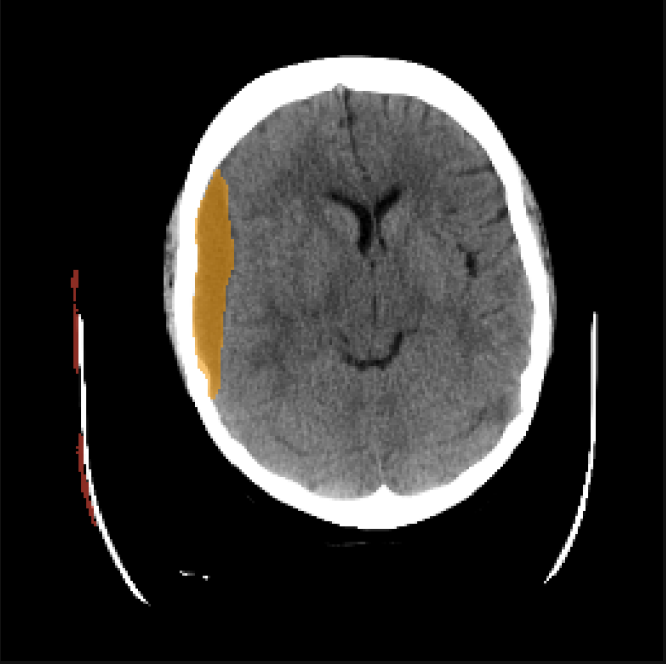

Axial (-3) Image



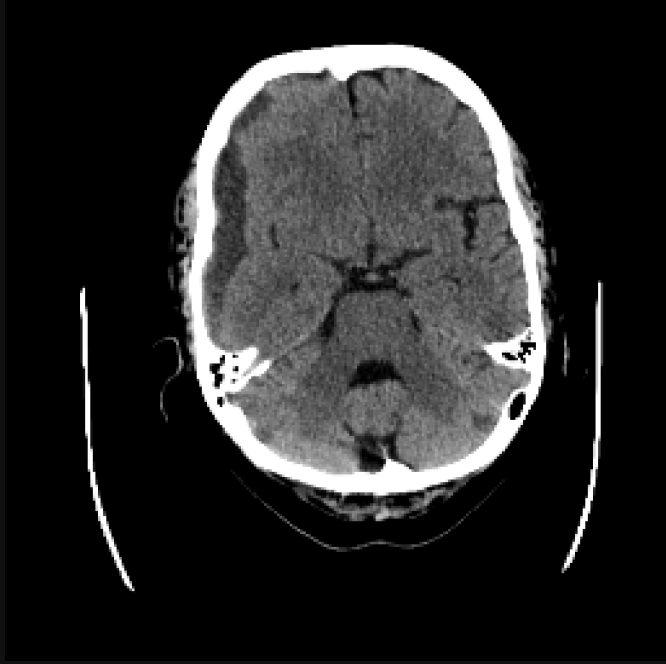

Axial (-3) Ground Truth



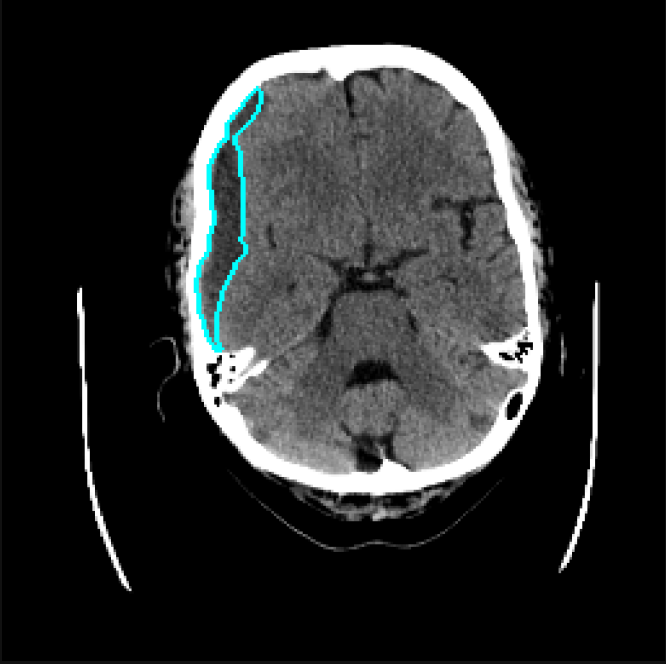

Axial (-3) Eval Composite

