Axial (+3) Image



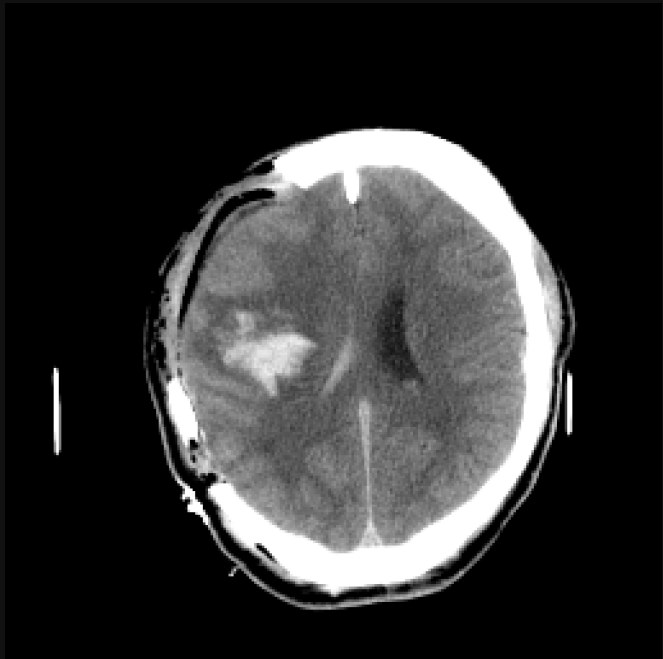

Axial (+3) Ground Truth



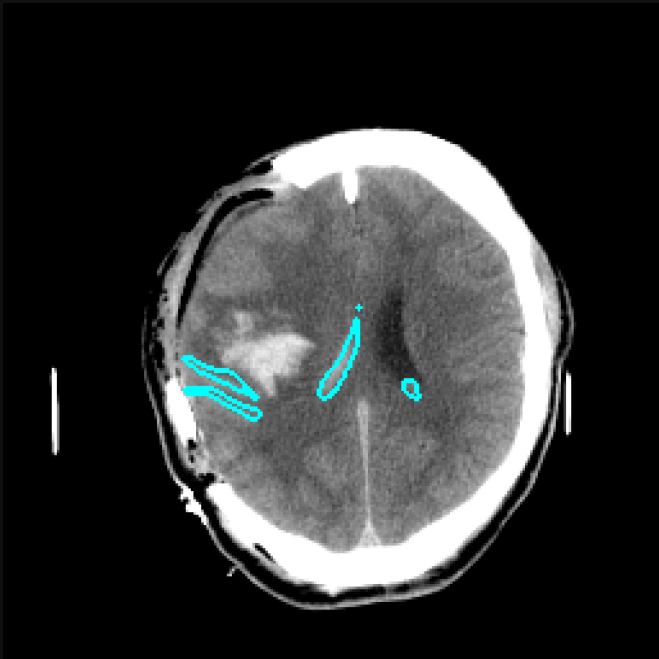

Axial (+3) Eval Composite



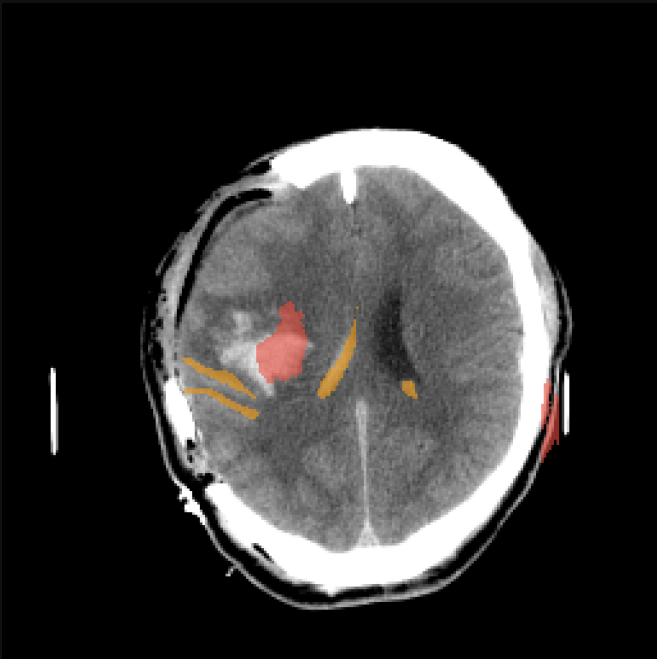

Patient: BHSD\_0189  
Dice: 0.0000 | IoU: 0.0000  
Prec: 0.0000 | Rec: 0.0000 | Spec: 0.9979  
TP:0 FP:8653 FN:12242 TN:4173409

GT Vol: 58.37 mL | Pred Vol: 41.26 mL  
RVD: -29.3%  
HD95: 91.37 mm | ASSD: 35.23 mm

Lesions GT/Pred: 11/2  
Lesion Sens/Prec: 0.00/0.00

Optimal Thresh: 0.30 (Dice 0.0000)

Diagnosis:  
Severe under-segmentation; missed significant hemorrhage volume.  
Multi-focal case: missed 11 of 11 distinct hemorrhage foci entirely, despite  
containing bulk overlap on the detected ones. Boundary distance is large  
(HD95=91.4mm), indicating localized regions of substantial disagreement  
even where bulk overlap looks fine.

Legend:  
True Positive  
False Negative  
Ground Truth

Axial (Center) Image



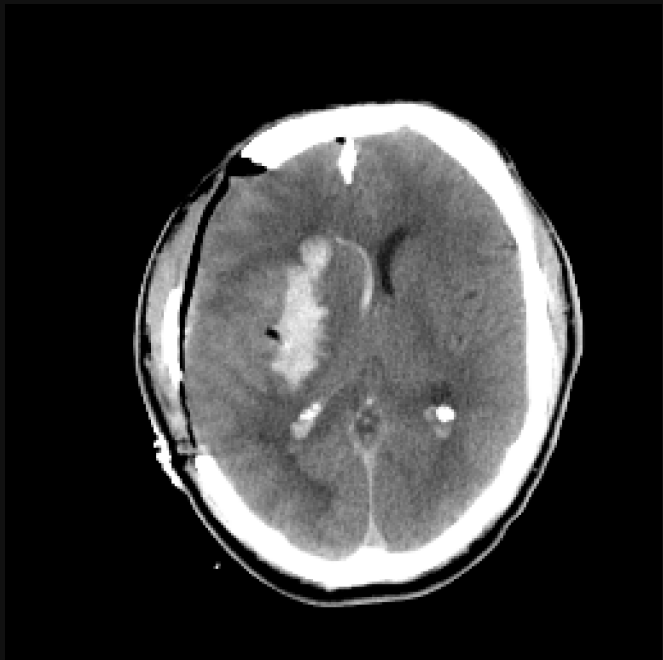

Axial (Center) Ground Truth



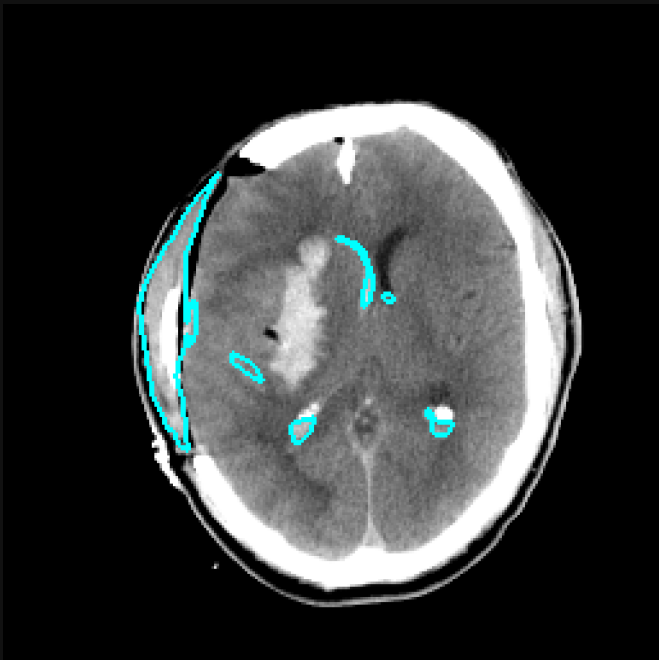

Axial (Center) Eval Composite



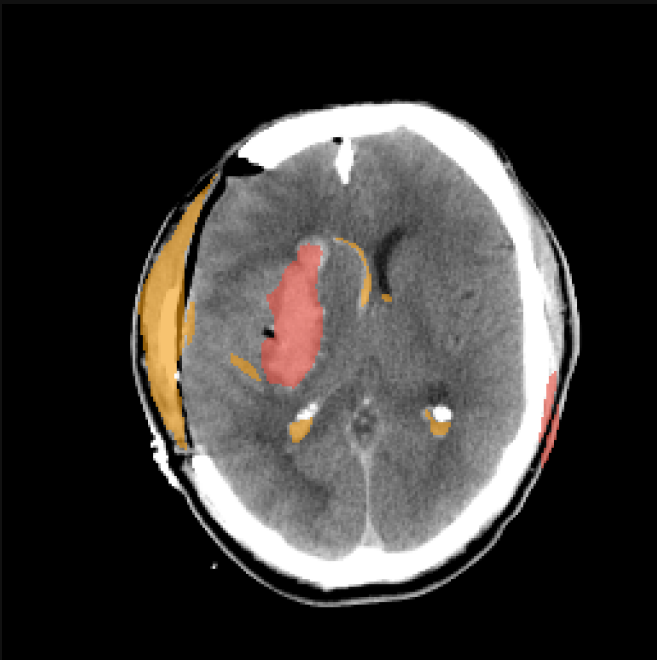

Axial (-3) Image



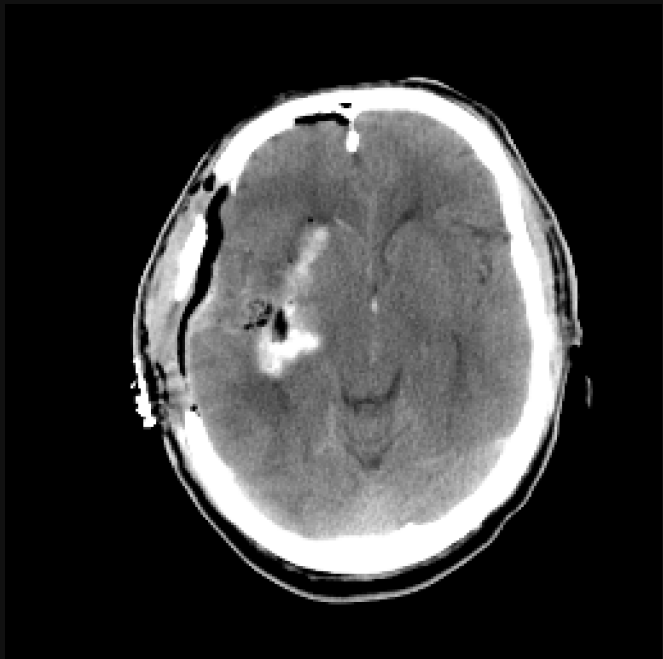

Axial (-3) Ground Truth



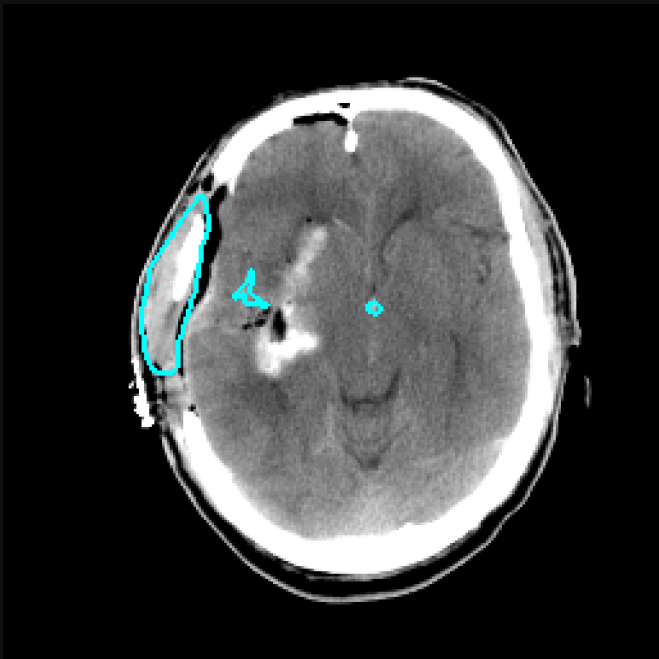

Axial (-3) Eval Composite

