Axial (+3) Image



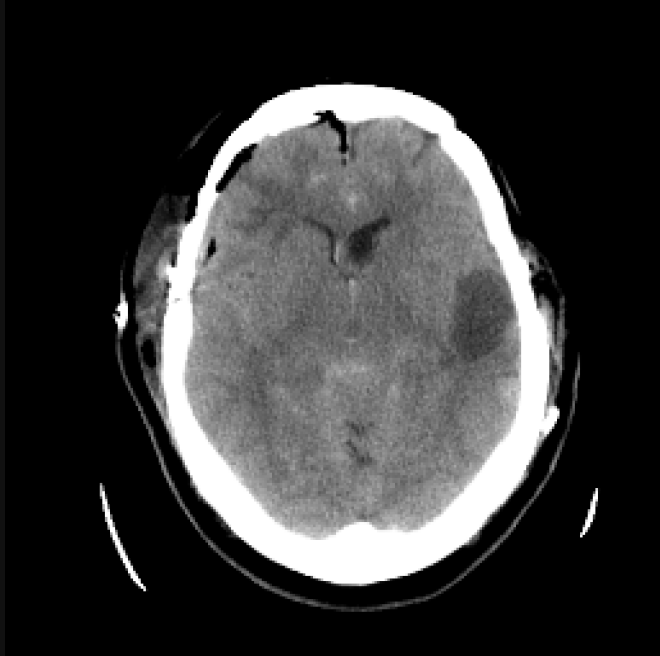

Axial (+3) Ground Truth



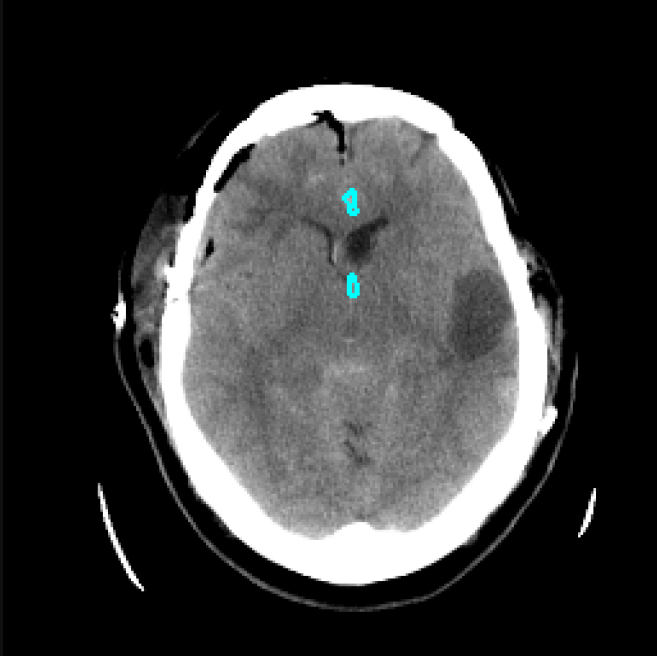

Axial (+3) Eval Composite



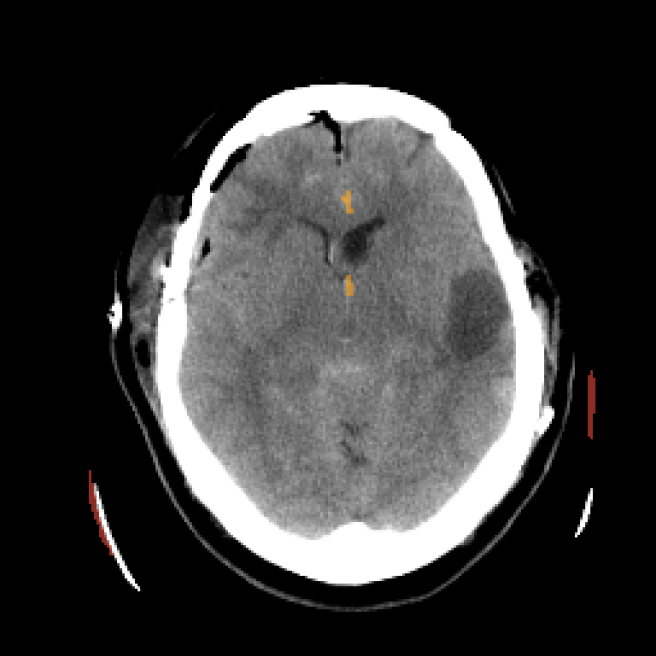

Patient: BHSD_0191
Dice: 0.0000 | IoU: 0.0000
Prec: 0.0000 | Rec: 0.0000 | Spec: 0.9992
TP:0 FP:3201 FN:2420 TN:4188683

GT Vol: 11.54 mL | Pred Vol: 15.26 mL
RVD: +32.3%
HD95: 114.04 mm | ASSD: 86.12 mm

Lesions GT/Pred: 9/7
Lesion Sens/Prec: 0.00/0.00

Optimal Thresh: 0.30 (Dice 0.0000)

Diagnosis:
Severe over-segmentation; spurious false-positive clusters present.
Multi-focal case: missed 9 of 9 distinct hemorrhage foci entirely, despite
distant pixel-level overlap on the detected ones. Boundary distance is
large (HD95=114.0mm), indicating localized regions of substantial
disagreement even where bulk overlap looks fine.

Legend:
True Positive
False Positive
False Negative
Ground Truth

Axial (Center) Image



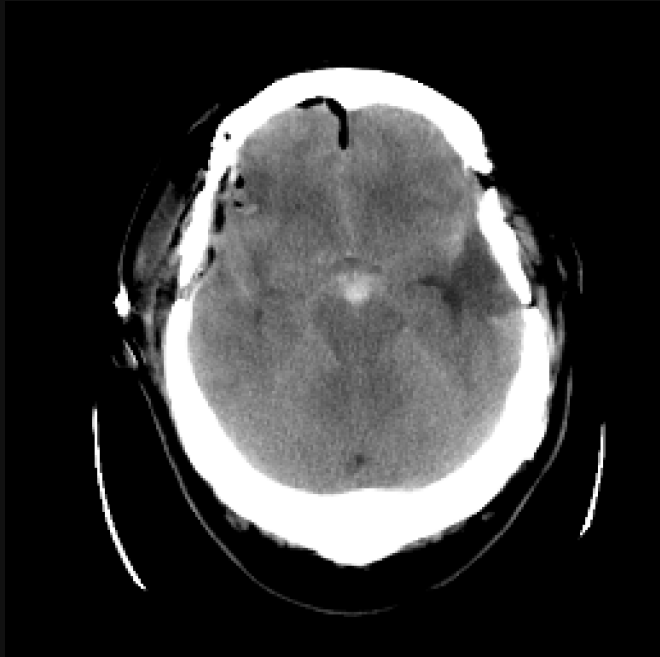

Axial (Center) Ground Truth



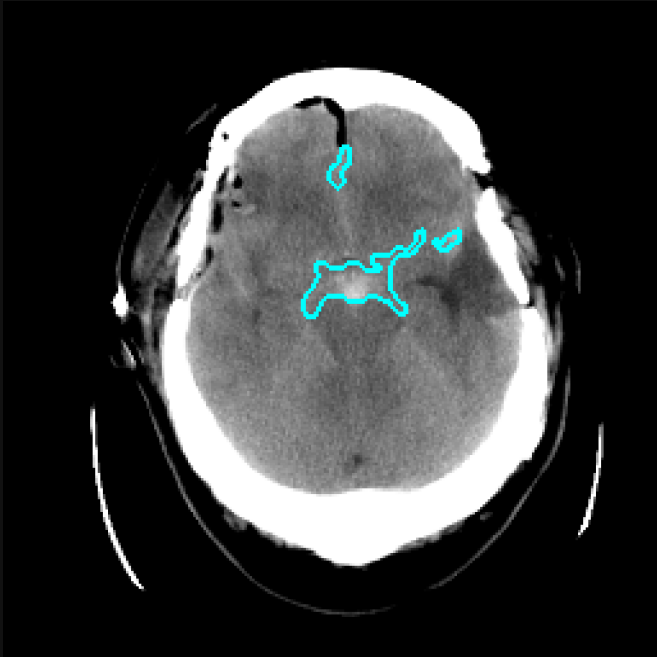

Axial (Center) Eval Composite



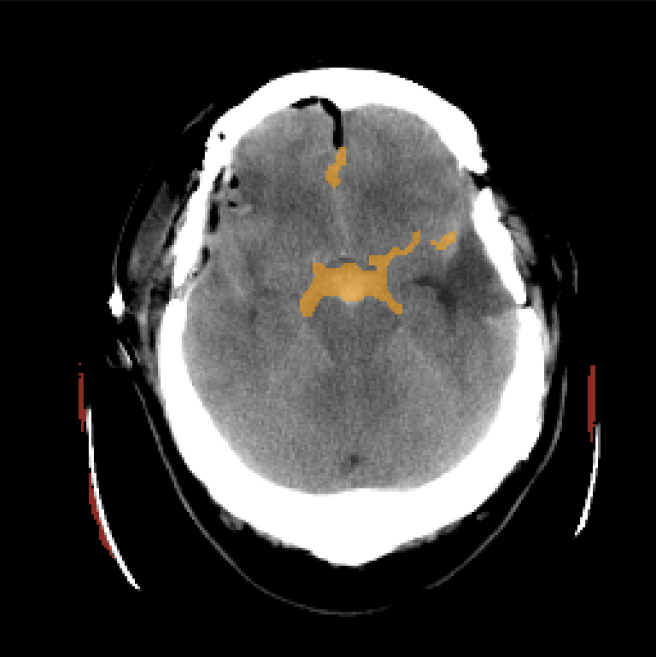

Axial (-3) Image



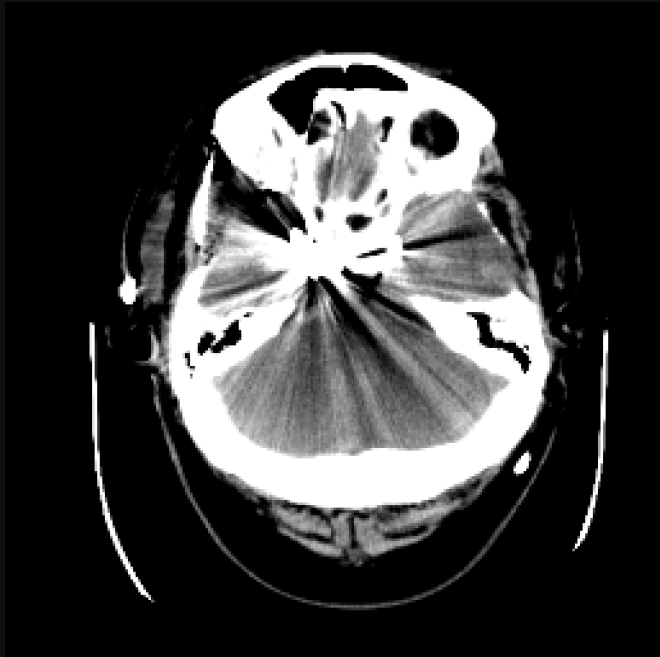

Axial (-3) Ground Truth



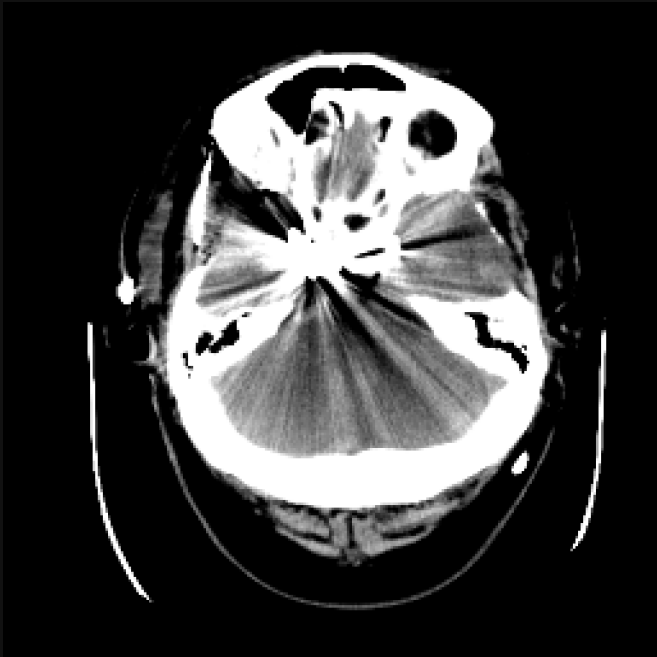

Axial (-3) Eval Composite

