Axial (+3) Image



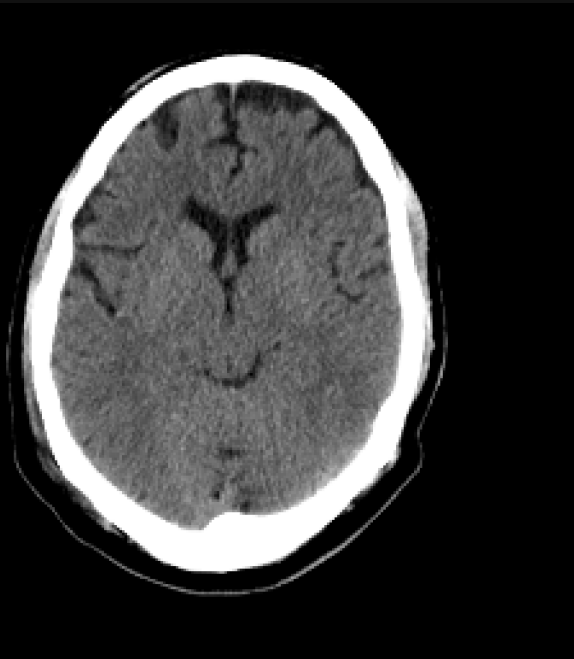

Axial (+3) Ground Truth



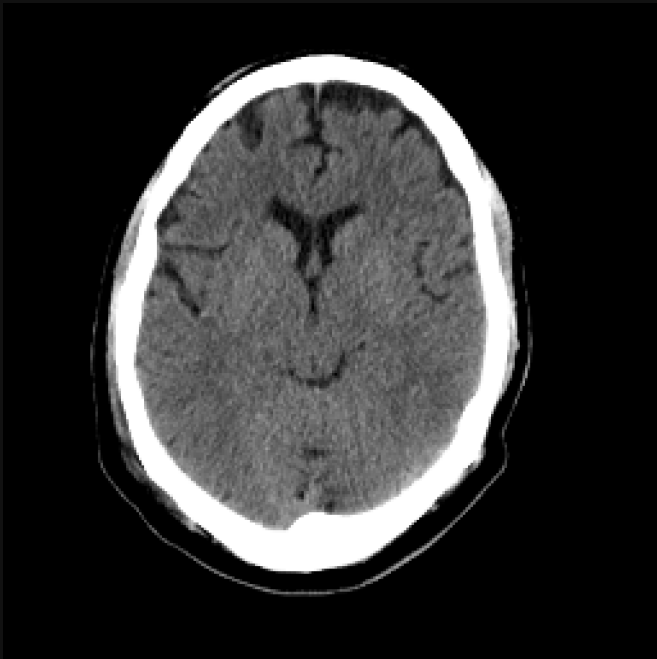

Axial (+3) Eval Composite



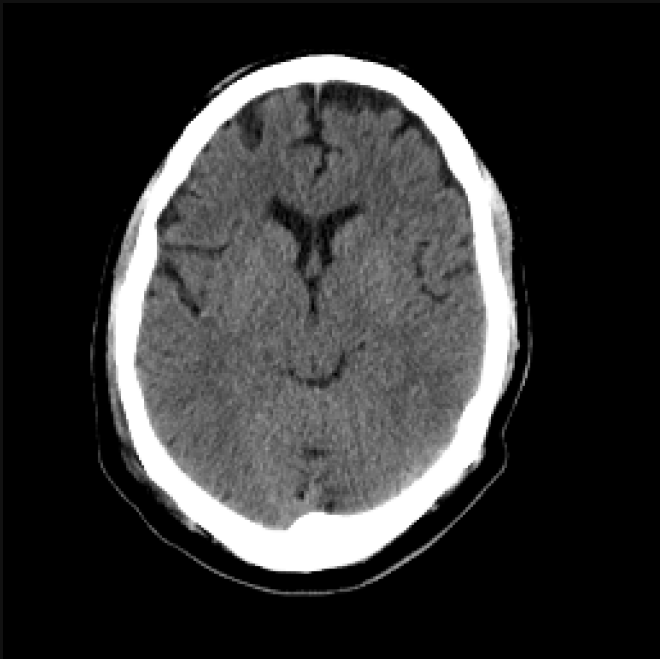

Patient: BHSD\_0192  
Dice: 0.0000 | IoU: 0.0000  
Prec: 0.0000 | Rec: 0.0000 | Spec: 0.9999  
TP:0 FP:460 FN:290 TN:4193554

GT Vol: 1.38 mL | Pred Vol: 2.19 mL  
RVD: +58.6%  
HD95: 69.65 mm | ASSD: 63.56 mm

Lesions GT/Pred: 2/4  
Lesion Sens/Prec: 0.00/0.00

Optimal Thresh: 0.30 (Dice 0.0000)

Diagnosis:  
Severe over-segmentation; spurious false-positive clusters present.  
Multi-focal case: missed 2 of 2 distinct hemorrhage foci entirely, despite  
detrimental false-positive overlap on the detected ones. Boundary distance is  
large (HD95=69.7mm), indicating localized regions of substantial  
disagreement even where bulk overlap looks fine.

Legend:  
True Positive  
False Positive  
False Negative  
Ground Truth

Axial (Center) Image



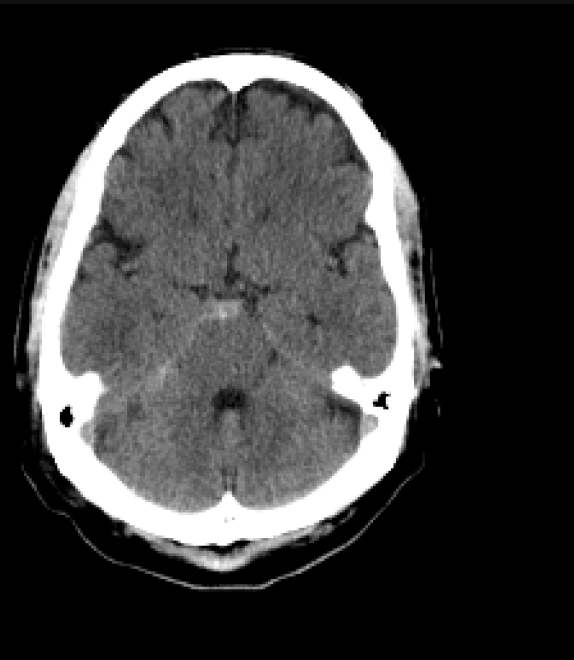

Axial (Center) Ground Truth



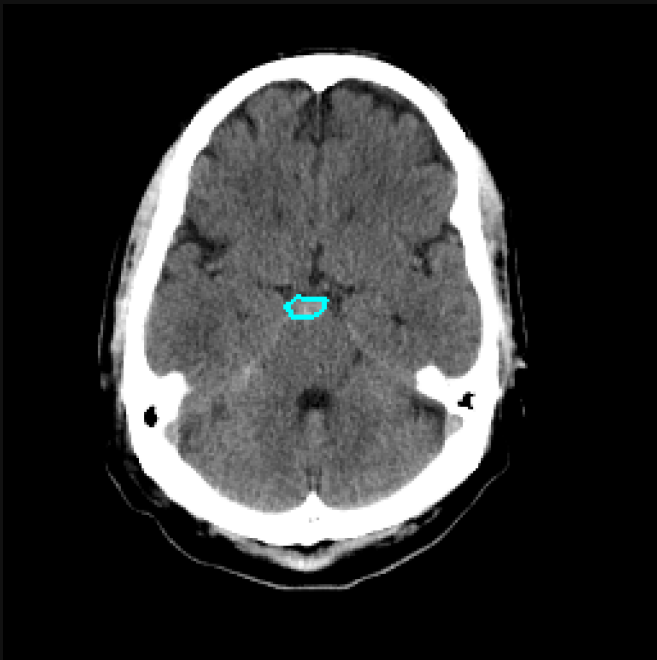

Axial (Center) Eval Composite



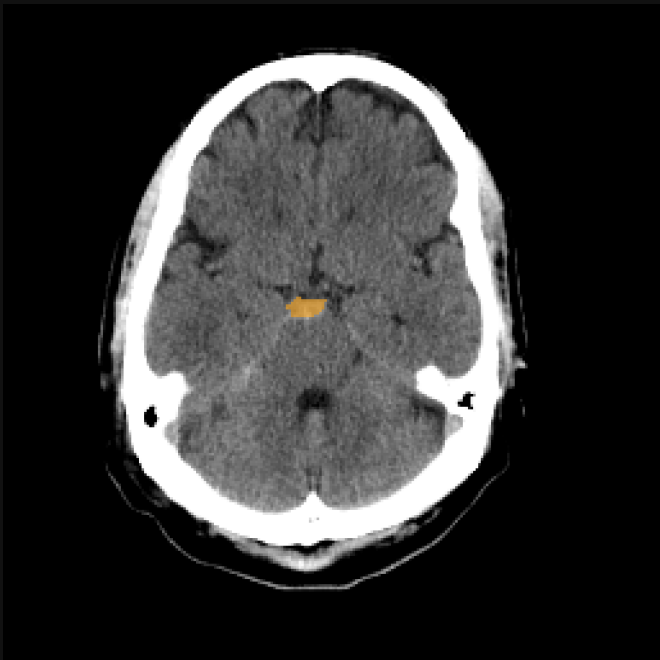

Axial (-3) Image



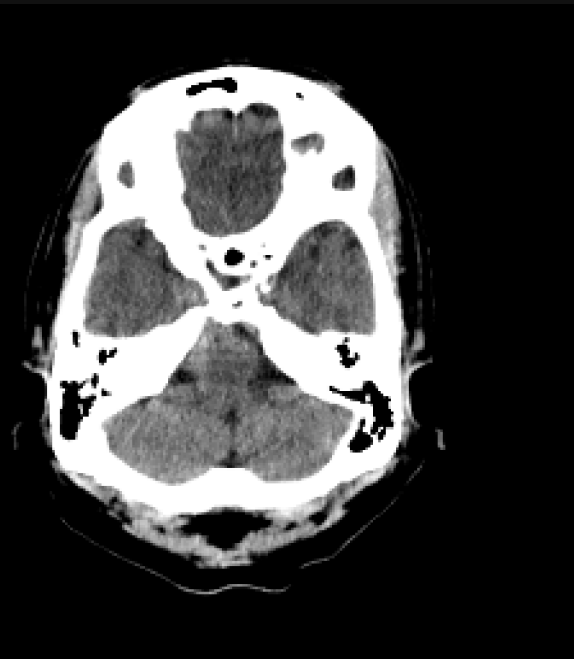

Axial (-3) Ground Truth



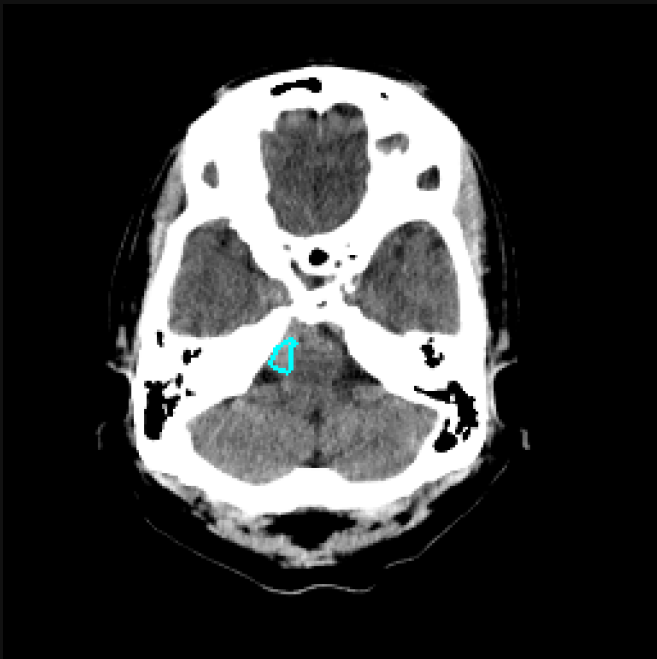

Axial (-3) Eval Composite

