Axial (+3) Image



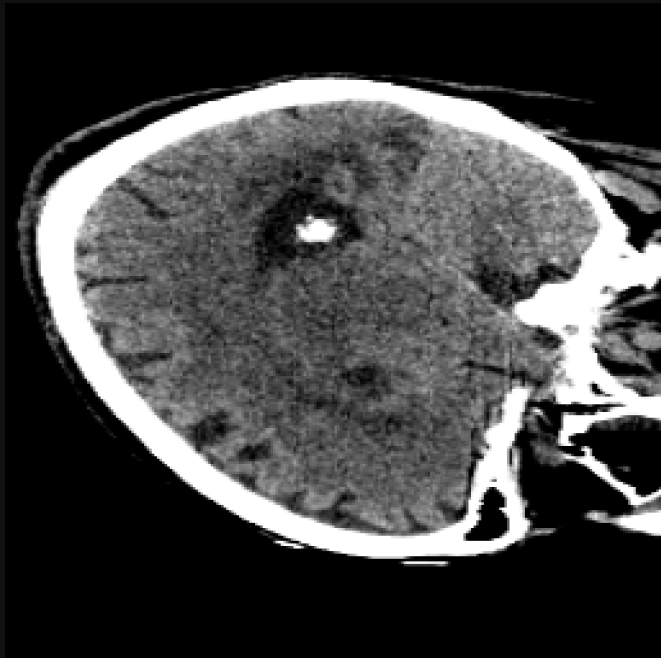

Axial (+3) Ground Truth



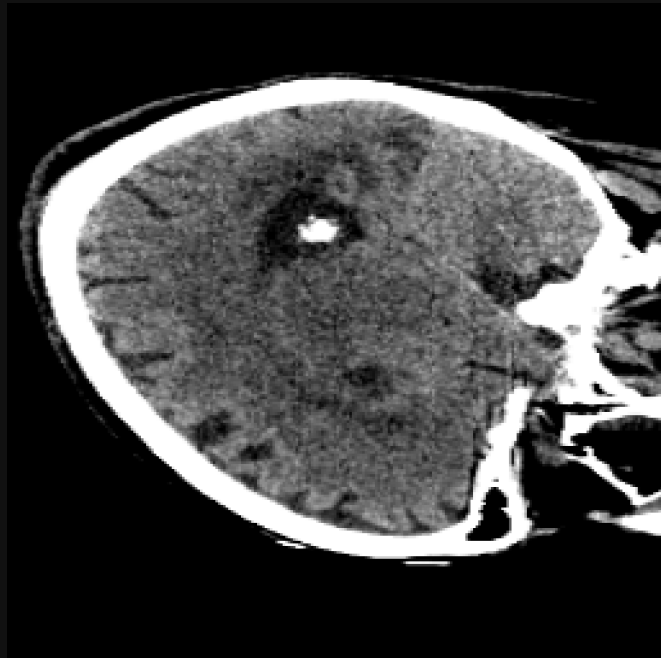

Axial (+3) Eval Composite



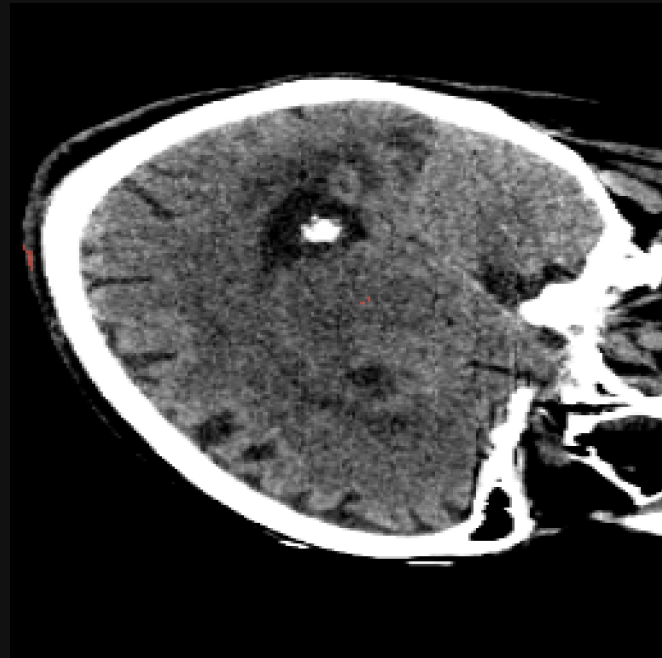

Patient: CQ500_0001
 Dice: 0.5160 | IoU: 0.3478
 Prec: 0.5332 | Rec: 0.5000 | Spec: 0.9998
 TP:812 FP:711 FN:812 TN:4191969

GT Vol: 3.07 mL | Pred Vol: 2.88 mL
 RVD: -6.2%
 HD95: 64.18 mm | ASSD: 29.69 mm

Lesions GT/Pred: 1/6
 Lesion Sens/Prec: 1.00/0.17

Optimal Thresh: 0.50 (Dice 0.5160)

Diagnosis:
 Moderate agreement with mixed boundary discrepancies. Boundary distance is large (HD95=64.2mm), indicating localized regions of substantial disagreement even where bulk overlap looks fine.

True Positive
 False Positive
 False Negative
 Ground Truth

Axial (Center) Image



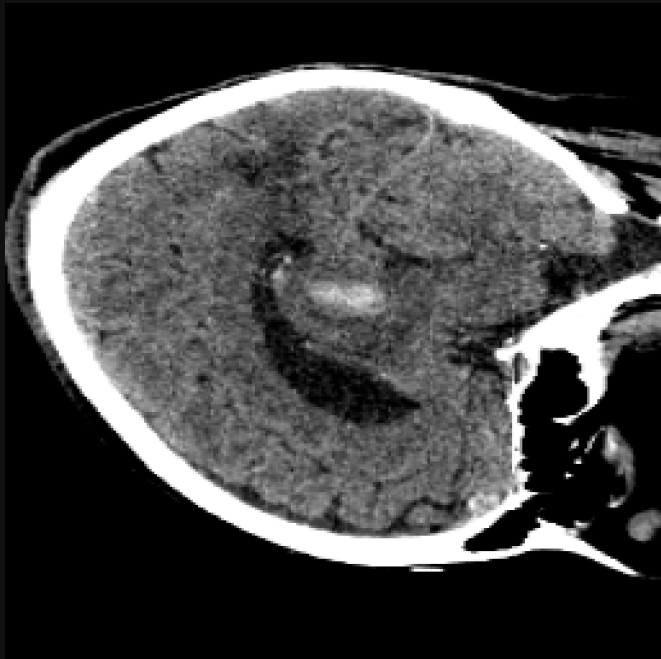

Axial (Center) Ground Truth



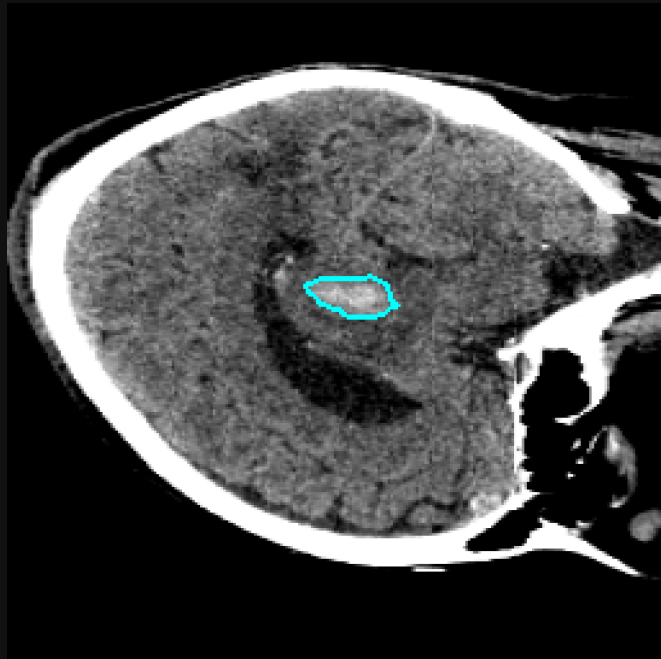

Axial (Center) Eval Composite



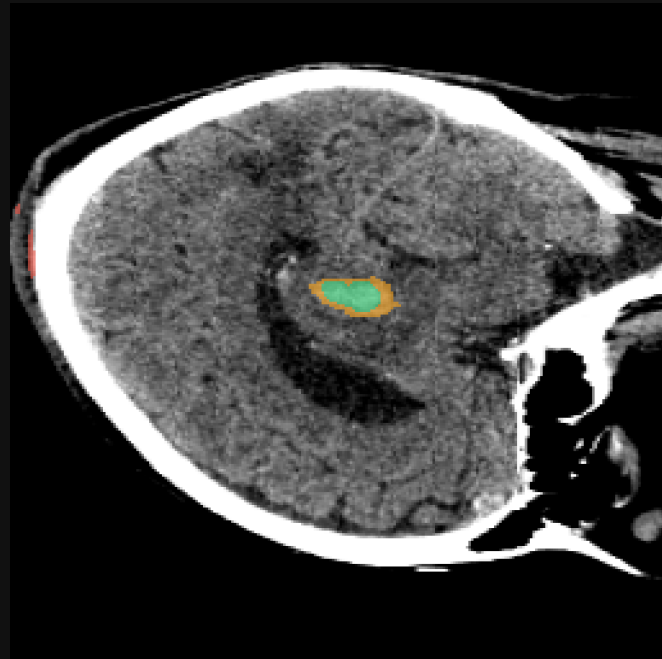

Axial (-3) Image



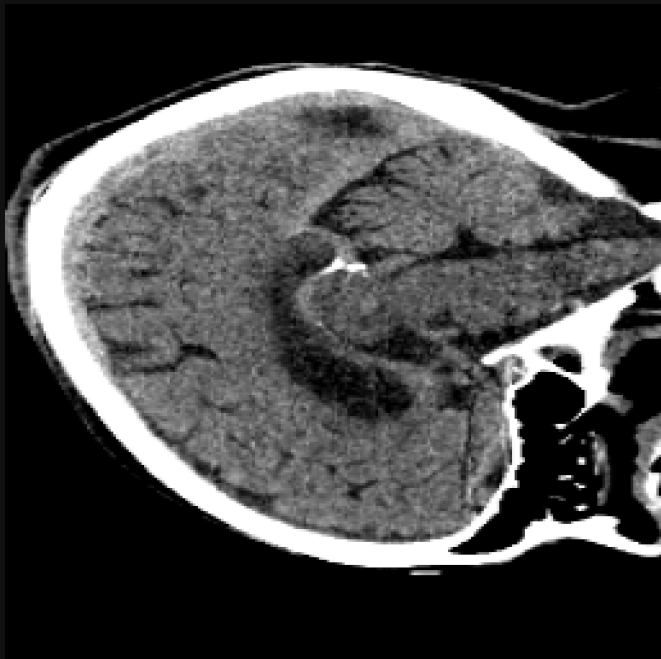

Axial (-3) Ground Truth



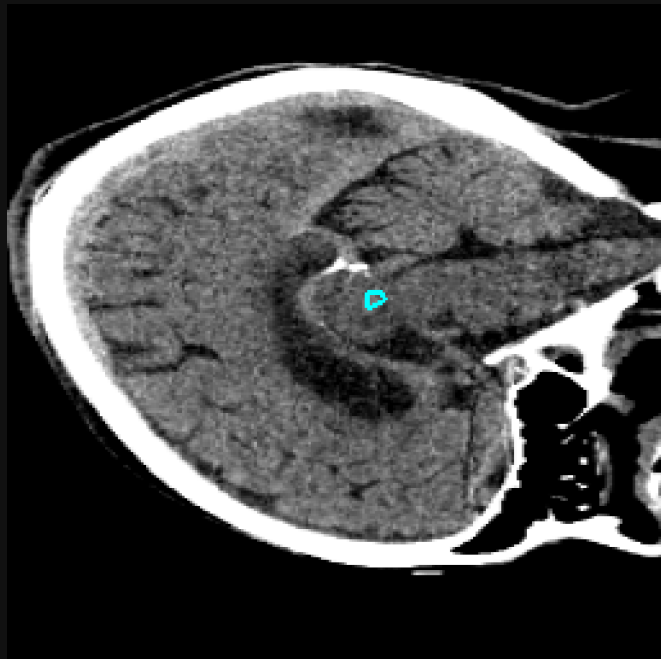

Axial (-3) Eval Composite

