Axial (+3) Image



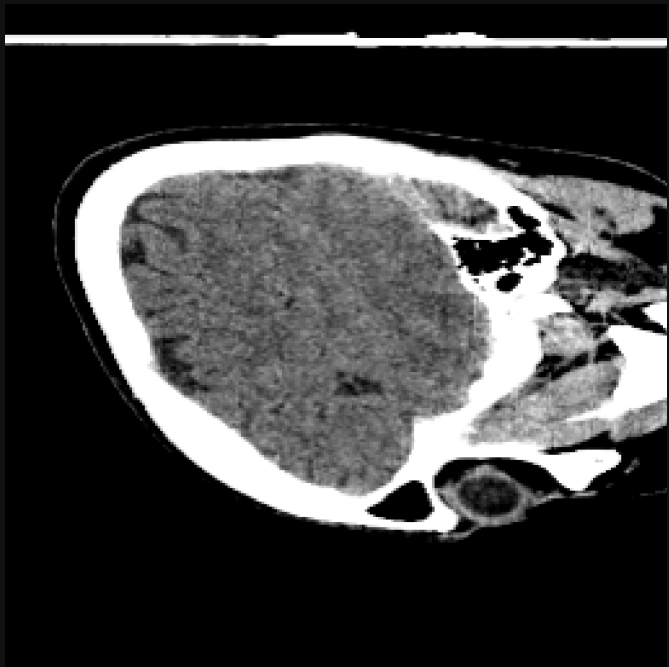

Axial (+3) Ground Truth



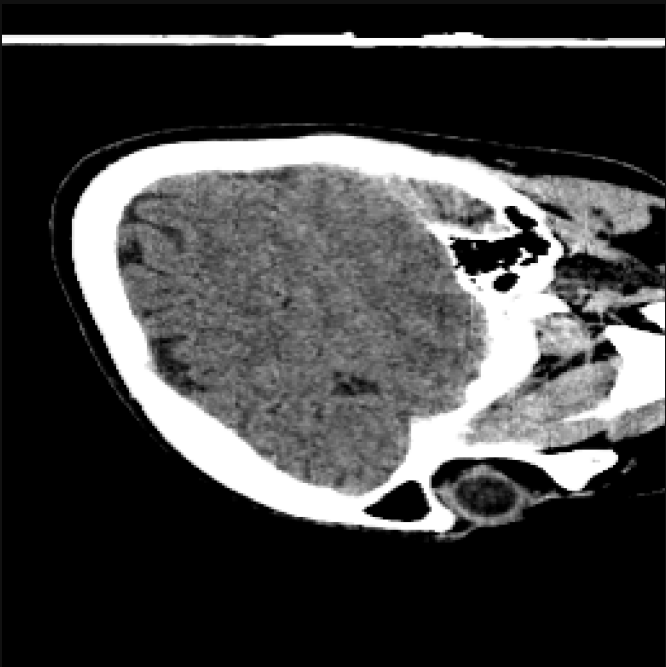

Axial (+3) Eval Composite



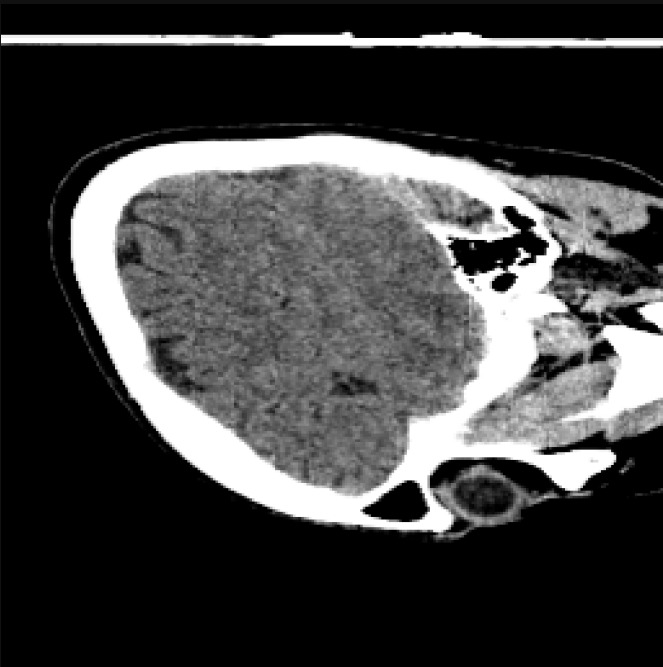

Patient: CQ500_0003
Dice: 0.0539 | IoU: 0.0277
Prec: 0.0909 | Rec: 0.0383 | Spec: 0.9998
TP:73 FP:730 FN:1834 TN:4191667

GT Vol: 4.45 mL | Pred Vol: 1.87 mL
RVD: -57.9%
HD95: 150.48 mm | ASSD: 119.69 mm

Lesions GT/Pred: 1/5
Lesion Sens/Prec: 0.00/0.00

Optimal Thresh: 0.30 (Dice 0.0662)

Diagnosis:
Severe under-segmentation; missed significant hemorrhage volume.
Boundary distance is large (HD95=150.5mm), indicating localized regions of poor boundary agreement even where bulk overlap looks fine.

Legend:
False Positive
False Negative
Ground Truth

Axial (Center) Image



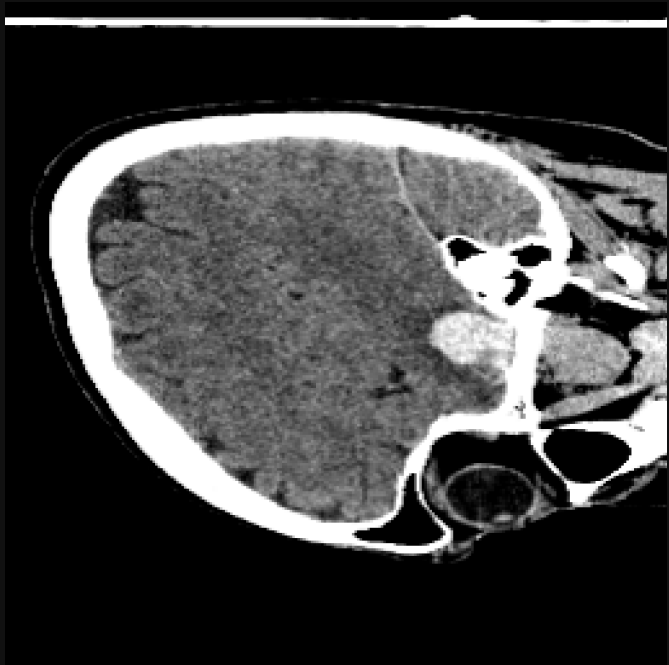

Axial (Center) Ground Truth



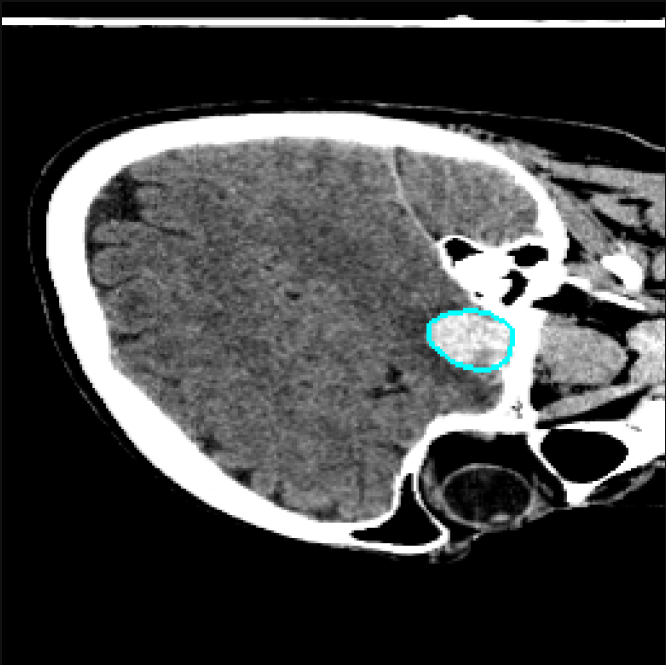

Axial (Center) Eval Composite



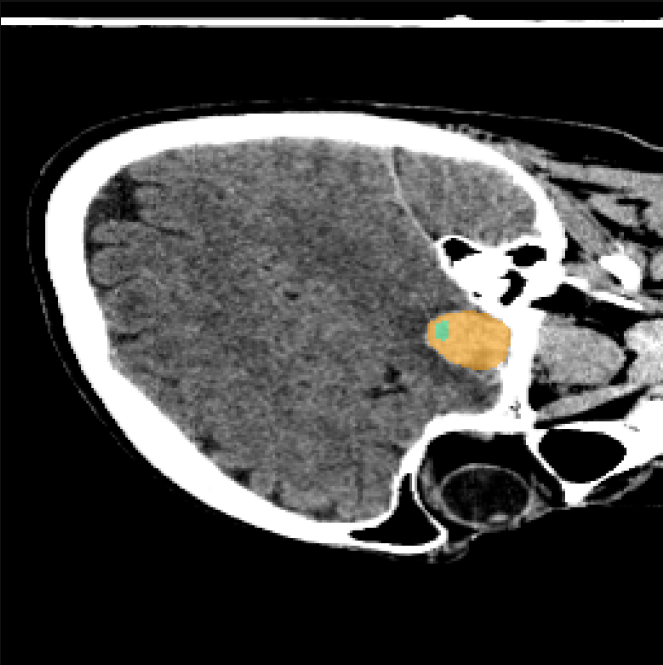

Axial (-3) Image



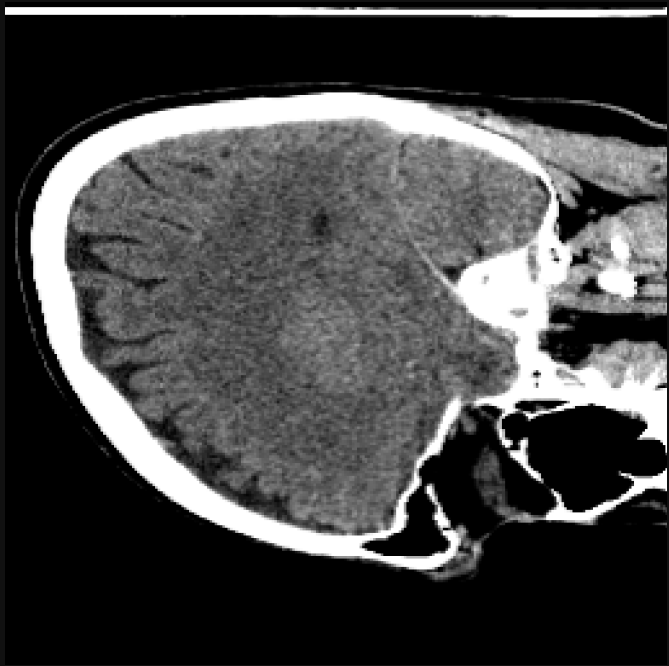

Axial (-3) Ground Truth



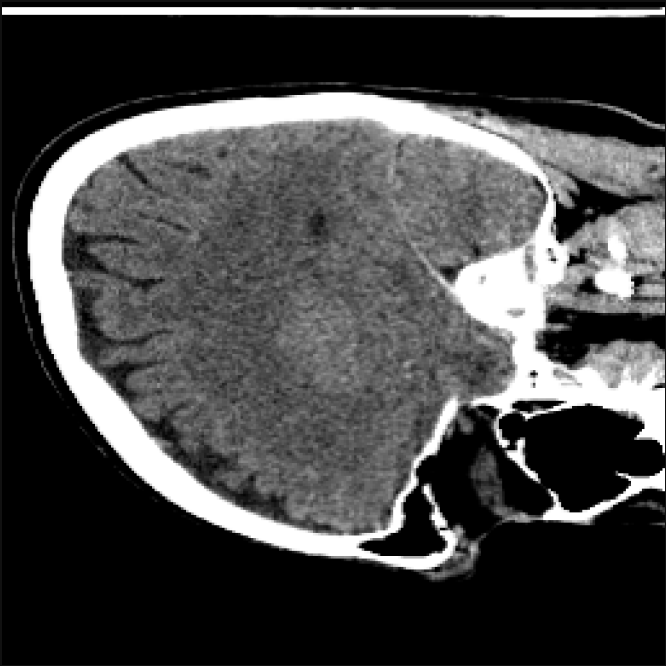

Axial (-3) Eval Composite

