

Axial (+3) Image



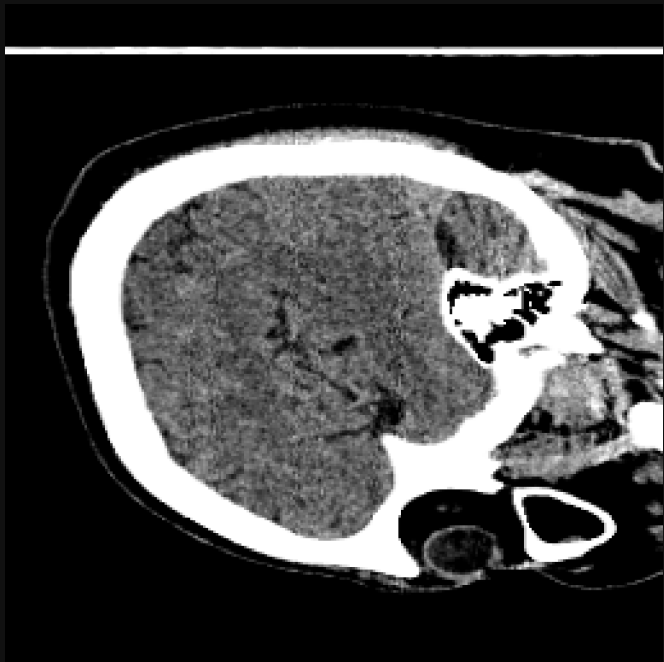

Axial (+3) Ground Truth



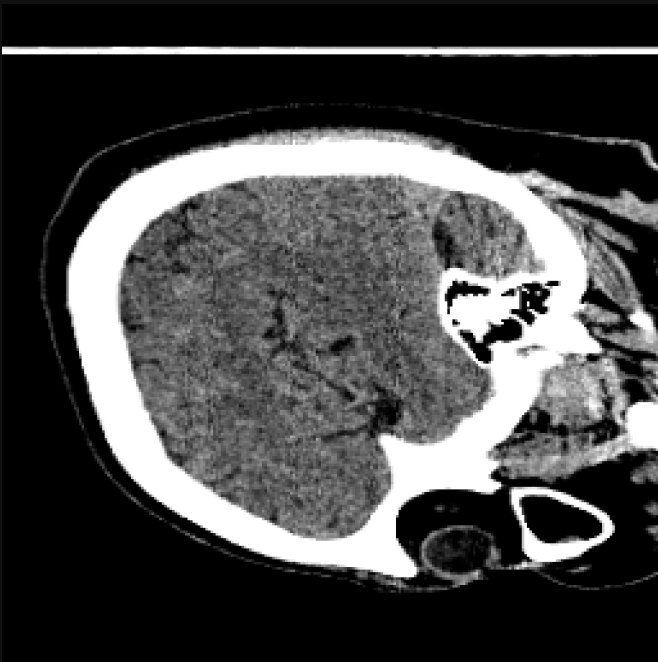

Axial (+3) Eval Composite



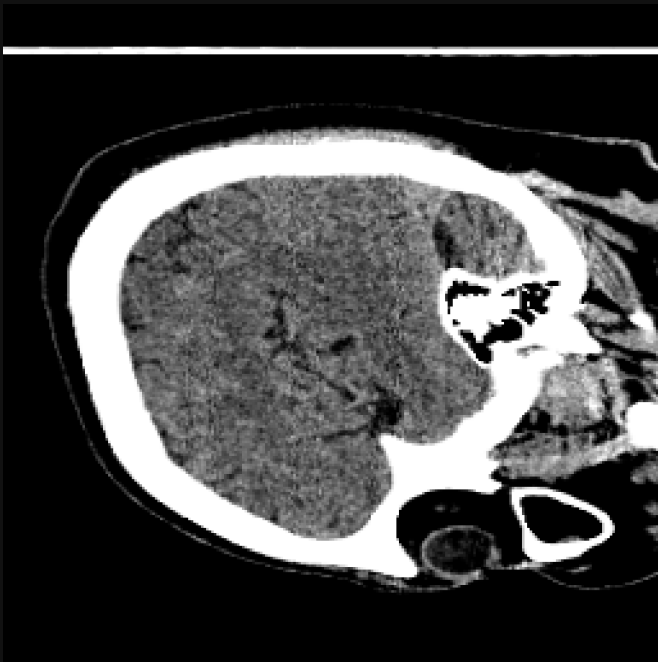

Patient: CQ500_0004
Dice: 0.1348 | IoU: 0.0723
Prec: 0.1515 | Rec: 0.1214 | Spec: 1.0000
TP:25 FP:140 FN:181 TN:4193958

GT Vol: 0.55 mL | Pred Vol: 0.44 mL
RVD: -19.9%
HD95: 35.08 mm | ASSD: 24.05 mm

Lesions GT/Pred: 1/3
Lesion Sens/Prec: 1.00/0.33

Optimal Thresh: 0.40 (Dice 0.1422)

Diagnosis:
Model struggled on a small lesion (GT volume 0.55 mL) — low Dice here is partly a size-effect artifact, not purely a model failure. Boundary distance is large (HD95=35.1mm), indicating localized regions of substantial disagreement even where bulk overlap looks fine.

True Positive
False Positive
False Negative
Ground Truth

Axial (Center) Image



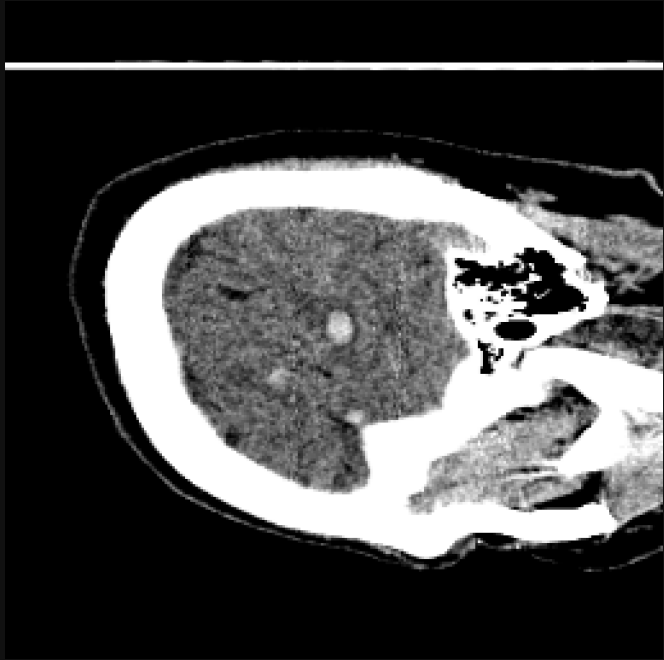

Axial (Center) Ground Truth



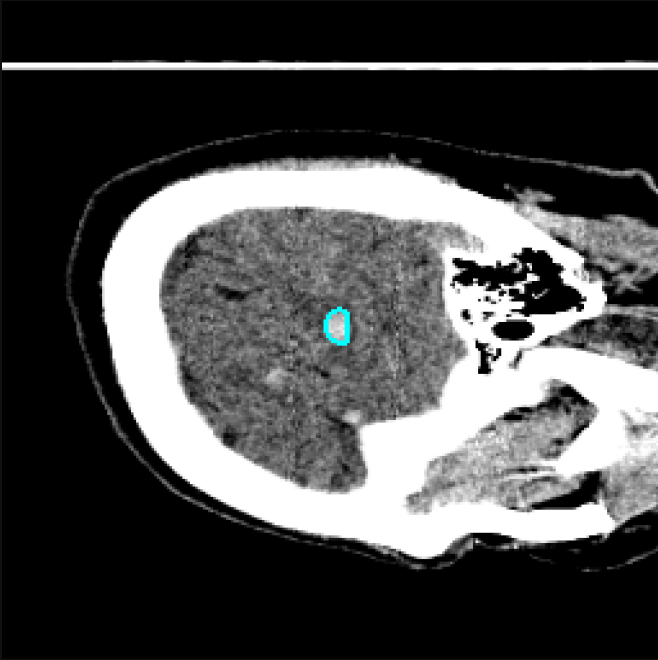

Axial (Center) Eval Composite



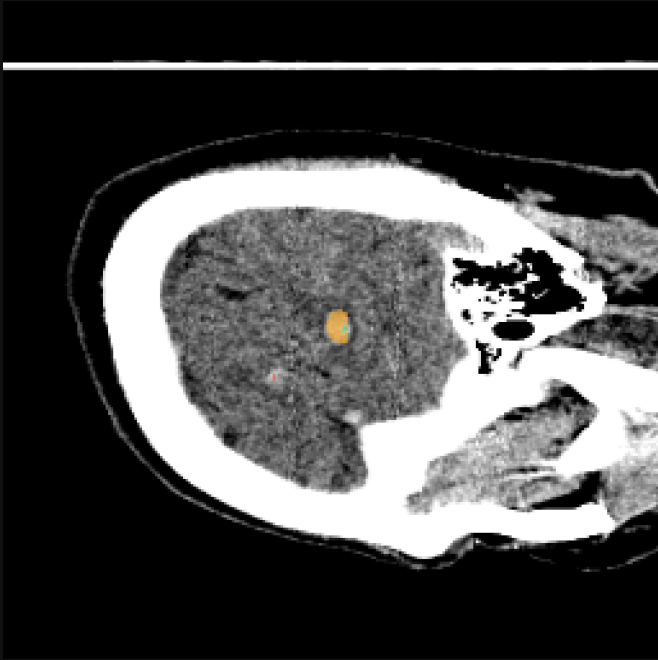

Axial (-3) Image



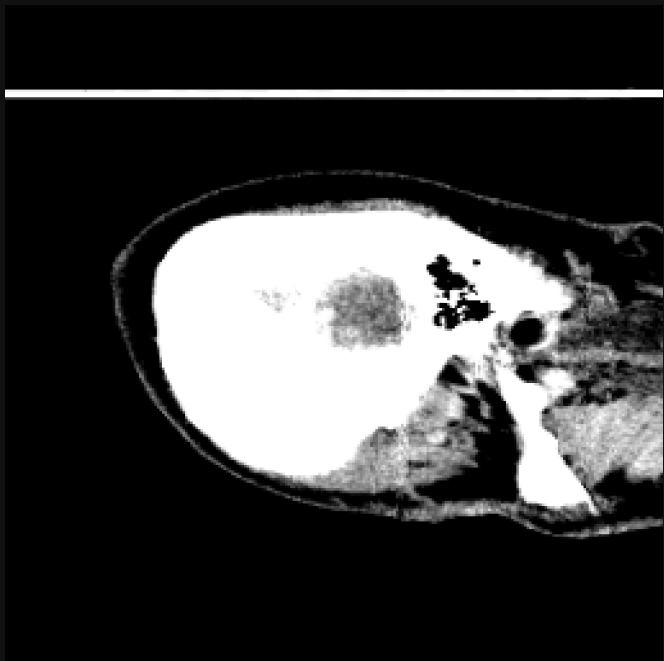

Axial (-3) Ground Truth



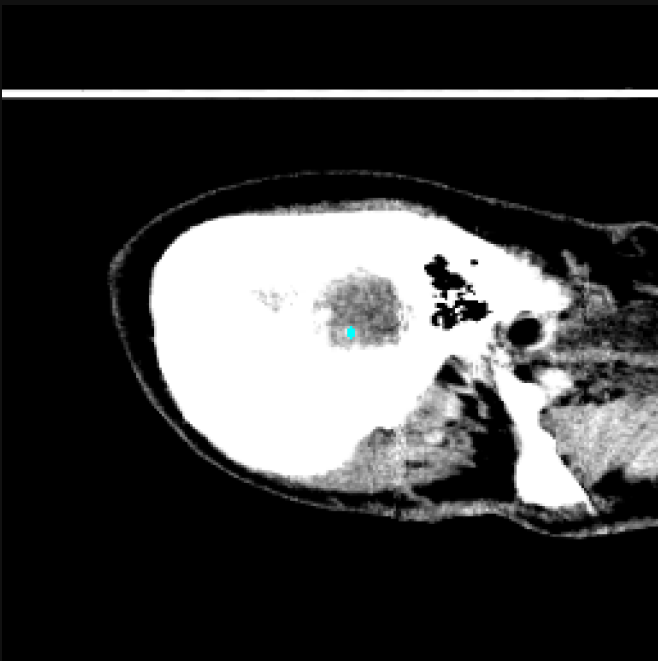

Axial (-3) Eval Composite

