Axial (+3) Image



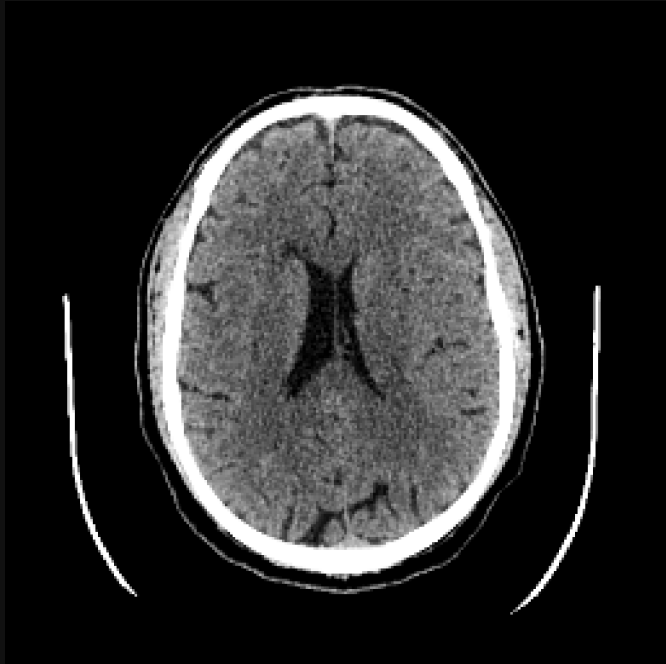

Axial (+3) Ground Truth



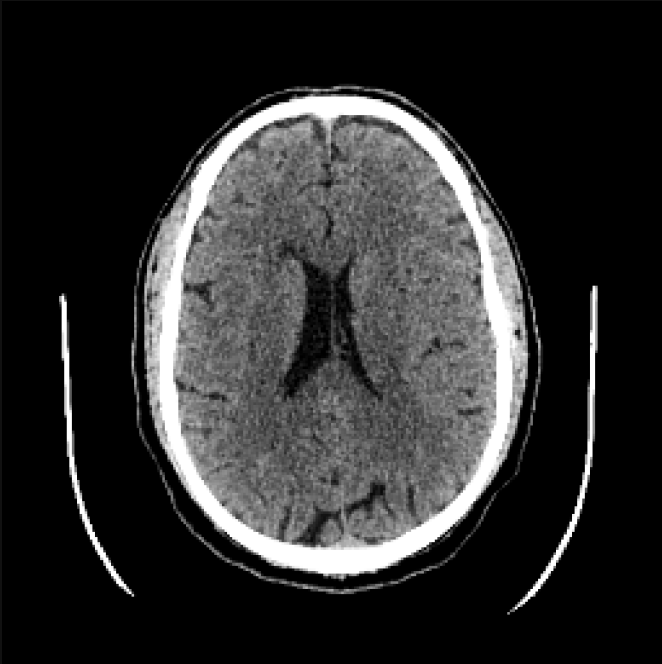

Axial (+3) Eval Composite



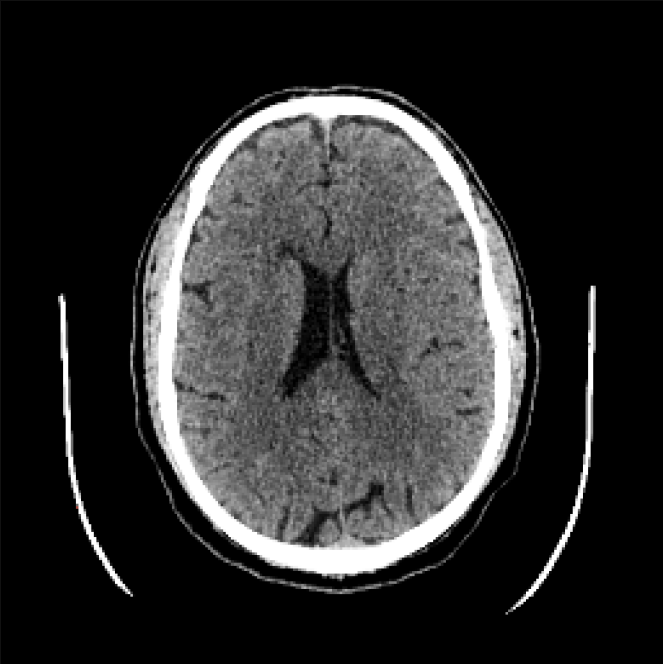

Patient: CQ500_0009
Dice: 0.3179 | IoU: 0.1890
Prec: 0.4387 | Rec: 0.2492 | Spec: 0.9997
TP:1059 FP:1355 FN:3190 TN:4188700

GT Vol: 19.78 mL | Pred Vol: 11.24 mL
RVD: -43.2%
HD95: 139.72 mm | ASSD: 84.41 mm

Lesions GT/Pred: 1/12
Lesion Sens/Prec: 1.00/0.08

Optimal Thresh: 0.70 (Dice 0.3242)

Diagnosis:
Severe under-segmentation; missed significant hemorrhage volume.
Boundary distance is large (HD95=139.7mm), indicating localized regions of poor boundary agreement even where bulk overlap looks fine.

Legend:
False Positive
False Negative
Ground Truth

Axial (Center) Image



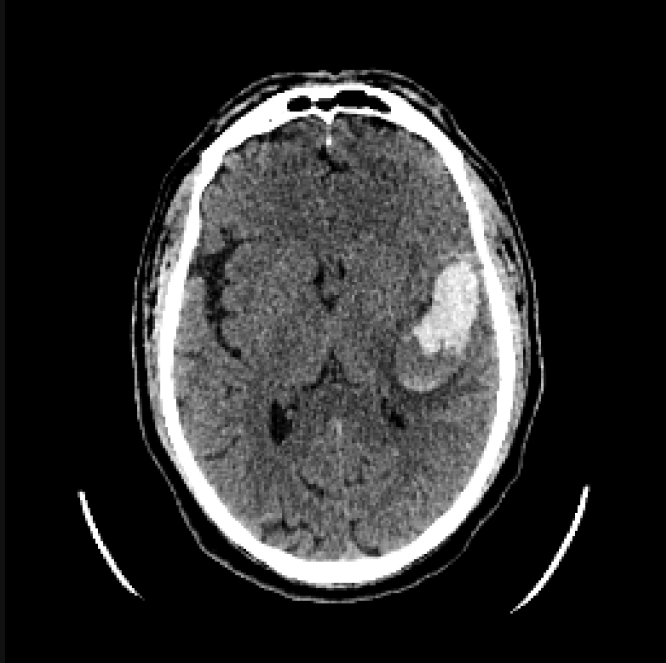

Axial (Center) Ground Truth



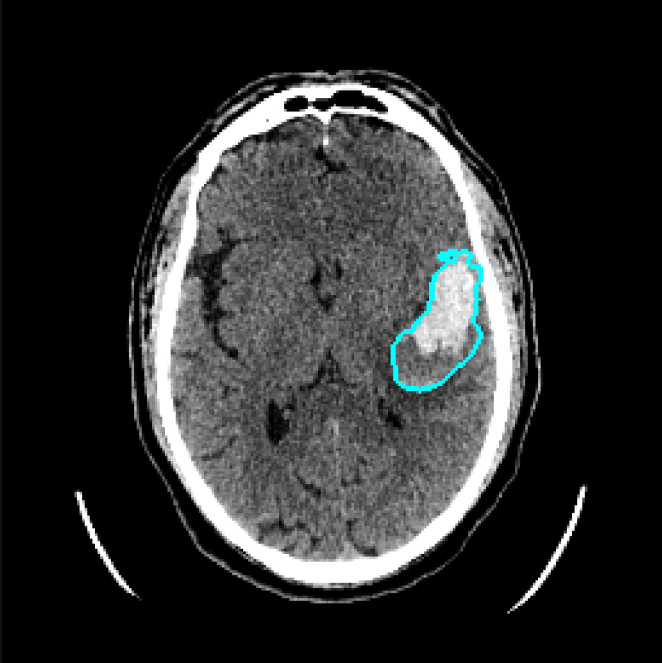

Axial (Center) Eval Composite



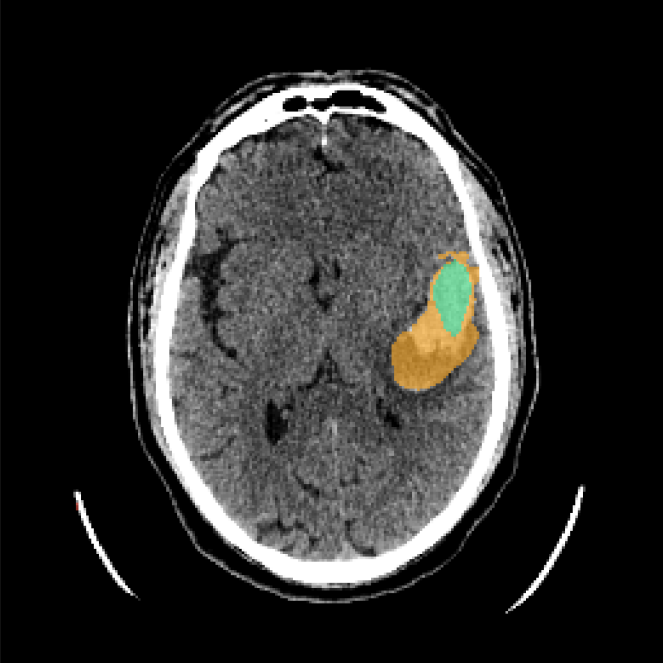

Axial (-3) Image



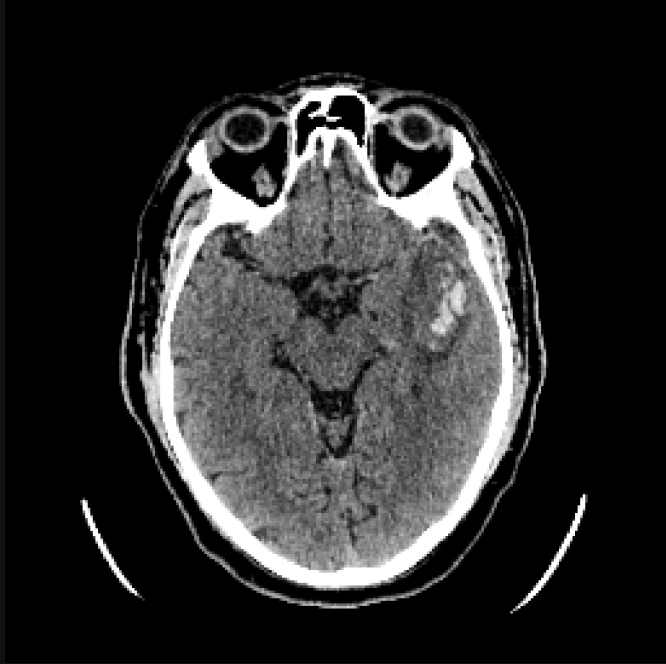

Axial (-3) Ground Truth



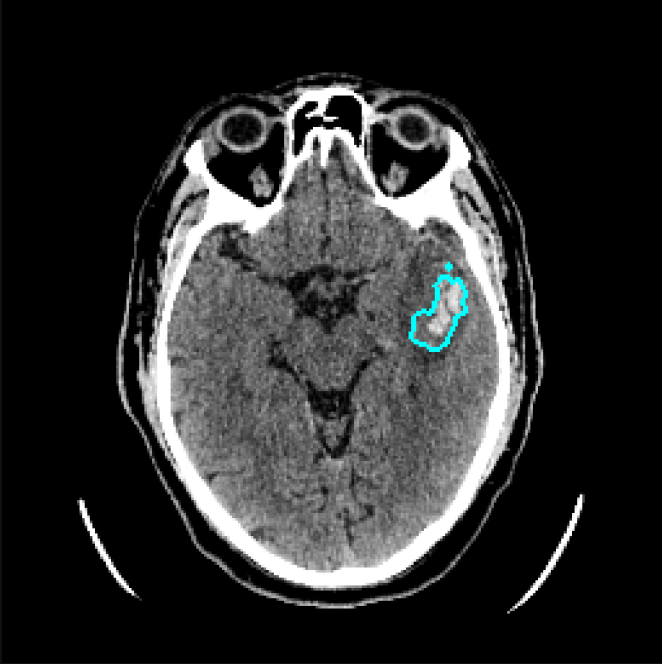

Axial (-3) Eval Composite

