

Axial (+3) Image



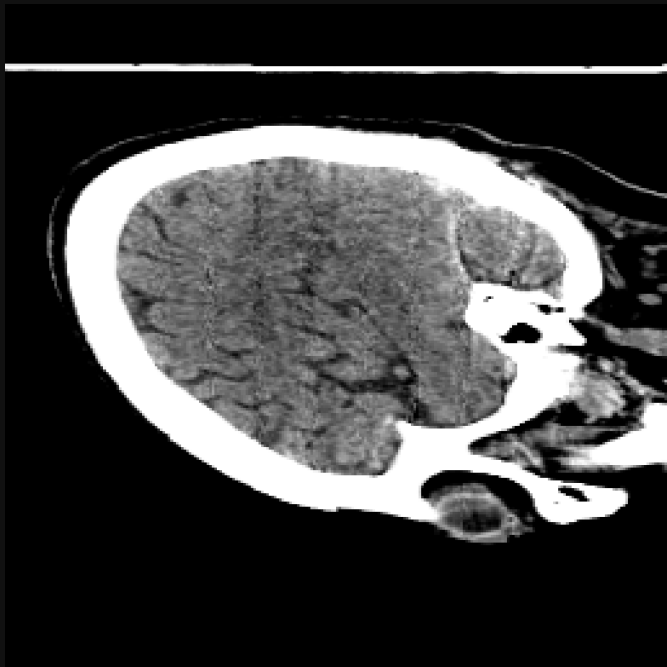

Axial (+3) Ground Truth



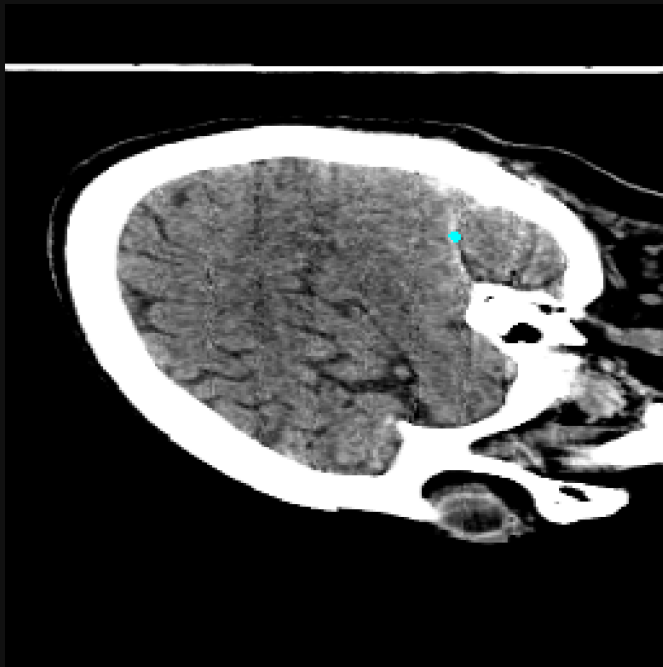

Axial (+3) Eval Composite



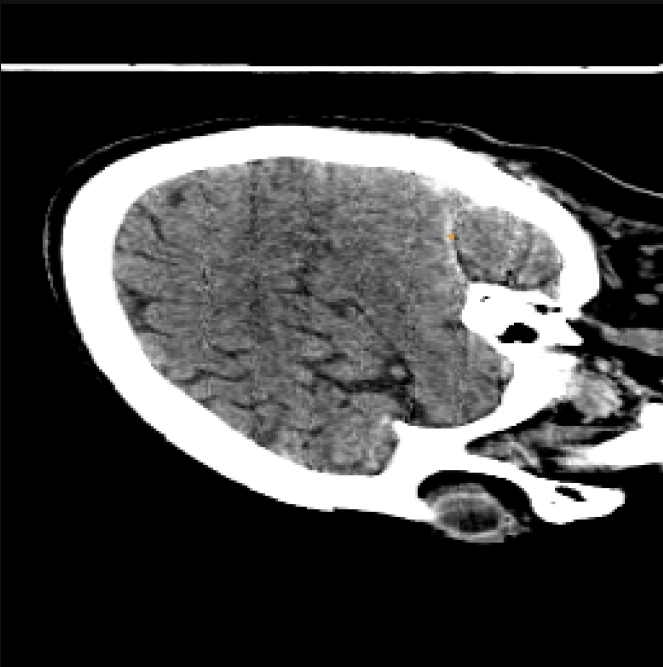

Patient: CQ500_0010
Dice: 0.1058 | IoU: 0.0558
Prec: 0.1130 | Rec: 0.0994 | Spec: 0.9995
TP:243 FP:1907 FN:2202 TN:4189952

GT Vol: 6.75 mL | Pred Vol: 5.93 mL
RVD: -12.1%
HD95: 93.68 mm | ASSD: 70.46 mm

Lesions GT/Pred: 1/3
Lesion Sens/Prec: 0.00/0.00

Optimal Thresh: 0.30 (Dice 0.1189)

Diagnosis:
Severe under-segmentation; missed significant hemorrhage volume.
Boundary distance is large (HD95=93.7mm), indicating localized regions of
severe under-segmentation even where bulk overlap looks fine.

True Positive
False Positive
False Negative
Ground Truth

Axial (Center) Image



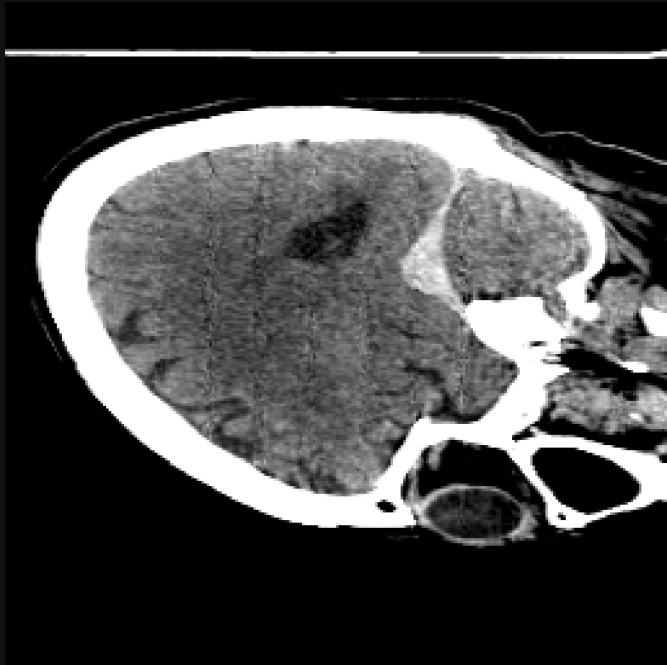

Axial (Center) Ground Truth



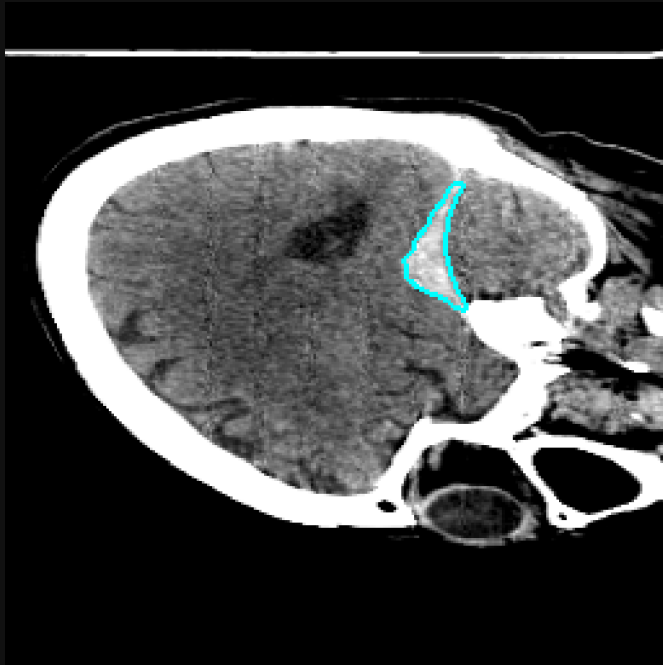

Axial (Center) Eval Composite



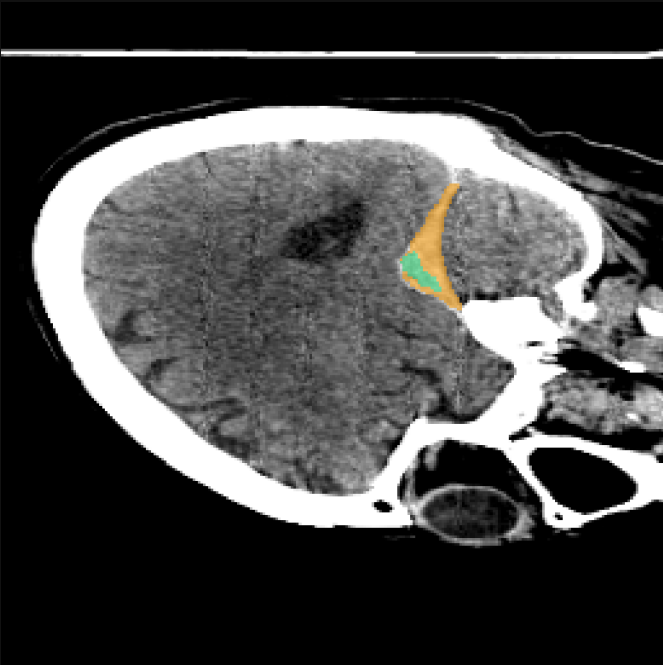

Axial (-3) Image



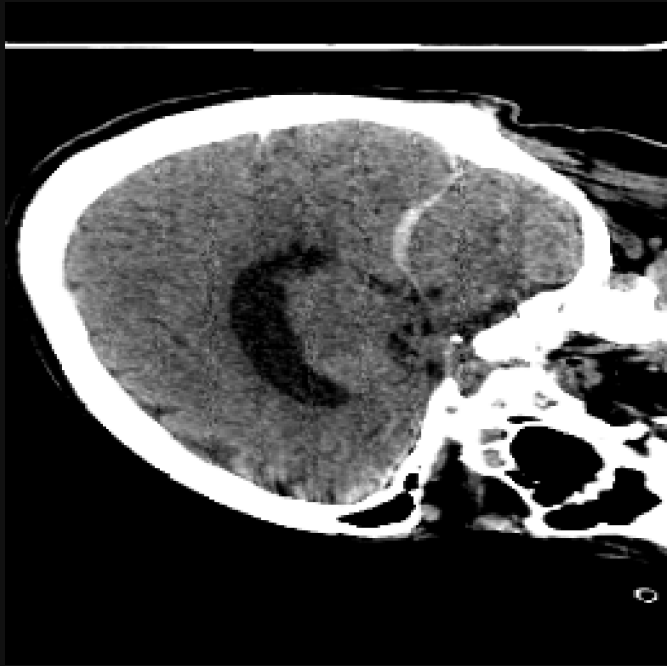

Axial (-3) Ground Truth



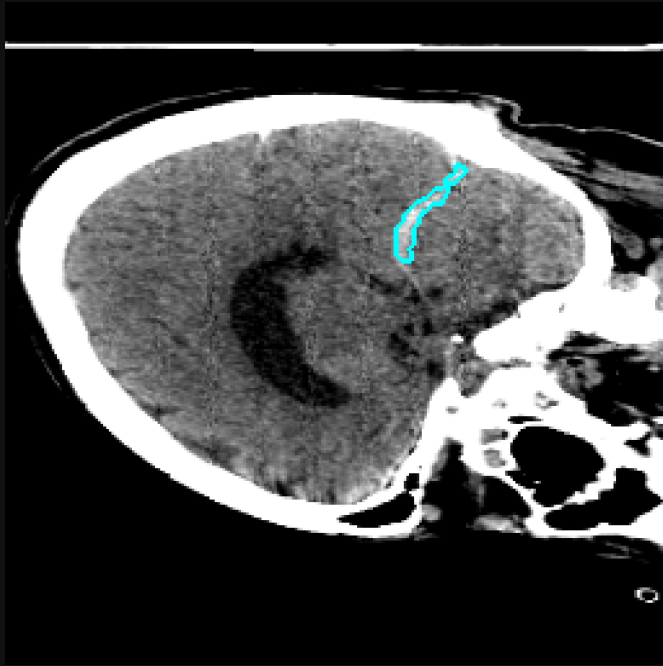

Axial (-3) Eval Composite

