

Axial (+3) Image



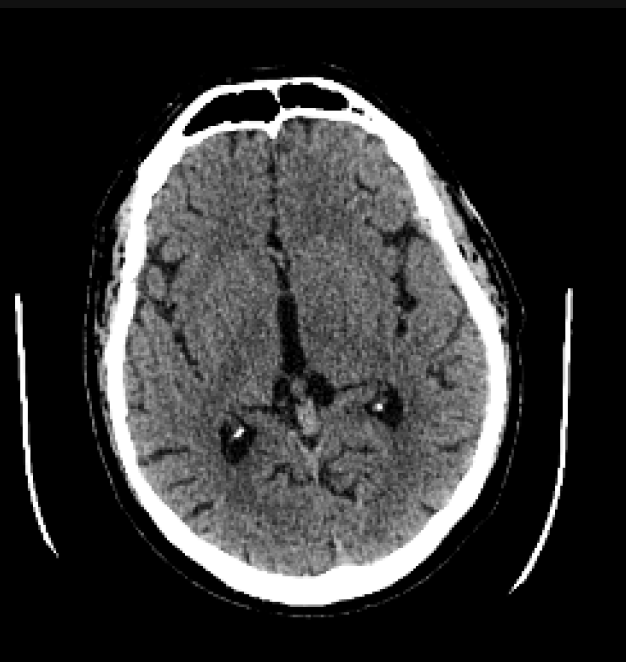

Axial (+3) Ground Truth



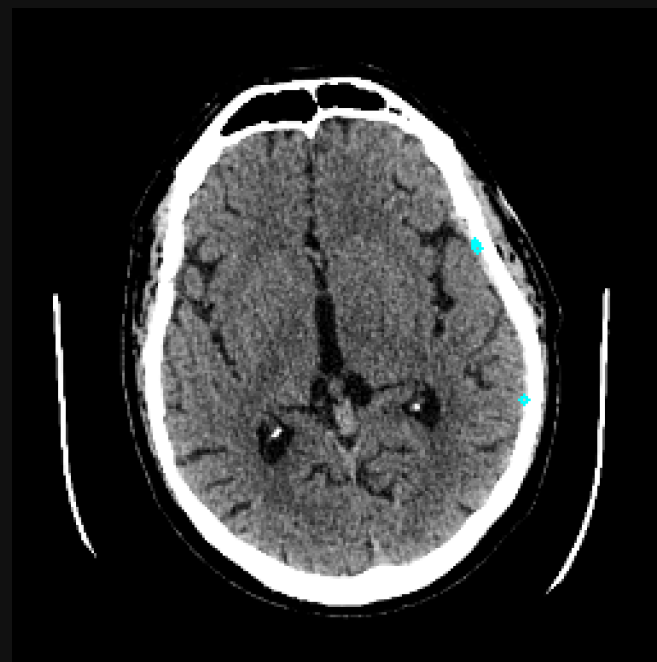

Axial (+3) Eval Composite



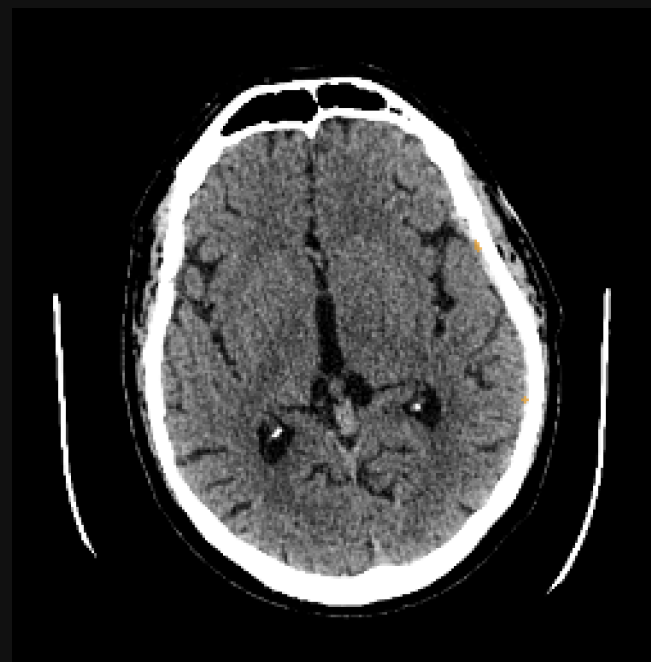

Patient: CQ500_0015
Dice: 0.0000 | IoU: 0.0000
Prec: 0.0000 | Rec: 0.0000 | Spec: 0.9999
TP:0 FP:543 FN:504 TN:4193257

GT Vol: 2.21 mL | Pred Vol: 2.39 mL
RVD: +7.7%
HD95: 174.07 mm | ASSD: 96.17 mm

Lesions GT/Pred: 2/7
Lesion Sens/Prec: 0.00/0.00

Optimal Thresh: 0.30 (Dice 0.0000)

Diagnosis:
Severe over-segmentation; spurious false-positive clusters present.
Model for HD95 missed 2 of 2 distinct hemorrhage foci entirely, despite
moderate false-positive overlap on the detected ones. Boundary distance is
large (HD95 = 174.1mm), indicating localized regions of substantial
disagreement even where bulk overlap looks fine.

Axial (Center) Image



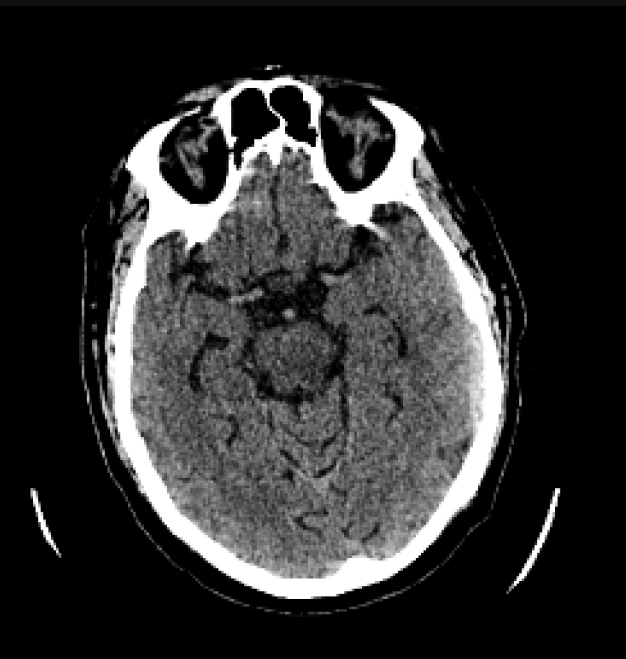

Axial (Center) Ground Truth



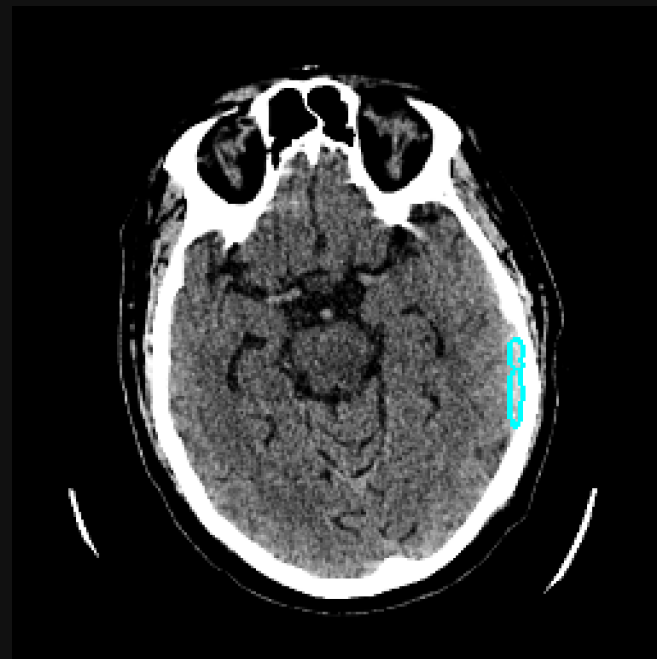

Axial (Center) Eval Composite



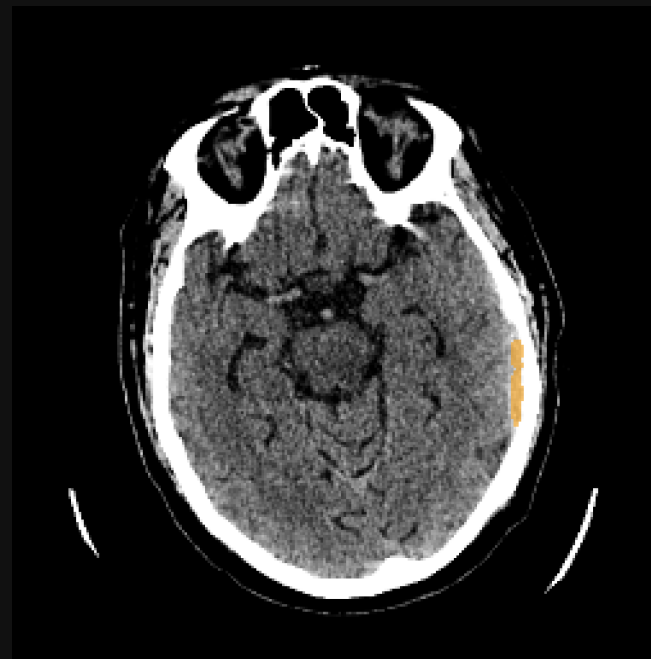

Axial (-3) Image



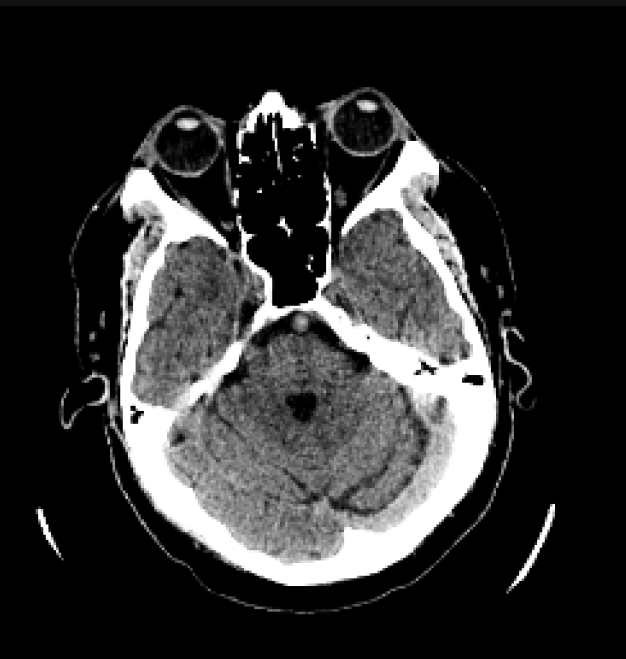

Axial (-3) Ground Truth



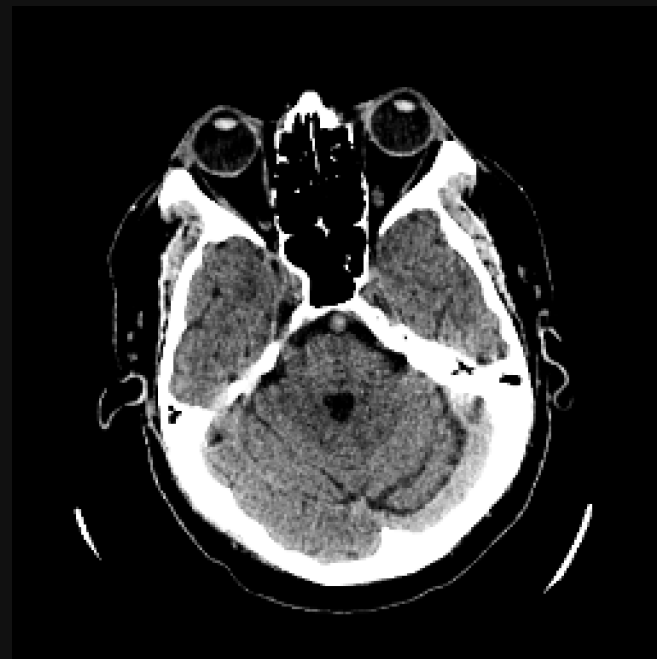

Axial (-3) Eval Composite

