Axial (+3) Image



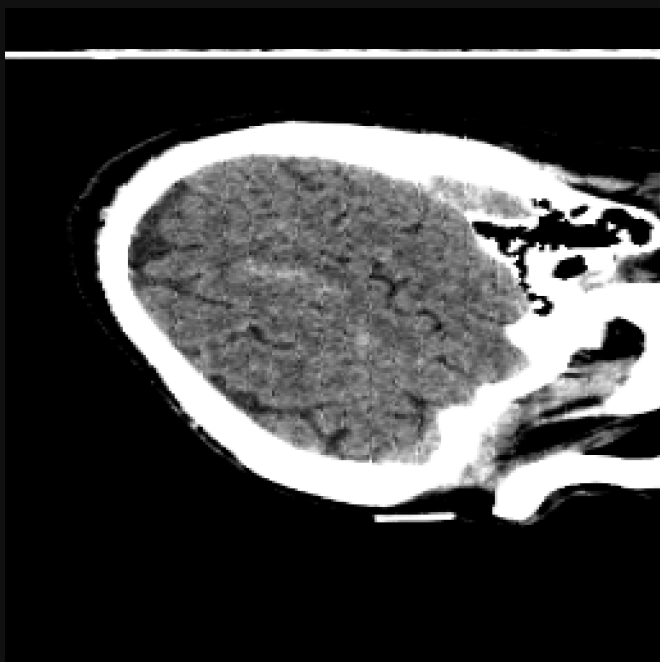

Axial (+3) Ground Truth



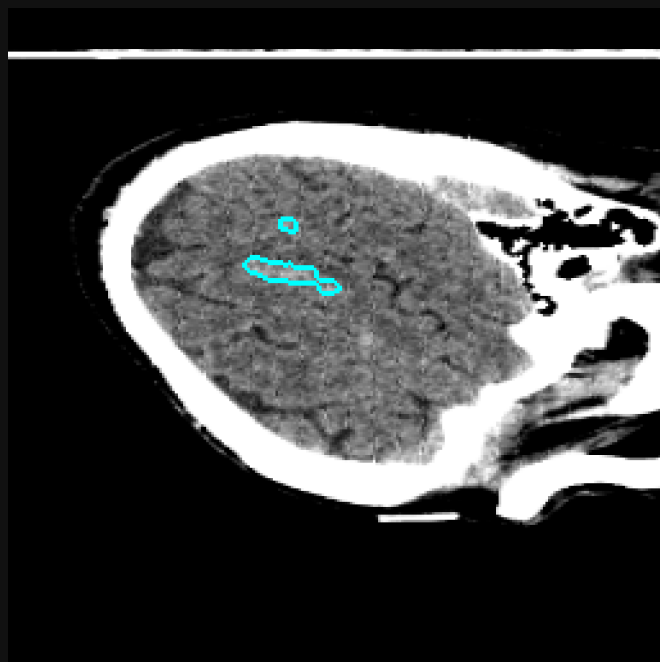

Axial (+3) Eval Composite



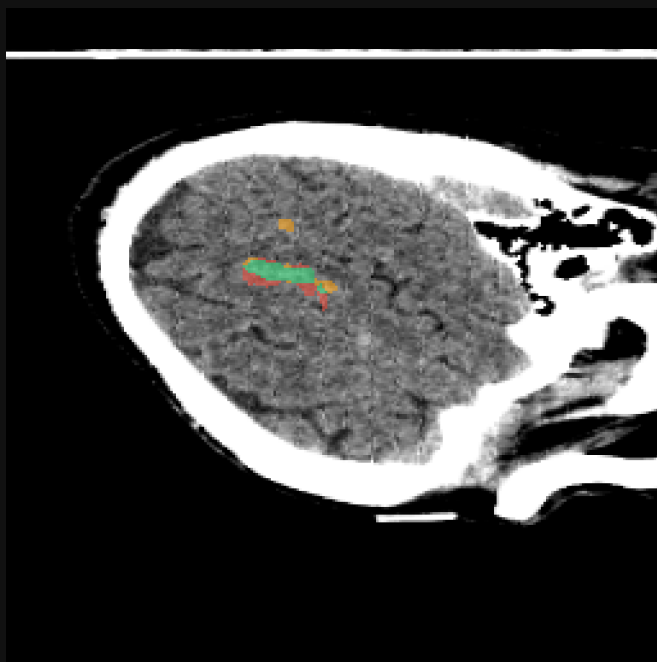

Patient: CQ500_0018
Dice: 0.2912 | IoU: 0.1704
Prec: 0.2816 | Rec: 0.3014 | Spec: 0.9994
TP:907 FP:2314 FN:2102 TN:4188981

GT Vol: 6.02 mL | Pred Vol: 6.44 mL
RVD: +7.0%
HD95: 67.99 mm | ASSD: 8.37 mm

Lesions GT/Pred: 6/4
Lesion Sens/Prec: 0.17/0.25

Optimal Thresh: 0.70 (Dice 0.3038)

Diagnosis:
Severe over-segmentation; spurious false-positive clusters present.
Near-total Recall missed 5 of 6 distinct hemorrhage foci entirely, despite
partial False-Positive overlap on the detected ones. Boundary distance is
large (HD95 = 68.0mm), indicating localized regions of substantial
disagreement even where bulk overlap looks fine.

Axial (Center) Image



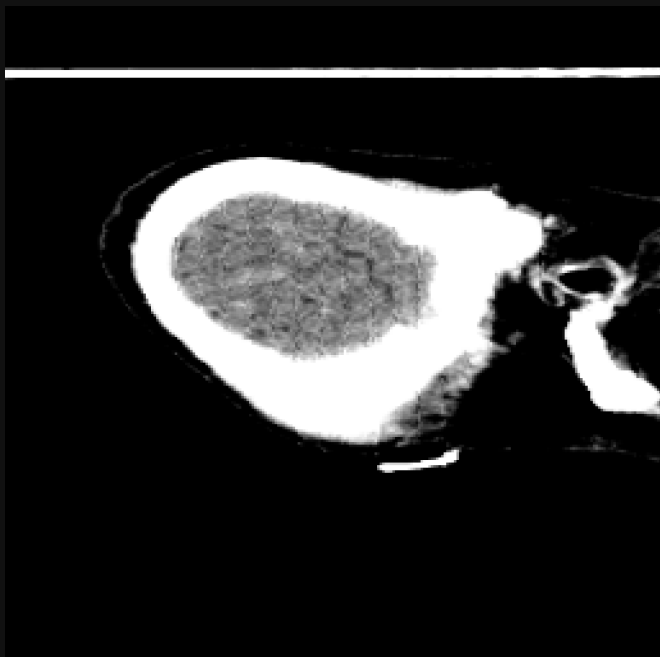

Axial (Center) Ground Truth



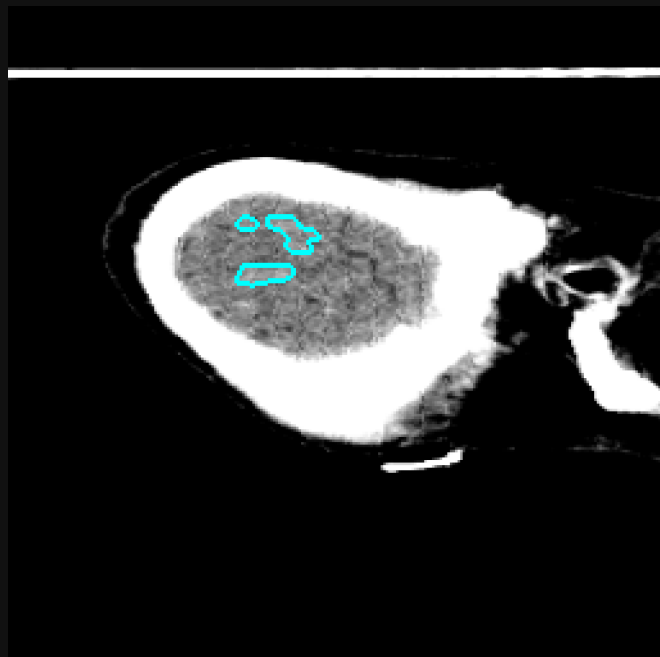

Axial (Center) Eval Composite



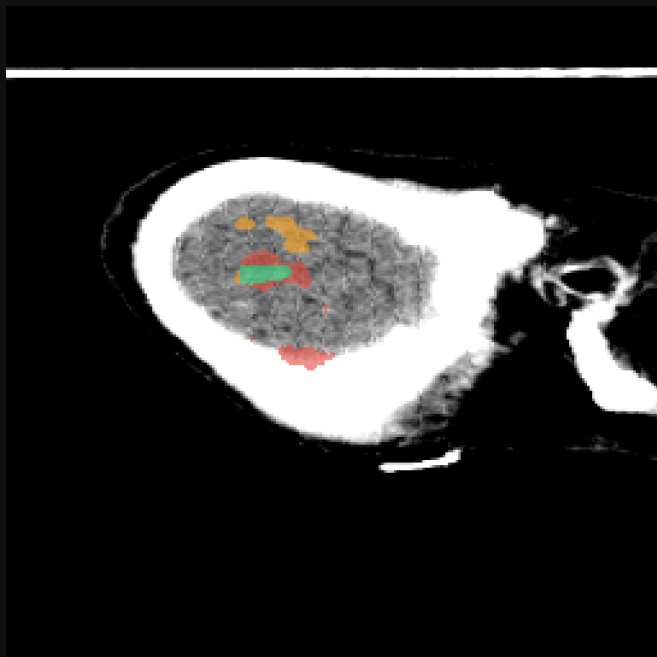

Axial (-3) Image



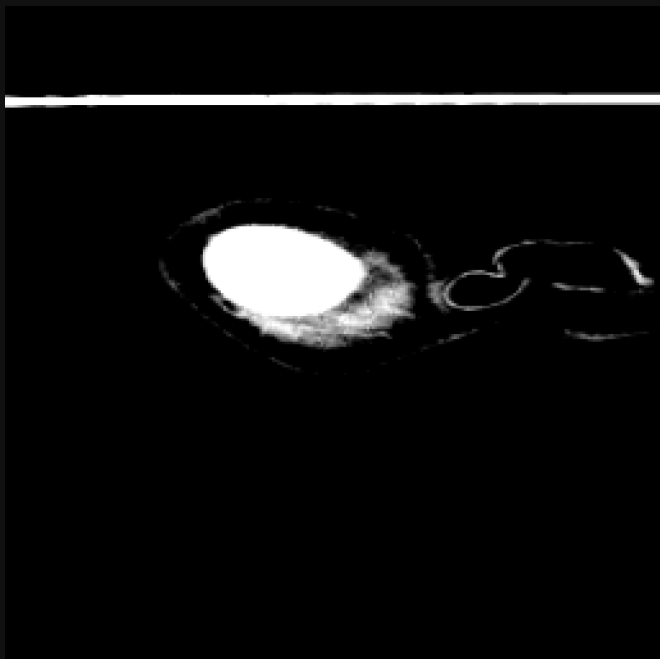

Axial (-3) Ground Truth



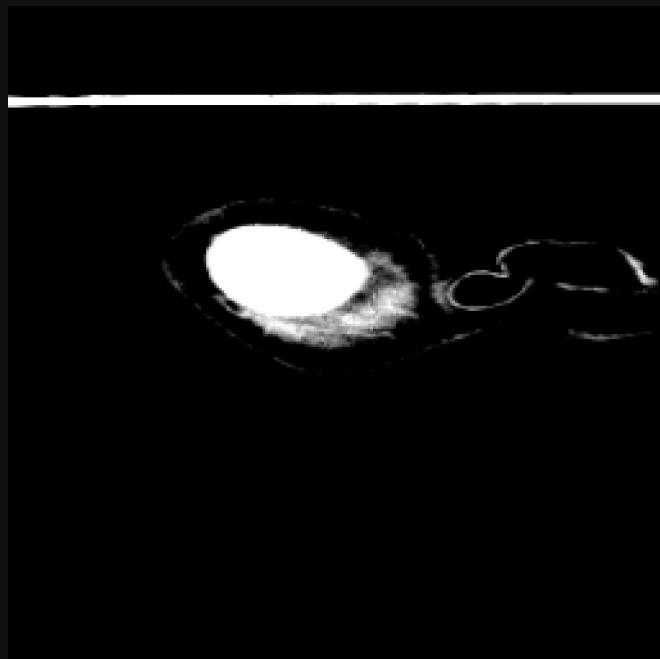

Axial (-3) Eval Composite

