Axial (+3) Image



Axial (+3) Ground Truth



Axial (+3) Eval Composite



Patient: CQ500_0020
Dice: 0.0000 | IoU: 0.0000
Prec: 0.0000 | Rec: 0.0000 | Spec: 0.9993
TP:0 FP:2881 FN:2072 TN:4189351

GT Vol: 0.61 mL | Pred Vol: 0.85 mL
RVD: +39.0%
HD95: 106.63 mm | ASSD: 69.21 mm

Lesions GT/Pred: 1/3
Lesion Sens/Prec: 0.00/0.00

Optimal Thresh: 0.30 (Dice 0.0000)

Diagnosis:
Model struggled on a small lesion (GT volume 0.61 mL) — low Dice here is partly a size-effect artifact, not purely a model failure. Boundary distance is large (HD95=106.6mm), indicating localized regions of substantial disagreement even where bulk overlap looks fine.

True Positive
False Positive
False Negative
Ground Truth

Axial (Center) Image



Axial (Center) Ground Truth



Axial (Center) Eval Composite



Axial (-3) Image



Axial (-3) Ground Truth



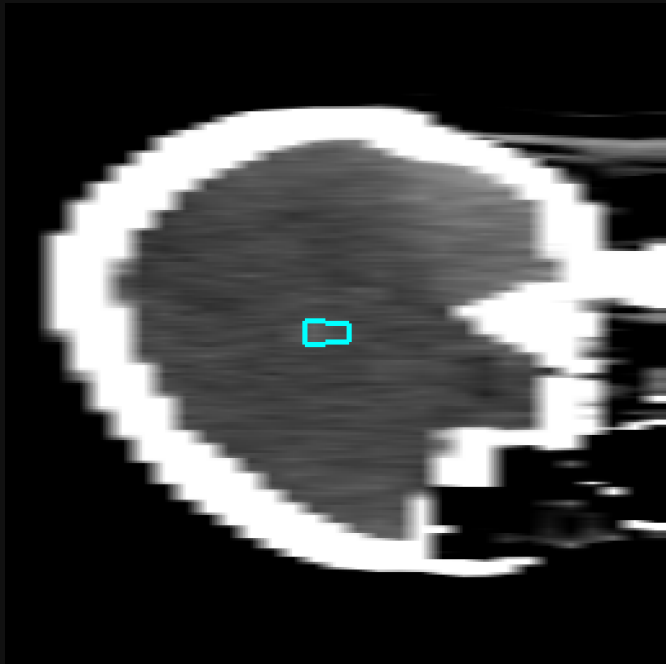

Axial (-3) Eval Composite

