Axial (+3) Image



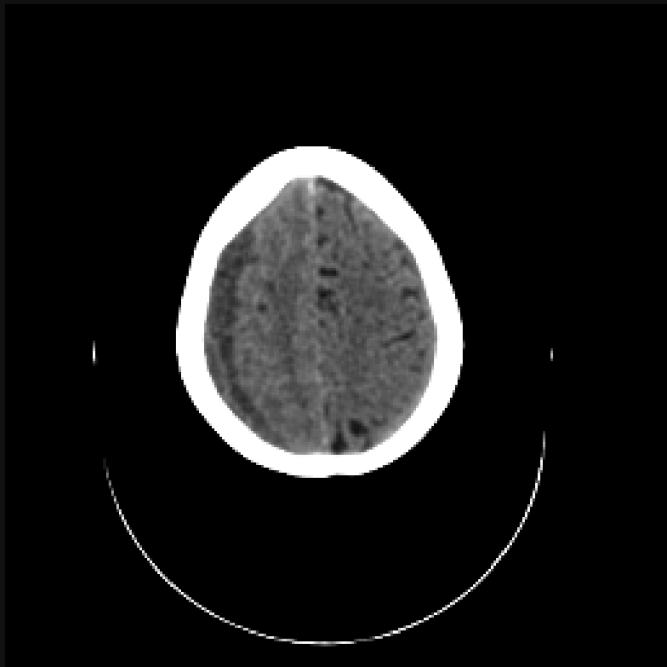

Axial (+3) Ground Truth



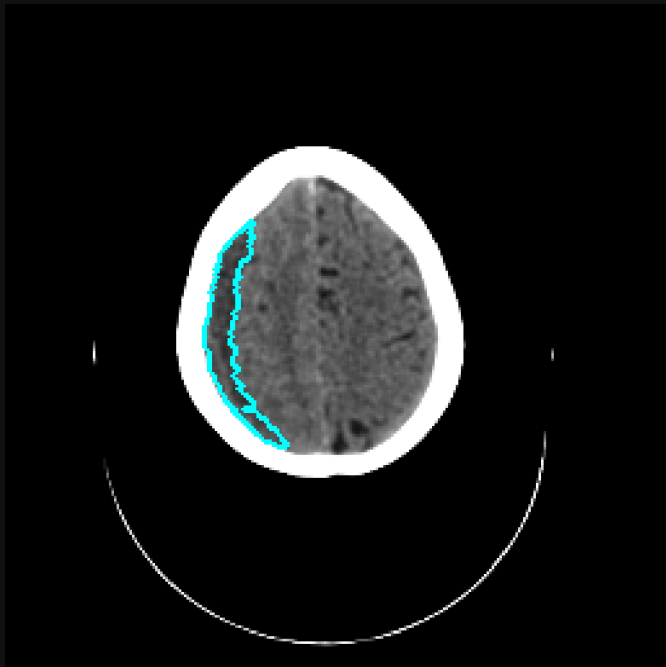

Axial (+3) Eval Composite



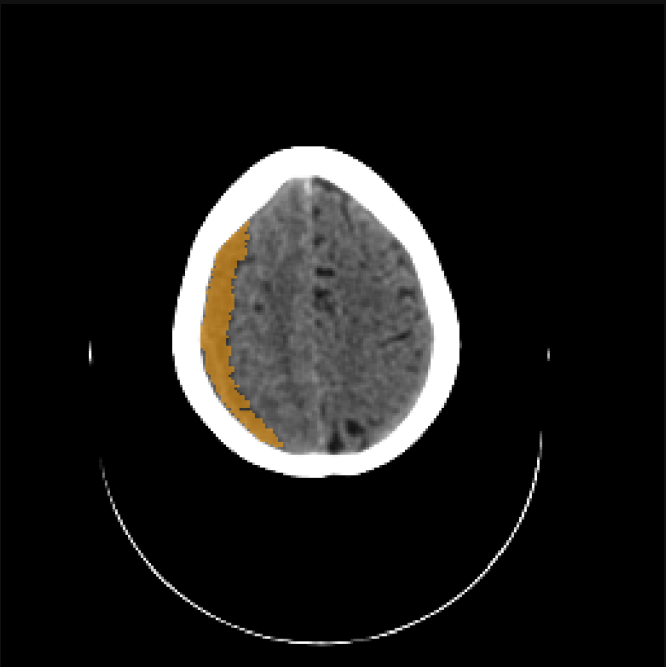

Patient: CQ500_0021
Dice: 0.1509 | IoU: 0.0816
Prec: 0.5491 | Rec: 0.0875 | Spec: 0.9998
TP:968 FP:795 FN:10098 TN:4182443

GT Vol: 83.77 mL | Pred Vol: 13.35 mL
RVD: -84.1%
HD95: 77.89 mm | ASSD: 9.01 mm

Lesions GT/Pred: 1/2
Lesion Sens/Prec: 0.00/0.00

Optimal Thresh: 0.30 (Dice 0.1574)

Diagnosis:
Severe under-segmentation; missed significant hemorrhage volume.
Boundary distance is large (HD95=77.9mm), indicating localized regions of
substantial mis-segment even where bulk overlap looks fine.

True Positive
False Positive
False Negative
Ground Truth

Axial (Center) Image



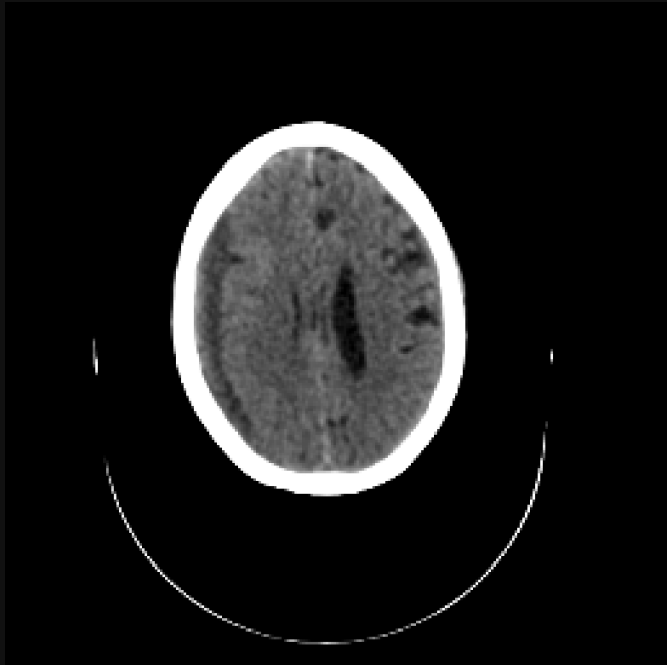

Axial (Center) Ground Truth



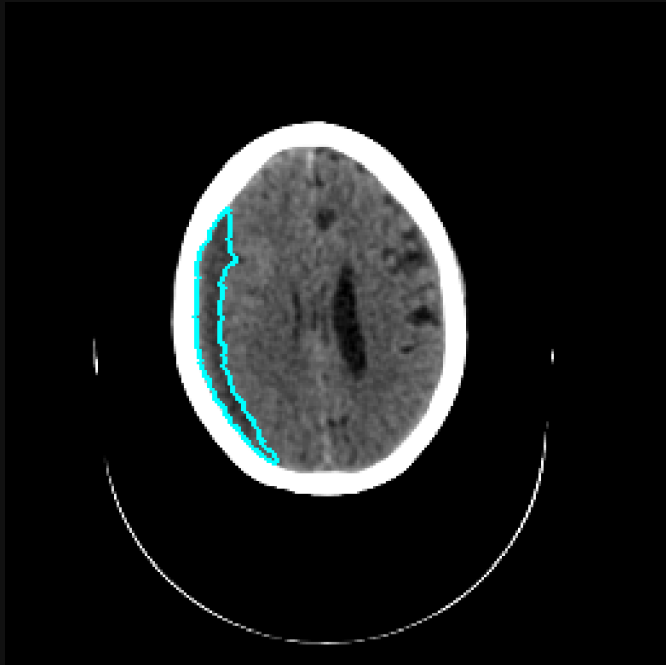

Axial (Center) Eval Composite



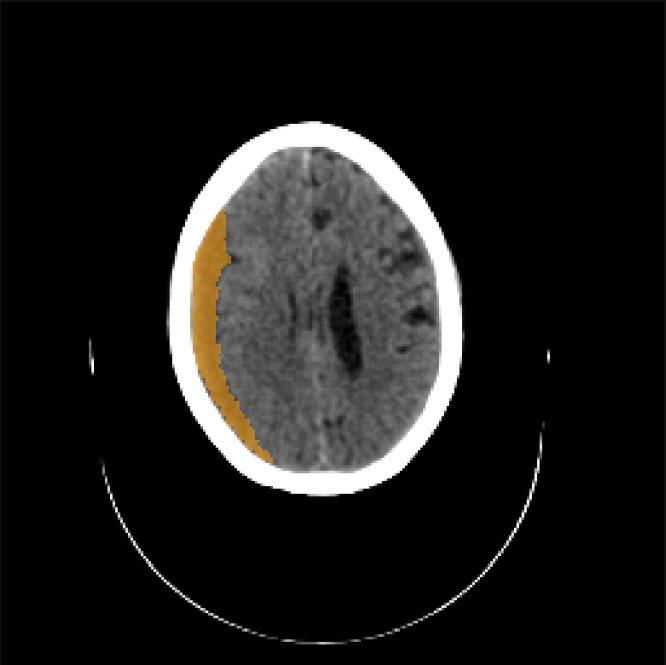

Axial (-3) Image



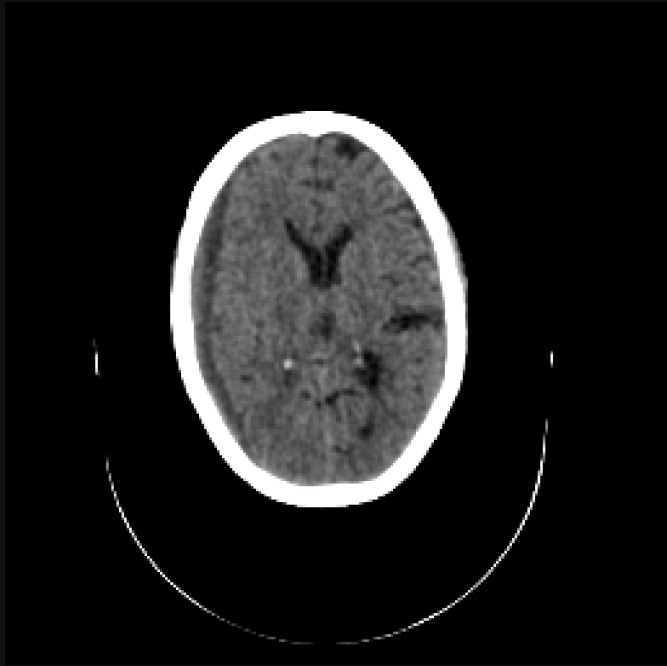

Axial (-3) Ground Truth



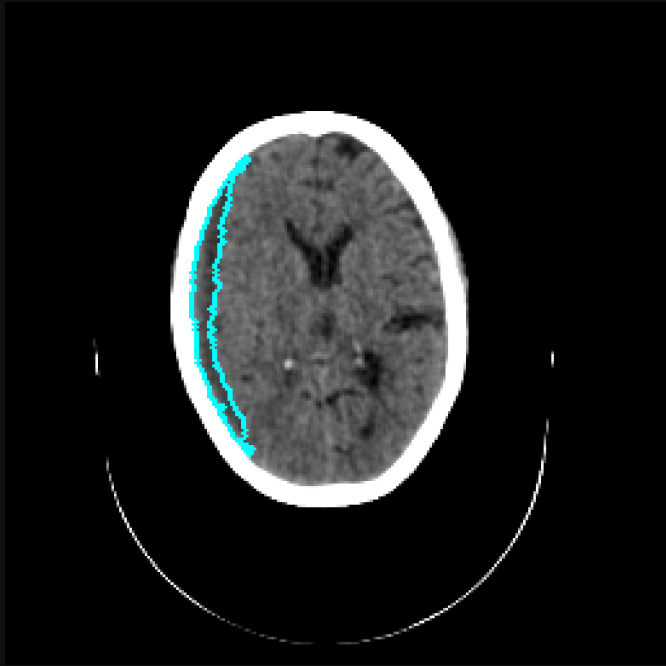

Axial (-3) Eval Composite

