

Axial (+3) Image



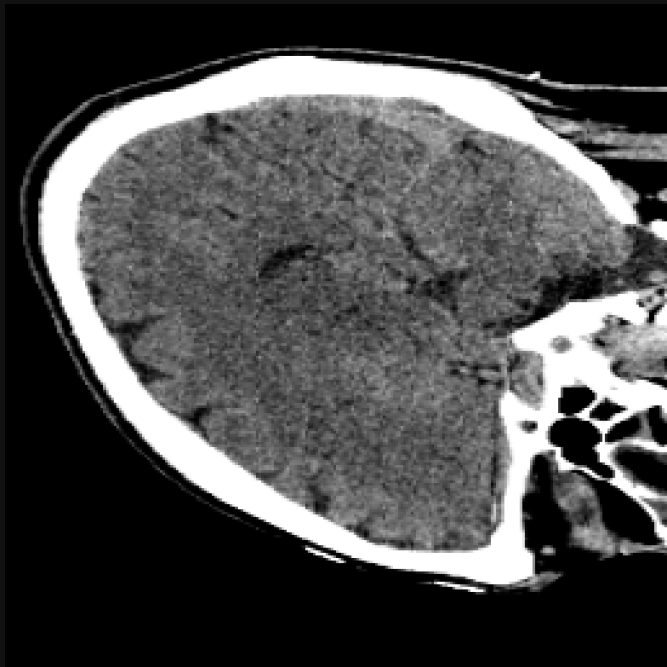

Axial (+3) Ground Truth



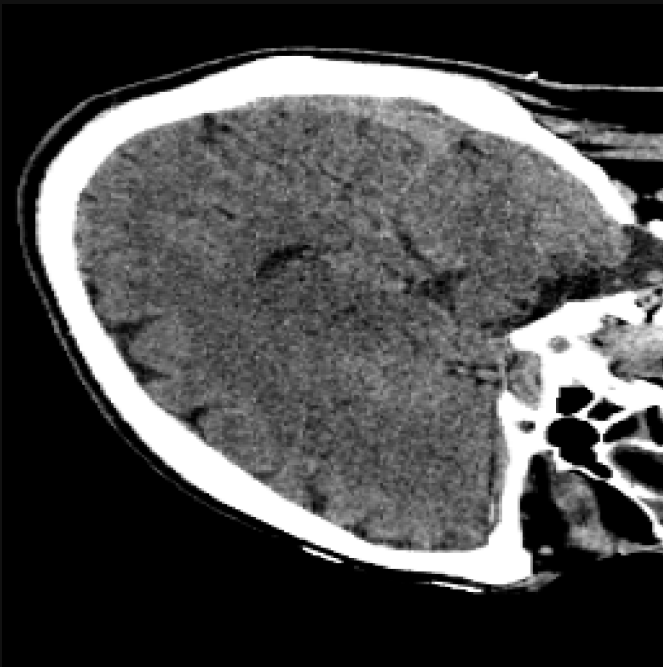

Axial (+3) Eval Composite



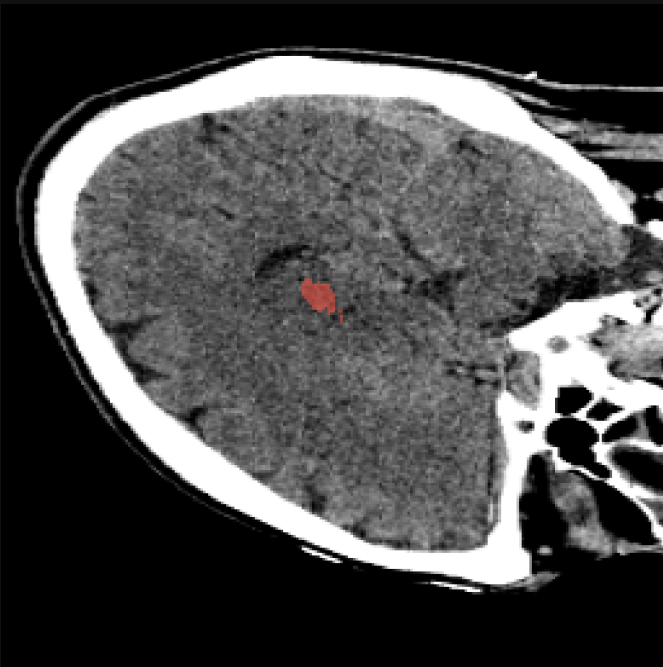

Patient: CQ500_0022
Dice: 0.6154 | IoU: 0.4444
Prec: 0.5395 | Rec: 0.7161 | Spec: 0.9995
TP:2419 FP:2065 FN:959 TN:4188861

GT Vol: 6.29 mL | Pred Vol: 8.35 mL
RVD: +32.7%
HD95: 50.45 mm | ASSD: 14.11 mm

Lesions GT/Pred: 1/4
Lesion Sens/Prec: 1.00/0.25

Optimal Thresh: 0.70 (Dice 0.6381)

Diagnosis:
Tendency toward over-segmentation and false-positive boundaries.
Boundary distance is large (HD95=50.5mm), indicating localized regions of
substantial mis-segment even where bulk overlap looks fine.

True Positive
False Positive
False Negative
Ground Truth

Axial (Center) Image



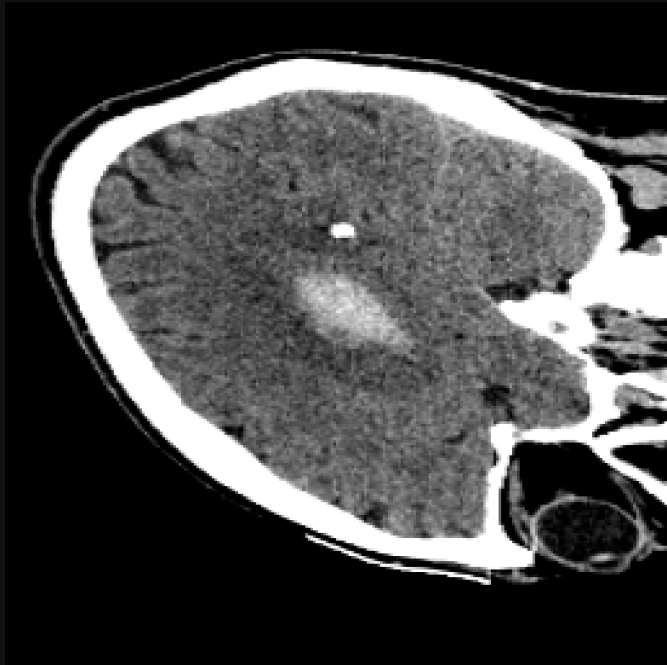

Axial (Center) Ground Truth



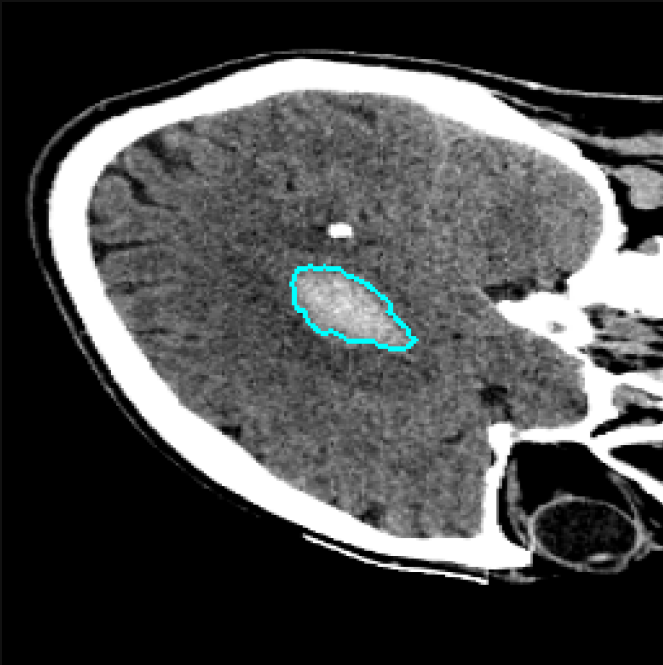

Axial (Center) Eval Composite



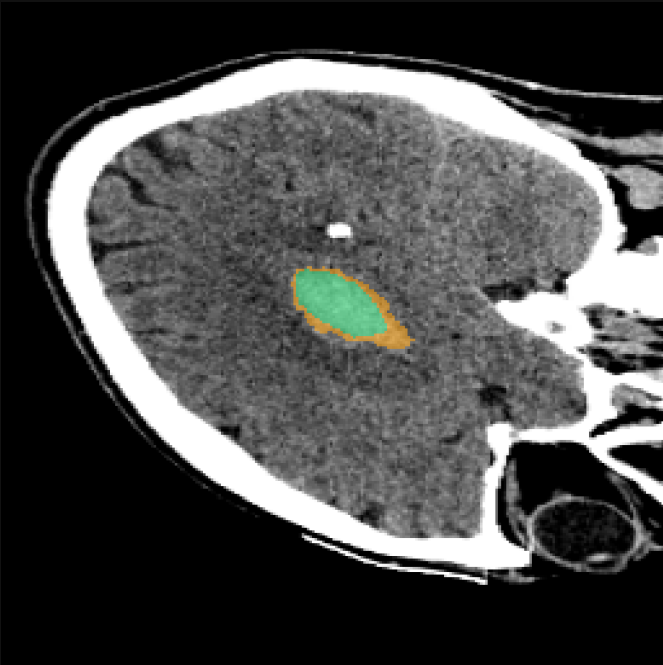

Axial (-3) Image



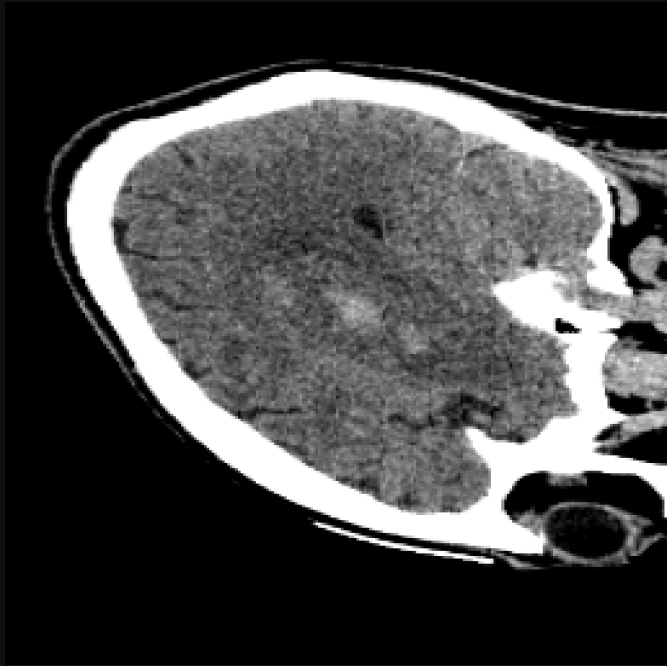

Axial (-3) Ground Truth



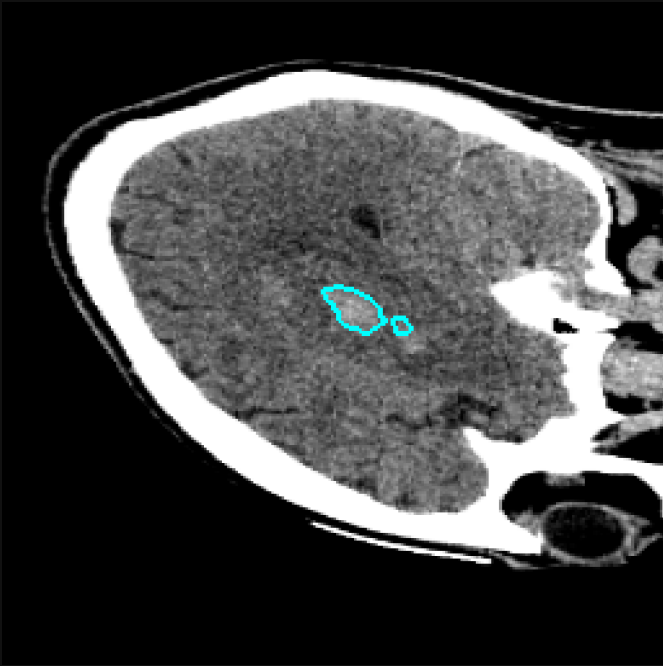

Axial (-3) Eval Composite

