

Axial (+3) Image



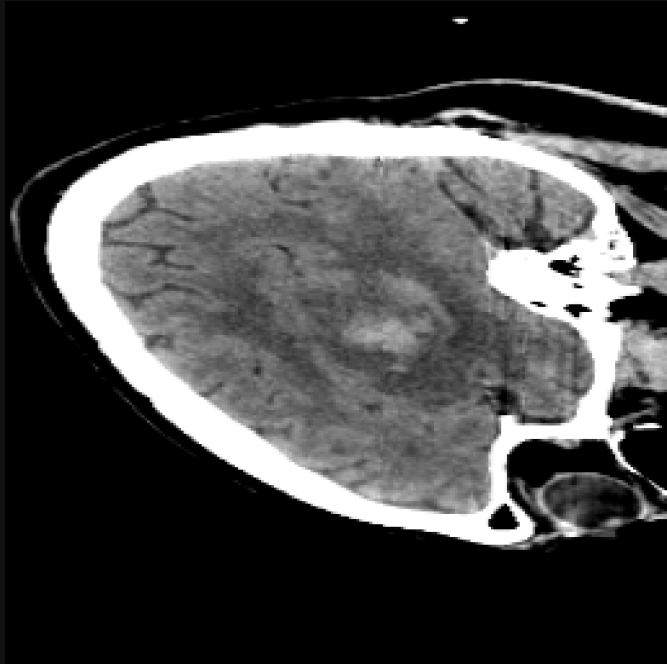

Axial (+3) Ground Truth



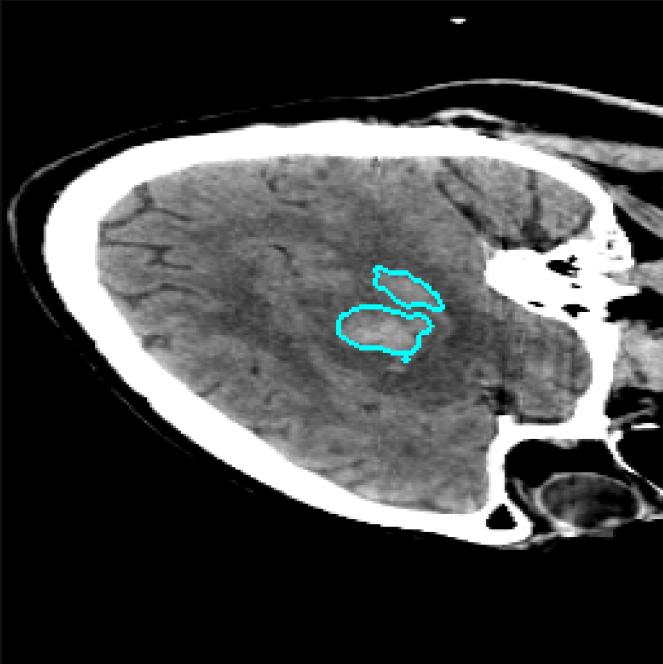

Axial (+3) Eval Composite



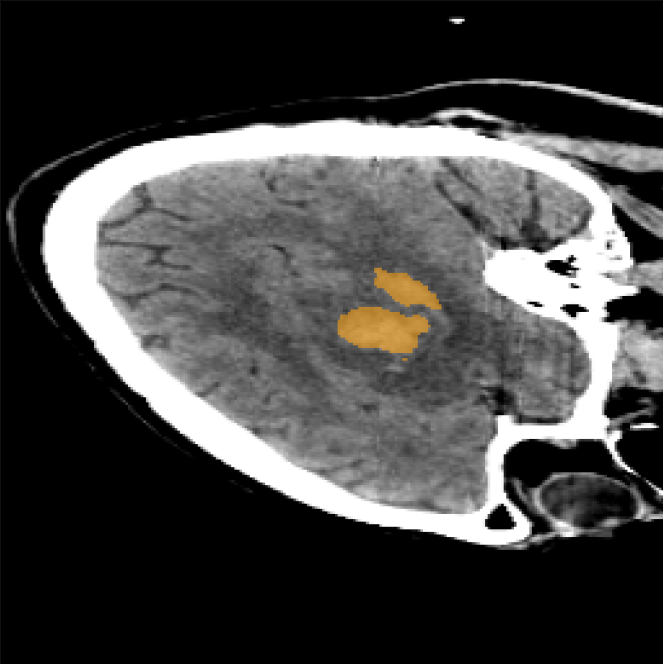

Patient: CQ500_0024
Dice: 0.5099 | IoU: 0.3422
Prec: 0.8940 | Rec: 0.3567 | Spec: 0.9999
TP:3625 FP:430 FN:6538 TN:4183711

GT Vol: 21.23 mL | Pred Vol: 8.47 mL
RVD: -60.1%
HD95: 91.34 mm | ASSD: 13.53 mm

Lesions GT/Pred: 1/4
Lesion Sens/Prec: 1.00/0.25

Optimal Thresh: 0.30 (Dice 0.5337)

Diagnosis:
Severe under-segmentation; missed significant hemorrhage volume.
Boundary distance is large (HD95=91.3mm), indicating localized regions of
substantial under-segment even where bulk overlap looks fine.

True Positive
False Positive
False Negative
Ground Truth

Axial (Center) Image



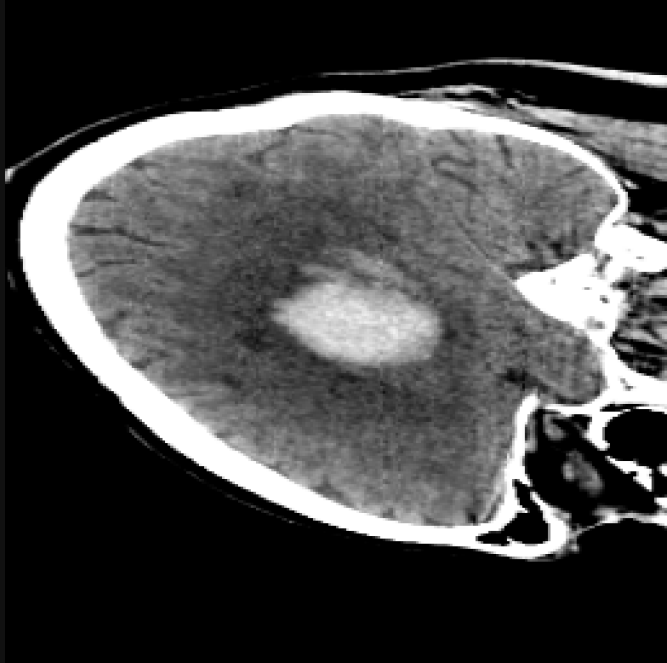

Axial (Center) Ground Truth



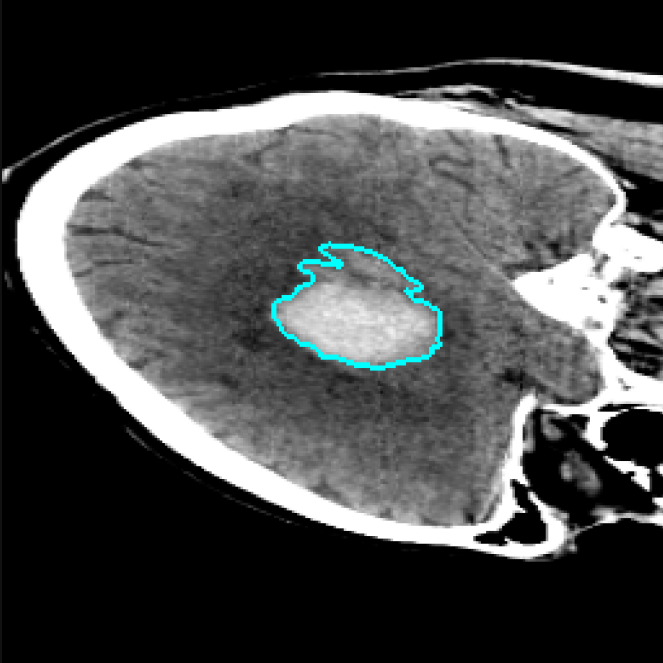

Axial (Center) Eval Composite



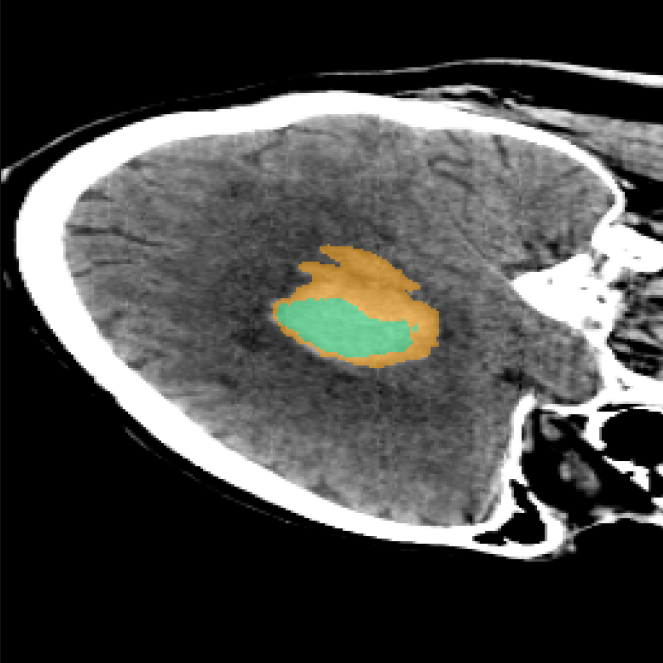

Axial (-3) Image



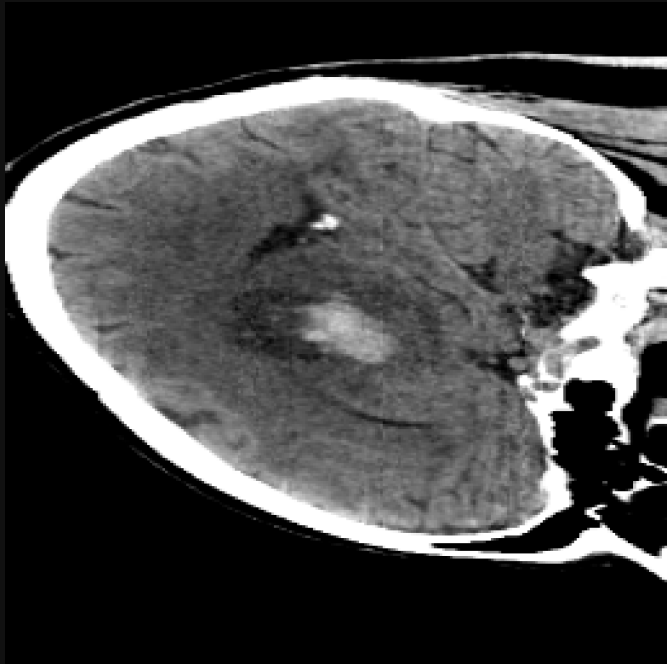

Axial (-3) Ground Truth



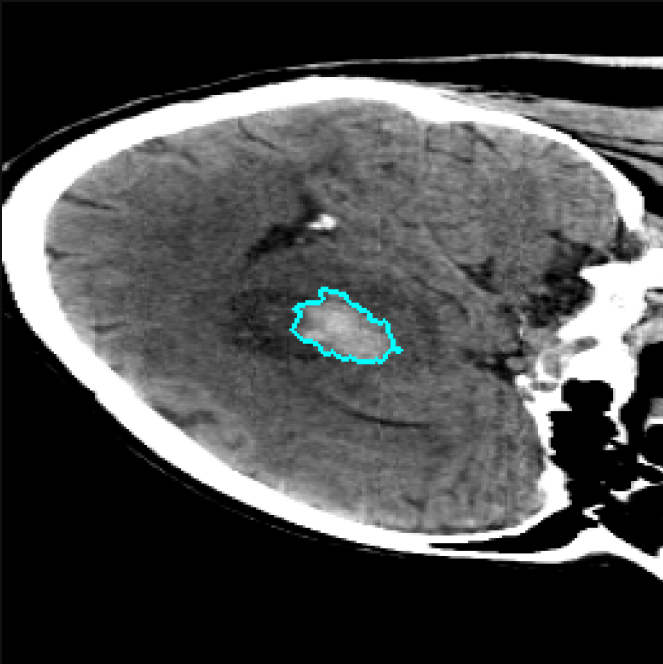

Axial (-3) Eval Composite

