Axial (+3) Image



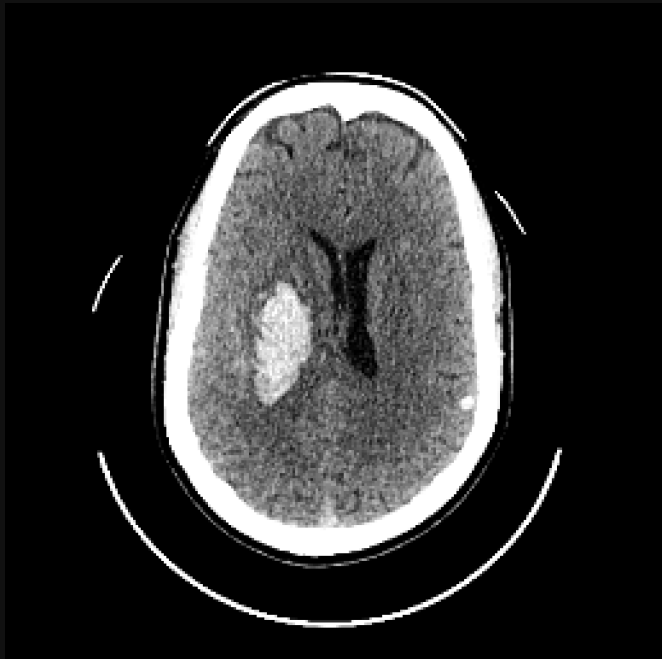

Axial (+3) Ground Truth



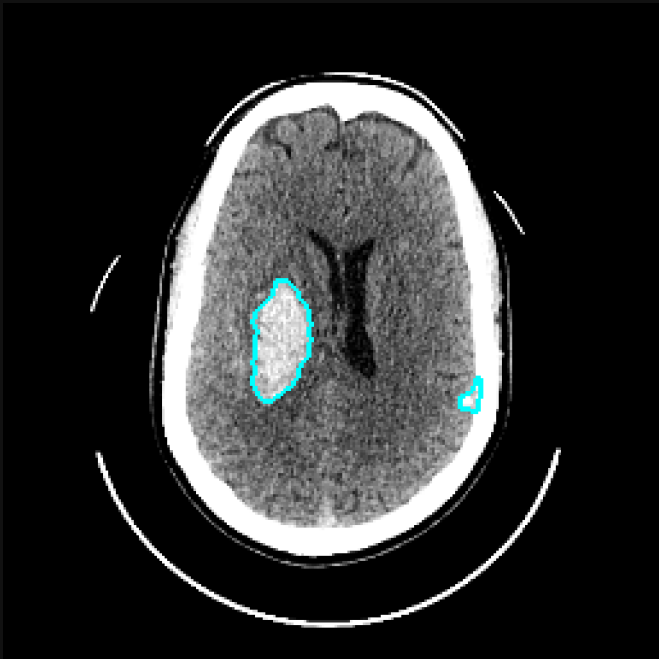

Axial (+3) Eval Composite



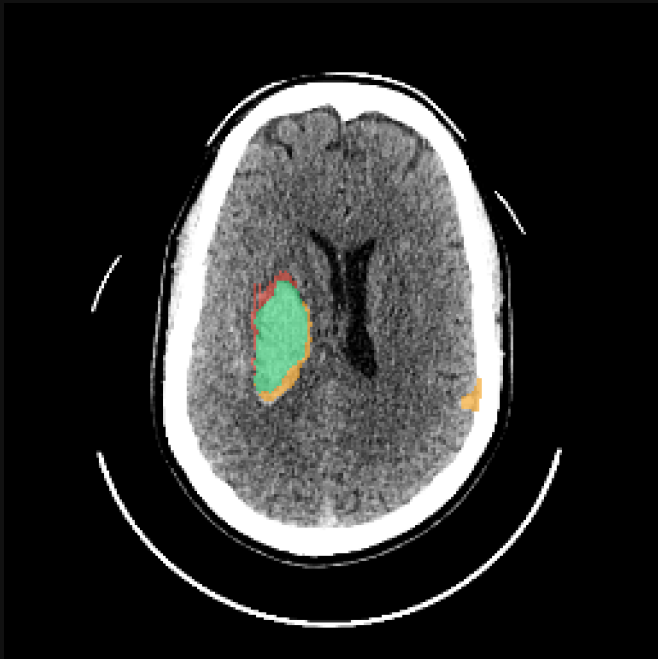

Patient: CQ500_0025
Dice: 0.6637 | IoU: 0.4966
Prec: 0.5984 | Rec: 0.7450 | Spec: 0.9991
TP:5691 FP:3820 FN:1948 TN:4182845

GT Vol: 41.55 mL | Pred Vol: 51.73 mL
RVD: +24.5%
HD95: 91.31 mm | ASSD: 33.39 mm

Lesions GT/Pred: 3/7
Lesion Sens/Prec: 0.33/0.14

Optimal Thresh: 0.70 (Dice 0.6973)

Diagnosis:
Moderate agreement with mixed boundary discrepancies. Multi-focal case:
missed 2 of 3 distinct hemorrhage foci entirely, despite decent voxel-level
overlap for detected ones. Boundary distance is large (HD95=91.3mm),
indicating localized regions of substantial disagreement even where bulk
overlap looks fine.

Legend:
Green: True Positive
Red: False Positive
Orange: False Negative
Red: Ground Truth

Axial (Center) Image



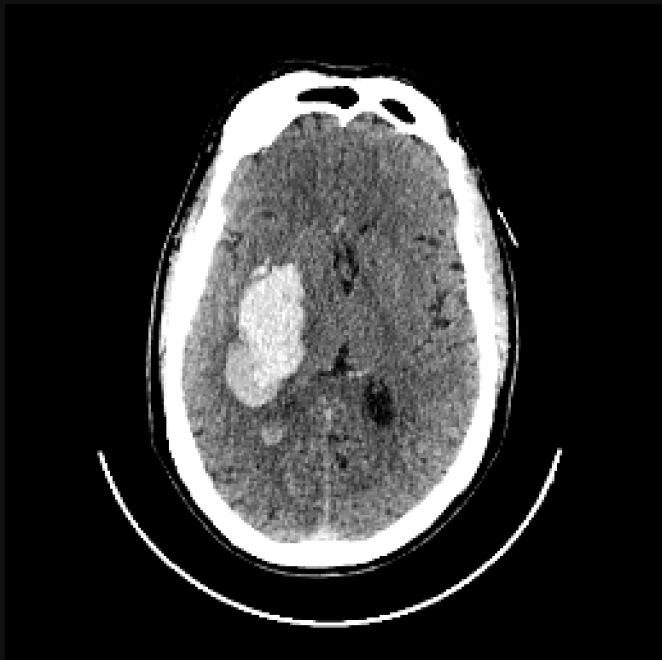

Axial (Center) Ground Truth



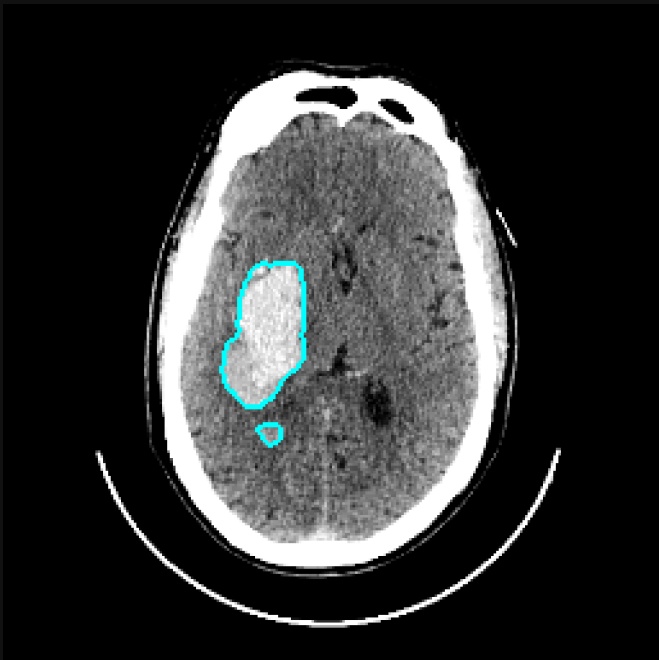

Axial (Center) Eval Composite



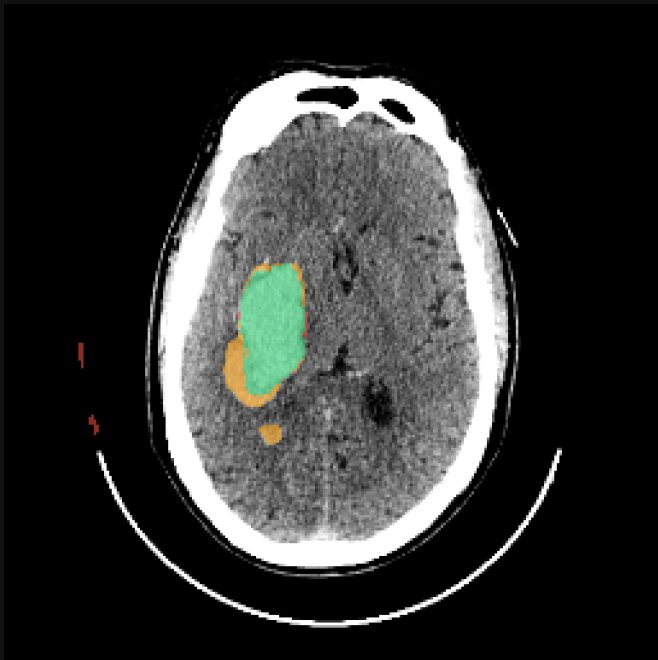

Axial (-3) Image



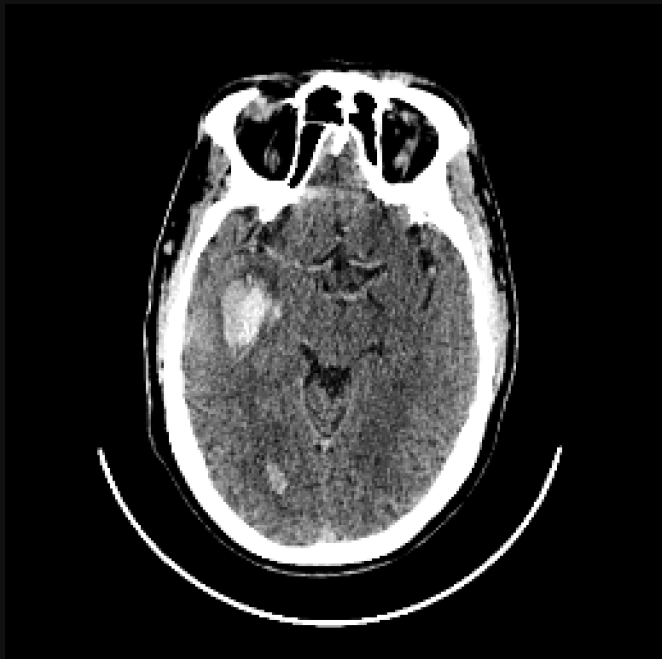

Axial (-3) Ground Truth



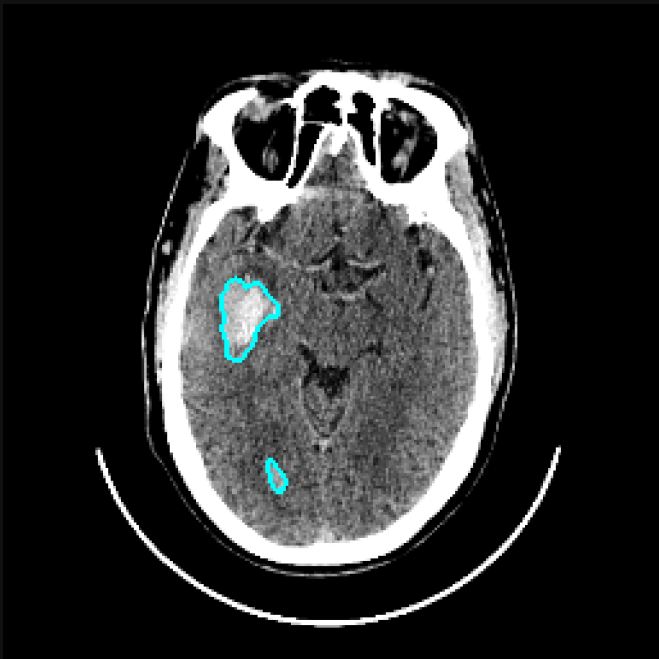

Axial (-3) Eval Composite

