Axial (+3) Image



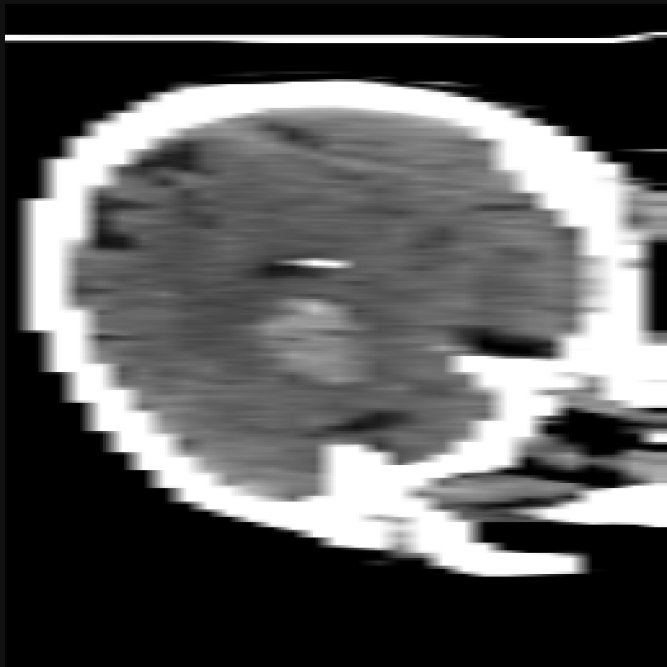

Axial (+3) Ground Truth



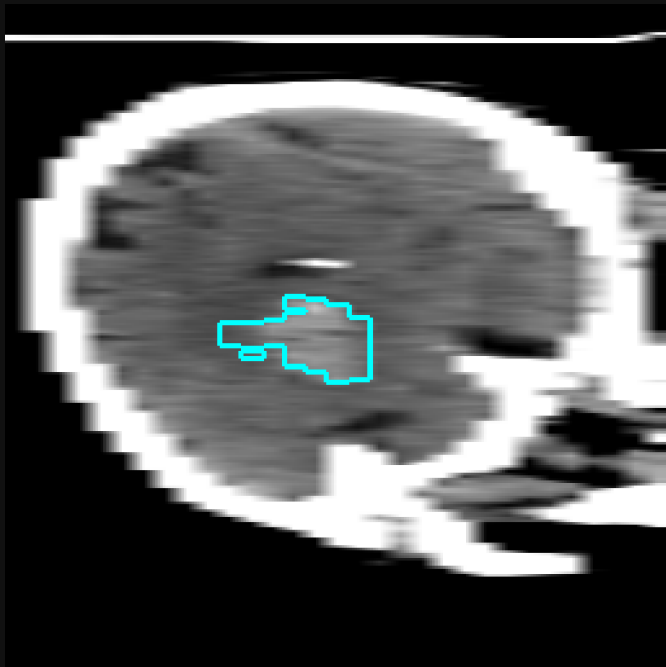

Axial (+3) Eval Composite



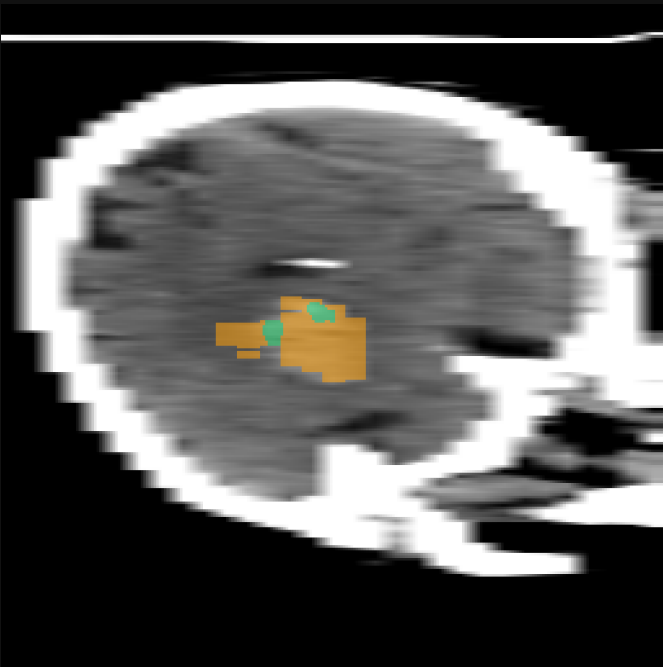

Patient: CQ500_0026
Dice: 0.1541 | IoU: 0.0835
Prec: 0.8559 | Rec: 0.0847 | Spec: 0.9999
TP:2697 FP:454 FN:29160 TN:4161993

GT Vol: 9.42 mL | Pred Vol: 0.93 mL
RVD: -90.1%
HD95: 63.72 mm | ASSD: 10.31 mm

Lesions GT/Pred: 1/7
Lesion Sens/Prec: 0.00/0.00

Optimal Thresh: 0.30 (Dice 0.1921)

Diagnosis:
Severe under-segmentation; missed significant hemorrhage volume.
Boundary distance is large (HD95=63.7mm), indicating localized regions of
substantial under-segment even where bulk overlap looks fine.

- True Positive
- False Positive
- False Negative
- Ground Truth

Axial (Center) Image



Axial (Center) Ground Truth



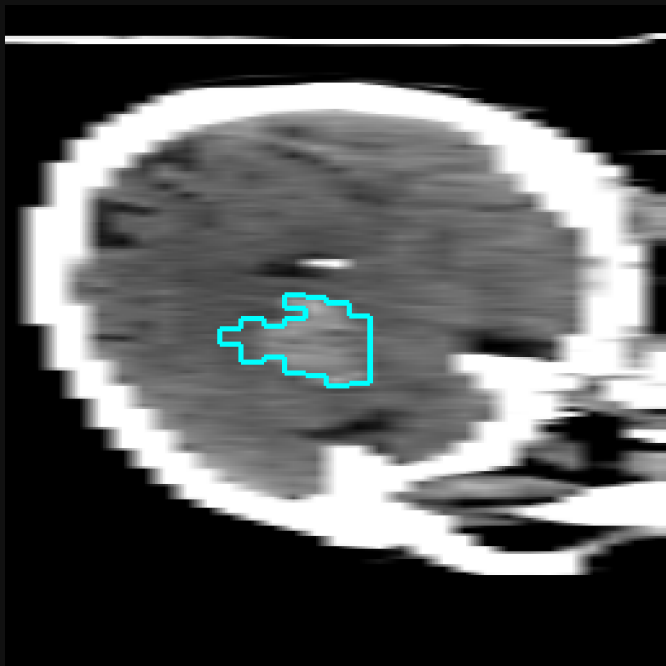

Axial (Center) Eval Composite



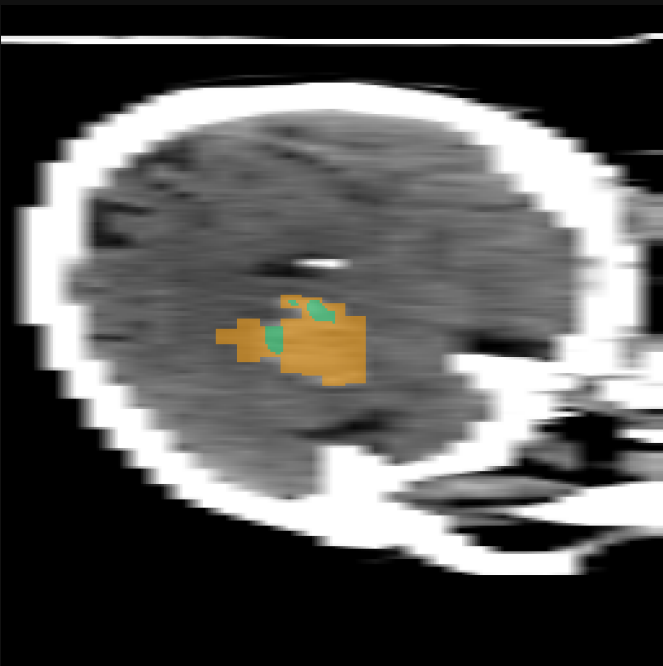

Axial (-3) Image



Axial (-3) Ground Truth



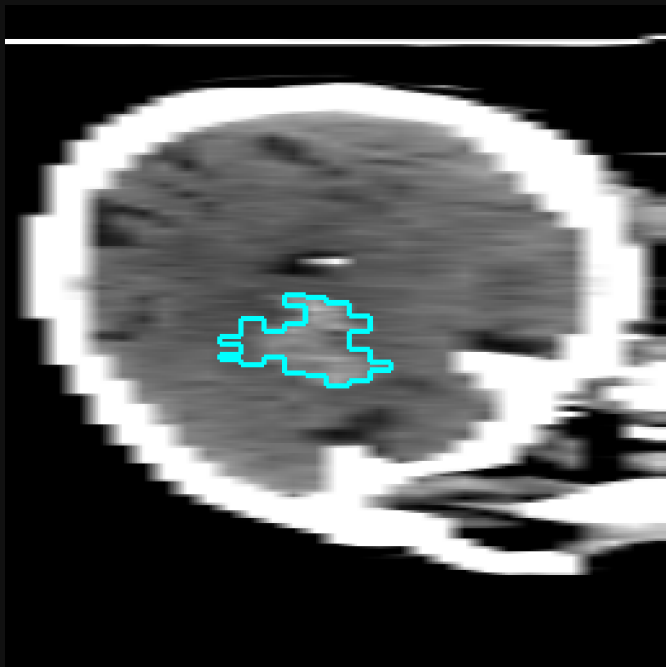

Axial (-3) Eval Composite

