Axial (+3) Image



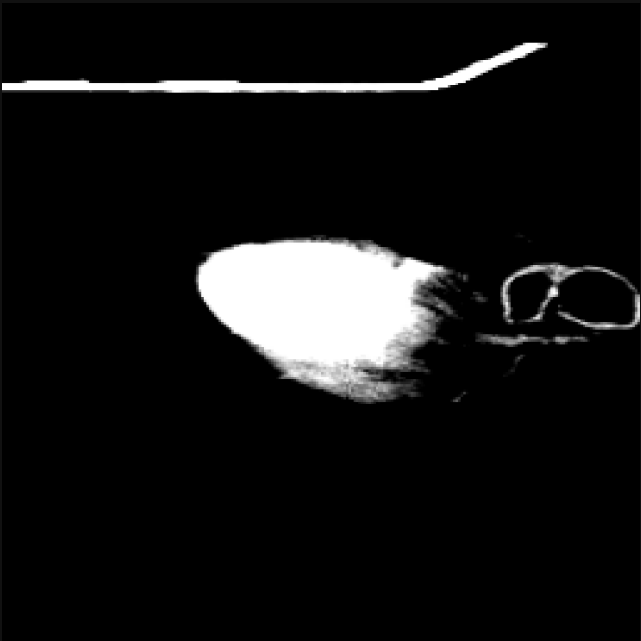

Axial (+3) Ground Truth



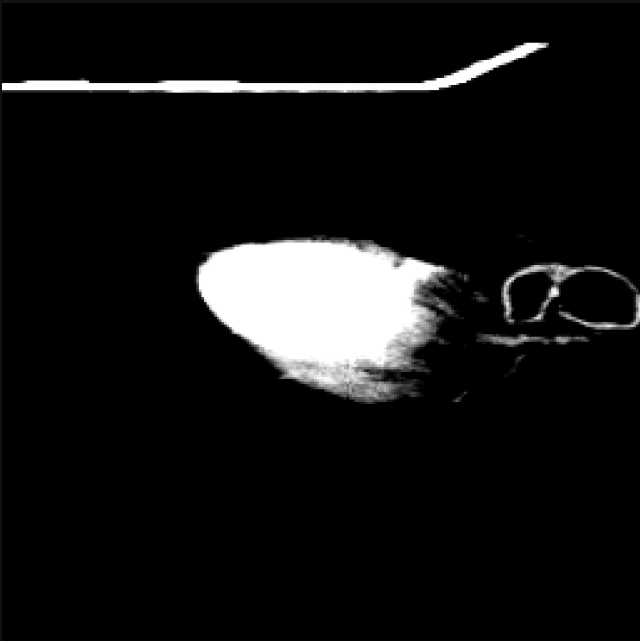

Axial (+3) Eval Composite



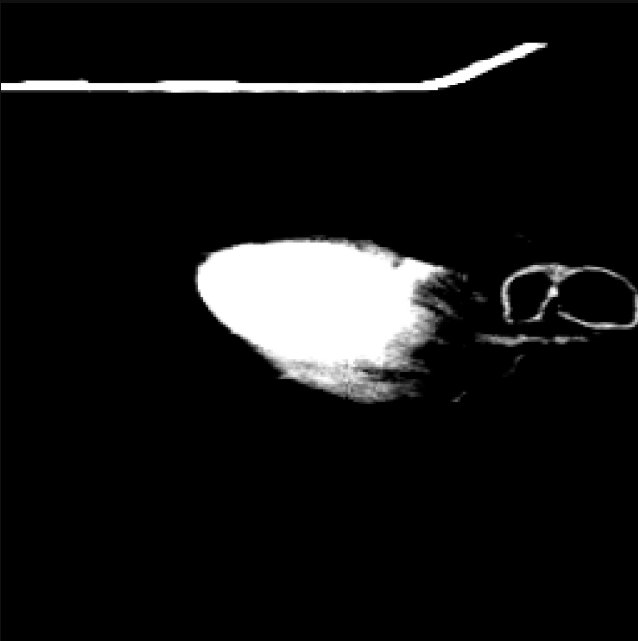

Patient: CQ500_0031
Dice: 0.0000 | IoU: 0.0000
Prec: 0.0000 | Rec: 0.0000 | Spec: 1.0000
TP:0 FP:4 FN:306 TN:4193994

GT Vol: 0.68 mL | Pred Vol: 0.01 mL
RVD: -98.7%
HD95: 124.49 mm | ASSD: 116.91 mm

Lesions GT/Pred: 2/1
Lesion Sens/Prec: 0.00/0.00

Optimal Thresh: 0.30 (Dice 0.0000)

Diagnosis:
No true lesion, a small lesion (GT volume 0.68 mL) — low Dice here is partly a size-effect artifact, not purely a model failure. Multi-focal case: missed 2 of 2 distinct hemorrhage foci entirely, despite decent voxel-level overlap on the detected ones. Boundary distance is large (HD95=124.49mm) indicating localized regions of substantial disagreement even where bulk overlap looks fine.

Axial (Center) Image



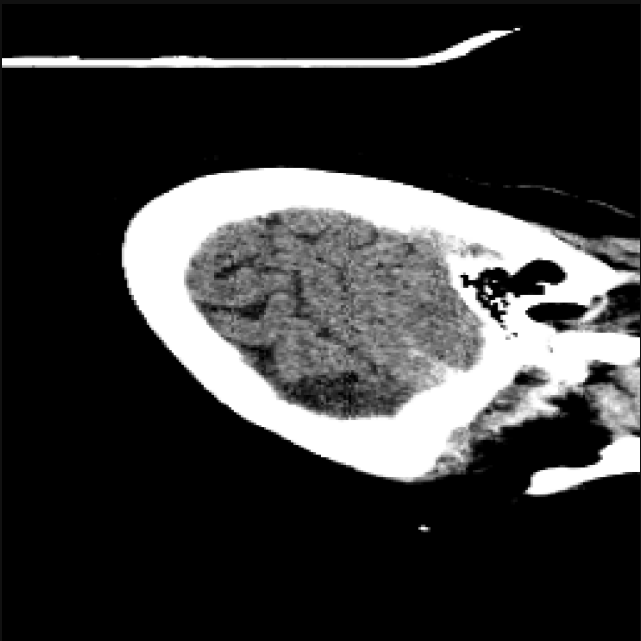

Axial (Center) Ground Truth



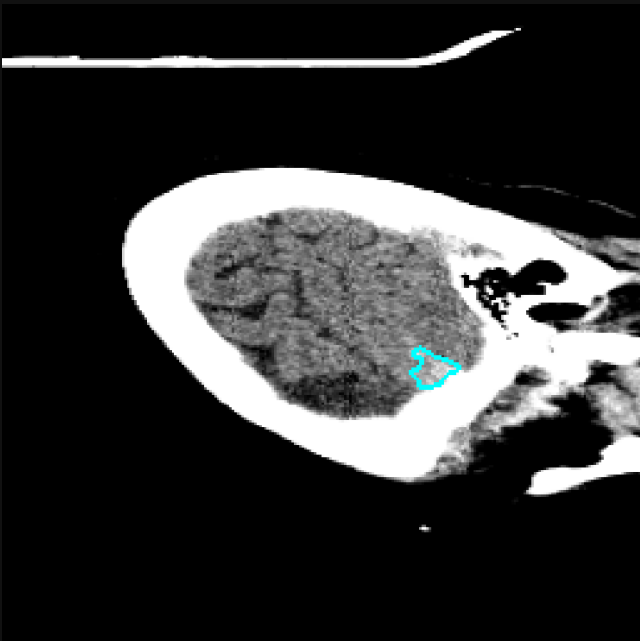

Axial (Center) Eval Composite



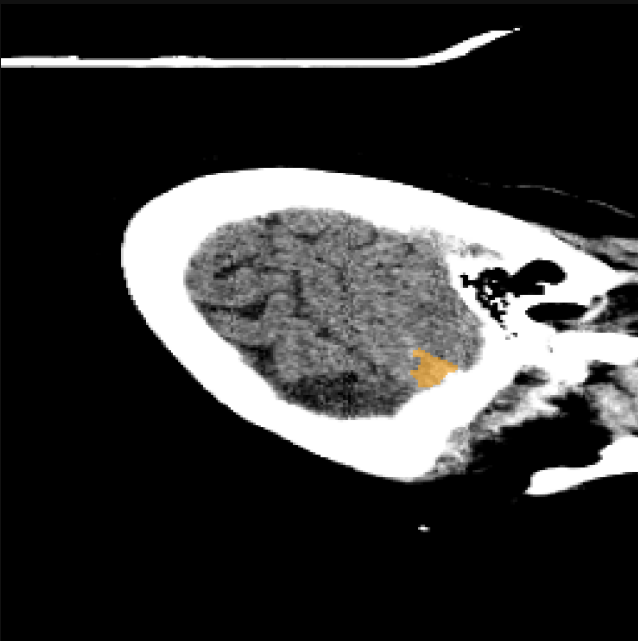

Axial (-3) Image



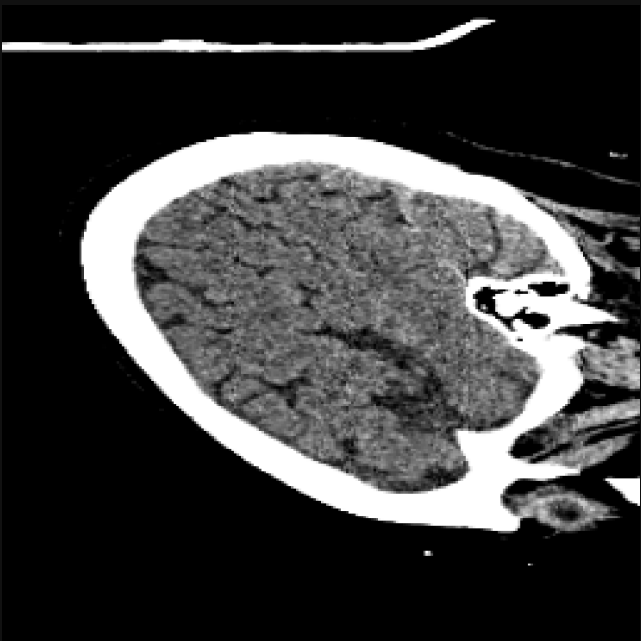

Axial (-3) Ground Truth



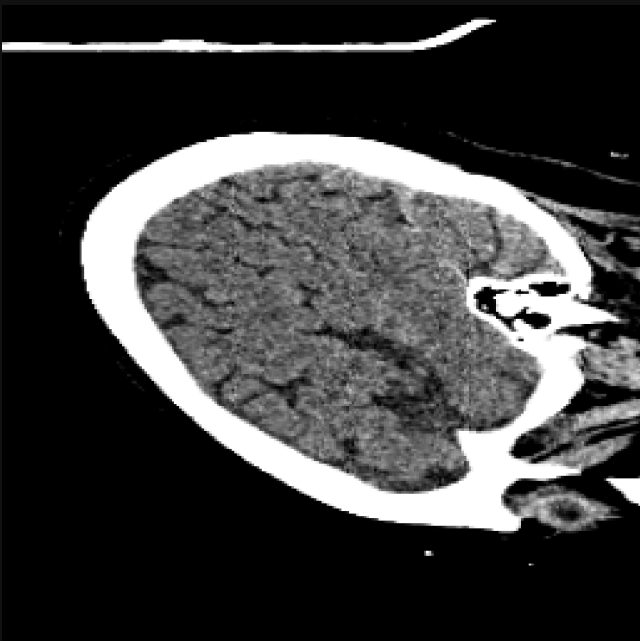

Axial (-3) Eval Composite

