

Axial (+3) Image



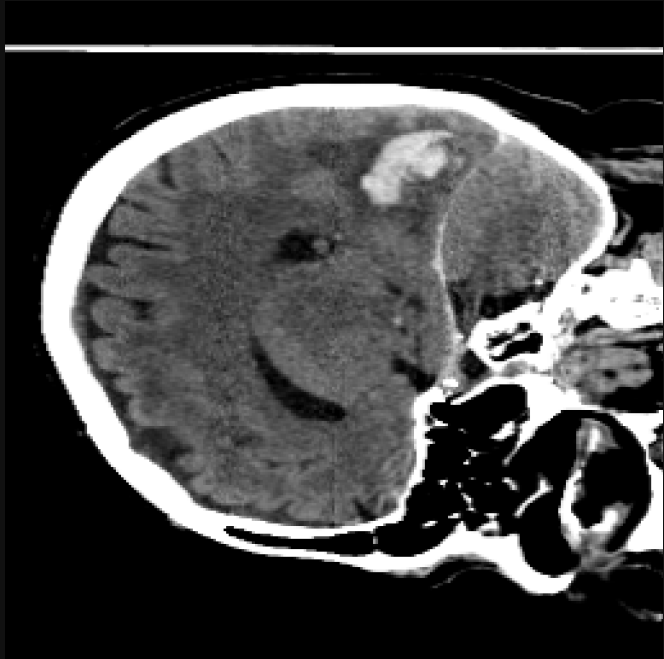

Axial (+3) Ground Truth



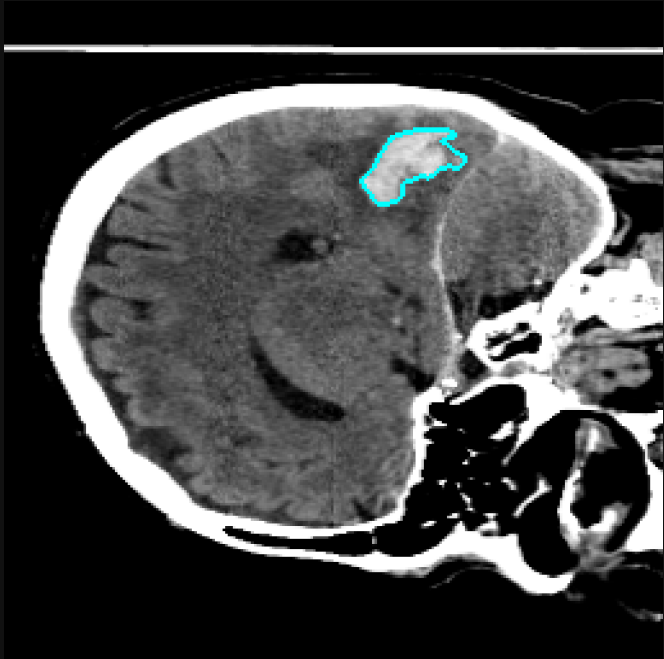

Axial (+3) Eval Composite



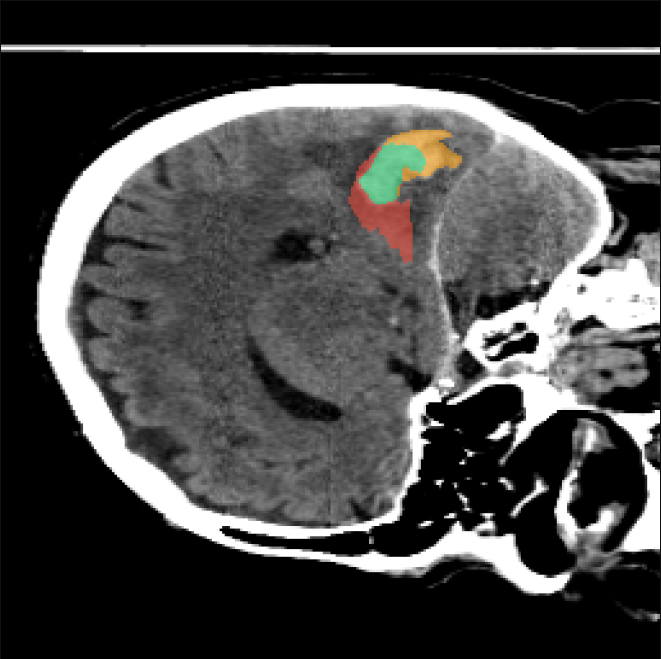

Patient: CQ500_0032
Dice: 0.5264 | IoU: 0.3572
Prec: 0.5292 | Rec: 0.5236 | Spec: 0.9986
TP:6652 FP:5918 FN:6053 TN:4175681

GT Vol: 30.29 mL | Pred Vol: 29.97 mL
RVD: -1.1%
HD95: 37.17 mm | ASSD: 11.72 mm

Lesions GT/Pred: 1/4
Lesion Sens/Prec: 1.00/0.25

Optimal Thresh: 0.70 (Dice 0.5342)

Diagnosis:
Moderate agreement with mixed boundary discrepancies. Boundary distance is large (HD95=37.2mm), indicating localized regions of substantial disagreement even where bulk overlap looks fine.

True Positive

False Positive

False Negative

Ground Truth

Axial (Center) Image



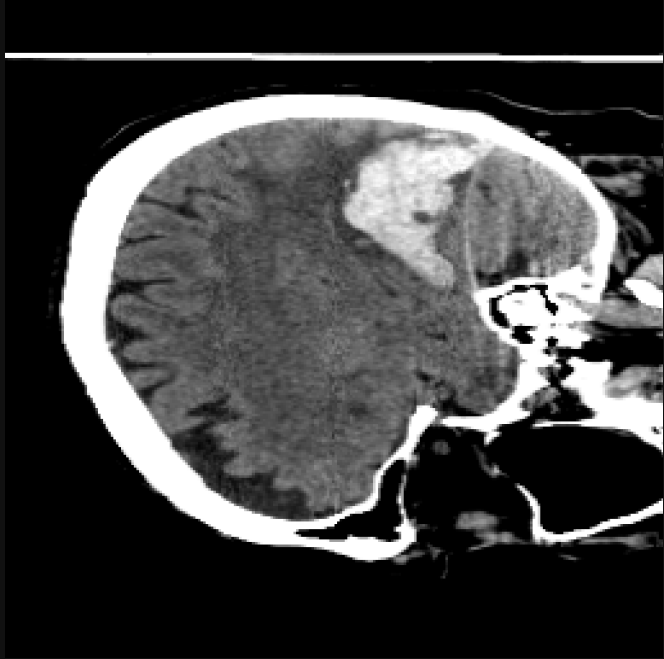

Axial (Center) Ground Truth



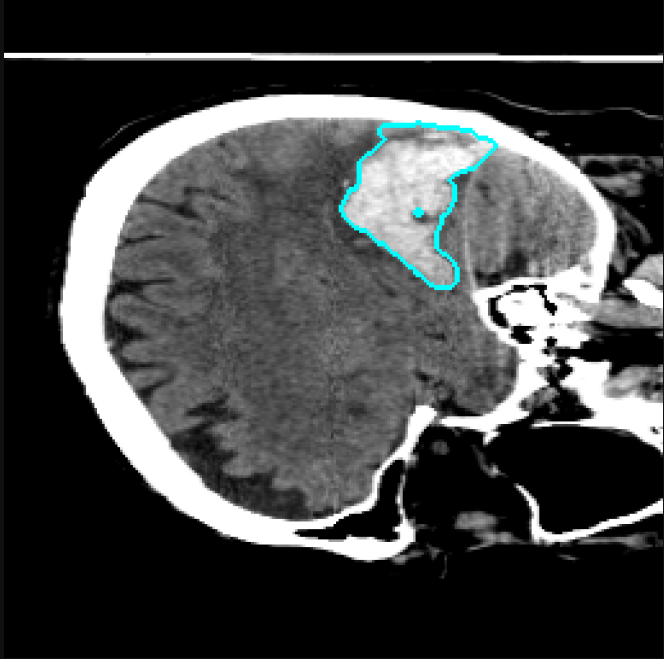

Axial (Center) Eval Composite



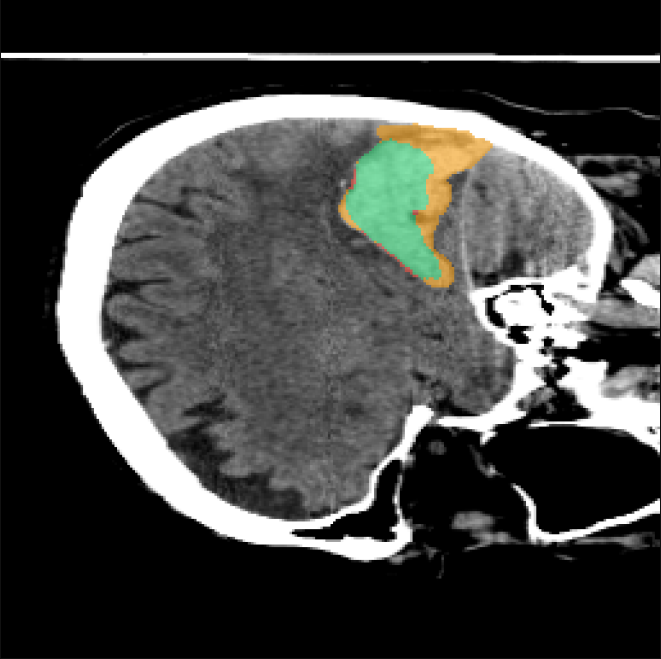

Axial (-3) Image



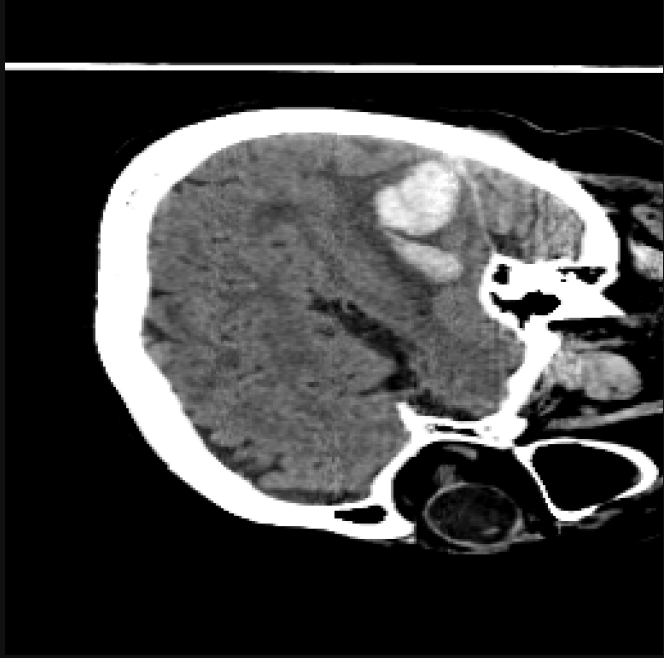

Axial (-3) Ground Truth



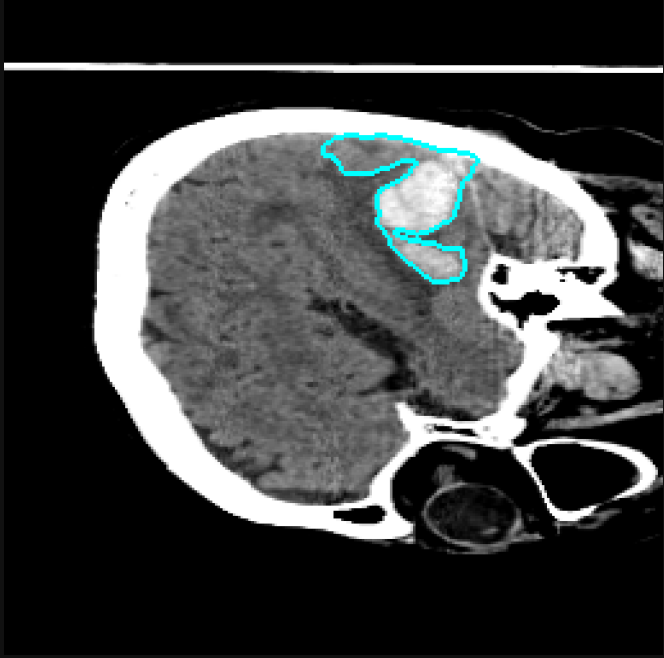

Axial (-3) Eval Composite

