Axial (+3) Image



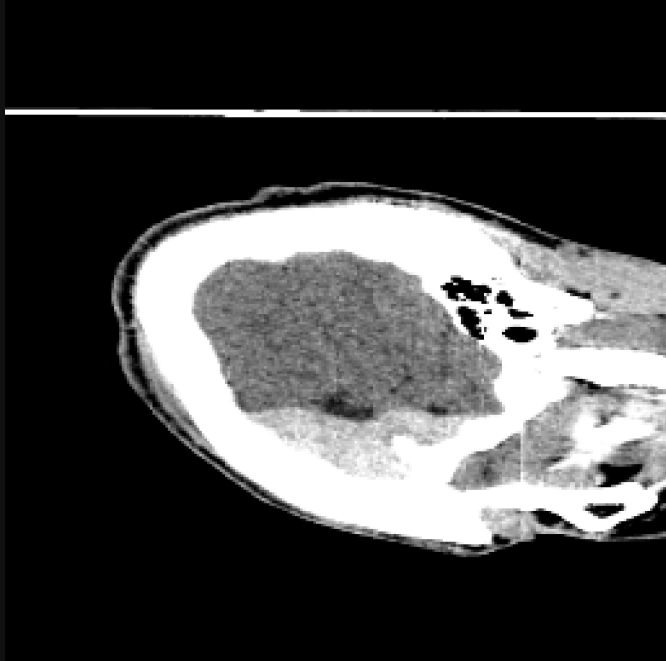

Axial (+3) Ground Truth



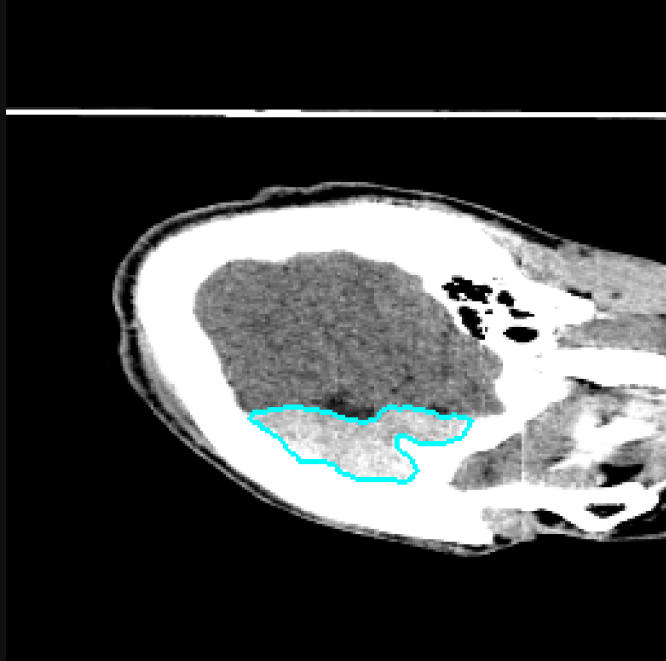

Axial (+3) Eval Composite



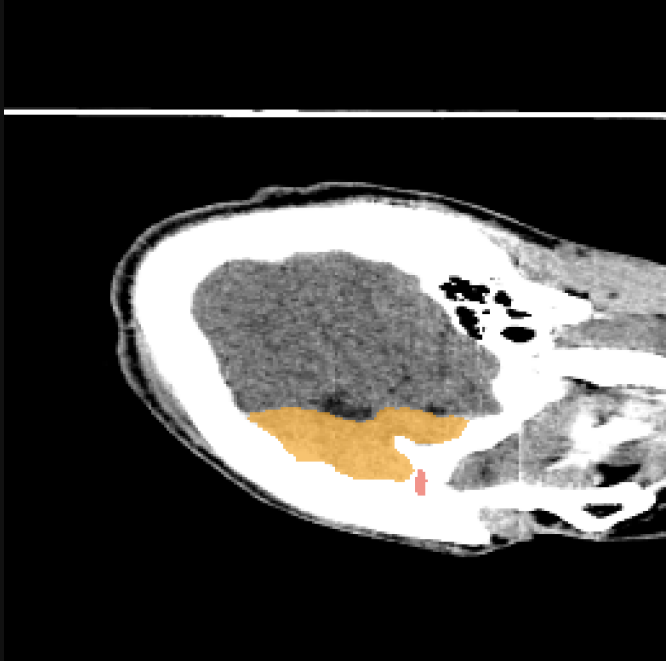

Patient: CQ500_0034
Dice: 0.1276 | IoU: 0.0681
Prec: 0.2732 | Rec: 0.0832 | Spec: 0.9991
TP:1482 FP:3942 FN:16330 TN:4172550

GT Vol: 63.40 mL | Pred Vol: 19.31 mL
RVD: -69.5%
HD95: 130.15 mm | ASSD: 74.51 mm

Lesions GT/Pred: 1/6
Lesion Sens/Prec: 0.00/0.00

Optimal Thresh: 0.30 (Dice 0.1674)

Diagnosis:
Severe under-segmentation; missed significant hemorrhage volume.
Boundary distance is large (HD95=130.1mm), indicating localized regions of poor boundary agreement even where bulk overlap looks fine.

False Positive
False Negative
Ground Truth

Axial (Center) Image



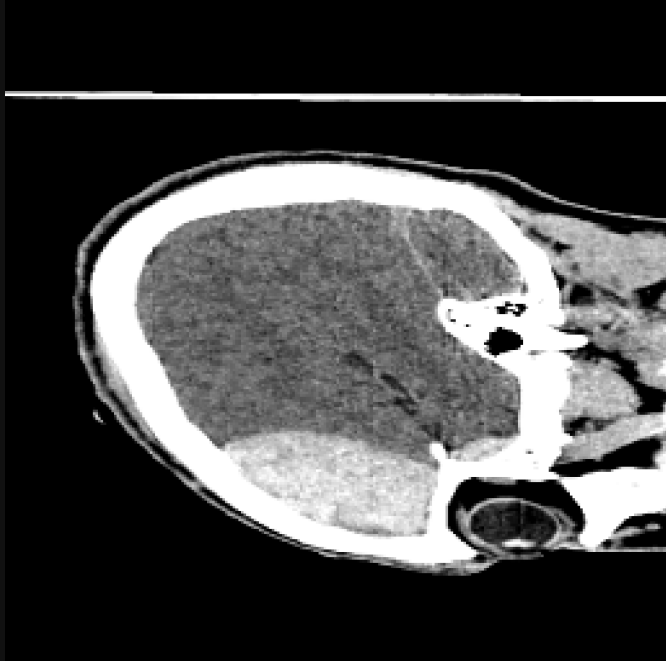

Axial (Center) Ground Truth



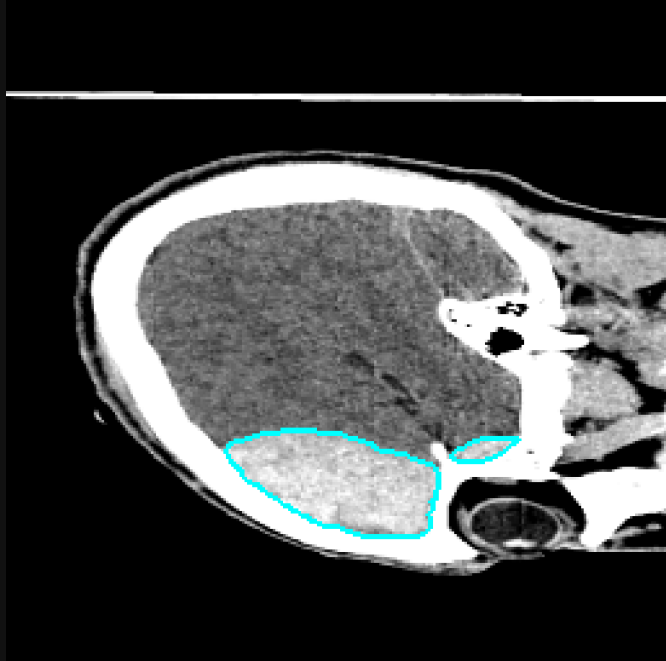

Axial (Center) Eval Composite



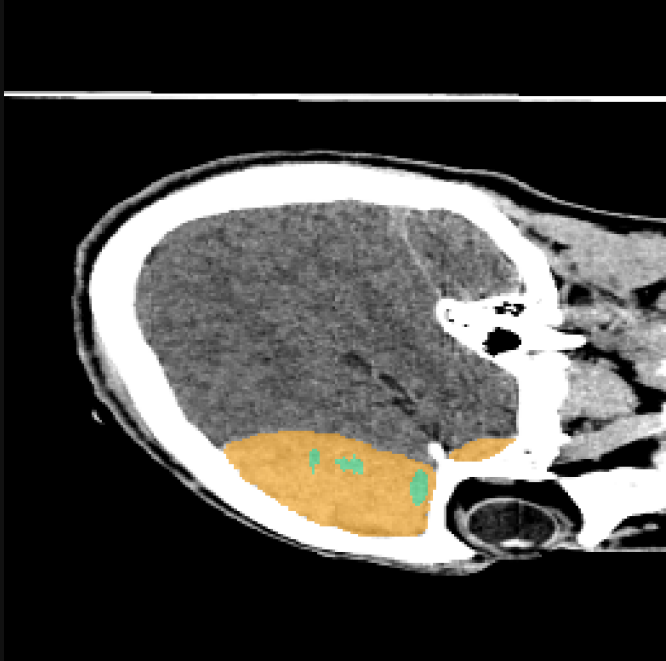

Axial (-3) Image



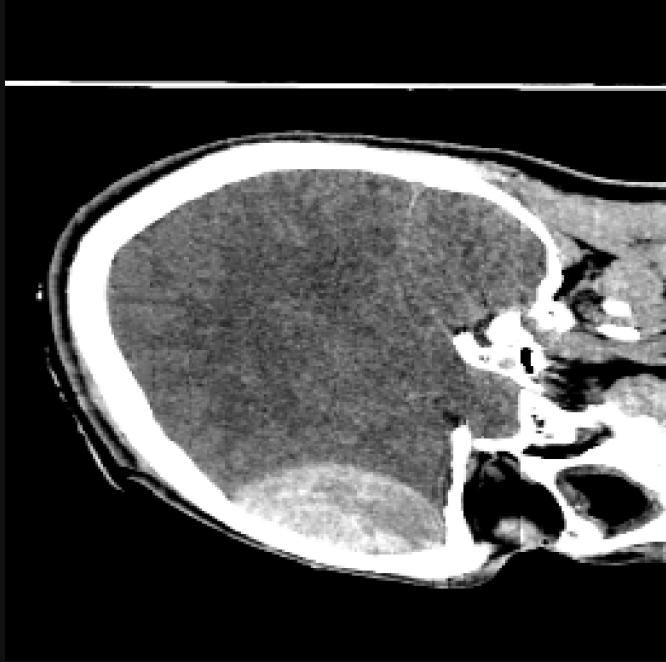

Axial (-3) Ground Truth



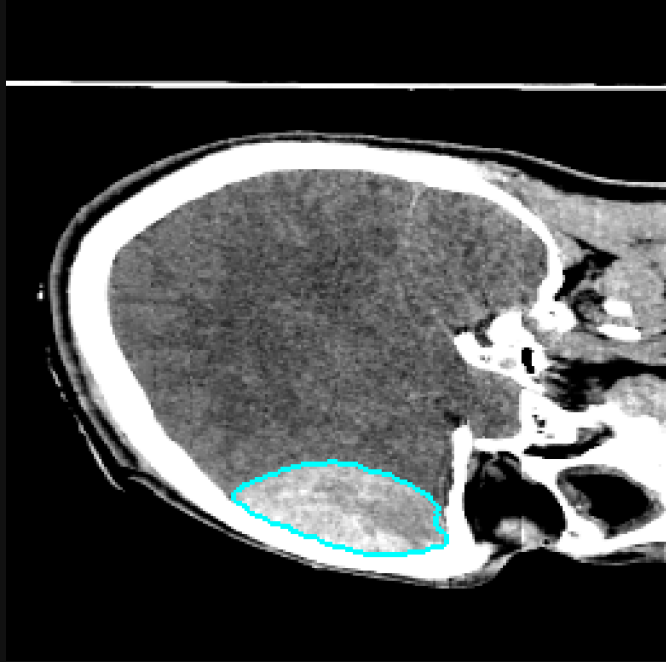

Axial (-3) Eval Composite

