

Axial (+3) Image



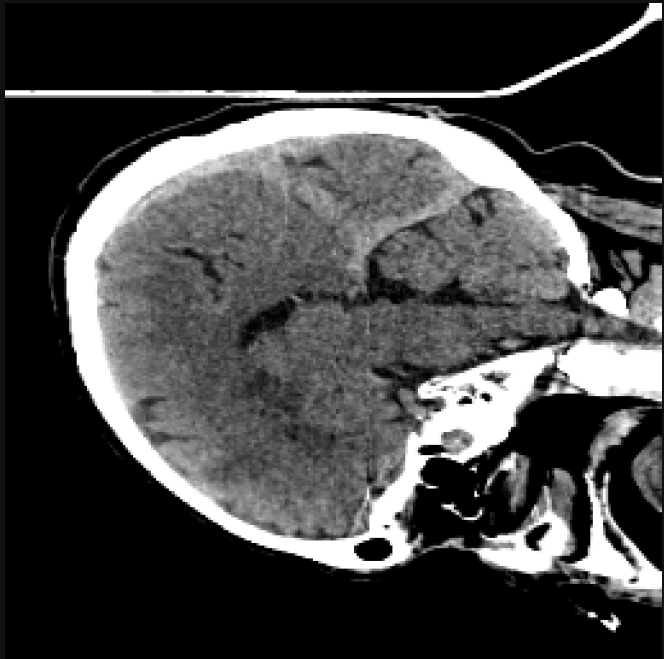

Axial (+3) Ground Truth



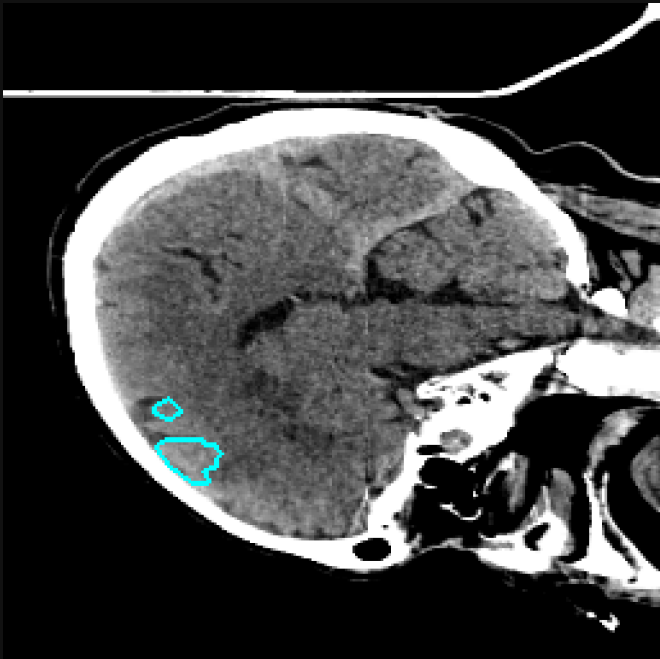

Axial (+3) Eval Composite



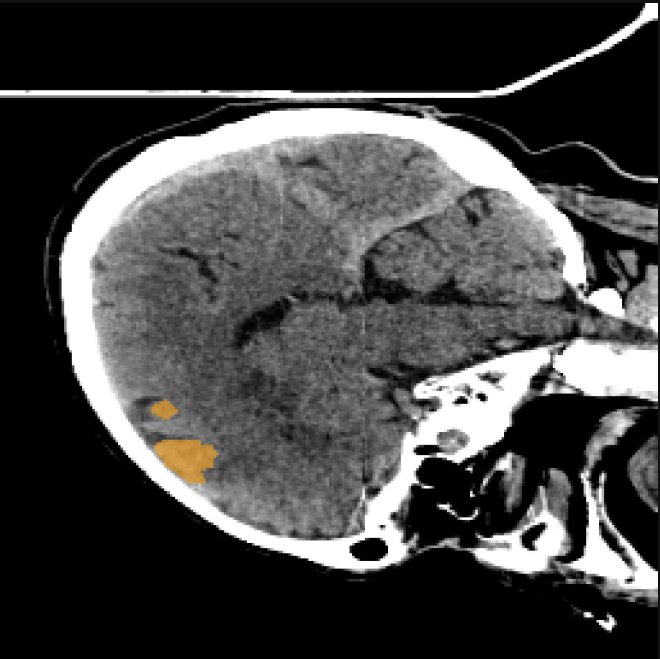

Patient: CQ500_0035
Dice: 0.2146 | IoU: 0.1202
Prec: 0.3030 | Rec: 0.1661 | Spec: 0.9995
TP:934 FP:2149 FN:4688 TN:4186533

GT Vol: 18.53 mL | Pred Vol: 10.16 mL
RVD: -45.2%
HD95: 42.11 mm | ASSD: 19.98 mm

Lesions GT/Pred: 3/5
Lesion Sens/Prec: 0.33/0.25

Optimal Thresh: 0.30 (Dice 0.2182)

Diagnosis:
Severe under-segmentation; missed significant hemorrhage volume.
Multi-focal case: missed 2 of 3 distinct hemorrhage foci entirely, despite
distant pixel-level overlap on the detected ones. Boundary distance is
large (HD95=42.1mm), indicating localized regions of substantial
disagreement even where bulk overlap looks fine.

Legend:
True Positive
False Positive
False Negative
Ground Truth

Axial (Center) Image



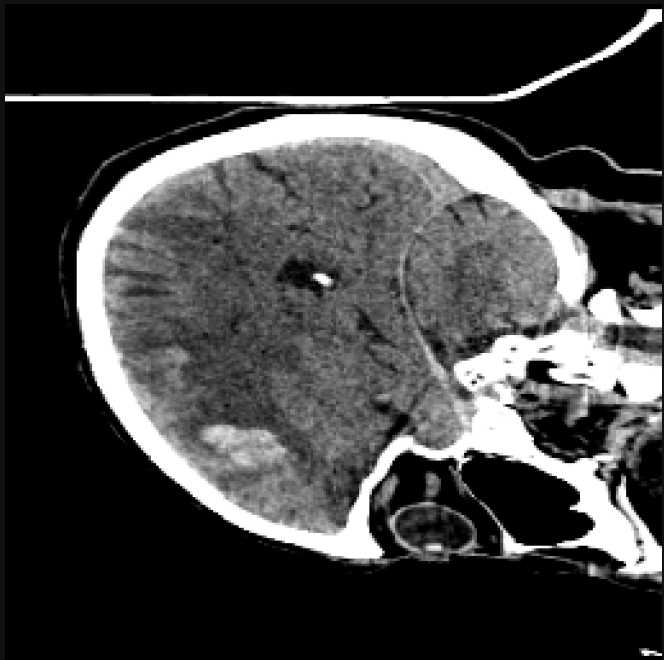

Axial (Center) Ground Truth



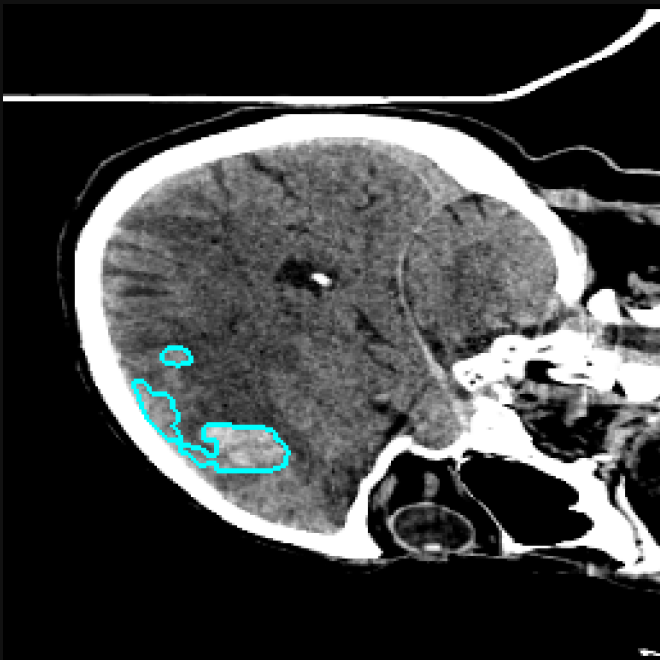

Axial (Center) Eval Composite



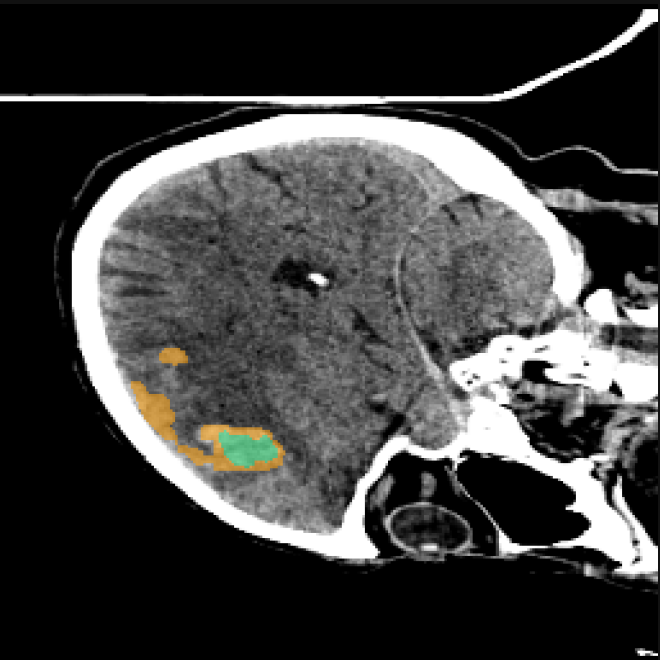

Axial (-3) Image



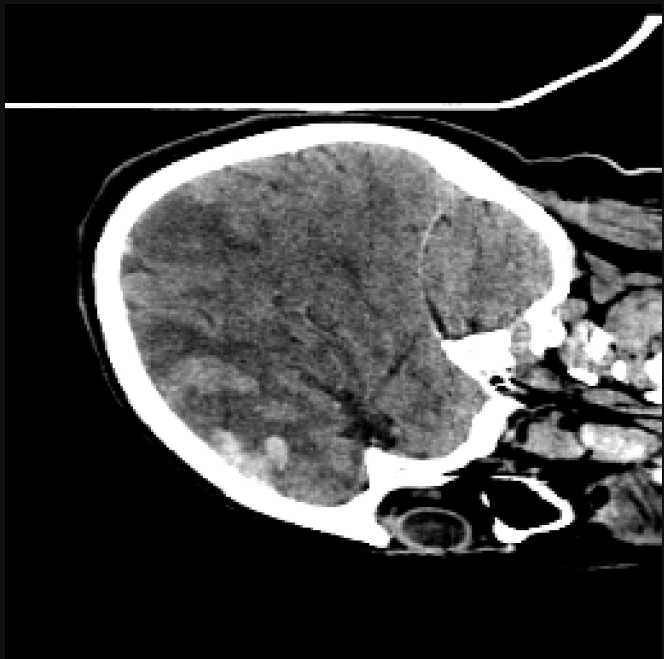

Axial (-3) Ground Truth



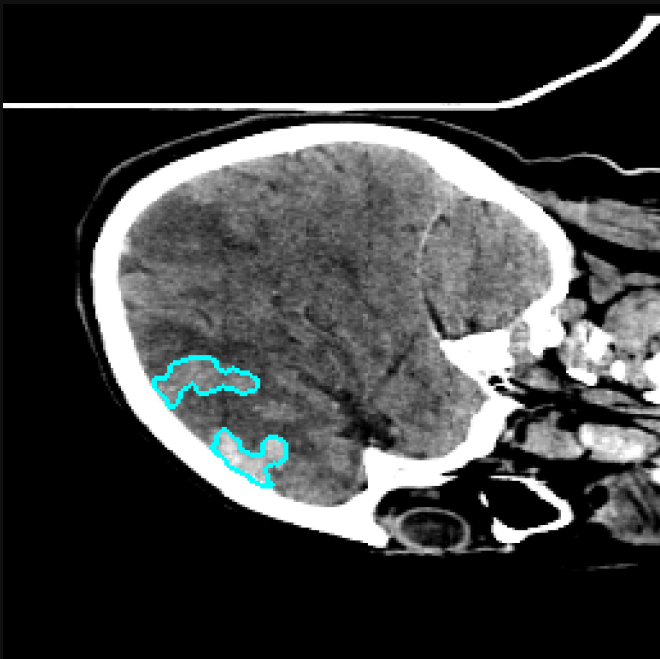

Axial (-3) Eval Composite

