Axial (+3) Image



Axial (+3) Ground Truth



Axial (+3) Eval Composite



Patient: CQ500_0040
Dice: 0.0000 | IoU: 0.0000
Prec: 0.0000 | Rec: 0.0000 | Spec: 0.9994
TP:0 FP:2502 FN:66 TN:4191736

GT Vol: 0.18 mL | Pred Vol: 6.70 mL
RVD: +3690.9%
HD95: 195.56 mm | ASSD: 176.80 mm

Lesions GT/Pred: 1/4
Lesion Sens/Prec: 0.00/0.00

Optimal Thresh: 0.30 (Dice 0.0000)

Diagnosis:
Model struggled on a small lesion (GT volume 0.18 mL) — low Dice here is partly a size-effect artifact, not purely a model failure. Boundary distance is large (HD95=195.6mm), indicating localized regions of substantial disagreement even where bulk overlap looks fine.

- True Positive
- False Positive
- False Negative
- Ground Truth

Axial (Center) Image



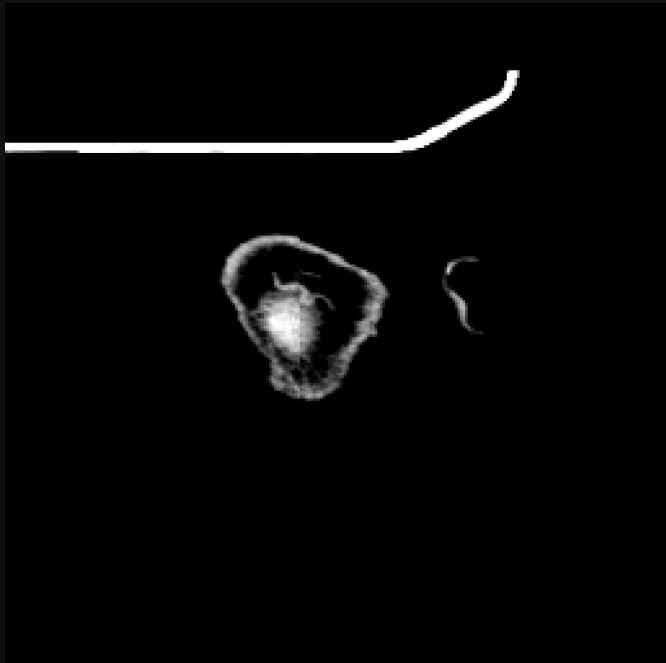

Axial (Center) Ground Truth



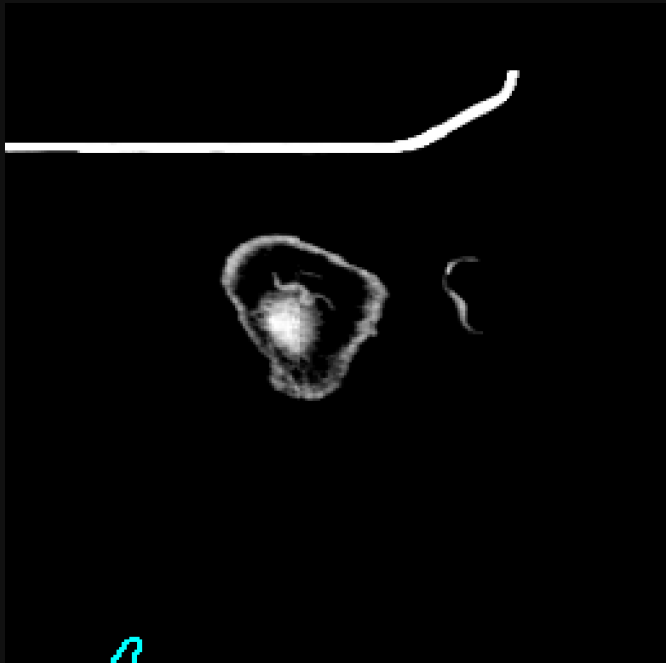

Axial (Center) Eval Composite



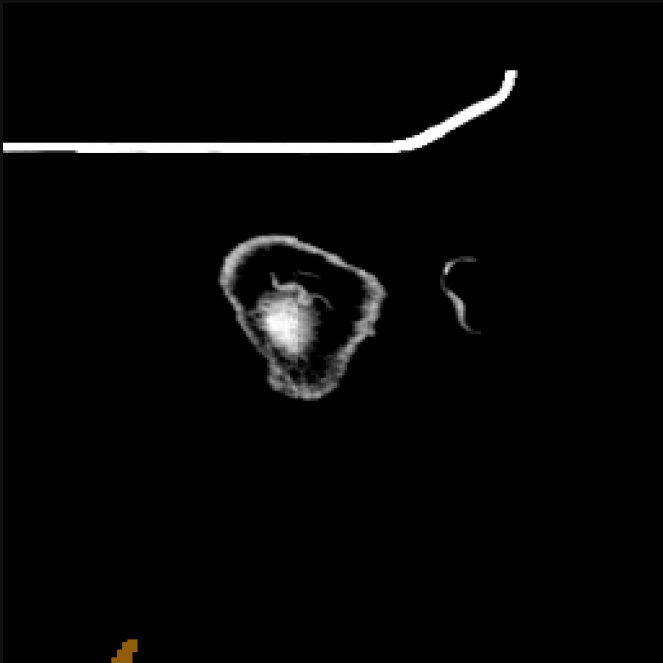

Axial (-3) Image



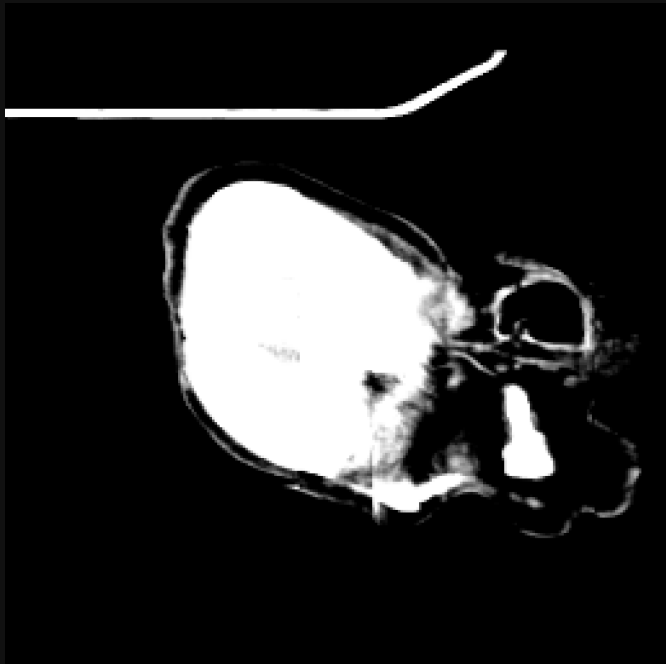

Axial (-3) Ground Truth



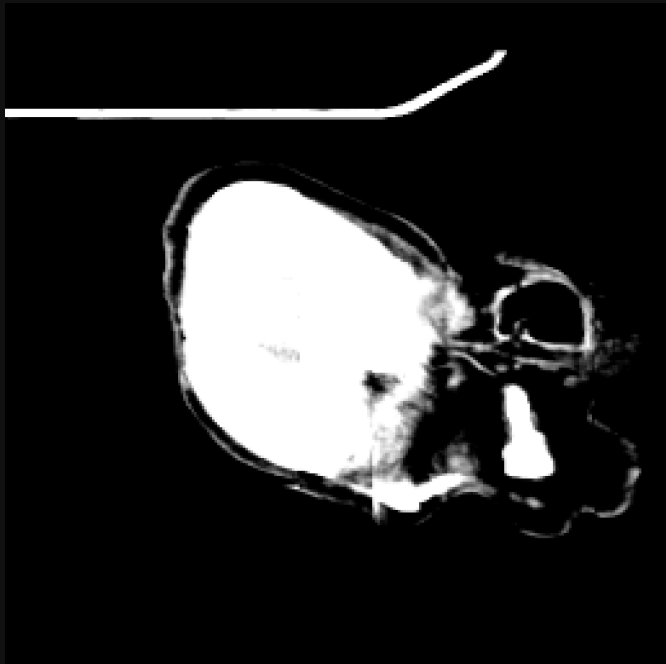

Axial (-3) Eval Composite

