Axial (+3) Image



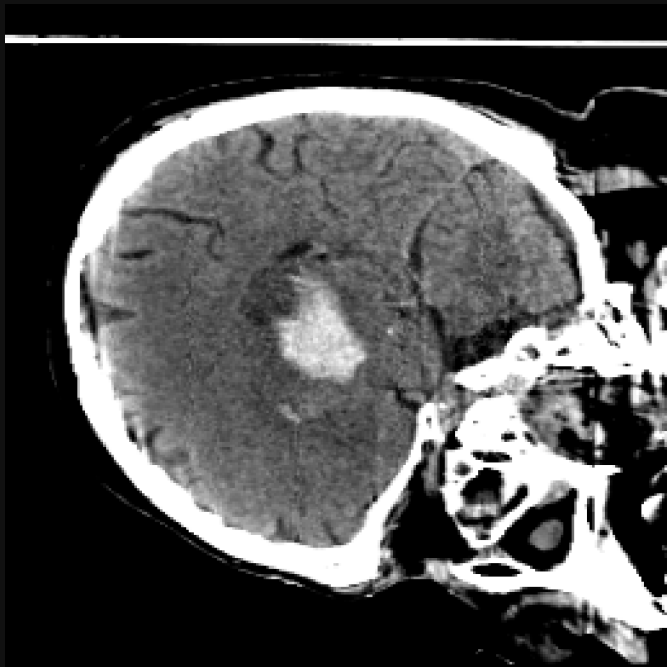

Axial (+3) Ground Truth



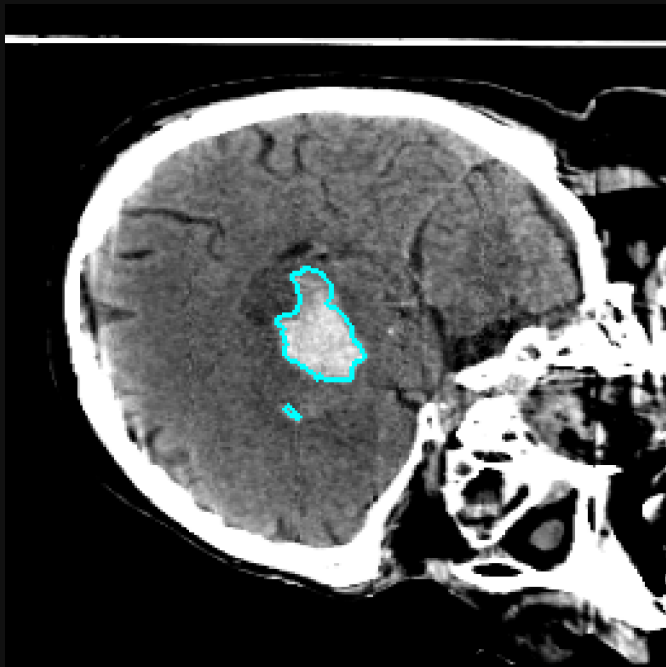

Axial (+3) Eval Composite



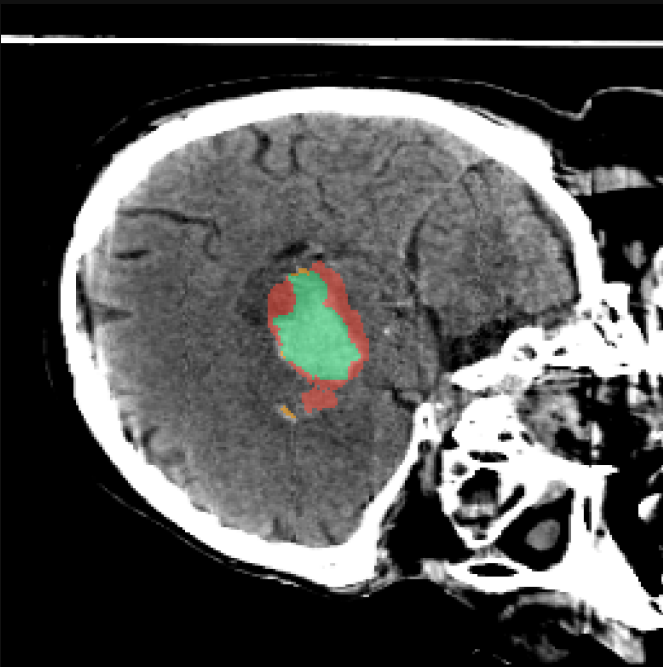

Patient: CQ500_0042
Dice: 0.7522 | IoU: 0.6028
Prec: 0.6585 | Rec: 0.8771 | Spec: 0.9987
TP:10552 FP:5473 FN:1479 TN:4176800

GT Vol: 32.24 mL | Pred Vol: 42.94 mL
RVD: +33.2%
HD95: 30.02 mm | ASSD: 5.30 mm

Lesions GT/Pred: 1/3
Lesion Sens/Prec: 1.00/0.33

Optimal Thresh: 0.70 (Dice 0.7678)

Diagnosis:
Tendency toward over-segmentation and false-positive boundaries.
Boundary distance is large (HD95=30.0mm), indicating localized regions of
segmentation even where bulk overlap looks fine.

- True Positive
- False Positive
- False Negative
- Ground Truth

Axial (Center) Image



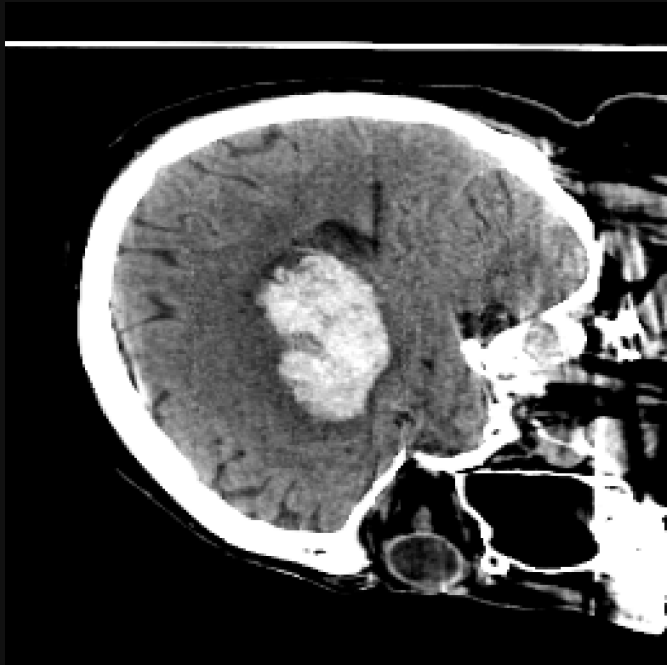

Axial (Center) Ground Truth



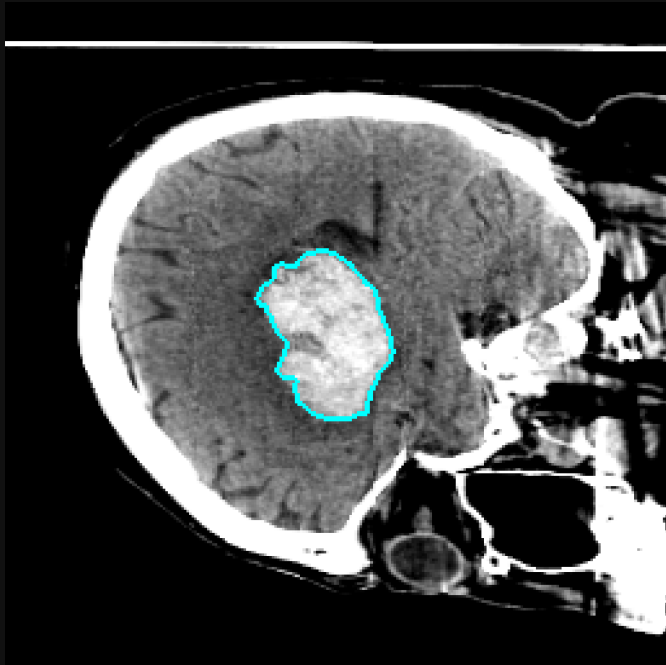

Axial (Center) Eval Composite



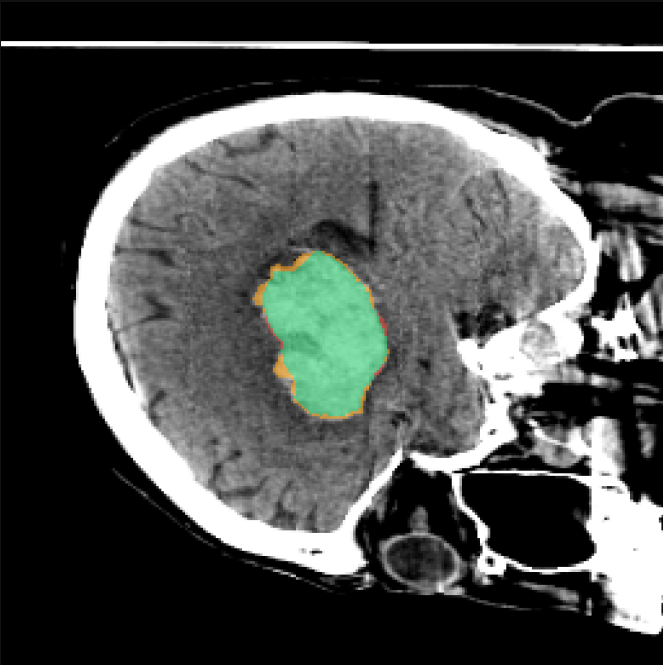

Axial (-3) Image



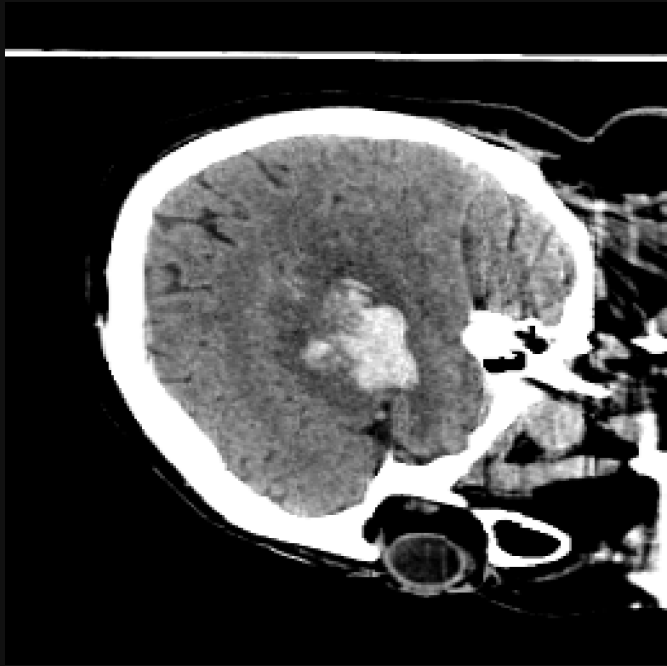

Axial (-3) Ground Truth



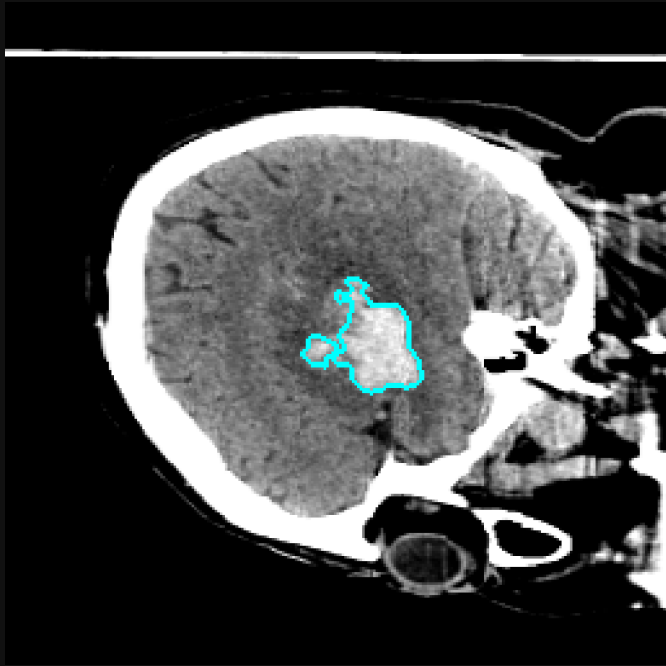

Axial (-3) Eval Composite

