

Axial (+3) Image



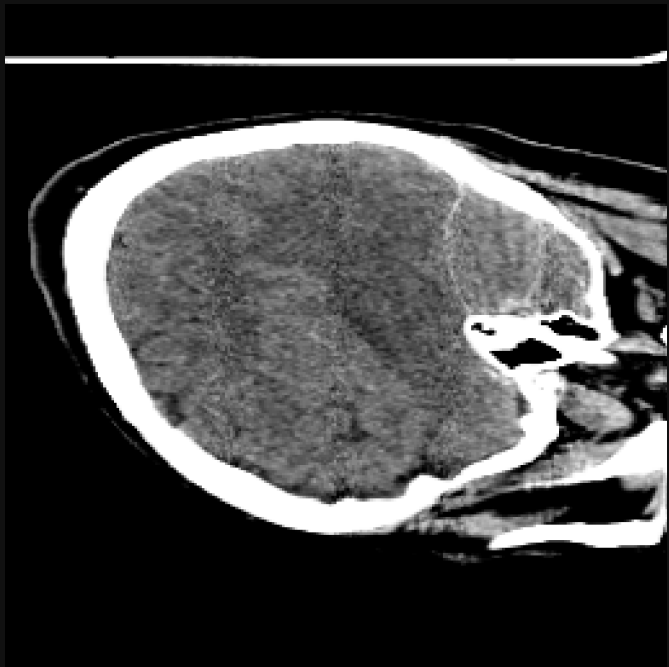

Axial (+3) Ground Truth



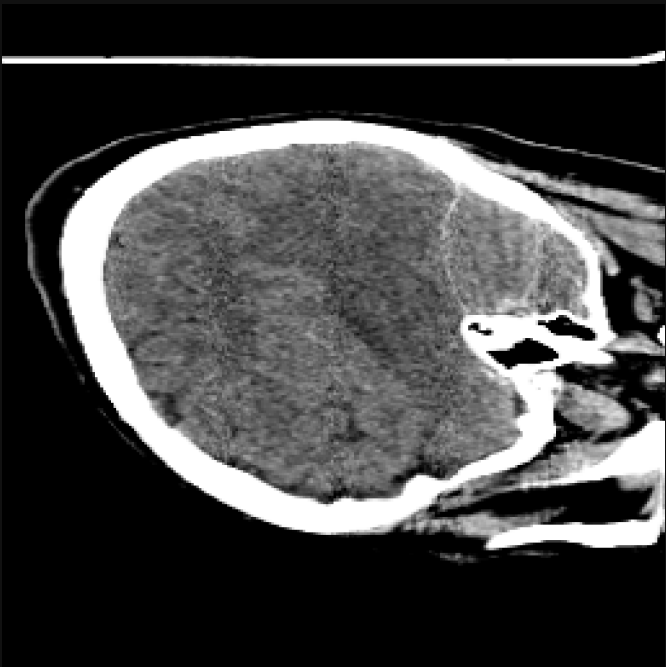

Axial (+3) Eval Composite



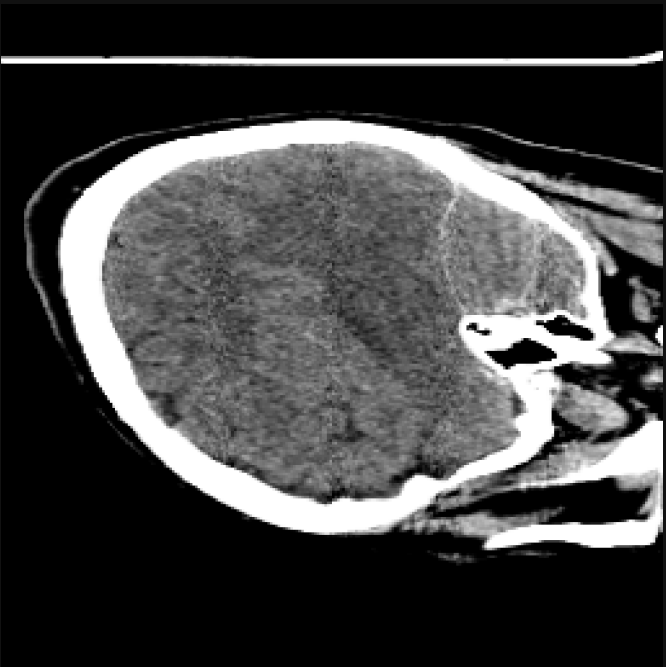

Patient: CQ500_0043
Dice: 0.0105 | IoU: 0.0053
Prec: 0.0123 | Rec: 0.0092 | Spec: 0.9997
TP:15 FP:1208 FN:1608 TN:4191473

GT Vol: 3.87 mL | Pred Vol: 2.92 mL
RVD: -24.6%
HD95: 117.77 mm | ASSD: 106.92 mm

Lesions GT/Pred: 1/4
Lesion Sens/Prec: 0.00/0.00

Optimal Thresh: 0.30 (Dice 0.0212)

Diagnosis:
Severe under-segmentation; missed significant hemorrhage volume.
Boundary distance is large (HD95=117.8mm), indicating localized regions of poor boundary agreement even where bulk overlap looks fine.

False Positive
False Negative
Ground Truth

Axial (Center) Image



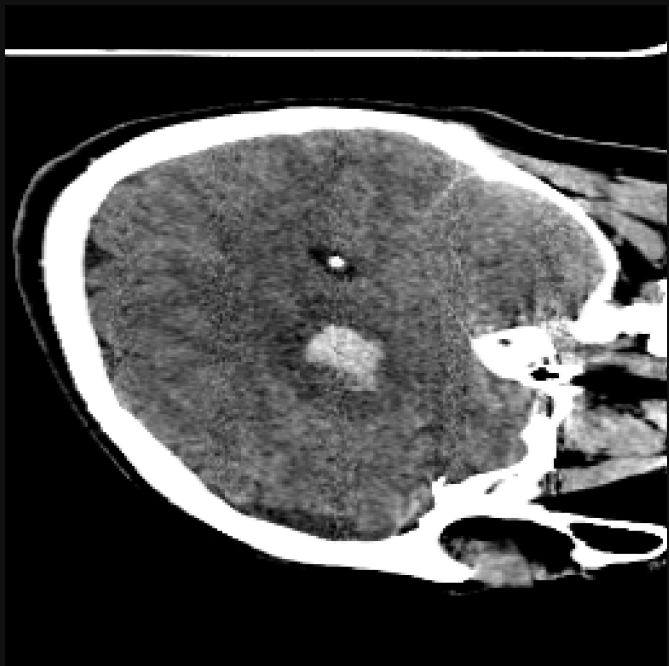

Axial (Center) Ground Truth



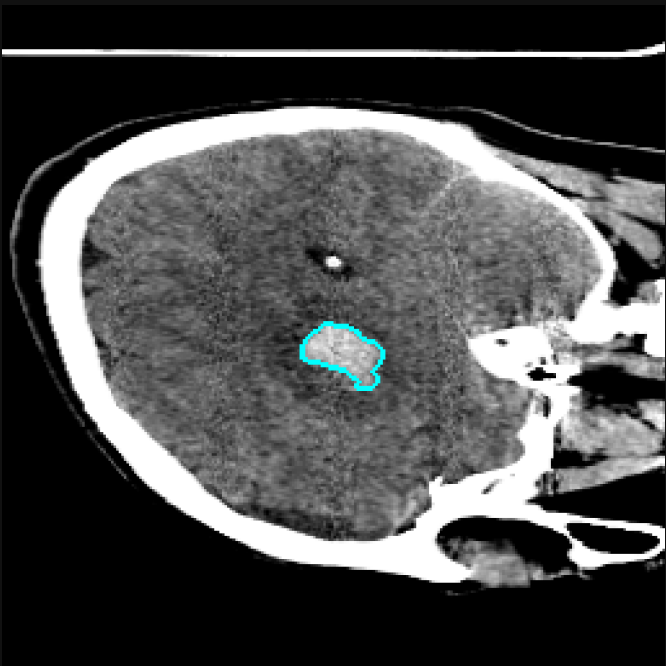

Axial (Center) Eval Composite



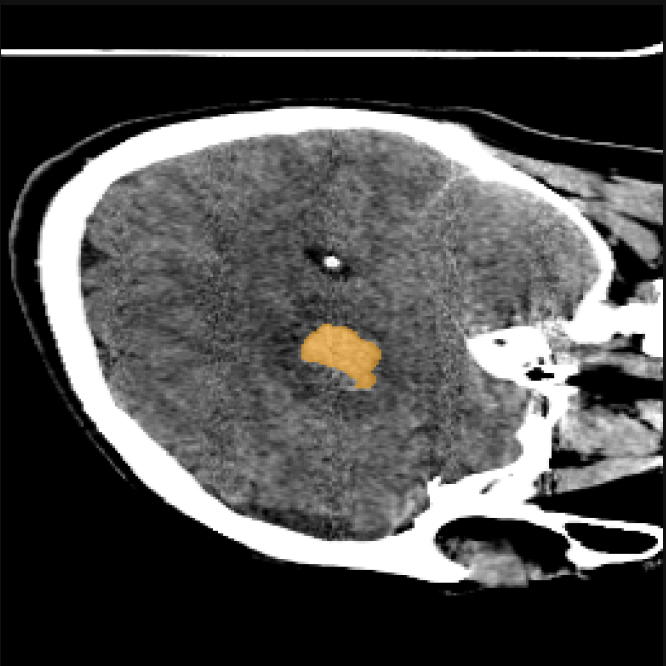

Axial (-3) Image



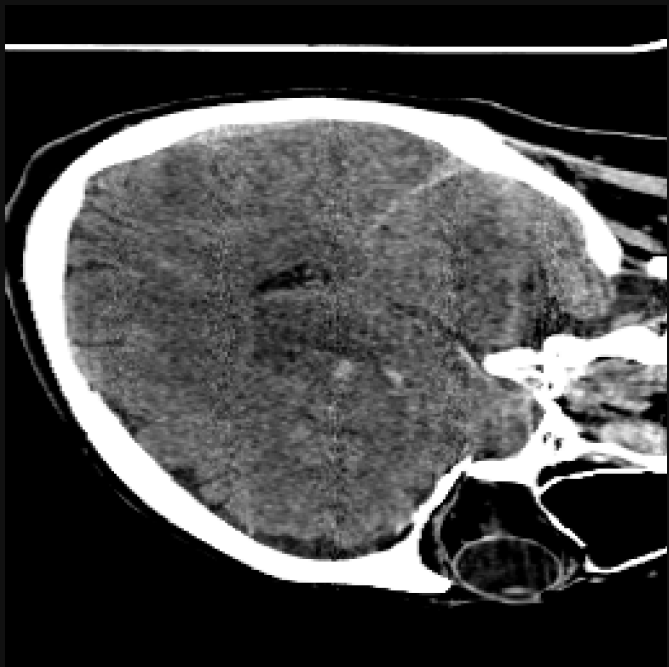

Axial (-3) Ground Truth



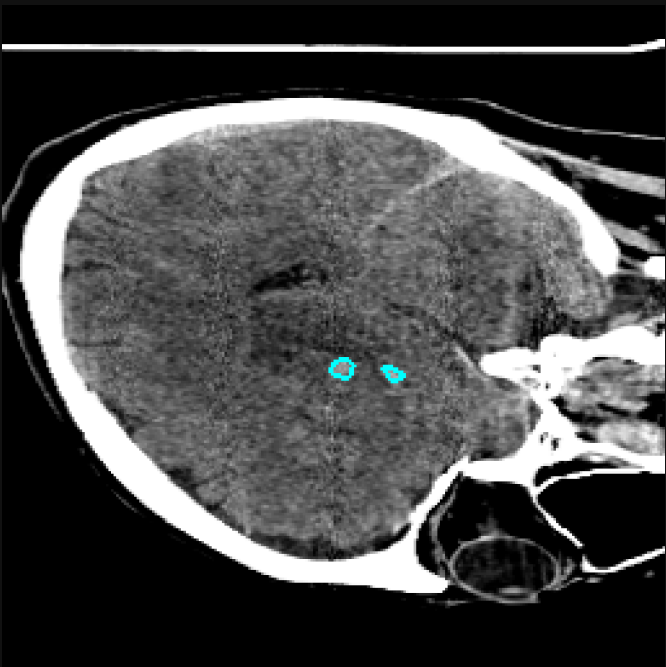

Axial (-3) Eval Composite

