Axial (+3) Image



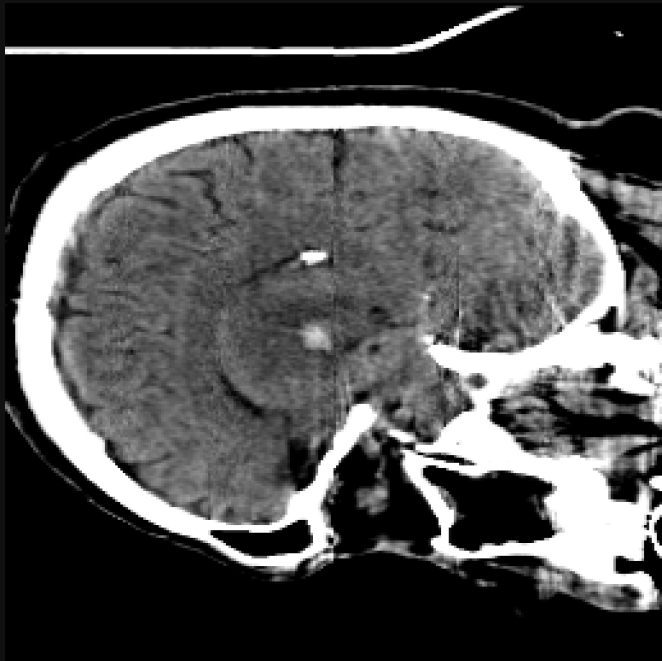

Axial (+3) Ground Truth



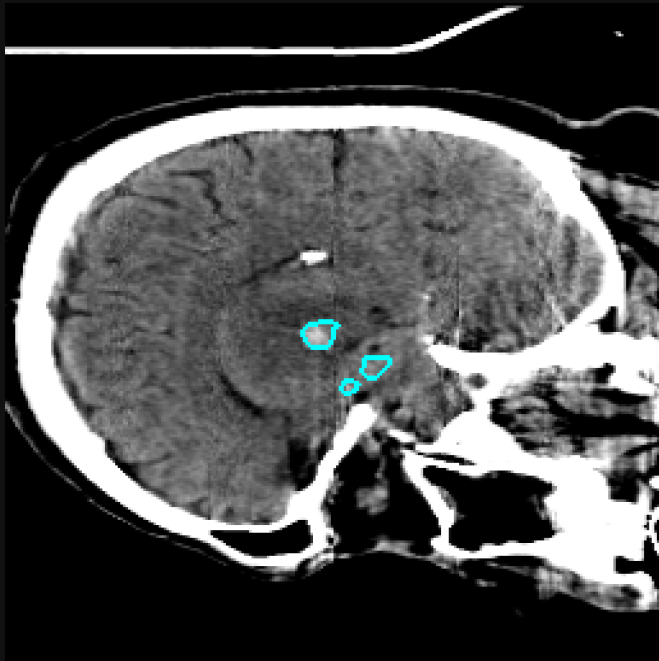

Axial (+3) Eval Composite



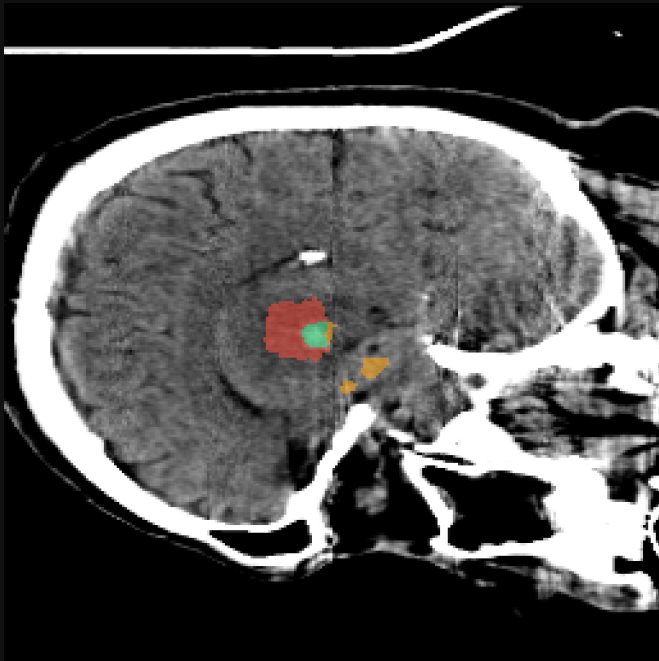

Patient: CQ500_0044
Dice: 0.6838 | IoU: 0.5195
Prec: 0.6145 | Rec: 0.7707 | Spec: 0.9995
TP:3536 FP:2218 FN:1052 TN:4187498

GT Vol: 10.94 mL | Pred Vol: 13.72 mL
RVD: +25.4%
HD95: 47.16 mm | ASSD: 10.93 mm

Lesions GT/Pred: 2/4
Lesion Sens/Prec: 0.50/0.25

Optimal Thresh: 0.70 (Dice 0.6981)

Diagnosis:
Tendency toward over-segmentation and false-positive boundaries.
Multi-focal case: missed 1 of 2 distinct hemorrhage foci entirely, despite close false-positive overlap on the detected ones. Boundary distance is large (HD95=47.2mm), indicating localized regions of substantial disagreement even where bulk overlap looks fine.

Legend:
True Positive
False Positive
False Negative
Ground Truth

Axial (Center) Image



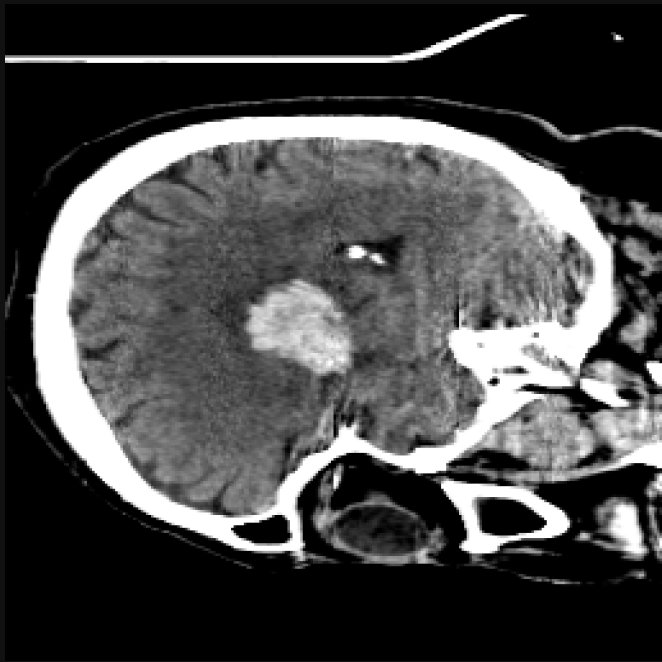

Axial (Center) Ground Truth



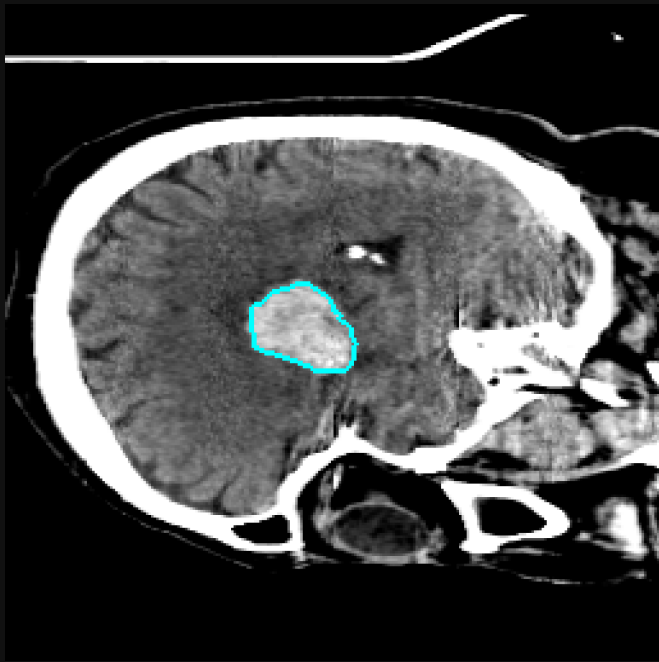

Axial (Center) Eval Composite



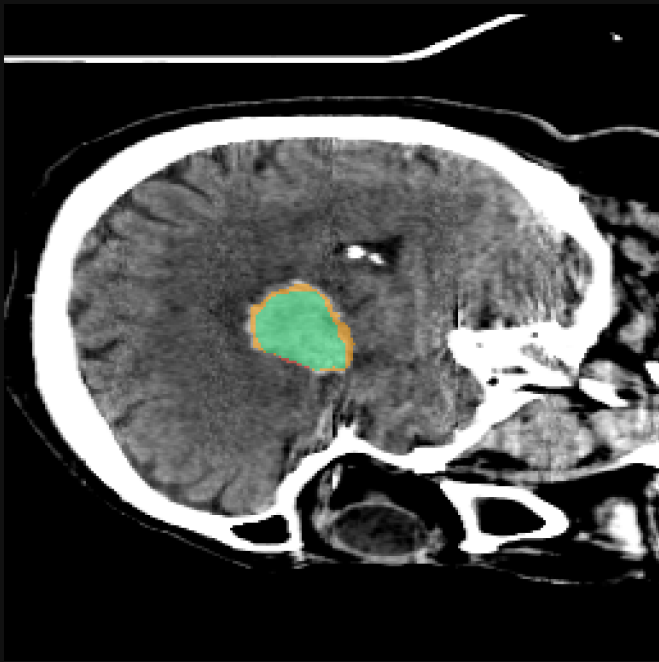

Axial (-3) Image



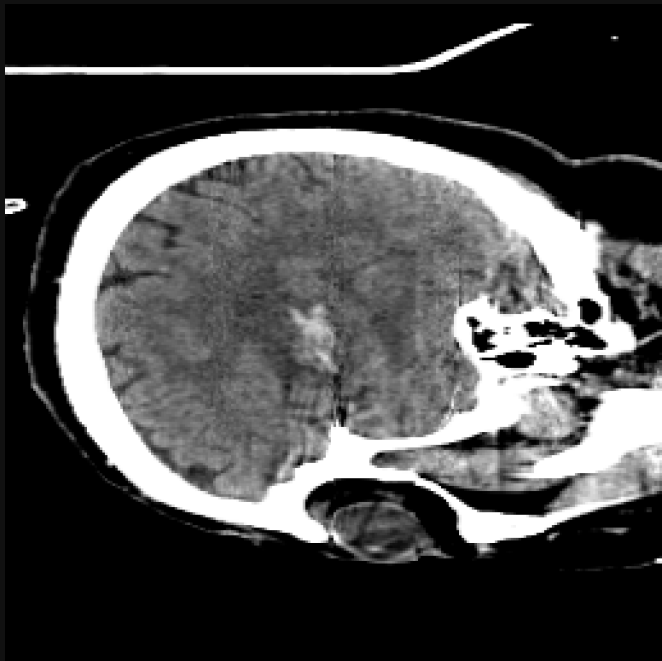

Axial (-3) Ground Truth



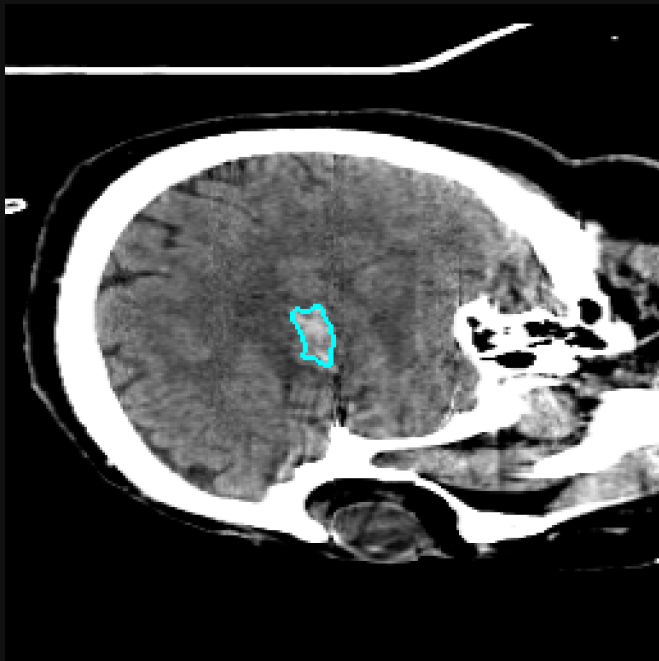

Axial (-3) Eval Composite

