Axial (+3) Image



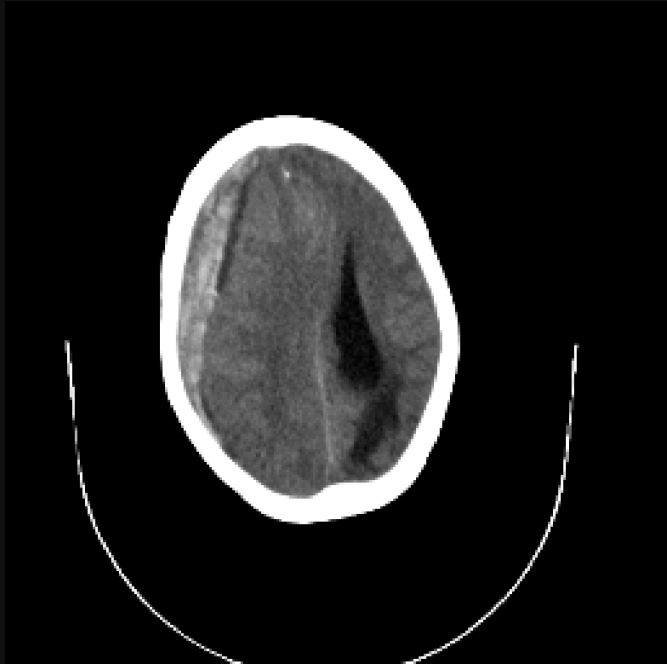

Axial (+3) Ground Truth



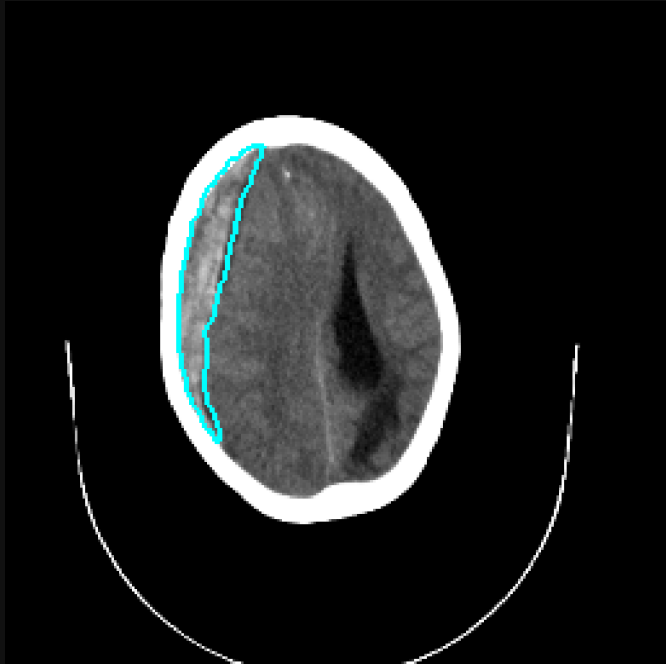

Axial (+3) Eval Composite



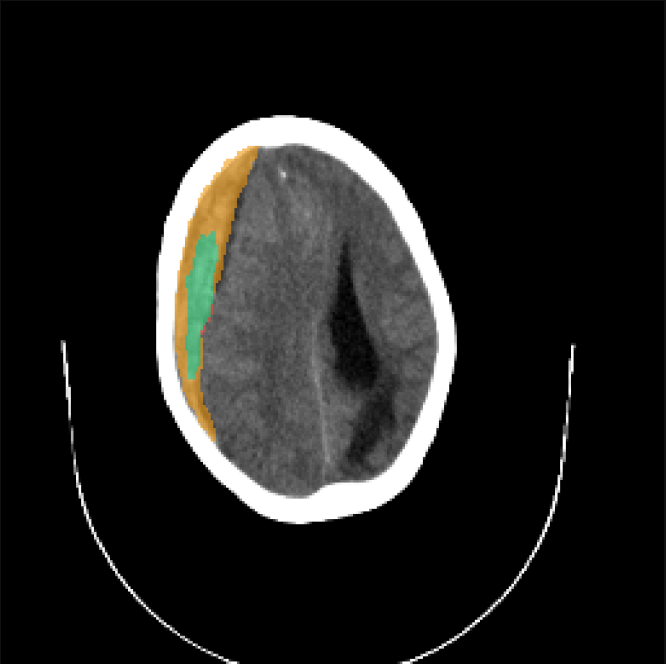

Patient: CQ500_0046
Dice: 0.3839 | IoU: 0.2376
Prec: 0.7837 | Rec: 0.2542 | Spec: 0.9997
TP:5138 FP:1418 FN:15072 TN:4172676

GT Vol: 123.49 mL | Pred Vol: 40.06 mL
RVD: -67.6%
HD95: 61.93 mm | ASSD: 18.76 mm

Lesions GT/Pred: 1/6
Lesion Sens/Prec: 1.00/0.17

Optimal Thresh: 0.30 (Dice 0.3947)

Diagnosis:
Severe under-segmentation; missed significant hemorrhage volume.
Boundary distance is large (HD95=61.9mm), indicating localized regions of
severe under-segmentation even where bulk overlap looks fine.

True Positive
False Positive
False Negative
Ground Truth

Axial (Center) Image



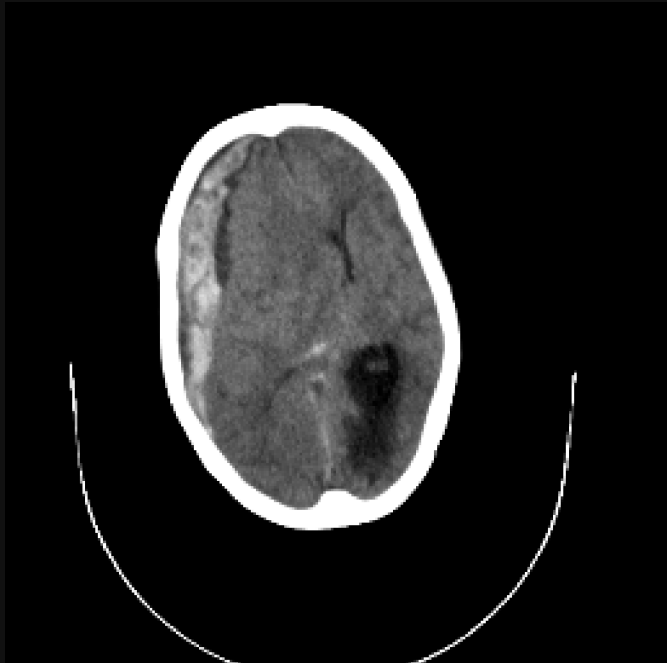

Axial (Center) Ground Truth



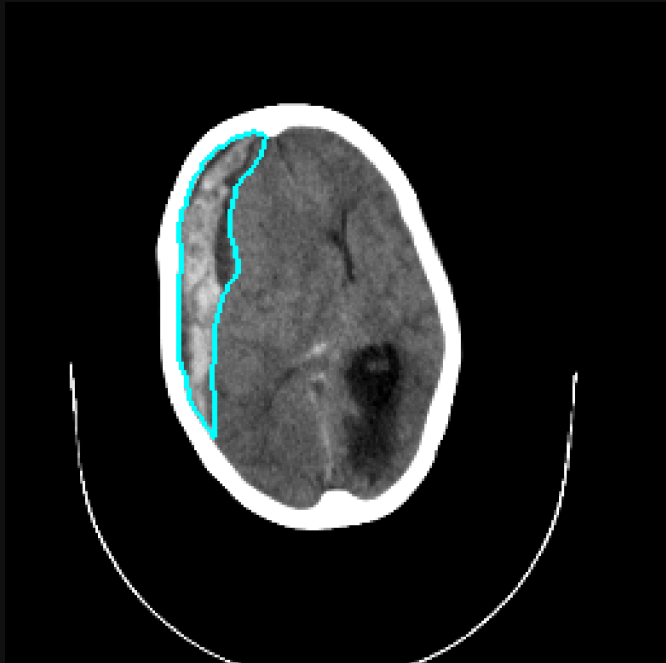

Axial (Center) Eval Composite



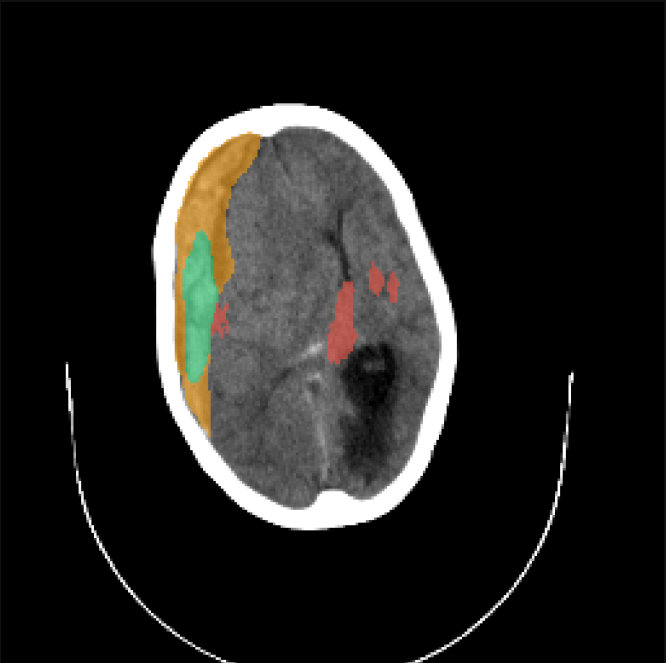

Axial (-3) Image



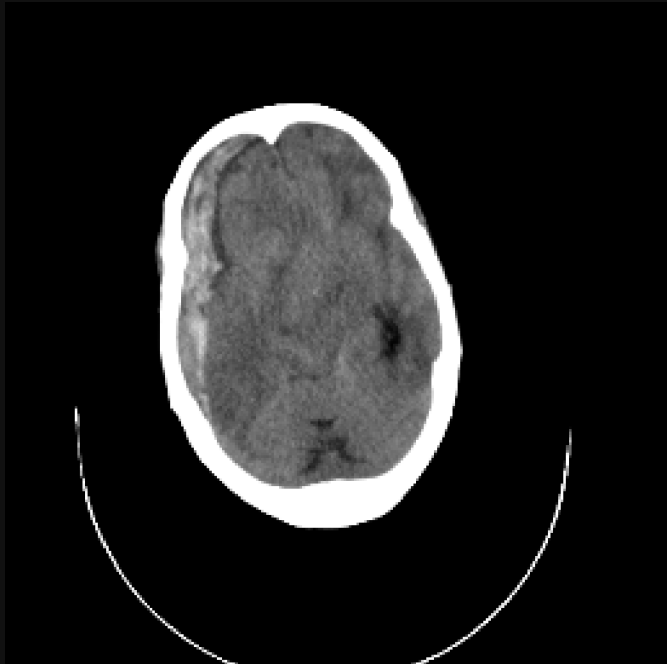

Axial (-3) Ground Truth



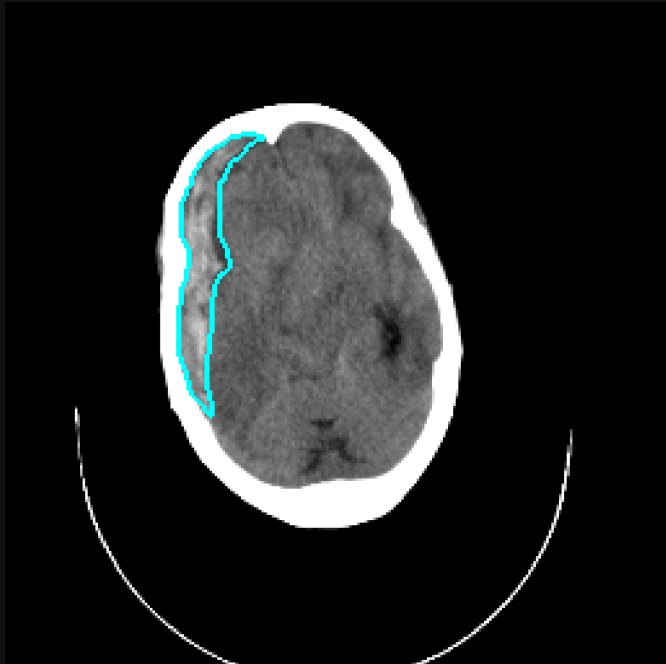

Axial (-3) Eval Composite

