

Axial (+3) Image



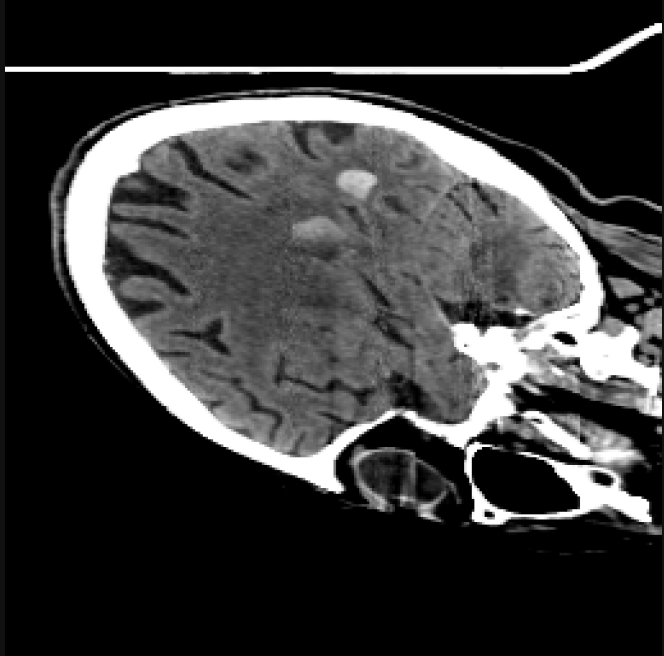

Axial (+3) Ground Truth



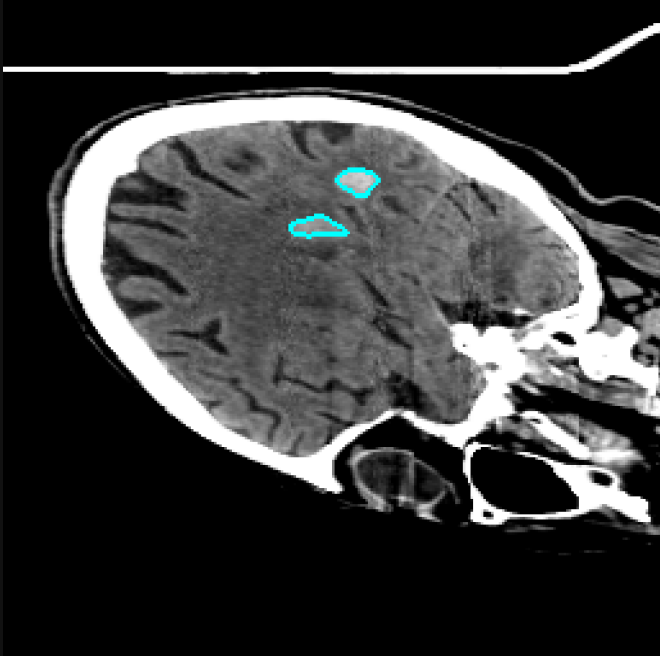

Axial (+3) Eval Composite



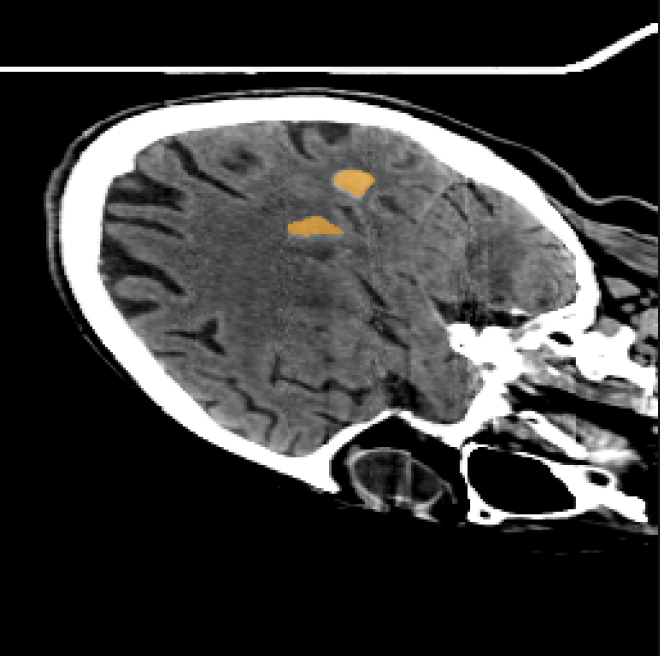

Patient: CQ500_0049
Dice: 0.5119 | IoU: 0.3440
Prec: 0.5614 | Rec: 0.4705 | Spec: 0.9998
TP:1051 FP:821 FN:1183 TN:4191249

GT Vol: 5.89 mL | Pred Vol: 4.94 mL
RVD: -16.2%
HD95: 55.56 mm | ASSD: 7.36 mm

Lesions GT/Pred: 4/2
Lesion Sens/Prec: 0.25/0.50

Optimal Thresh: 0.70 (Dice 0.5125)

Diagnosis:
Severe under-segmentation; missed significant hemorrhage volume.
Multi-focal case: missed 3 of 4 distinct hemorrhage foci entirely, despite
detrimental overlap on the detected ones. Boundary distance is
large (HD95=55.6mm), indicating localized regions of substantial
disagreement even where bulk overlap looks fine.

Legend:
True Positive
False Positive
False Negative
Ground Truth

Axial (Center) Image



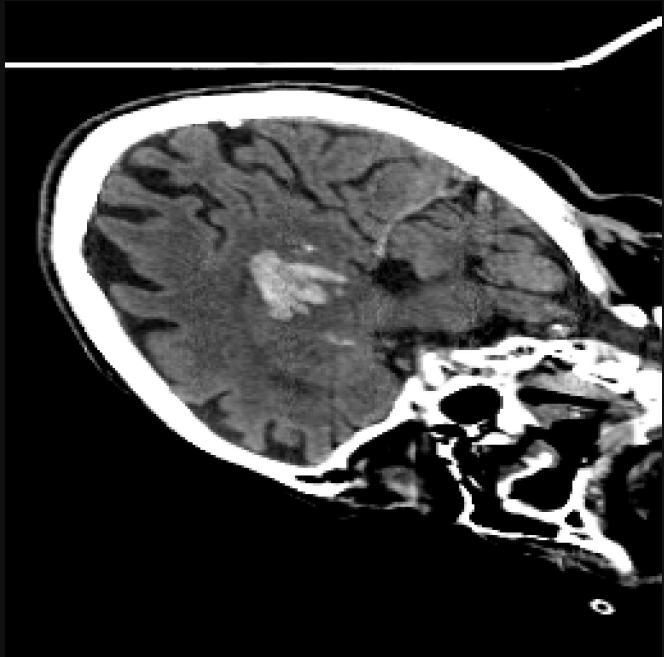

Axial (Center) Ground Truth



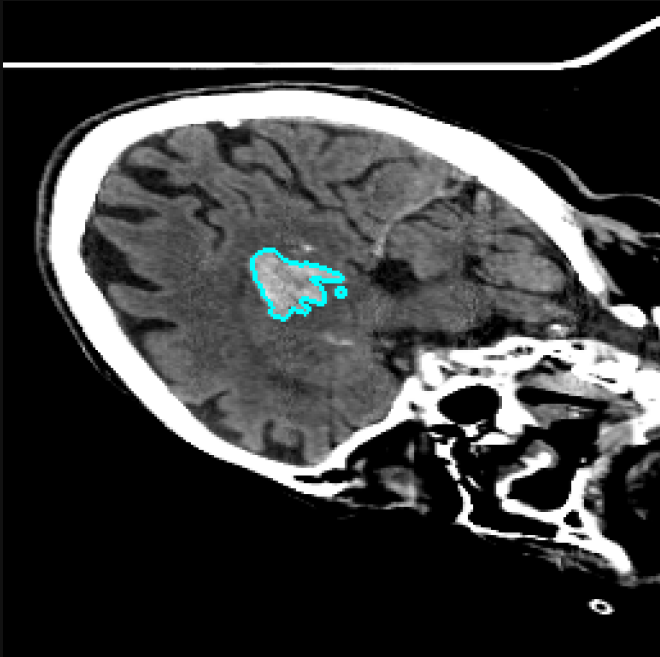

Axial (Center) Eval Composite



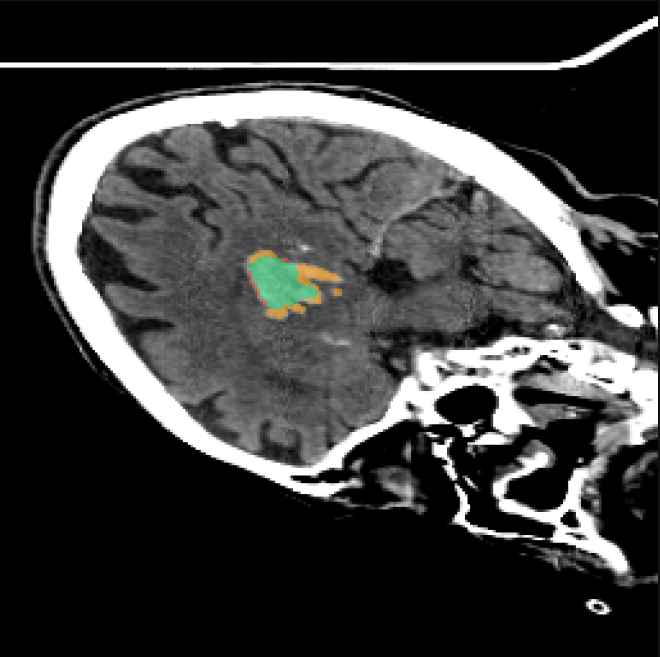

Axial (-3) Image



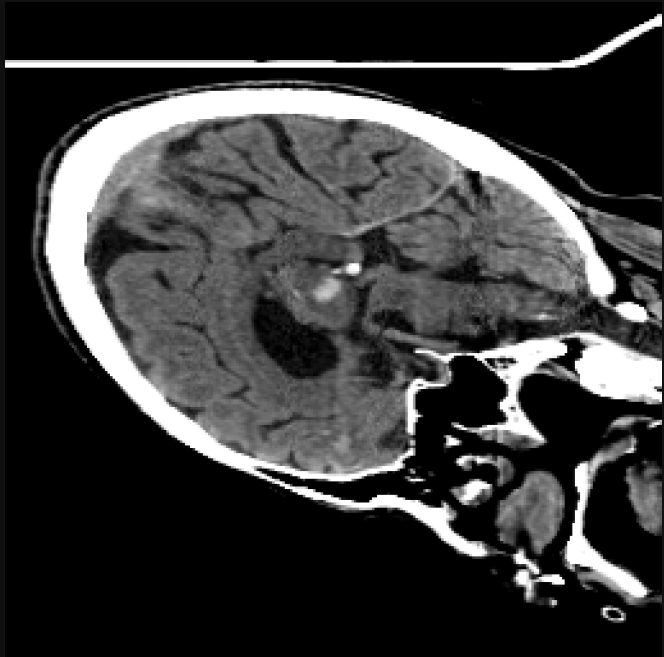

Axial (-3) Ground Truth



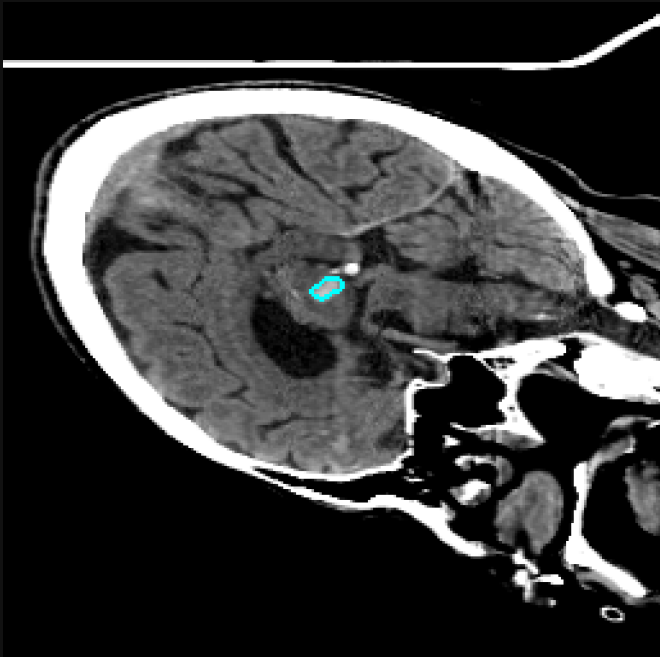

Axial (-3) Eval Composite

