

Axial (+3) Image



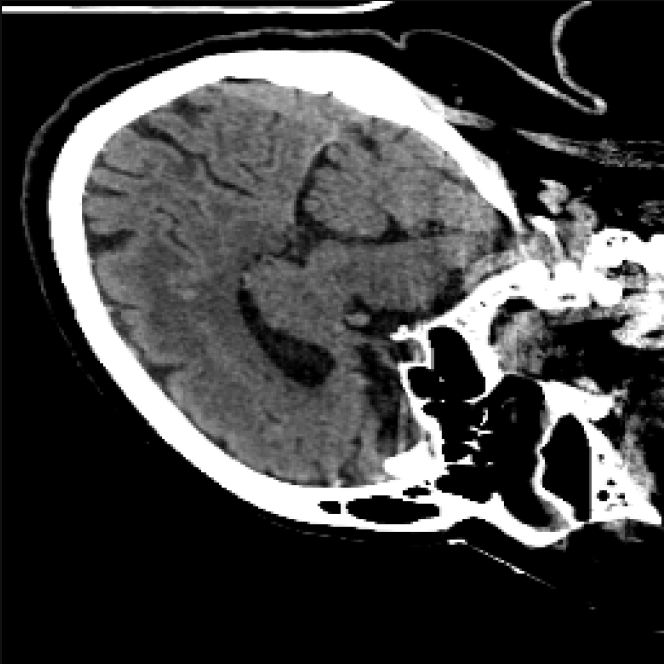

Axial (+3) Ground Truth



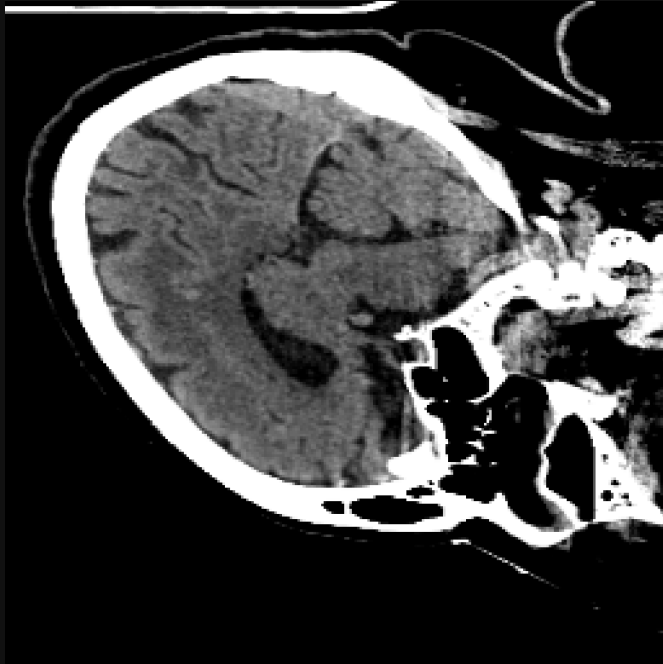

Axial (+3) Eval Composite



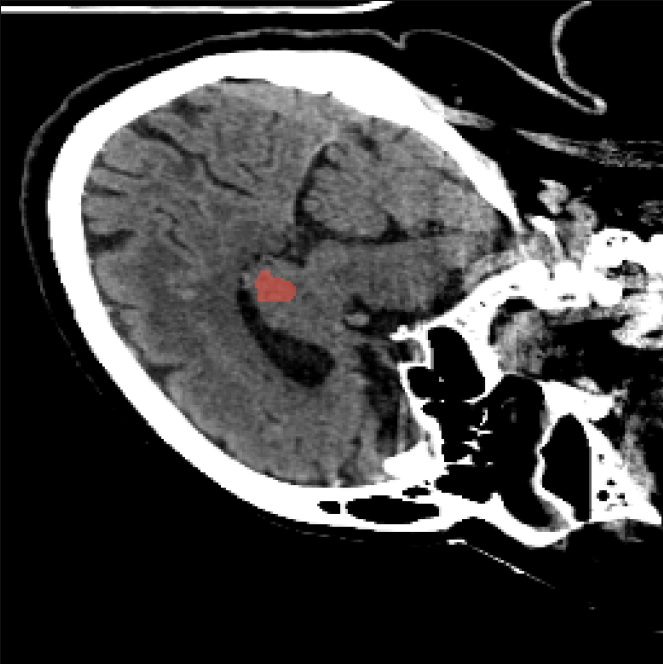

Patient: CQ500_0050
Dice: 0.5075 | IoU: 0.3401
Prec: 0.3740 | Rec: 0.7893 | Spec: 0.9998
TP:472 FP:790 FN:126 TN:4192916

GT Vol: 1.69 mL | Pred Vol: 3.58 mL
RVD: +111.0%
HD95: 55.08 mm | ASSD: 15.15 mm

Lesions GT/Pred: 1/2
Lesion Sens/Prec: 1.00/0.50

Optimal Thresh: 0.70 (Dice 0.5392)

Diagnosis:
Severe over-segmentation; spurious false-positive clusters present.
Boundary distance is large (HD95=55.1mm), indicating localized regions of
severe over-segment even where bulk overlap looks fine.

True Positive
False Positive
False Negative
Ground Truth

Axial (Center) Image



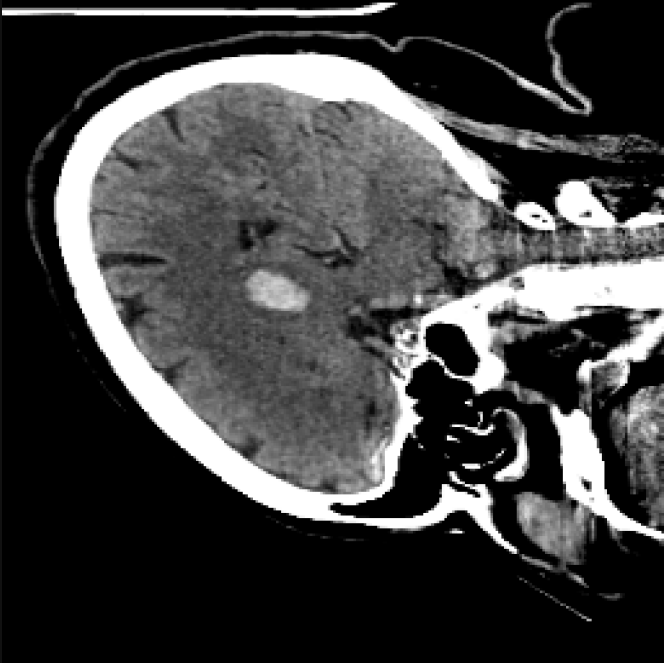

Axial (Center) Ground Truth



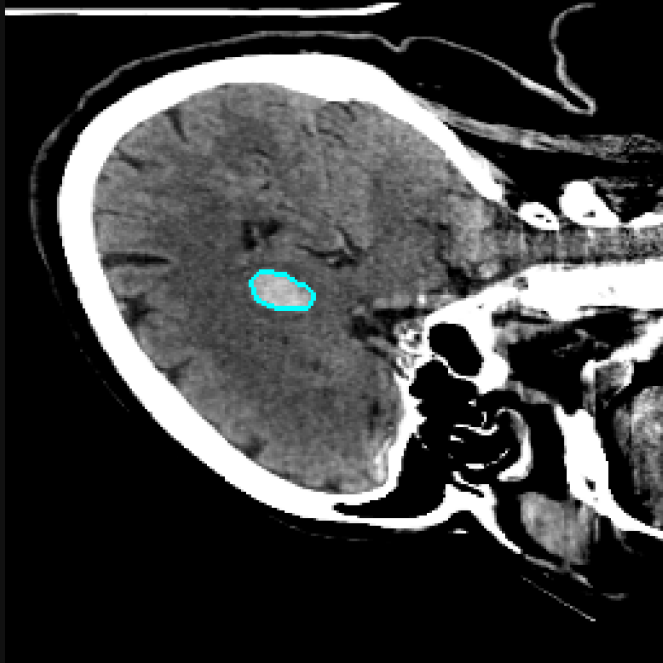

Axial (Center) Eval Composite



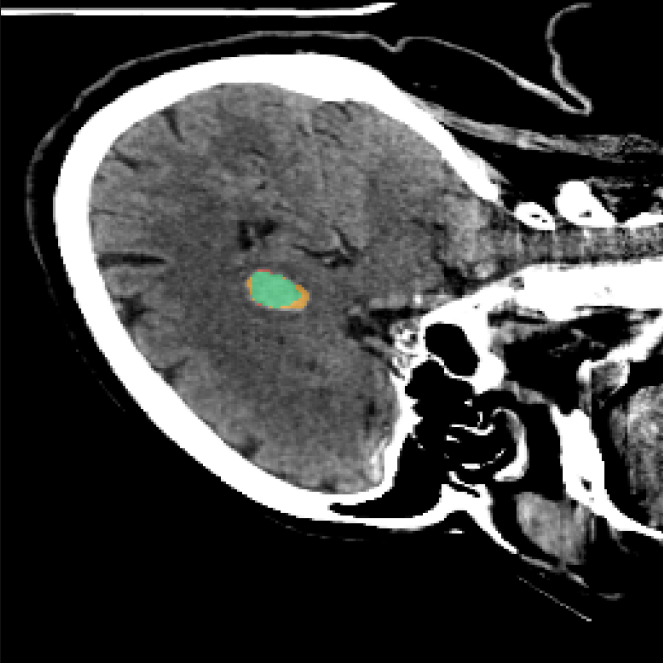

Axial (-3) Image



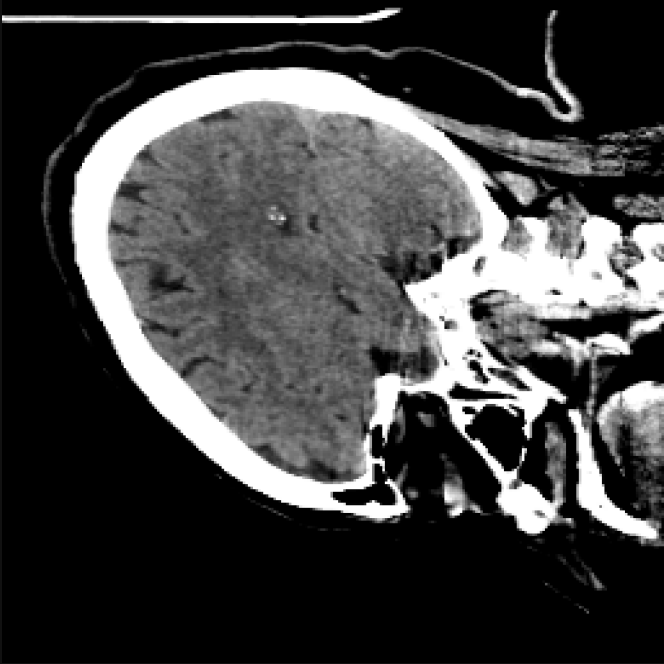

Axial (-3) Ground Truth



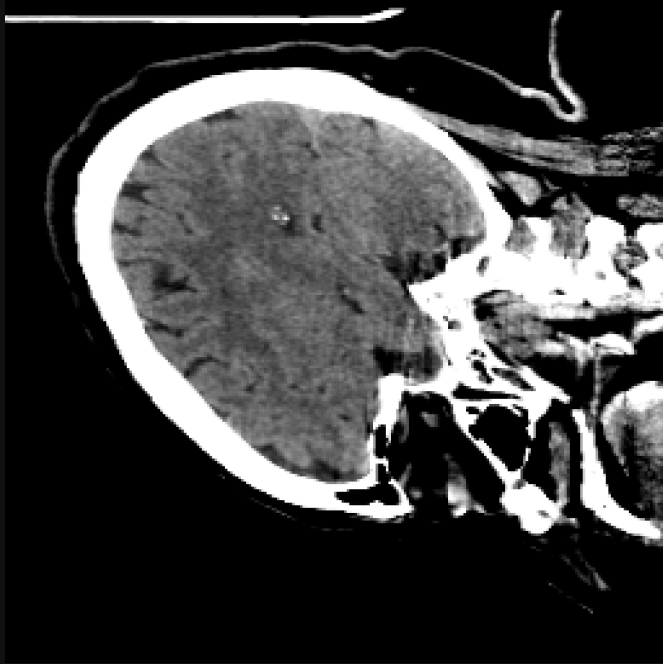

Axial (-3) Eval Composite

