Axial (+3) Image



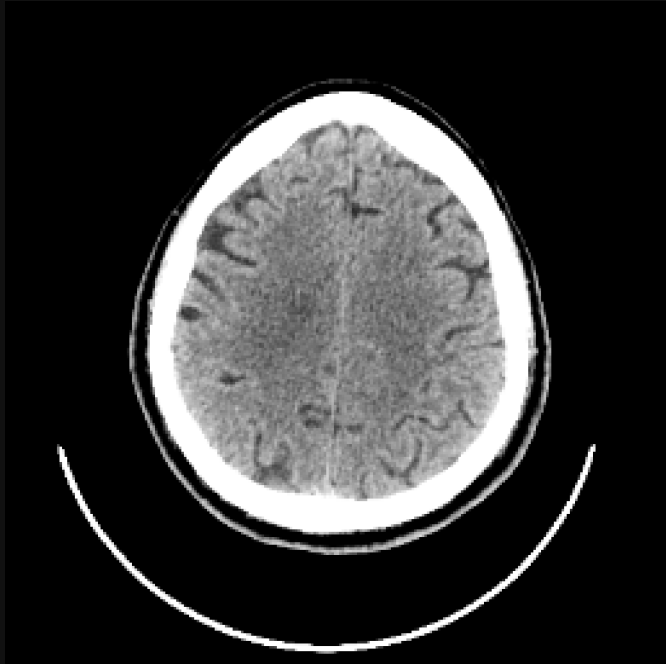

Axial (+3) Ground Truth



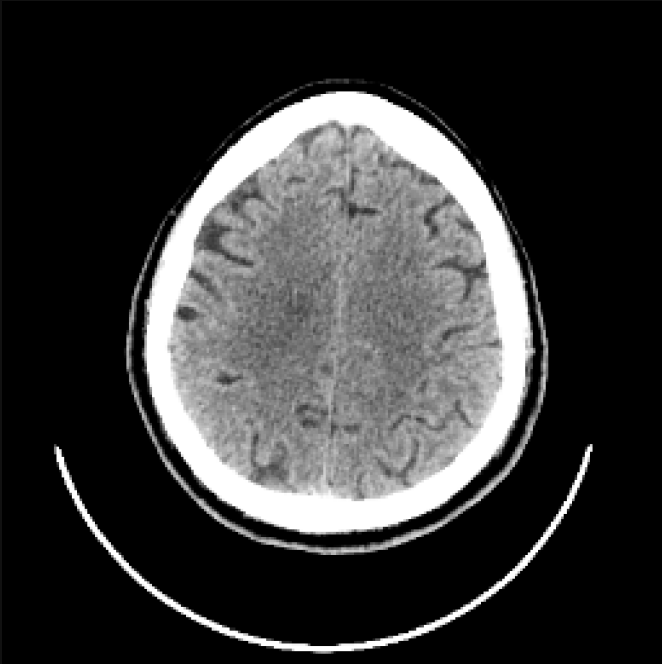

Axial (+3) Eval Composite



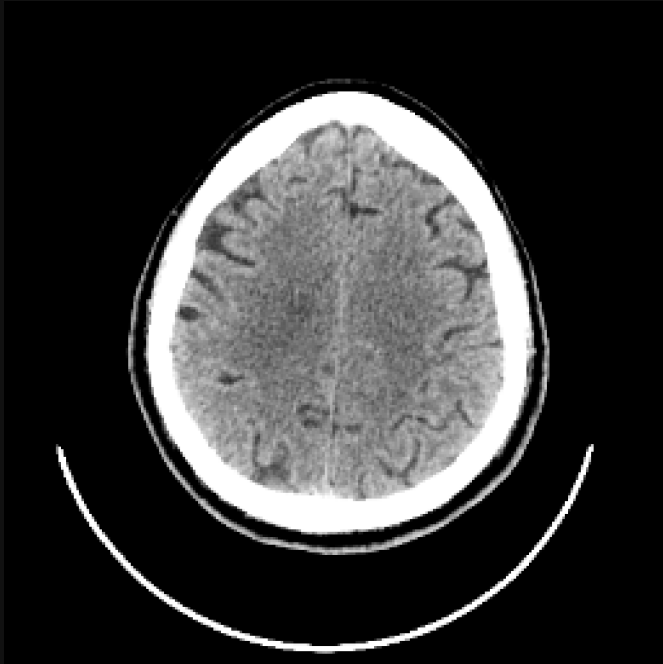

Patient: CQ500_0051
Dice: 0.0000 | IoU: 0.0000
Prec: 0.0000 | Rec: 0.0000 | Spec: 0.9996
TP:0 FP:1629 FN:2179 TN:4190496

GT Vol: 8.87 mL | Pred Vol: 6.63 mL
RVD: -25.2%
HD95: 111.40 mm | ASSD: 94.75 mm

Lesions GT/Pred: 1/7
Lesion Sens/Prec: 0.00/0.00

Optimal Thresh: 0.30 (Dice 0.0000)

Diagnosis:
Severe under-segmentation; missed significant hemorrhage volume.
Boundary distance is large (HD95=111.4mm), indicating localized regions of poor boundary agreement even where bulk overlap looks fine.

- False Positive
- False Negative
- Ground Truth

Axial (Center) Image



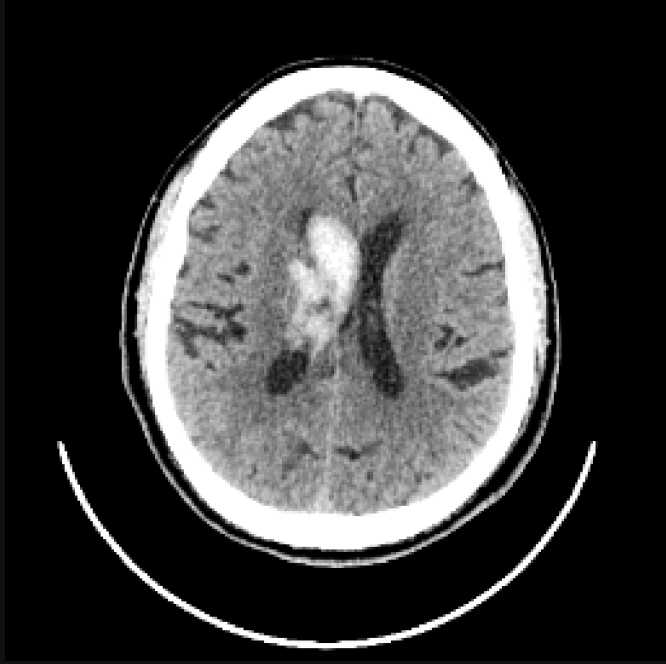

Axial (Center) Ground Truth



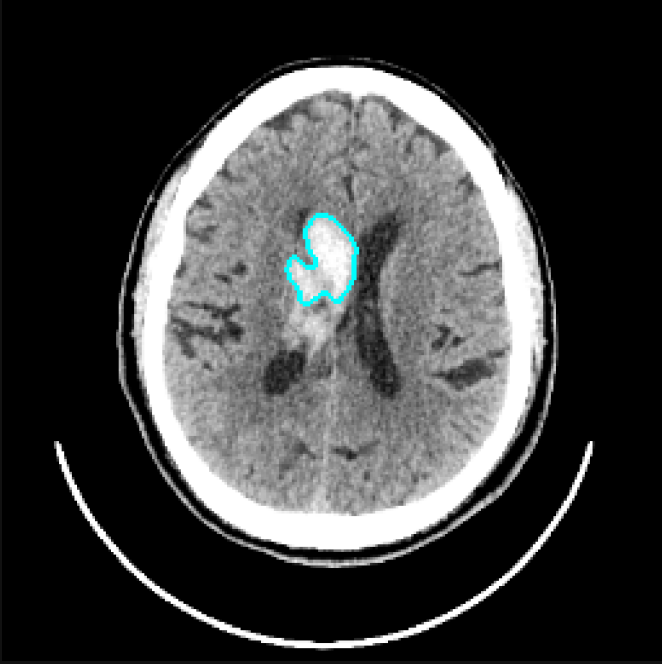

Axial (Center) Eval Composite



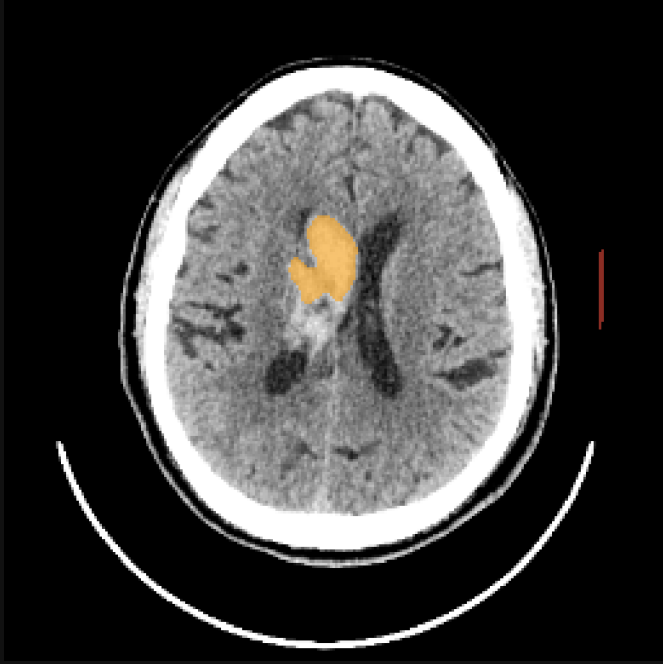

Axial (-3) Image



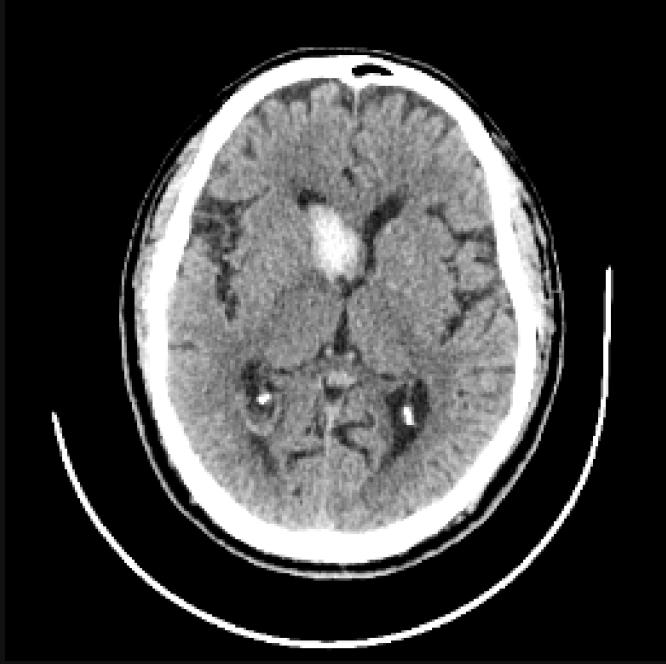

Axial (-3) Ground Truth



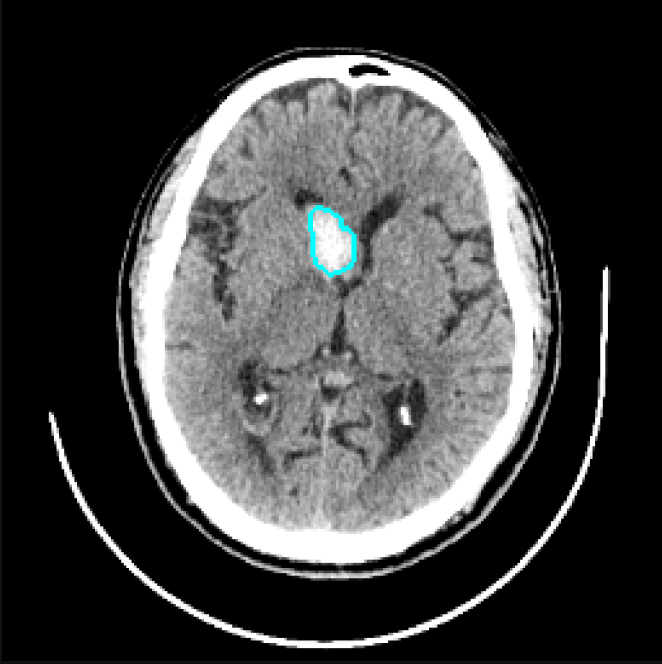

Axial (-3) Eval Composite

