

Axial (+3) Image



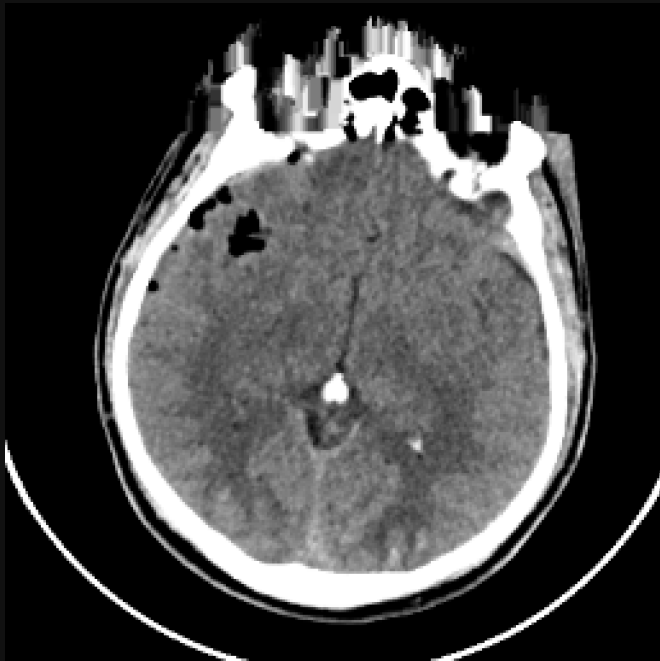

Axial (+3) Ground Truth



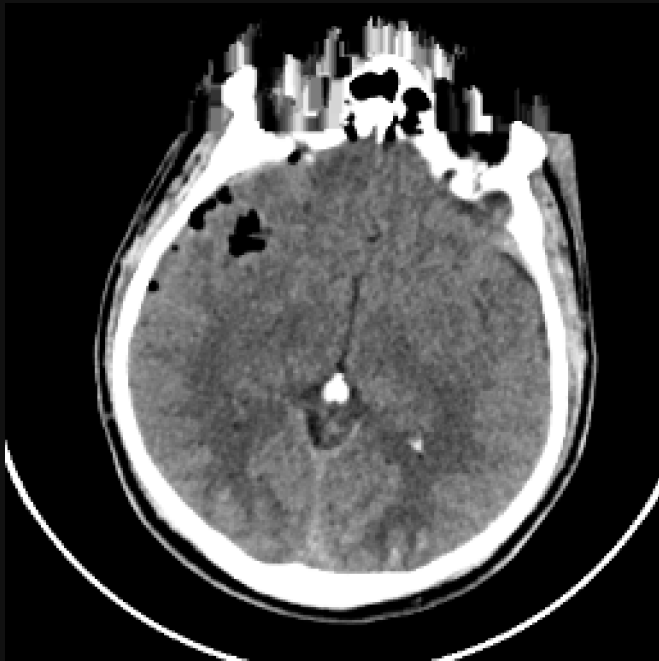

Axial (+3) Eval Composite



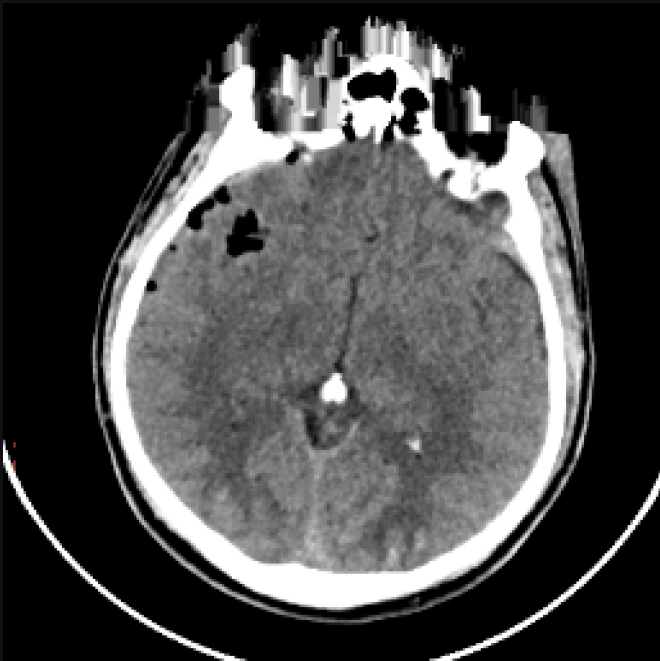

Patient: PHYSIO_0001
Dice: 0.0000 | IoU: 0.0000
Prec: 0.0000 | Rec: 0.0000 | Spec: 0.9996
TP:0 FP:1587 FN:1529 TN:4191188

GT Vol: 5.19 mL | Pred Vol: 5.39 mL
RVD: +3.8%
HD95: 85.92 mm | ASSD: 61.56 mm

Lesions GT/Pred: 3/6
Lesion Sens/Prec: 0.00/0.00

Optimal Thresh: 0.30 (Dice 0.0000)

Diagnosis:
Severe over-segmentation; spurious false-positive clusters present.
True Positive
False Positive
False Negative
Ground Truth

Multi-focal case: missed 3 of 3 distinct hemorrhage foci entirely, despite dense pixel-level overlap on the detected ones. Boundary distance is large (HD95=85.9mm), indicating localized regions of substantial disagreement even where bulk overlap looks fine.

Ground Truth

Axial (Center) Image



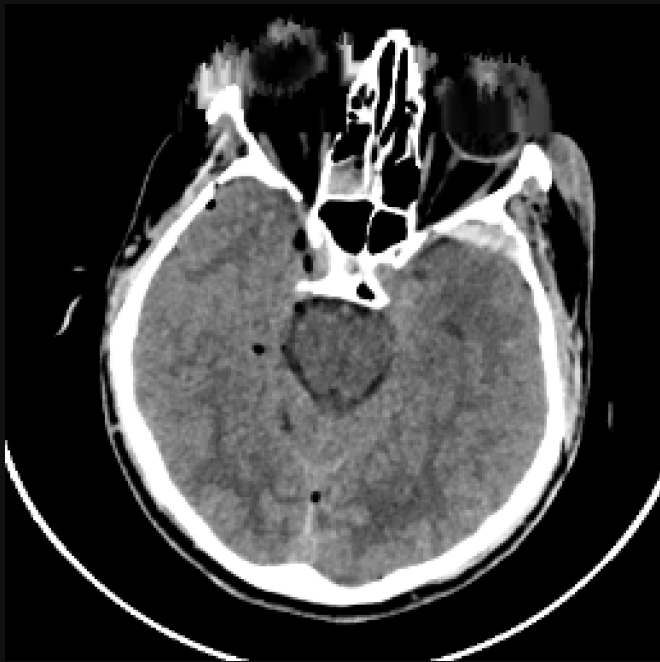

Axial (Center) Ground Truth



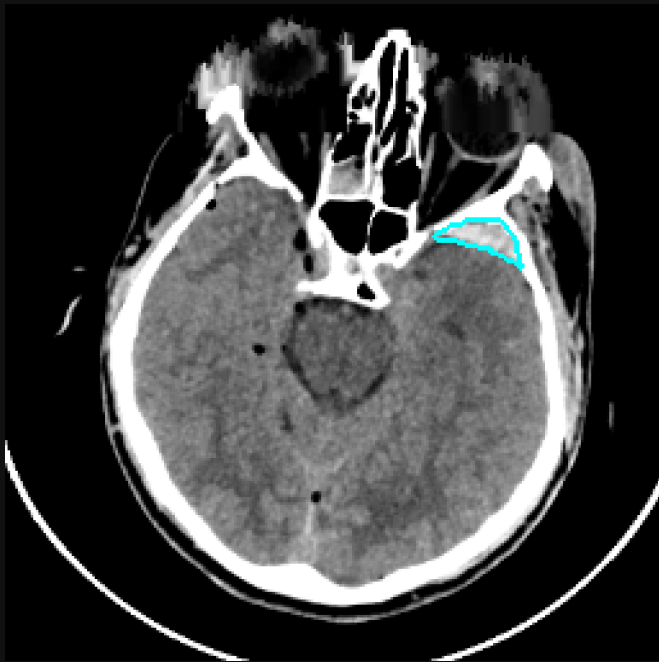

Axial (Center) Eval Composite



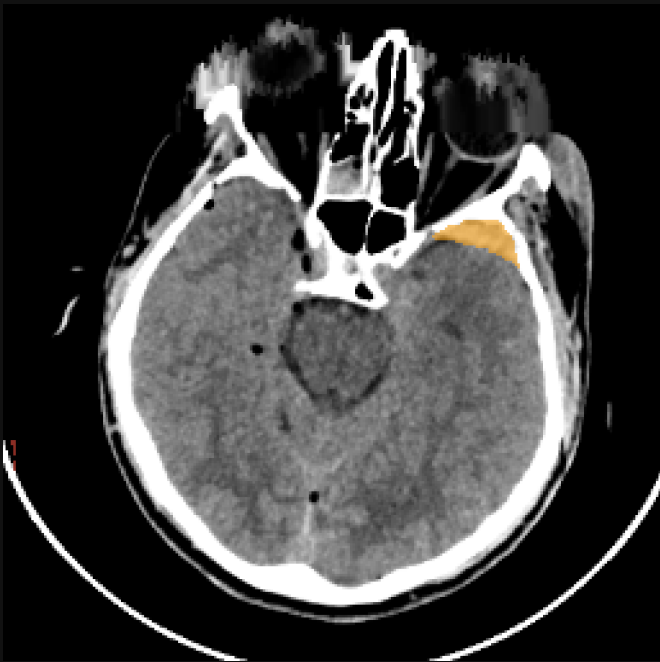

Axial (-3) Image



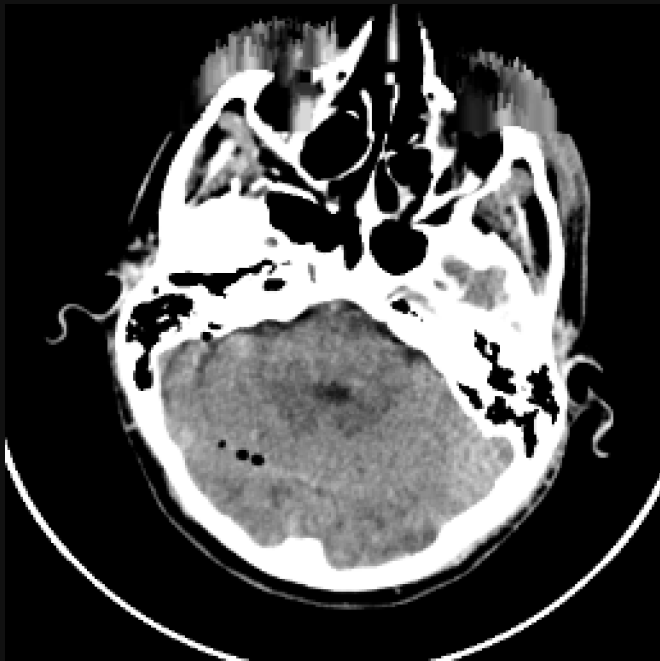

Axial (-3) Ground Truth



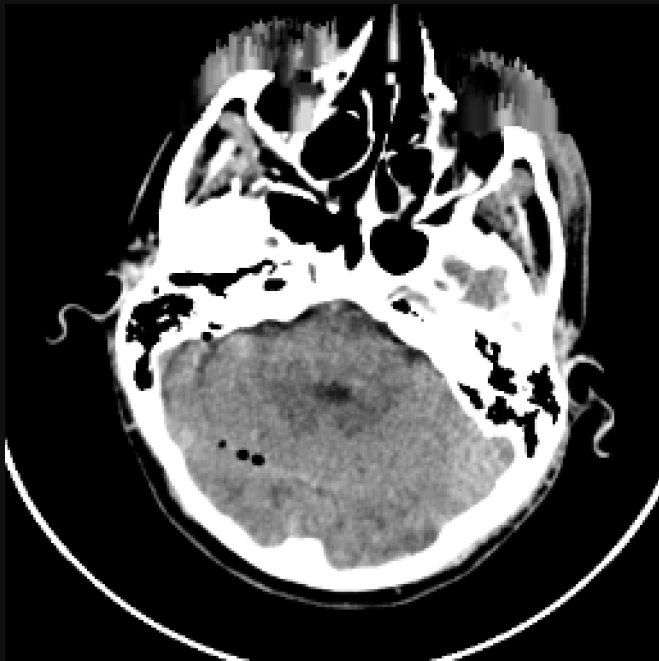

Axial (-3) Eval Composite

