Axial (+3) Image



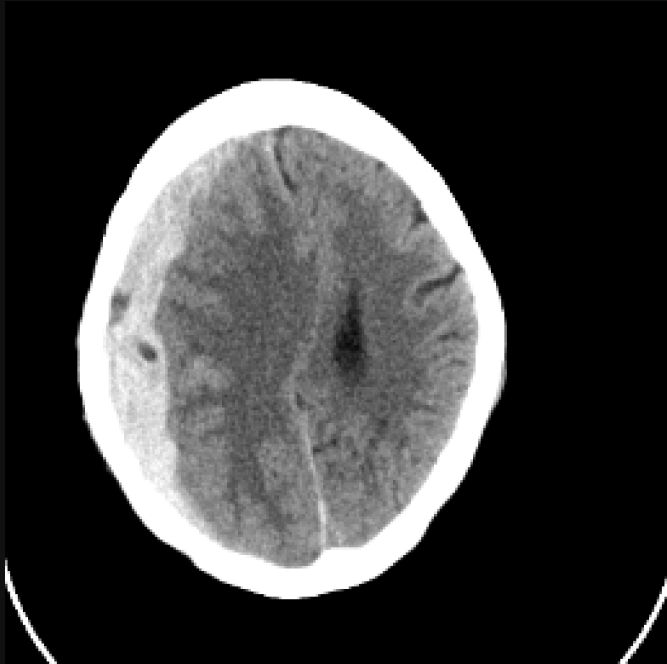

Axial (+3) Ground Truth



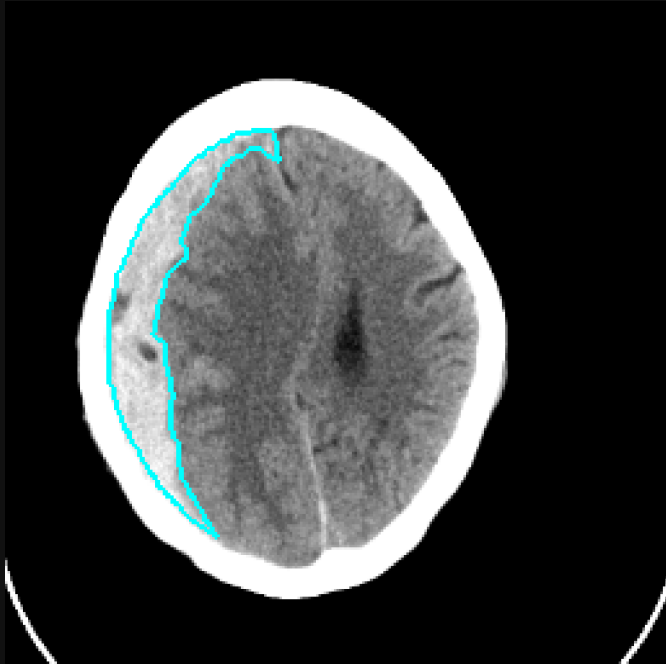

Axial (+3) Eval Composite



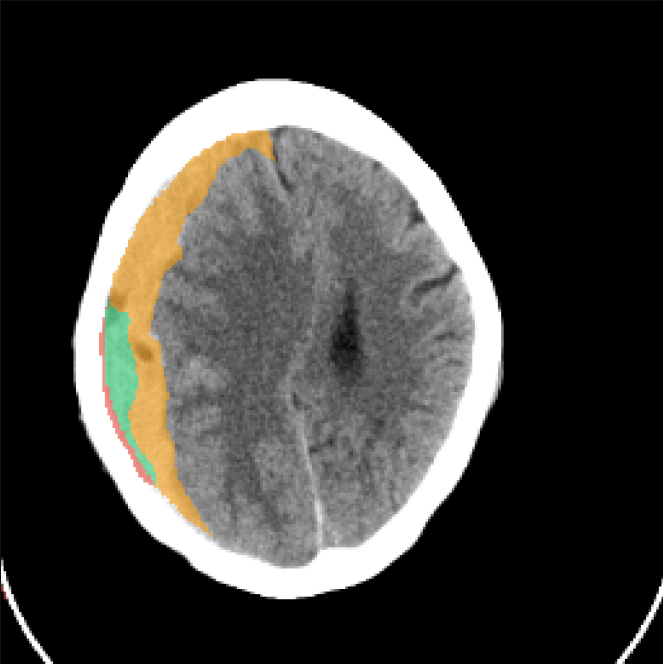

Patient: PHYSIO_0016
Dice: 0.2992 | IoU: 0.1759
Prec: 0.8370 | Rec: 0.1822 | Spec: 0.9997
TP:5934 FP:1156 FN:26637 TN:4160577

GT Vol: 114.87 mL | Pred Vol: 25.00 mL
RVD: -78.2%
HD95: 61.47 mm | ASSD: 7.51 mm

Lesions GT/Pred: 1/8
Lesion Sens/Prec: 1.00/0.12

Optimal Thresh: 0.30 (Dice 0.3079)

Diagnosis:
Severe under-segmentation; missed significant hemorrhage volume.
Boundary distance is large (HD95=61.5mm), indicating localized regions of
substantial mis-segment even where bulk overlap looks fine.

True Positive
False Positive
False Negative
Ground Truth

Axial (Center) Image



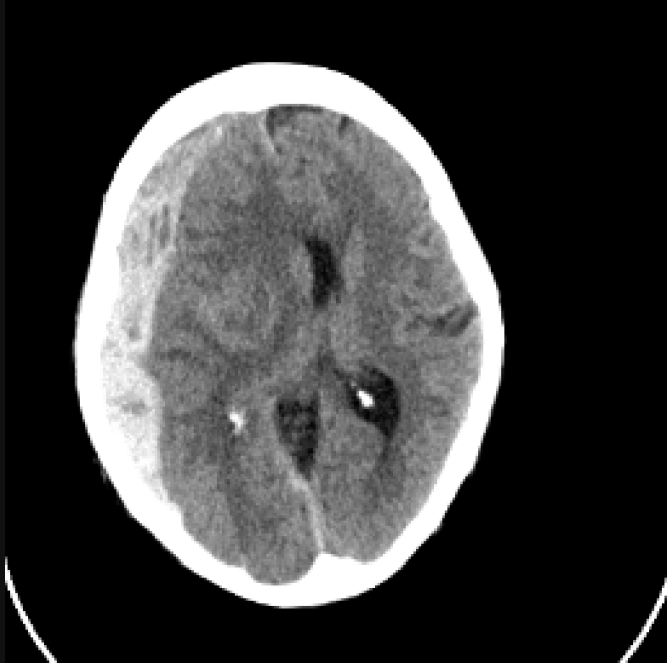

Axial (Center) Ground Truth



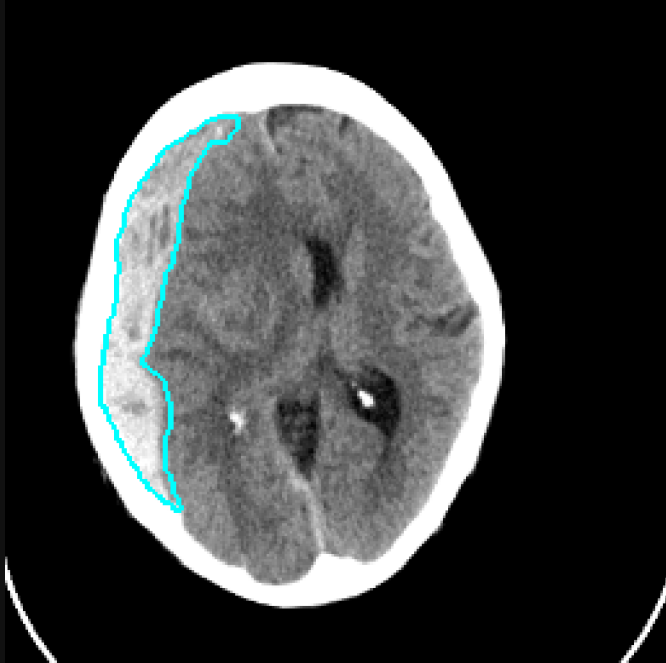

Axial (Center) Eval Composite



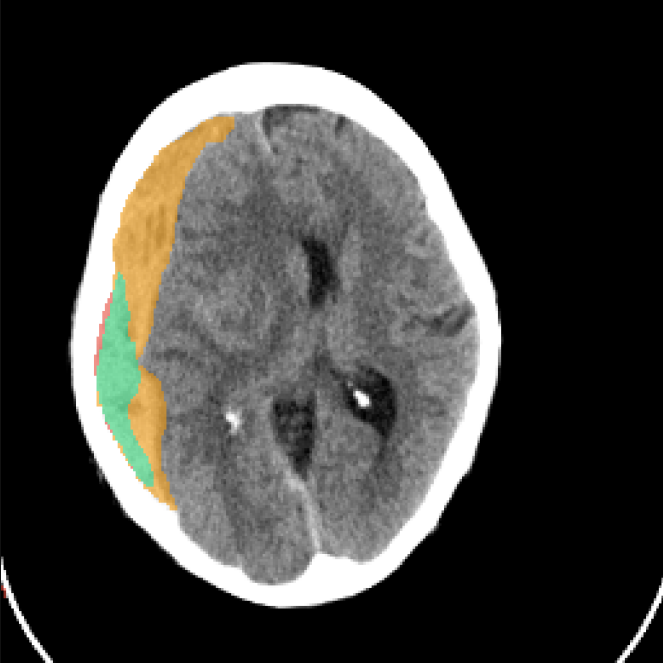

Axial (-3) Image



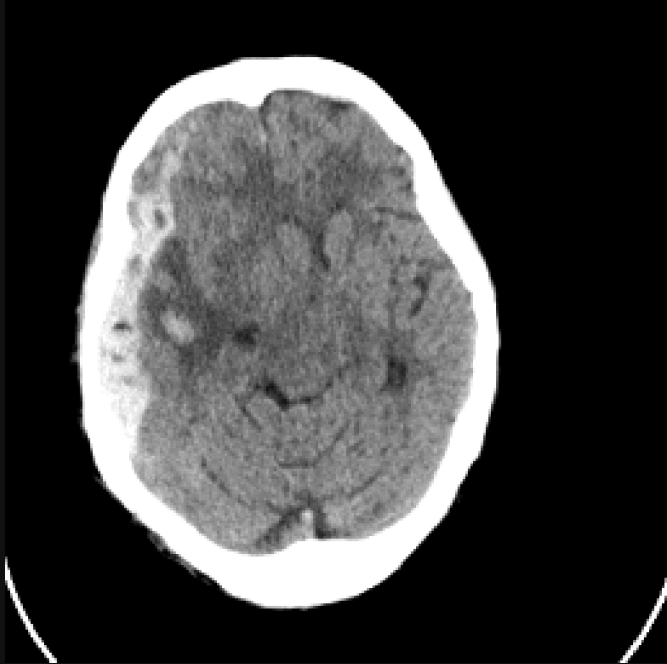

Axial (-3) Ground Truth



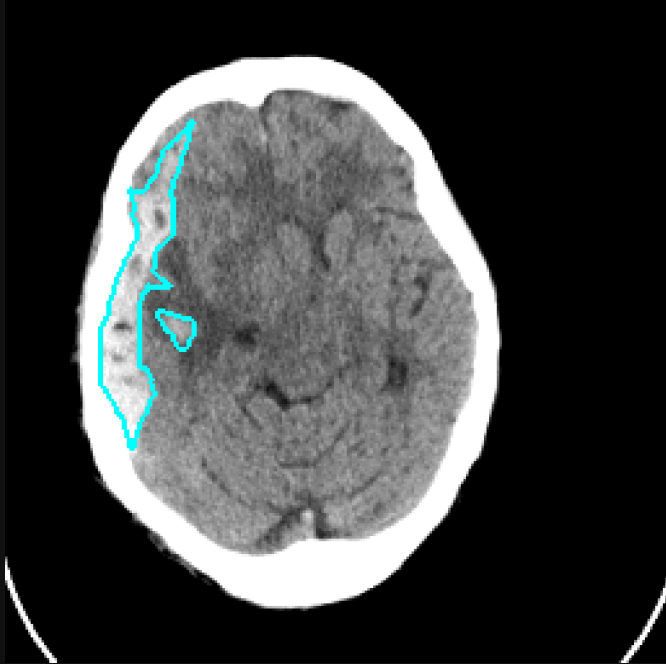

Axial (-3) Eval Composite

