

Axial (+3) Image



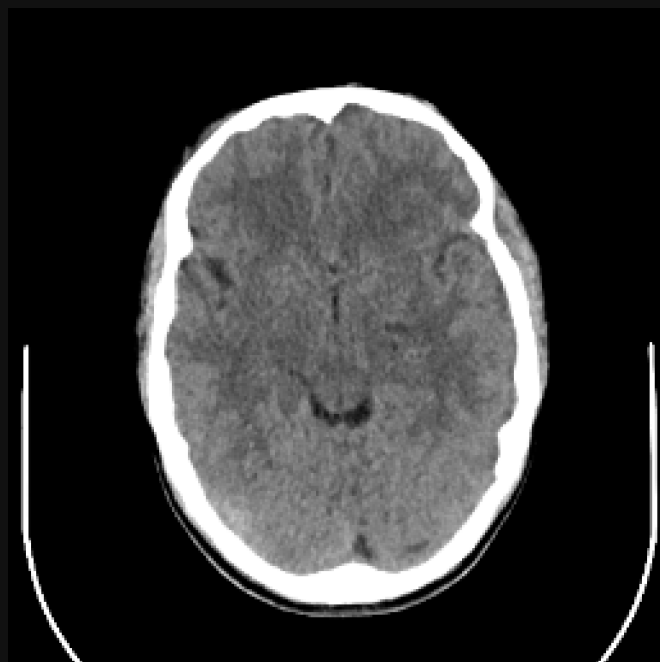

Axial (+3) Ground Truth



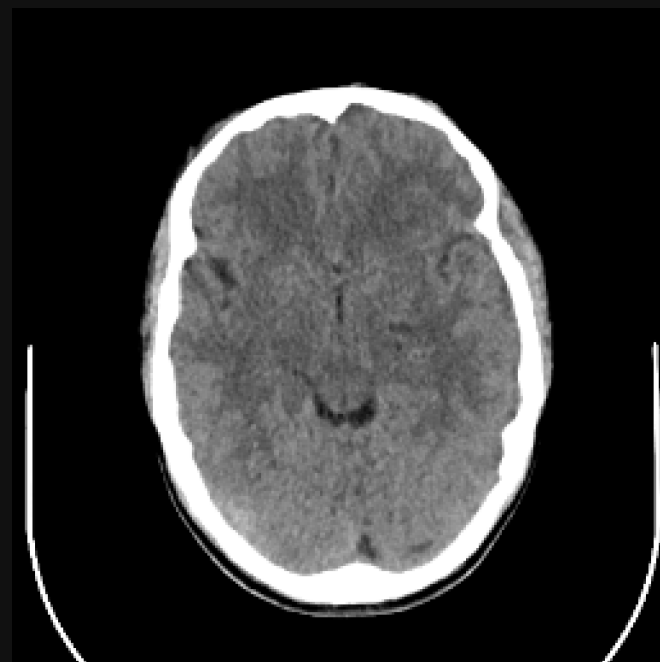

Axial (+3) Eval Composite



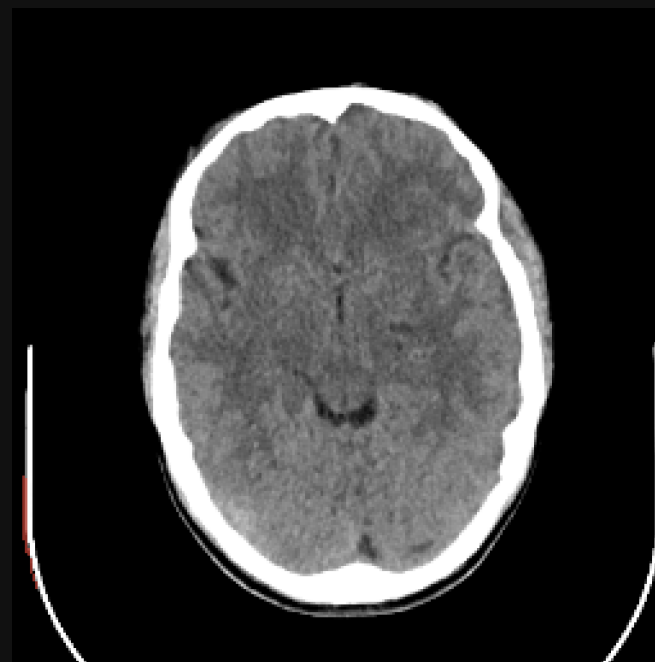

Patient: PHYSIO_0019
Dice: 0.0000 | IoU: 0.0000
Prec: 0.0000 | Rec: 0.0000 | Spec: 0.9990
TP:0 FP:4395 FN:1829 TN:4188080

GT Vol: 7.58 mL | Pred Vol: 18.20 mL
RVD: +140.3%
HD95: 190.30 mm | ASSD: 145.41 mm

Lesions GT/Pred: 2/7
Lesion Sens/Prec: 0.00/0.00

Optimal Thresh: 0.30 (Dice 0.0000)

Diagnosis:
Severe over-segmentation; spurious false-positive clusters present.
Main focus case: Missed 2 of 2 distinct hemorrhage foci entirely, despite
Partial overlap on the detected ones. Boundary distance is
large (HD95 = 190.3mm), indicating localized regions of substantial
disagreement even where bulk overlap looks fine.
Ground Truth

Axial (Center) Image



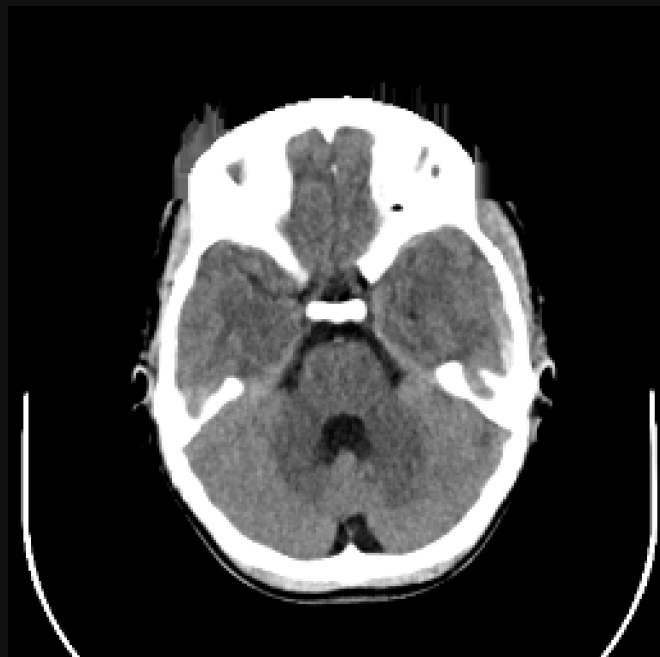

Axial (Center) Ground Truth



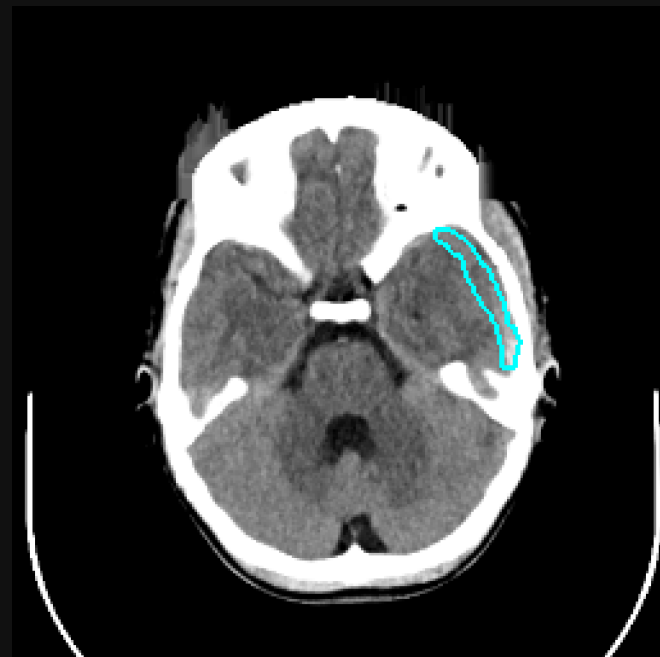

Axial (Center) Eval Composite



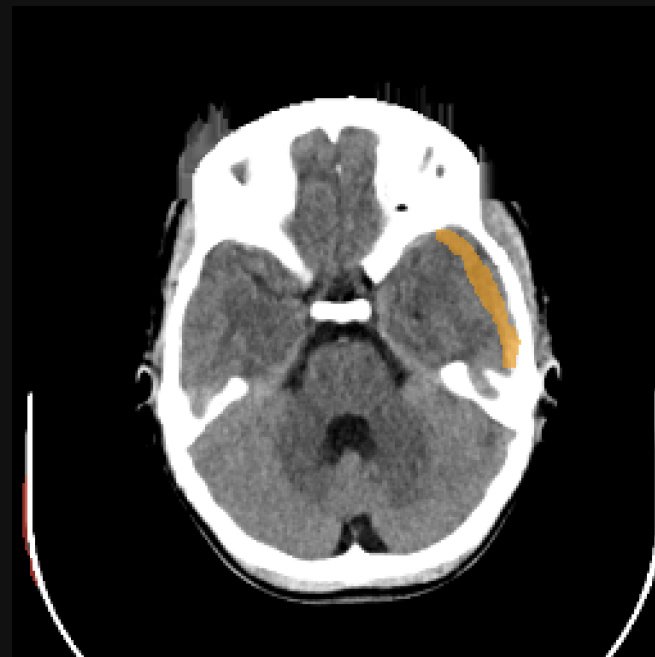

Axial (-3) Image



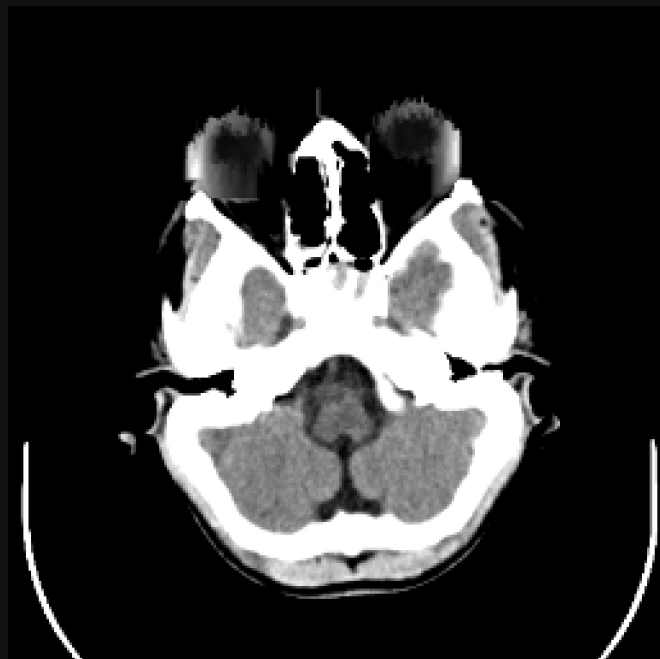

Axial (-3) Ground Truth



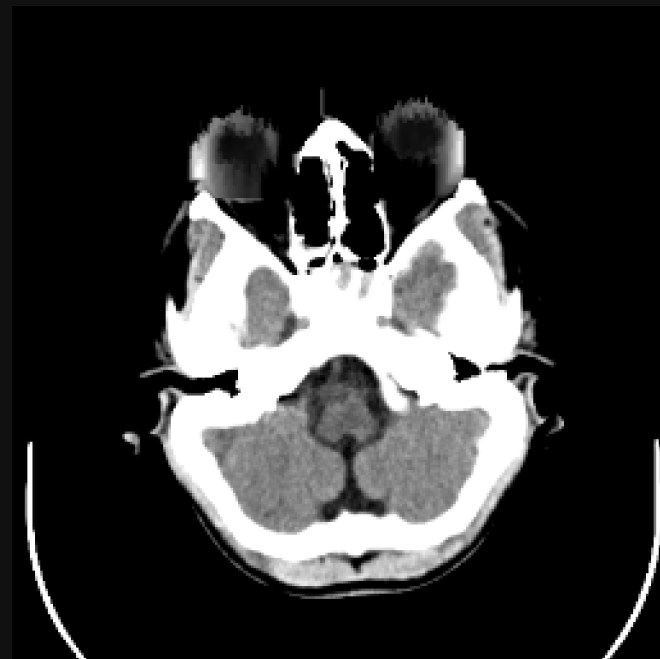

Axial (-3) Eval Composite

