Axial (+3) Image



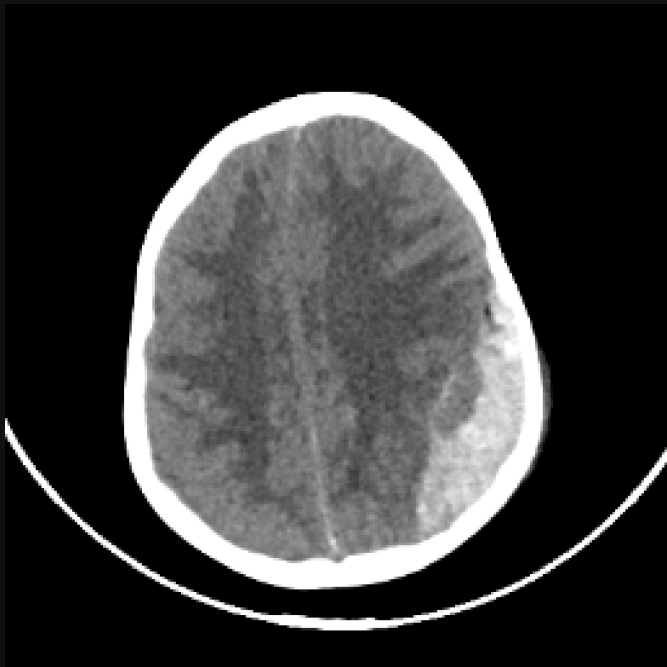

Axial (+3) Ground Truth



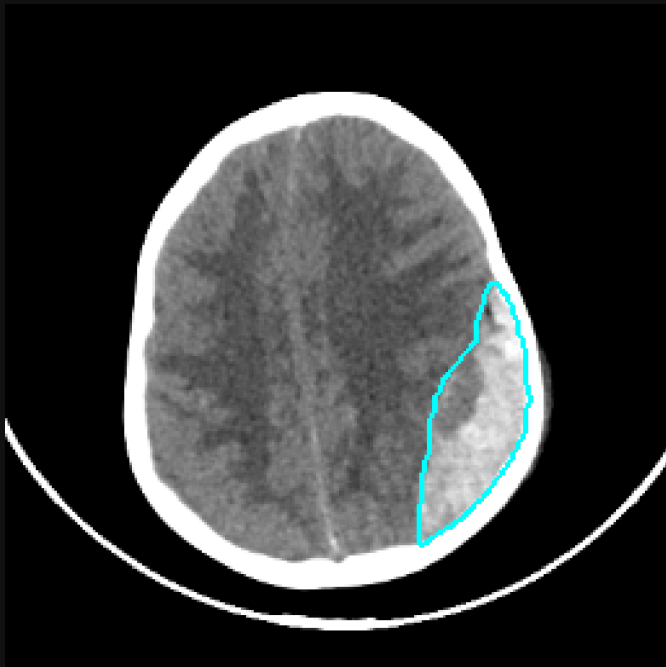

Axial (+3) Eval Composite



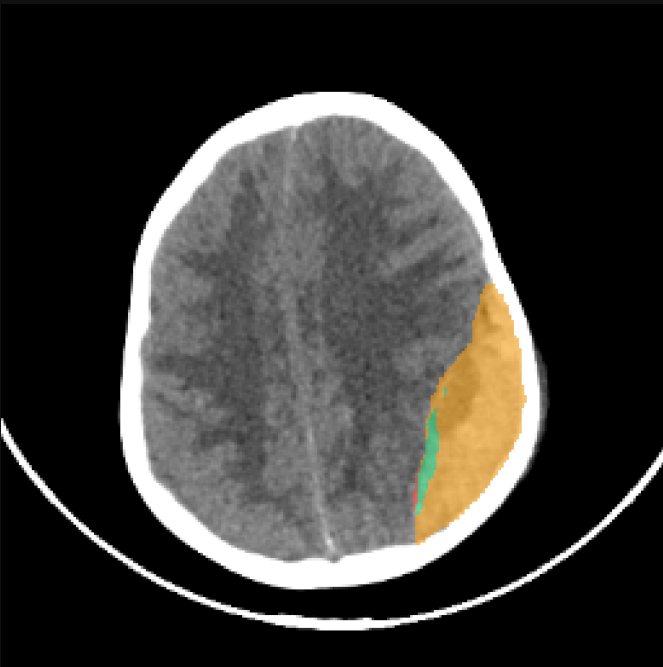

Patient: PHYSIO_0020
Dice: 0.0782 | IoU: 0.0407
Prec: 0.8423 | Rec: 0.0410 | Spec: 1.0000
TP:999 FP:187 FN:23350 TN:4169768

GT Vol: 74.31 mL | Pred Vol: 3.62 mL
RVD: -95.1%
HD95: 43.72 mm | ASSD: 5.35 mm

Lesions GT/Pred: 1/4
Lesion Sens/Prec: 0.00/0.00

Optimal Thresh: 0.30 (Dice 0.0887)

Diagnosis:
Severe under-segmentation; missed significant hemorrhage volume.
Boundary distance is large (HD95=43.7mm), indicating localized regions of
substantial mis-segment even where bulk overlap looks fine.

- True Positive
- False Positive
- False Negative
- Ground Truth

Axial (Center) Image



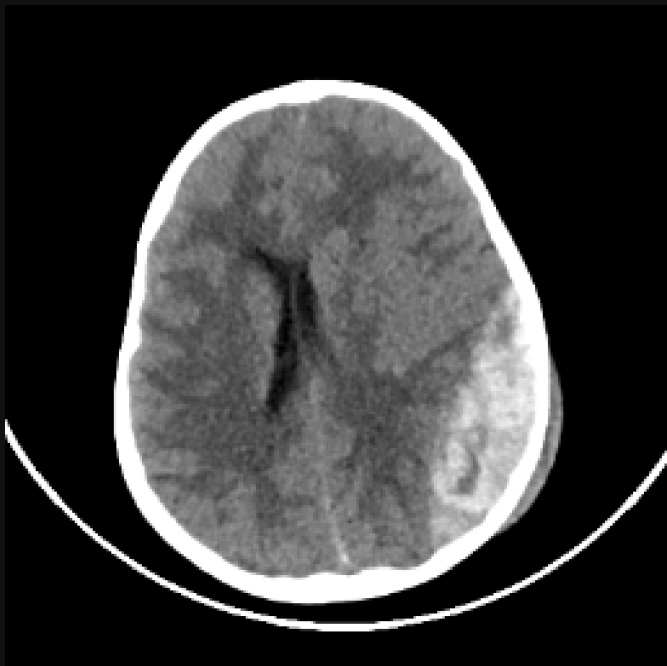

Axial (Center) Ground Truth



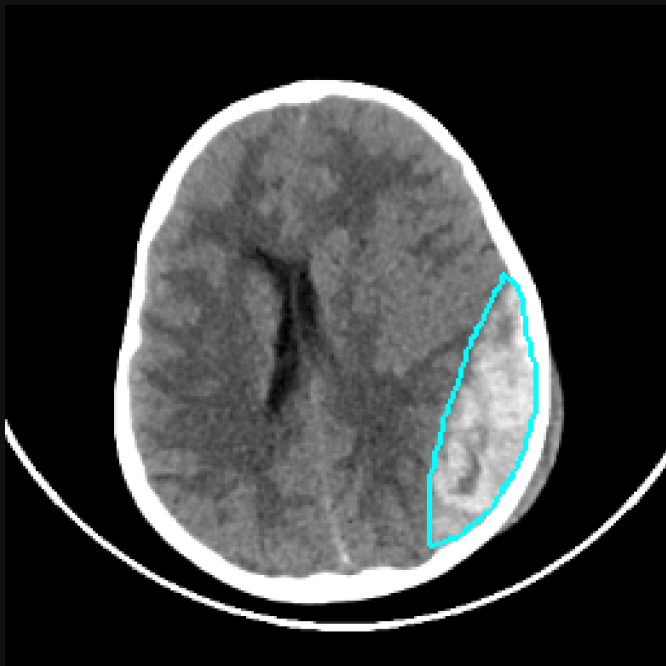

Axial (Center) Eval Composite



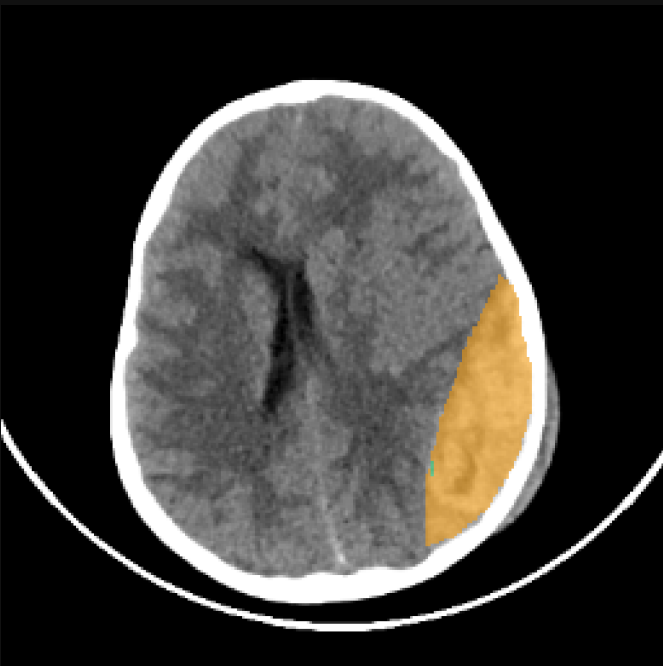

Axial (-3) Image



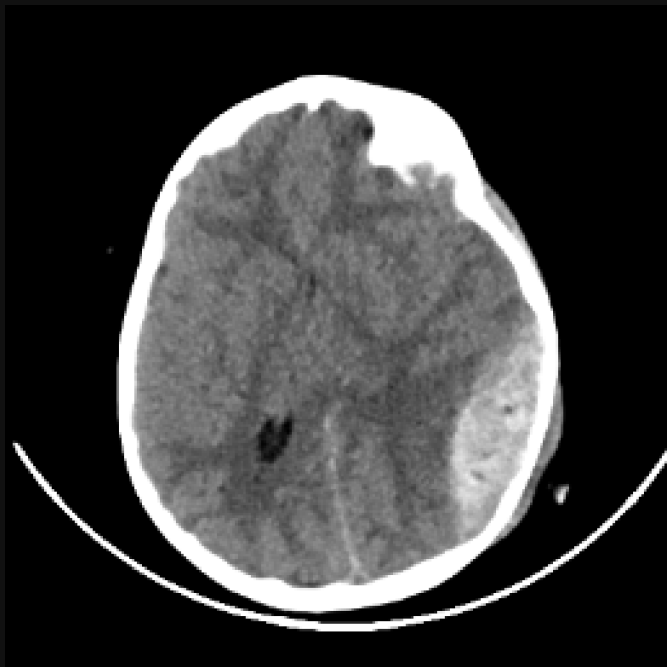

Axial (-3) Ground Truth



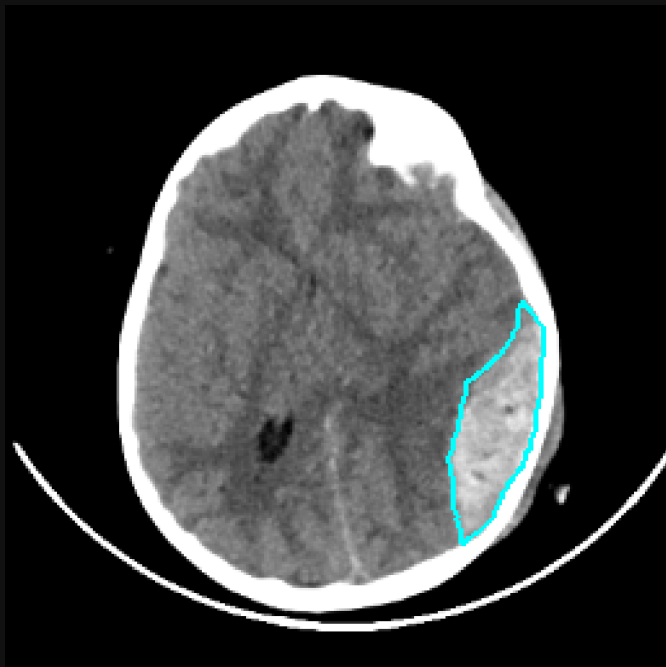

Axial (-3) Eval Composite

