Axial (+3) Image



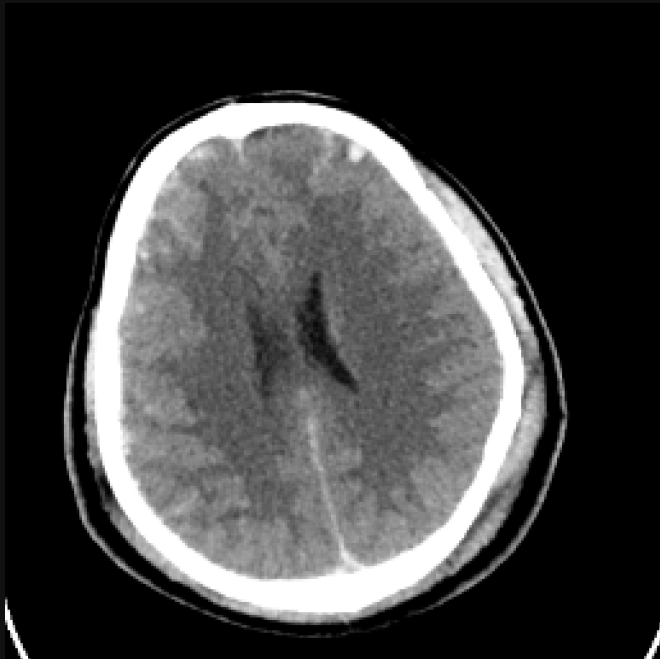

Axial (+3) Ground Truth



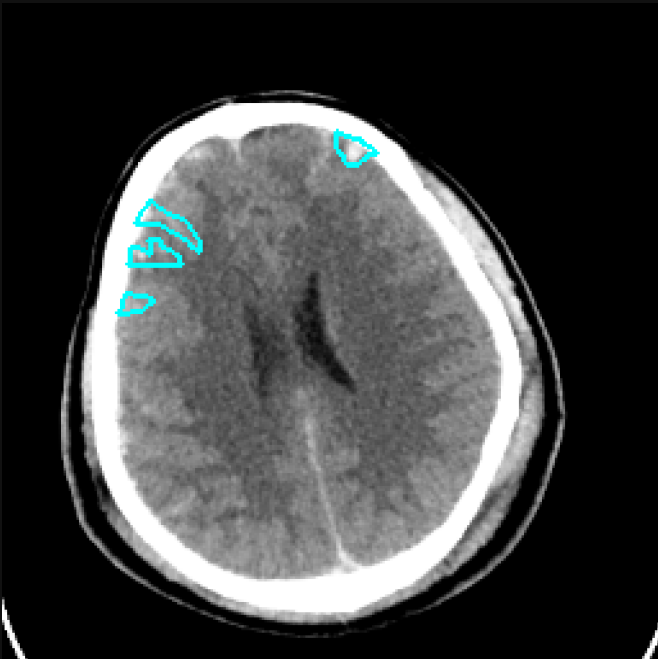

Axial (+3) Eval Composite



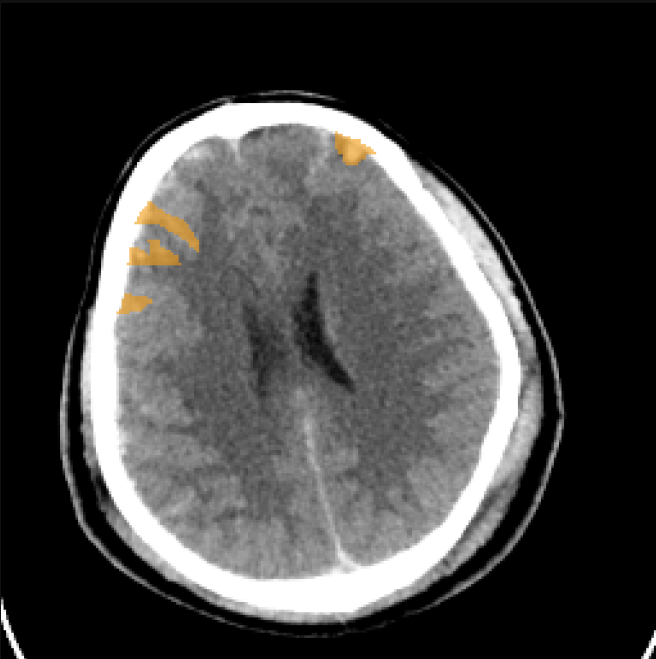

Patient: PHYSIO_0021
Dice: 0.0000 | IoU: 0.0000
Prec: 0.0000 | Rec: 0.0000 | Spec: 0.9986
TP:0 FP:5986 FN:4138 TN:4184180

GT Vol: 14.46 mL | Pred Vol: 20.91 mL
RVD: +44.7%
HD95: 109.31 mm | ASSD: 79.01 mm

Lesions GT/Pred: 12/7
Lesion Sens/Prec: 0.00/0.00

Optimal Thresh: 0.30 (Dice 0.0000)

Diagnosis:
Severe over-segmentation; spurious false-positive clusters present.
True Positive: Missed 12 of 12 distinct hemorrhage foci entirely, despite
False Positive: Bulk overlap on the detected ones. Boundary distance is large
(HD95=109.3mm), indicating localized regions of substantial disagreement
False Negative: even where bulk overlap looks fine.
Ground Truth

Axial (Center) Image



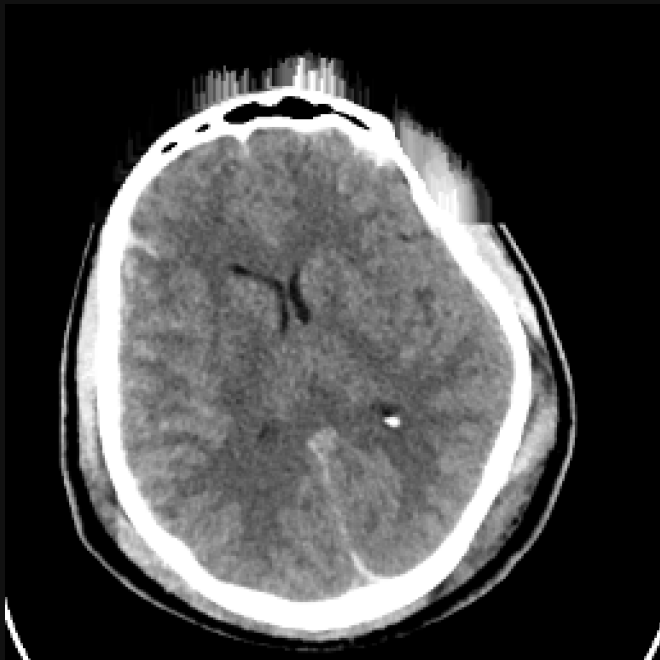

Axial (Center) Ground Truth



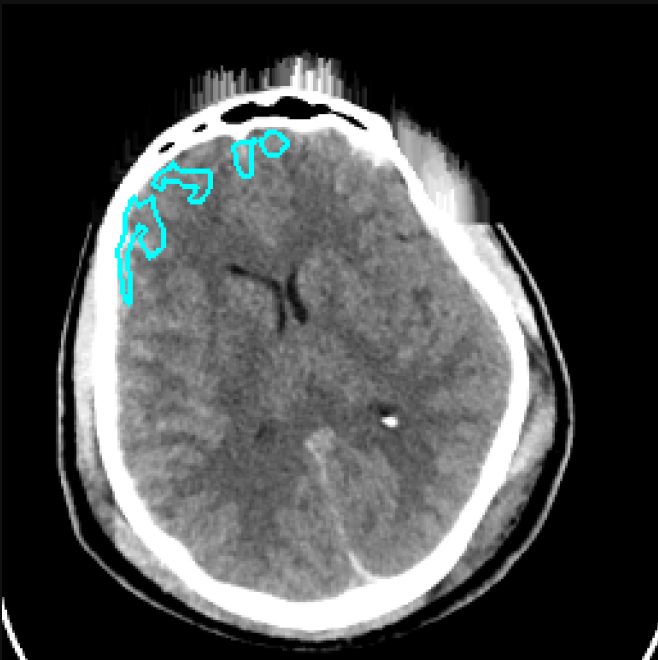

Axial (Center) Eval Composite



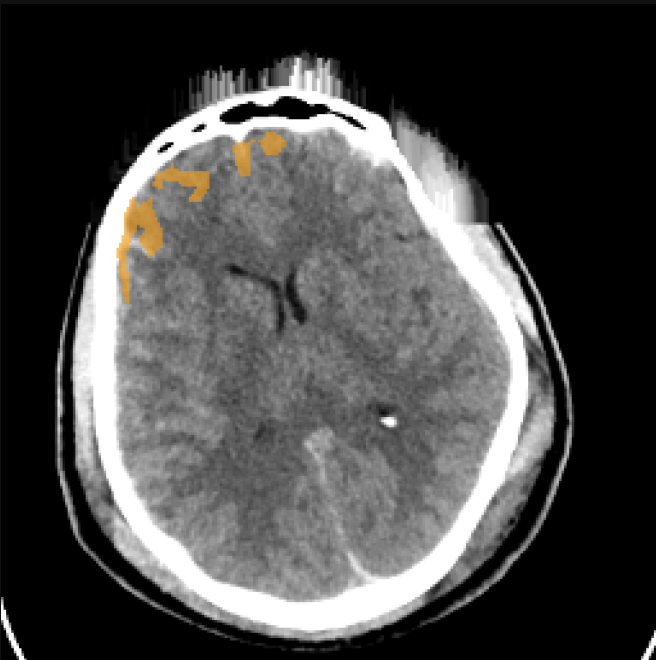

Axial (-3) Image



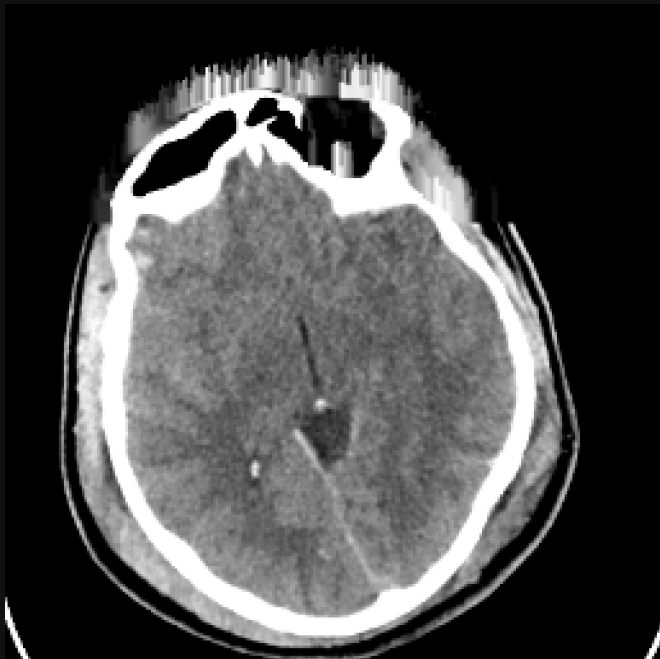

Axial (-3) Ground Truth



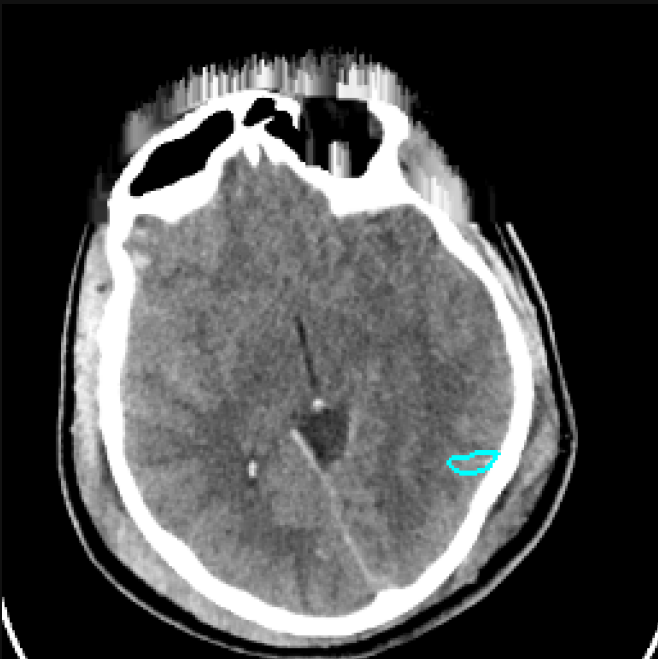

Axial (-3) Eval Composite

