Axial (+3) Image



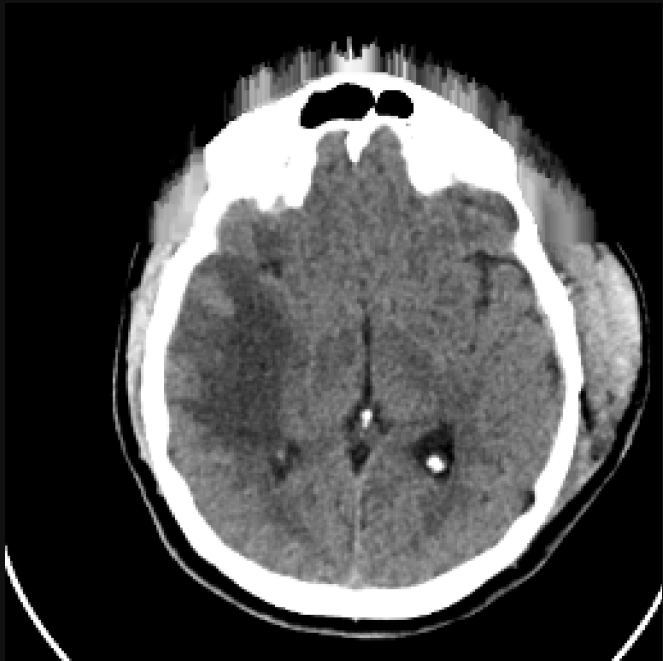

Axial (+3) Ground Truth



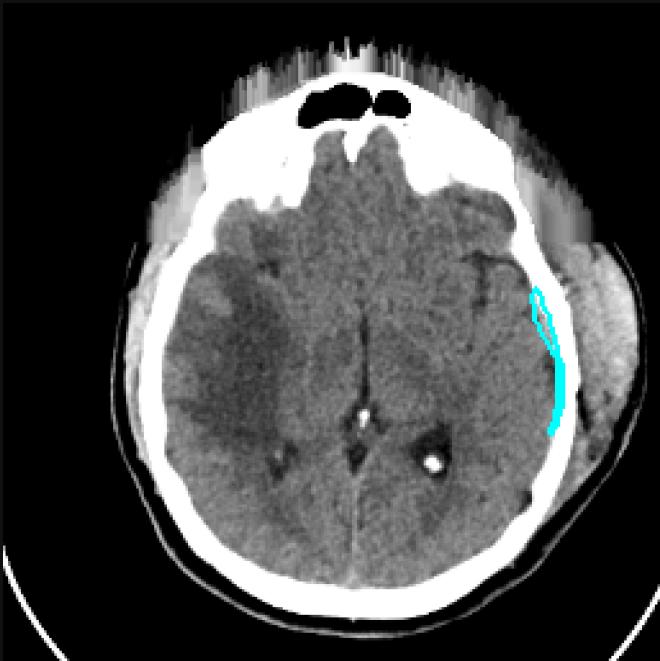

Axial (+3) Eval Composite



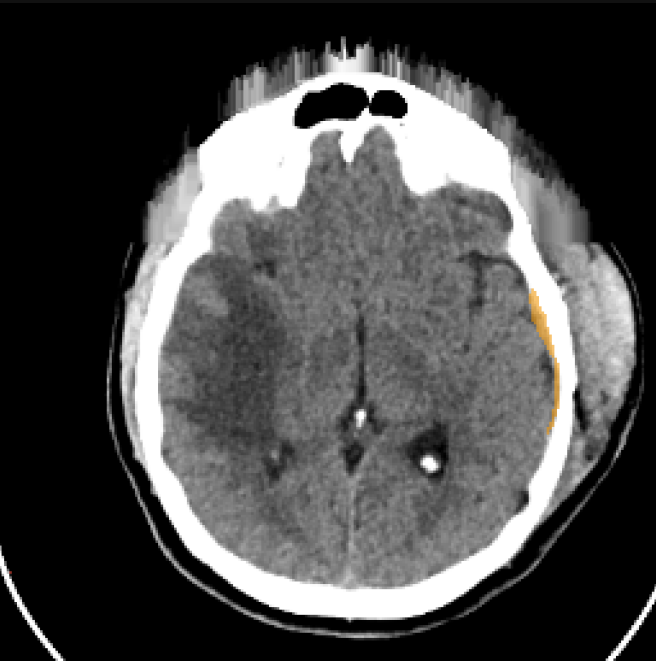

Patient: PHYSIO_0023
Dice: 0.0000 | IoU: 0.0000
Prec: 0.0000 | Rec: 0.0000 | Spec: 0.9998
TP:0 FP:953 FN:1688 TN:4191663

GT Vol: 5.73 mL | Pred Vol: 3.24 mL
RVD: -43.5%
HD95: 103.10 mm | ASSD: 86.35 mm

Lesions GT/Pred: 2/9
Lesion Sens/Prec: 0.00/0.00

Optimal Thresh: 0.30 (Dice 0.0000)

Diagnosis:
Severe under-segmentation; missed significant hemorrhage volume.
Multi-focal case: missed 2 of 2 distinct hemorrhage foci entirely, despite
distant pixel-level overlap on the detected ones. Boundary distance is
large (HD95=103.1mm), indicating localized regions of substantial
disagreement even where bulk overlap looks fine.

True Positive

False Positive

False Negative

Ground Truth