Axial (+3) Image



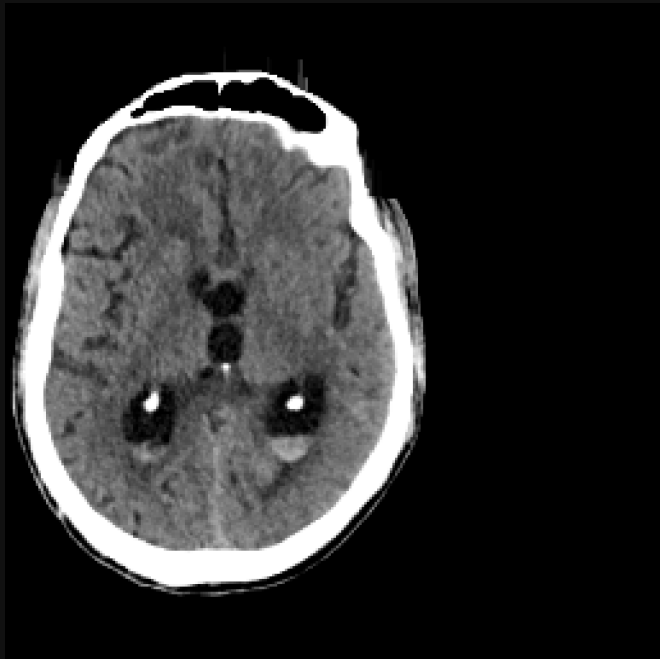

Axial (+3) Ground Truth



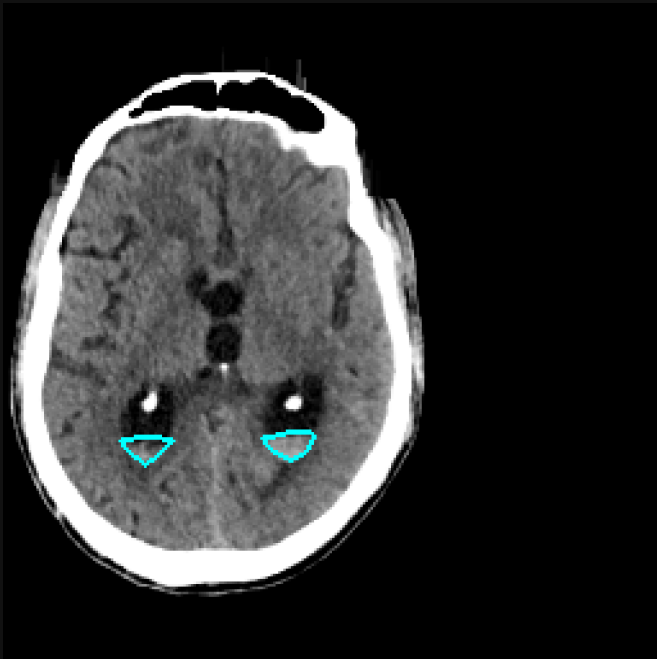

Axial (+3) Eval Composite



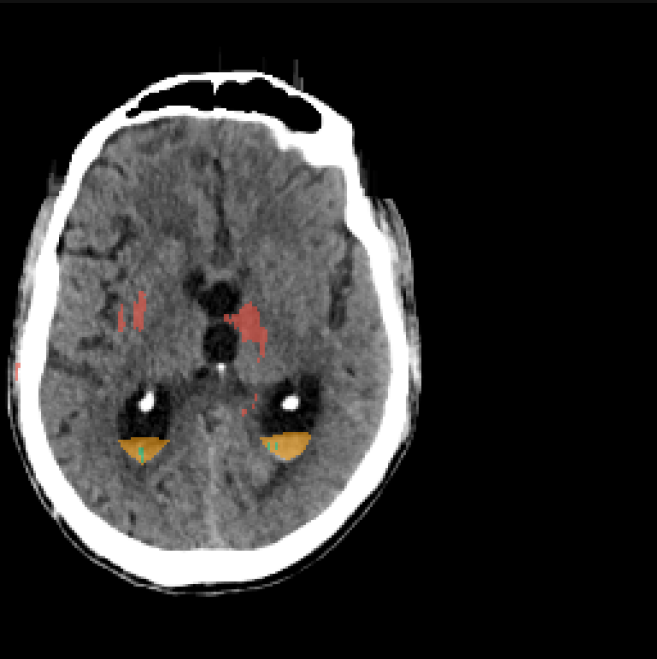

Patient: PHYSIO_0025
Dice: 0.1105 | IoU: 0.0585
Prec: 0.1442 | Rec: 0.0896 | Spec: 0.9996
TP:301 FP:1786 FN:3059 TN:4189158

GT Vol: 14.28 mL | Pred Vol: 8.87 mL
RVD: -37.9%
HD95: 40.40 mm | ASSD: 13.20 mm

Lesions GT/Pred: 5/16
Lesion Sens/Prec: 0.20/0.11

Optimal Thresh: 0.30 (Dice 0.1353)

Diagnosis:
Severe under-segmentation; missed significant hemorrhage volume.
Multi-focal case: missed 4 of 5 distinct hemorrhage foci entirely, despite
detrimental false overlap on the detected ones. Boundary distance is
large (HD95=40.4mm), indicating localized regions of substantial
disagreement even where bulk overlap looks fine.

True Positive

False Positive

False Negative

Ground Truth

Axial (Center) Image



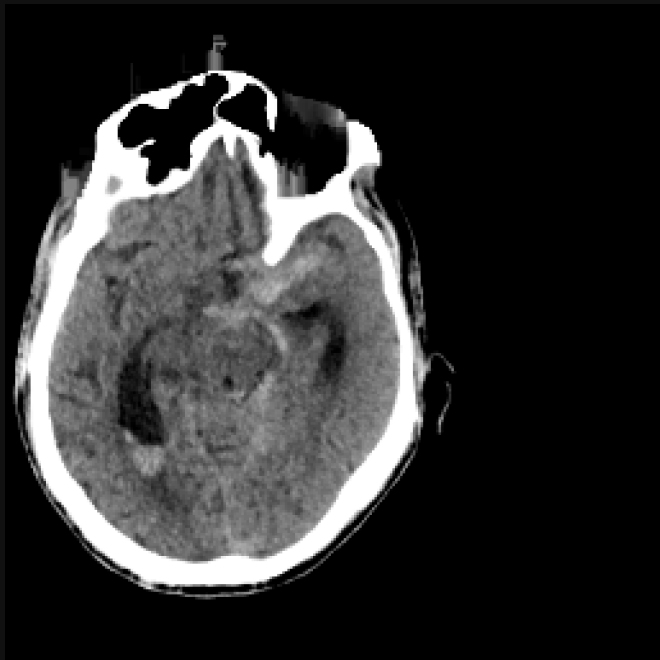

Axial (Center) Ground Truth



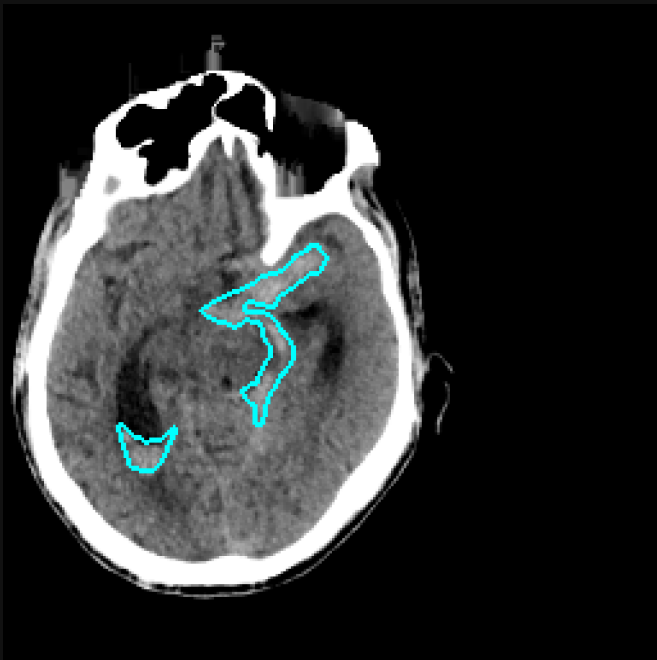

Axial (Center) Eval Composite



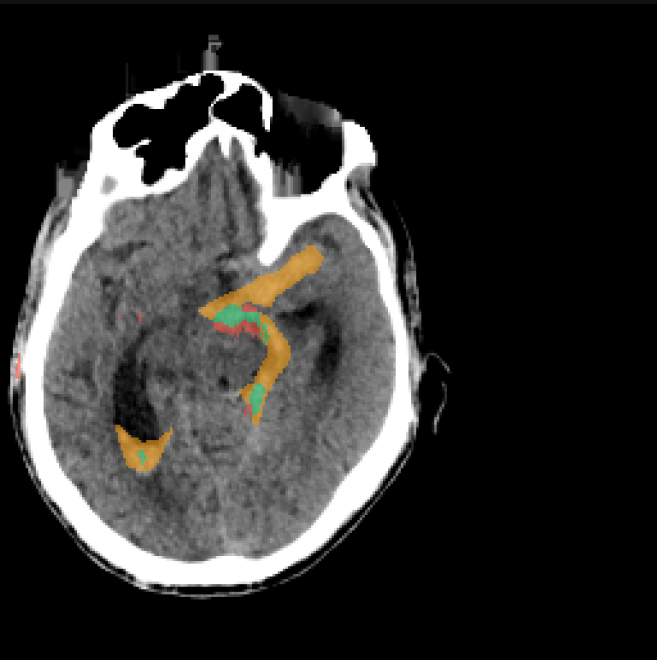

Axial (-3) Image



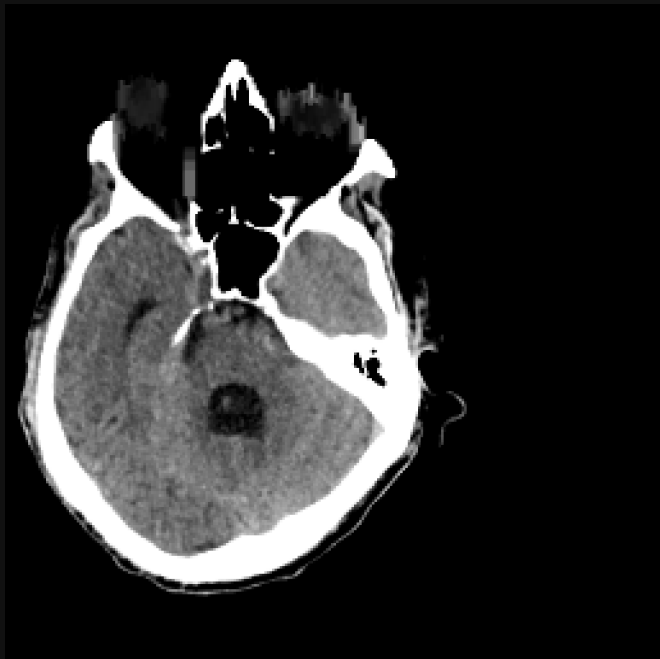

Axial (-3) Ground Truth



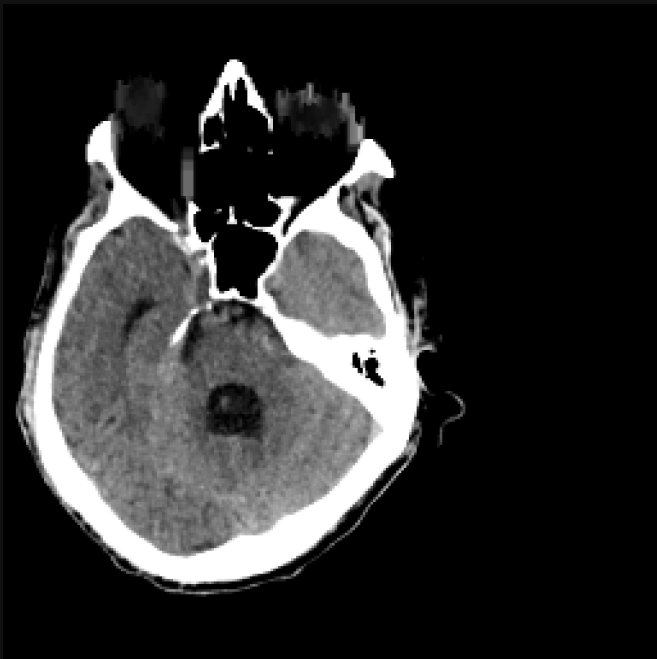

Axial (-3) Eval Composite

